



HHS Public Access

Author manuscript

Ann Oncol. Author manuscript; available in PMC 2021 March 23.

Published in final edited form as:

Ann Oncol. 2020 November ; 31(11): 1506–1517. doi:10.1016/j.annonc.2020.08.2232.

Diagnosis and management of tropomyosin receptor kinase (TRK) fusion sarcomas: expert recommendations from the World Sarcoma Network

G. D. Demetri¹, C. R. Antonescu², B. Bjerkehagen³, J. V. M. G. Bovée⁴, K. Boye⁵, M. Chacón⁶, A. P. Dei Tos⁷, J. Desai⁸, J. A. Fletcher⁹, H. Gelderblom¹⁰, S. George¹¹, A. Gronchi¹², R. L. Haas¹³, N. Hindi^{14,15}, P. Hohenberger¹⁶, H. Joensuu¹⁷, R. L. Jones^{18,19}, I. Judson¹⁹, Y.-K. Kang²⁰, A. Kawai²¹, A. J. Lazar²², A. Le Cesne²³, R. Maestro²⁴, R. G. Maki²⁵, J. Martín^{14,15}, S. Patel²⁶, F. Penault-Llorca²⁷, C. Premanand Raut²⁸, P. Rutkowski²⁹, A. Safwat³⁰, M. Sbaraglia⁷, I.-M. Schaefer⁹, L. Shen³¹, C. Serrano^{32,33}, P. Schöffski³⁴, S. Stacchiotti³⁵, K. Sundby Hall³⁶, W. D. Tap³⁷, D. M. Thomas³⁸, J. Trent³⁹, C. Valverde³³, W. T. A. van der Graaf^{40,41}, M. von Mehren⁴², A. Wagner⁴³, E. Wardelmann⁴⁴, Y. Naito⁴⁵, J. Zalcborg^{46,47}, J.-Y. Blay^{48,*}

¹Dana-Farber Cancer Institute and Ludwig Center at Harvard Medical School, Boston

²Department of Pathology, Memorial Sloan Kettering Cancer Center, New York, USA ³Department of Pathology, Oslo University Hospital, Oslo, Norway ⁴Department of Pathology, Leiden University Medical Center, Leiden, The Netherlands ⁵Department of Oncology, Oslo University Hospital, Oslo, Norway ⁶Oncology Service Chair, Instituto Alexander Fleming, Buenos Aires, Argentina

⁷Department of Pathology, University of Padua, Padova, Italy ⁸Peter MacCallum Cancer Centre, University of Melbourne, Melbourne, Australia ⁹Department of Pathology, Brigham and Women's Hospital and Harvard Medical School, Boston, USA ¹⁰Department of Medical Oncology, Leiden University Medical Centre, Leiden, The Netherlands ¹¹Medical Oncology, Dana-Farber Cancer Institute, Boston, USA ¹²Department of Surgery, Fondazione IRCCS Istituto Nazionale Tumori, Milan, Italy ¹³Department of Radiotherapy, Netherlands Cancer Institute, Amsterdam, The Netherlands ¹⁴Institute of Biomedicine of Sevilla (IBIS, HUVR, CSIC, Universidad de Sevilla), Sevilla ¹⁵Medical Oncology Department, University Hospital Virgen del Rocío, Sevilla, Spain

¹⁶Division of Surgical Oncology and Thoracic Surgery, Mannheim University Medical Center, Mannheim, Germany ¹⁷Department of Oncology, Helsinki University Hospital and University of Helsinki, Helsinki, Finland ¹⁸Sarcoma Unit, Royal Marsden NHS Foundation Trust, London

¹⁹Division of Clinical Studies, Institute of Cancer Research, London, UK ²⁰Department of Oncology, University of Ulsan College of Medicine, Seoul, Korea ²¹Department of Musculoskeletal Oncology, National Cancer Center, Tokyo, Japan ²²Pathology, The University of Texas MD Anderson Cancer Center, Houston, USA ²³Medical Oncology, Institut Gustave Roussy, Villejuif, Ile-de-France, France ²⁴Unit of Oncogenetics and Functional Oncogenomics, Centro di Riferimento Oncologico di Aviano (CRO Aviano) IRCCS, National Cancer Institute, Aviano, Italy ²⁵Abramson Cancer Center, Perelman School of Medicine, University of Pennsylvania, Philadelphia, USA

²⁶Department of Pathology, University of Padua, Padova, Italy ²⁷Department of Pathology, Institut Gustave Roussy, Villejuif, Ile-de-France, France ²⁸Department of Pathology, Institut Gustave Roussy, Villejuif, Ile-de-France, France ²⁹Department of Pathology, Institut Gustave Roussy, Villejuif, Ile-de-France, France ³⁰Department of Pathology, Institut Gustave Roussy, Villejuif, Ile-de-France, France ³¹Department of Pathology, Institut Gustave Roussy, Villejuif, Ile-de-France, France ³²Department of Pathology, Institut Gustave Roussy, Villejuif, Ile-de-France, France ³³Department of Pathology, Institut Gustave Roussy, Villejuif, Ile-de-France, France ³⁴Department of Pathology, Institut Gustave Roussy, Villejuif, Ile-de-France, France ³⁵Department of Pathology, Institut Gustave Roussy, Villejuif, Ile-de-France, France ³⁶Department of Pathology, Institut Gustave Roussy, Villejuif, Ile-de-France, France ³⁷Department of Pathology, Institut Gustave Roussy, Villejuif, Ile-de-France, France ³⁸Department of Pathology, Institut Gustave Roussy, Villejuif, Ile-de-France, France ³⁹Department of Pathology, Institut Gustave Roussy, Villejuif, Ile-de-France, France ⁴⁰Department of Pathology, Institut Gustave Roussy, Villejuif, Ile-de-France, France ⁴¹Department of Pathology, Institut Gustave Roussy, Villejuif, Ile-de-France, France ⁴²Department of Pathology, Institut Gustave Roussy, Villejuif, Ile-de-France, France ⁴³Department of Pathology, Institut Gustave Roussy, Villejuif, Ile-de-France, France ⁴⁴Department of Pathology, Institut Gustave Roussy, Villejuif, Ile-de-France, France ⁴⁵Department of Pathology, Institut Gustave Roussy, Villejuif, Ile-de-France, France ⁴⁶Department of Pathology, Institut Gustave Roussy, Villejuif, Ile-de-France, France ⁴⁷Department of Pathology, Institut Gustave Roussy, Villejuif, Ile-de-France, France ⁴⁸Department of Pathology, Institut Gustave Roussy, Villejuif, Ile-de-France, France

⁴⁹Department of Pathology, Institut Gustave Roussy, Villejuif, Ile-de-France, France ⁵⁰Department of Pathology, Institut Gustave Roussy, Villejuif, Ile-de-France, France ⁵¹Department of Pathology, Institut Gustave Roussy, Villejuif, Ile-de-France, France ⁵²Department of Pathology, Institut Gustave Roussy, Villejuif, Ile-de-France, France ⁵³Department of Pathology, Institut Gustave Roussy, Villejuif, Ile-de-France, France ⁵⁴Department of Pathology, Institut Gustave Roussy, Villejuif, Ile-de-France, France ⁵⁵Department of Pathology, Institut Gustave Roussy, Villejuif, Ile-de-France, France ⁵⁶Department of Pathology, Institut Gustave Roussy, Villejuif, Ile-de-France, France ⁵⁷Department of Pathology, Institut Gustave Roussy, Villejuif, Ile-de-France, France ⁵⁸Department of Pathology, Institut Gustave Roussy, Villejuif, Ile-de-France, France ⁵⁹Department of Pathology, Institut Gustave Roussy, Villejuif, Ile-de-France, France ⁶⁰Department of Pathology, Institut Gustave Roussy, Villejuif, Ile-de-France, France

⁶¹Department of Pathology, Institut Gustave Roussy, Villejuif, Ile-de-France, France ⁶²Department of Pathology, Institut Gustave Roussy, Villejuif, Ile-de-France, France ⁶³Department of Pathology, Institut Gustave Roussy, Villejuif, Ile-de-France, France ⁶⁴Department of Pathology, Institut Gustave Roussy, Villejuif, Ile-de-France, France ⁶⁵Department of Pathology, Institut Gustave Roussy, Villejuif, Ile-de-France, France ⁶⁶Department of Pathology, Institut Gustave Roussy, Villejuif, Ile-de-France, France ⁶⁷Department of Pathology, Institut Gustave Roussy, Villejuif, Ile-de-France, France ⁶⁸Department of Pathology, Institut Gustave Roussy, Villejuif, Ile-de-France, France ⁶⁹Department of Pathology, Institut Gustave Roussy, Villejuif, Ile-de-France, France ⁷⁰Department of Pathology, Institut Gustave Roussy, Villejuif, Ile-de-France, France

⁷¹Department of Pathology, Institut Gustave Roussy, Villejuif, Ile-de-France, France ⁷²Department of Pathology, Institut Gustave Roussy, Villejuif, Ile-de-France, France ⁷³Department of Pathology, Institut Gustave Roussy, Villejuif, Ile-de-France, France ⁷⁴Department of Pathology, Institut Gustave Roussy, Villejuif, Ile-de-France, France ⁷⁵Department of Pathology, Institut Gustave Roussy, Villejuif, Ile-de-France, France ⁷⁶Department of Pathology, Institut Gustave Roussy, Villejuif, Ile-de-France, France ⁷⁷Department of Pathology, Institut Gustave Roussy, Villejuif, Ile-de-France, France ⁷⁸Department of Pathology, Institut Gustave Roussy, Villejuif, Ile-de-France, France ⁷⁹Department of Pathology, Institut Gustave Roussy, Villejuif, Ile-de-France, France ⁸⁰Department of Pathology, Institut Gustave Roussy, Villejuif, Ile-de-France, France

⁸¹Department of Pathology, Institut Gustave Roussy, Villejuif, Ile-de-France, France ⁸²Department of Pathology, Institut Gustave Roussy, Villejuif, Ile-de-France, France ⁸³Department of Pathology, Institut Gustave Roussy, Villejuif, Ile-de-France, France ⁸⁴Department of Pathology, Institut Gustave Roussy, Villejuif, Ile-de-France, France ⁸⁵Department of Pathology, Institut Gustave Roussy, Villejuif, Ile-de-France, France ⁸⁶Department of Pathology, Institut Gustave Roussy, Villejuif, Ile-de-France, France ⁸⁷Department of Pathology, Institut Gustave Roussy, Villejuif, Ile-de-France, France ⁸⁸Department of Pathology, Institut Gustave Roussy, Villejuif, Ile-de-France, France ⁸⁹Department of Pathology, Institut Gustave Roussy, Villejuif, Ile-de-France, France ⁹⁰Department of Pathology, Institut Gustave Roussy, Villejuif, Ile-de-France, France

⁹¹Department of Pathology, Institut Gustave Roussy, Villejuif, Ile-de-France, France ⁹²Department of Pathology, Institut Gustave Roussy, Villejuif, Ile-de-France, France ⁹³Department of Pathology, Institut Gustave Roussy, Villejuif, Ile-de-France, France ⁹⁴Department of Pathology, Institut Gustave Roussy, Villejuif, Ile-de-France, France ⁹⁵Department of Pathology, Institut Gustave Roussy, Villejuif, Ile-de-France, France ⁹⁶Department of Pathology, Institut Gustave Roussy, Villejuif, Ile-de-France, France ⁹⁷Department of Pathology, Institut Gustave Roussy, Villejuif, Ile-de-France, France ⁹⁸Department of Pathology, Institut Gustave Roussy, Villejuif, Ile-de-France, France ⁹⁹Department of Pathology, Institut Gustave Roussy, Villejuif, Ile-de-France, France ¹⁰⁰Department of Pathology, Institut Gustave Roussy, Villejuif, Ile-de-France, France

¹⁰¹Department of Pathology, Institut Gustave Roussy, Villejuif, Ile-de-France, France ¹⁰²Department of Pathology, Institut Gustave Roussy, Villejuif, Ile-de-France, France ¹⁰³Department of Pathology, Institut Gustave Roussy, Villejuif, Ile-de-France, France ¹⁰⁴Department of Pathology, Institut Gustave Roussy, Villejuif, Ile-de-France, France ¹⁰⁵Department of Pathology, Institut Gustave Roussy, Villejuif, Ile-de-France, France ¹⁰⁶Department of Pathology, Institut Gustave Roussy, Villejuif, Ile-de-France, France ¹⁰⁷Department of Pathology, Institut Gustave Roussy, Villejuif, Ile-de-France, France ¹⁰⁸Department of Pathology, Institut Gustave Roussy, Villejuif, Ile-de-France, France ¹⁰⁹Department of Pathology, Institut Gustave Roussy, Villejuif, Ile-de-France, France ¹¹⁰Department of Pathology, Institut Gustave Roussy, Villejuif, Ile-de-France, France

This is an open access article under the CC BY license (<http://creativecommons.org/licenses/by/4.0/>).

*Correspondence to: Prof. Jean-Yves Blay, Department of Medical Oncology, Centre Léon Bérard, 28 rue Laënnec, 69373, Lyon Cedex 08, France. Tel: +33 4 78 78 28 28, jean-yves.blay@lyon.unicancer.fr (J.-Y. Blay).

²⁶Department of Sarcoma Medical Oncology, Division of Cancer Medicine, The University of Texas MD Anderson Cancer Center, Houston, USA ²⁷Centre Jean Perrin, Clermont-Ferrand, France ²⁸Division of Surgical Oncology, Brigham and Women's Hospital, Center for Sarcoma and Bone Oncology, Dana-Farber Cancer Institute, Harvard Medical School, Boston, USA ²⁹Department of Soft Tissue/Bone Sarcoma and Melanoma, Maria Skłodowska-Curie National Research Institute of Oncology, Warsaw, Poland ³⁰Department of Oncology, Aarhus University Hospital, Aarhus, Denmark ³¹Department of GI Oncology, Peking University Cancer Hospital and Institute, Beijing, China ³²Sarcoma Translational Research Program, Vall d'Hebron Institute of Oncology, Barcelona ³³Medical Oncology Department, Vall d'Hebron Hospital, Barcelona, Spain ³⁴Department of General Medical Oncology, Leuven Cancer Institute, University Hospitals Leuven, Leuven, Belgium ³⁵Cancer Medicine Department, Fondazione IRCCS Istituto Nazionale Tumori, Milan, Italy ³⁶Department of Oncology, The Norwegian Radium Hospital, Oslo University Hospital, Oslo, Norway ³⁷Memorial Sloan Kettering Cancer Center and Weill Cornell Medical College, New York, USA ³⁸The Kinghorn Cancer Centre and Cancer Theme, Garvan Institute of Medical Research, Darlinghurst, Australia ³⁹Sylvester Comprehensive Cancer Center at University of Miami Miller School of Medicine, Miami, USA ⁴⁰Department of Medical Oncology, Netherlands Cancer Institute, Amsterdam ⁴¹Department of Medical Oncology, Radboud University Medical Centre, Nijmegen, The Netherlands ⁴²Department of Hematology and Medical Oncology, Fox Chase Cancer Center, Philadelphia ⁴³Dana-Farber Cancer Institute and Harvard Medical School, Boston, USA ⁴⁴Gerhard Domagk Institute of Pathology, University of Münster, Münster, Germany ⁴⁵National Cancer Center Hospital East, Kashiwa, Japan ⁴⁶Department of Epidemiology and Preventative Medicine, School of Public Health and Preventive Medicine, Monash University, Melbourne ⁴⁷Department of Medical Oncology, Alfred Health, Melbourne, Australia ⁴⁸Centre Léon Bérard, Unicancer, LYRICAN and Université Claude Bernard Lyon 1, Lyon, France

Abstract

Sarcomas are a heterogeneous group of malignancies with mesenchymal lineage differentiation. The discovery of neurotrophic tyrosine receptor kinase (*NTRK*) gene fusions as tissue-agnostic oncogenic drivers has led to new personalized therapies for a subset of patients with sarcoma in the form of tropomyosin receptor kinase (TRK) inhibitors. *NTRK* gene rearrangements and fusion transcripts can be detected with different molecular pathology techniques, while TRK protein expression can be demonstrated with immunohistochemistry. The rarity and diagnostic complexity of *NTRK* gene fusions raise a number of questions and challenges for clinicians. To address these challenges, the World Sarcoma Network convened two meetings of expert adult oncologists and pathologists and subsequently developed this article to provide practical guidance on the management of patients with sarcoma harboring *NTRK* gene fusions. We propose a diagnostic strategy that considers disease stage and histologic and molecular subtypes to facilitate routine testing for TRK expression and subsequent testing for *NTRK* gene fusions.

Keywords

entrectinib; larotrectinib; neurotrophic tyrosine receptor kinase; sarcoma; tropomyosin receptor kinase

INTRODUCTION

Sarcomas are a heterogeneous group of malignancies that exhibit mesenchymal lineage differentiation. They arise in either soft tissue (~80%) or bone (~20%) and comprise ~70 malignant subtypes (per World Health Organization classification), each with distinct underlying biology and clinical behavior.¹ Sarcomas account for approximately 1% of all adult cancers and 20% of all pediatric solid tumors.² Complete resection (with or without radiation and/or chemotherapy) forms the mainstay of curative management for most subtypes in the localized setting. For patients diagnosed with locally advanced or metastatic disease, or those with disease recurrence following surgery, treatment options include systemic therapy and potential local approaches such as radiation, isolated limb perfusion, surgery, and ablation techniques.³ The median overall survival of patients with advanced soft tissue sarcomas is approximately 20 months, with most patients deriving only transient benefit from palliative chemotherapy.^{4,5} Therefore, there is a clear unmet need for more effective systemic therapies for patients with advanced/metastatic sarcomas.

As our understanding of the molecular basis of tumorigenesis has improved with advances in diagnostic technology, precision oncology approaches to the treatment of sarcomas have emerged. A classic example of this is mutational profiling of *KIT*, *PDGFRA*, and other genes to predict sensitivity of gastrointestinal stromal tumors (GISTs) to imatinib and other *KIT*/*PDGFRA* tyrosine kinase inhibitors.^{6–11} More recently, the discovery of neurotrophic tyrosine receptor kinase (*NTRK*) gene fusions as pan-tumor oncogenic drivers has provided new precision medicine-based treatment options for a subset of patients with sarcoma.¹² The rarity and diagnostic complexity of this particular biomarker raise a number of questions and challenges for clinicians.

To address these issues, the World Sarcoma Network, a think tank gathering national and international sarcoma groups for the past 10 years, convened two consensus meetings of expert adult oncologists and pathologists to discuss diagnostic challenges and propose a diagnostic strategy in this area. We subsequently developed this article to provide practical guidance on how to optimally integrate the *NTRK* gene fusion biomarker into the clinical management of patients with sarcoma.

NTRK GENE FUSIONS

The *NTRK* genes *NTRK1* (chromosome 1q23.1), *NTRK2* (chromosome 9q21.33), and *NTRK3* (chromosome 15q25.3) are typically involved in normal neuronal development and encode the tropomyosin receptor kinase (TRK) proteins, traditionally known as TRKA, TRKB, and TRKC, respectively.^{12,13} Wild-type TRK proteins are activated through oligomerization mediated by the binding of neurotrophin ligands.¹⁴ Subsequent downstream signaling contributes to central nervous system (CNS) development and regulation of appetite, body weight, memory, mood, movement, pain, and proprioception.^{15–20}

NTRK gene fusions have been identified in a diverse range of adult and pediatric tumor types.¹² These fusions result from inter- or intra-chromosomal rearrangements leading to juxtaposition of the 3' region of an *NTRK* gene (encoding the full kinase domain) with the

5' region of a partner gene (encoding an oligomerization or other protein-association domain), ultimately producing a constitutively active TRK fusion protein.²¹ Fusions involving *NTRK* gene 5' regions have also been reported, although the pathogenicity of these is unclear.²² In addition to fusions, *NTRK* gene point mutations and amplifications have been identified in a variety of different cancer types; however, roles for these aberrations in tumorigenesis have not been established.²²

While rare in most common tumor types (e.g. lung and colorectal cancers), *NTRK* gene fusions are reported to be recurrent in a subset of rare tumor types (e.g. secretory carcinoma of the salivary gland, secretory carcinoma of the breast, congenital mesoblastic nephroma, pediatric melanoma, and infantile fibrosarcoma).^{21,23,24} One of the first discovered and most well characterized fusions, *ETV6-NTRK3*, resulting from a t(12;15)(p13;q25) translocation, is present in >90% of infantile fibrosarcomas.^{25,26} By contrast, *NTRK* fusions have been identified in other adult and pediatric sarcomas at a frequency of <1%.^{23,27,28} Recent studies investigating *NTRK* fusions among mesenchymal neoplasms have identified a number of emerging new soft tissue tumor entities displaying various phenotypes, which resemble lipofibromatosis, fibrosarcoma, and malignant peripheral nerve sheath tumors (Table 1). A significant number of these *NTRK* fusion-positive tumors show co-expression of S100 protein and CD34, while the rest have a nonspecific immunophenotype.^{27,29–32} The published literature on *NTRK* gene fusion frequency in sarcomas is limited and more data are needed.

TARGETED THERAPY FOR TRK FUSION CANCERS

NTRK gene fusions (but not other *NTRK* alterations) appear to be primary oncogenic drivers in the tumors that harbor them. The encoded fusion proteins feature constitutive tyrosine kinase activity that may be targeted clinically with a number of agents that are either approved or in development.^{12,33}

Larotrectinib

Larotrectinib is a first-in-class, ATP-competitive, small-molecule inhibitor of TRK. It is highly potent, with IC₅₀ values in the range of 6.5–10.6 nM, and highly selective for TRKA, B, and C, with binding affinities over 100-fold greater than for a panel of other kinases.^{24,34,35} Larotrectinib is approved by the US Food and Drug Administration (FDA) and European Medicines Agency (EMA) for use in adult and pediatric patients with solid tumors harboring an *NTRK* gene fusion who have disease that is locally advanced or metastatic, or where surgery is likely to result in severe morbidity, and who have no satisfactory treatment options.^{36,37} Patients with a known resistance mutation are not indicated for larotrectinib treatment.

Larotrectinib has demonstrated robust efficacy in a combined analysis of three phase I/II trials in adults and children with TRK fusion cancers, irrespective of age or tumor type.³⁸ In an integrated dataset of 159 patients, investigator-assessed objective response rate (ORR) was 79% [95% confidence interval (CI) 72% to 85%] and median duration of response was 35.2 months (median follow-up 12.9 months). The median time to response was 1.8 months.³⁹ Objective responses and durable disease control were also observed in the subsets of

patients with primary CNS tumors or non-CNS solid tumors with brain metastases.^{40,41} Larotrectinib-related adverse events of grade 3–4 occurred in 13% of patients, and dose reductions and treatment discontinuations due to treatment-related adverse events occurred in 8% and 2% of patients, respectively.³⁹ Long-term follow-up is ongoing. The favorable safety profile of larotrectinib, together with robust clinical efficacy, translated into rapid, sustained, and clinically meaningful improvements in quality of life in the majority of patients.⁴²

Among the 17 different tumor types represented in the larotrectinib dataset, the most common (47%) were sarcomas.³⁹ Of 71 patients with a sarcoma, two (3%) had an osteosarcoma and a dedifferentiated chondrosarcoma, four (6%) had a GIST, 29 (41%) had infantile fibrosarcoma, and 36 (51%) had other soft tissue tumors, including adult fibrosarcoma, inflammatory myofibroblastic tumor, infantile myofibromatosis, lipofibromatosis, malignant peripheral nerve sheath tumor, myopericytoma, spindle cell sarcoma, high-grade endometrial stromal tumor, and synovial sarcoma.⁴³ The histologic subtypes of these patients were captured as reported by the investigators; however, due to the very rare nature of the subtypes reported and the varied nomenclature used in sarcoma pathology, a central pathology review and efficacy analysis by sarcoma subtype is warranted. Furthermore, data on other driver alterations in these patients would be informative.

The ORR with larotrectinib in adult and pediatric patients with sarcoma harboring an *NTRK* fusion was 74% (95% CI 52% to 90%) and 94% (95% CI 82% to 99%), respectively. Objective responses were observed in patients with soft tissue sarcomas, GISTs, and infantile fibrosarcoma. Of two patients with a bone sarcoma, one had a partial response and one had stable disease. At a median follow-up of 15.6, 13.0, and 14.1 months, median duration of response, progression-free survival, and overall survival were not estimable (NE; range 1.6+ to 44.2+), 28.3 (95% CI 16.8-NE), and 44.4 (95% CI 44.4-NE) months, respectively (Table 2). Grade 3–4 adverse events related to larotrectinib were reported in 13% of patients.⁴³

Entrectinib

Entrectinib is a multi-targeted, pan-TRK, ROS1, and ALK inhibitor. It has low to sub-nanomolar enzymatic activity against TRKA, TRKB, TRKC, ROS1, and ALK (IC₅₀ values of 1.7, 0.1, 0.1, 0.2, and 1.6 nM, respectively).⁴⁴ Entrectinib is FDA-approved for use in adult and pediatric patients 12 years of age with solid tumors harboring an *NTRK* gene fusion who have disease that is metastatic or where surgery is likely to result in severe morbidity, and who have progressed following treatment or have no satisfactory alternative therapy. Patients with a known resistance mutation are not indicated for entrectinib treatment. Entrectinib is also FDA-approved for patients with metastatic non-small cell lung cancer (NSCLC) harboring a *ROS1* gene fusion.⁴⁵

Entrectinib demonstrated tumor-agnostic efficacy in an integrated analysis of 54 patients with TRK fusion cancers in one of three phase I/II trials. Independently assessed ORR was 57% (95% CI 43% to 71%) and median duration of response was 10.4 months (median follow-up 12.9 months). Clinically meaningful and durable intracranial responses were seen in patients with brain metastases. Adverse events with entrectinib were mainly grade 1 or 2

and the proportion of patients with dose reductions and treatment discontinuations due to a treatment-related adverse event was 27% and 4%, respectively.⁴⁶

Among 13 patients with sarcoma in the overall entrectinib clinical trial dataset, six subtypes were identified: cervix adenosarcoma, dedifferentiated chondrosarcoma, endometrial stromal sarcoma, follicular dendritic cell sarcoma, GIST, and malignant peripheral nerve sheath tumor. Of note, there were no patients with infantile fibrosarcoma enrolled in these trials. The ORR for the sarcoma subset was 46%. Median duration of response, progression-free survival, and overall survival were 10.3 (95% CI 4.6–15.0), 11.0 (95% CI 6.5–15.7), and 16.8 (95% CI 10.6–20.9) months, respectively (Table 2).⁴⁷

METHODS OF *NTRK* GENE FUSION TESTING

NTRK gene rearrangements and fusion transcripts can be detected with different molecular pathology techniques such as FISH, reverse transcription polymerase chain reaction (RT-PCR), and massive parallel sequencing (MPS), while TRK protein expression can be demonstrated by immunohistochemistry (IHC) (Table 3).^{48,49}

Fluorescence in situ hybridization

FISH employs fluorescently labeled DNA probes that anneal to specific regions within or flanking a gene(s) of interest. To detect a particular *NTRK* gene fusion, colocalization of FISH probes to each gene component of the fusion can be demonstrated.²⁷ In practice, however, it is more feasible to use break-apart FISH probes that flank each of the three *NTRK* genes and demonstrate rearrangement without identifying the fusion partner gene.^{27,34} The efficient break-apart approach avoids the need to develop an unrealistically large number of FISH probe sets for uncommon fusions and also detects novel fusions with as yet uncharacterized fusion partners. FISH is available in many clinical laboratories, has a short turnaround time, and is relatively inexpensive; however, specific expertise is required to interpret test results, particularly in paraffin sections where nuclear slicing can result in artifacts. A false-negative rate of up to 30% has been reported with FISH in pediatric sarcomas.⁵⁰ Furthermore, FISH does not distinguish between in-frame and out-of-frame fusion events.

Immunohistochemistry

IHC typically employs an antibody that binds to antigens common to the C-terminal domain of all three TRK proteins (pan-TRK IHC) to detect elevated TRK protein expression (Table 4). This method relies on the fact that most normal cells express low levels of TRK while tumor cells harboring an *NTRK* gene fusion typically display elevated TRK protein levels. Nevertheless, TRKA, TRKB, and TRKC expression can be observed by IHC in some normal cells: neurons, myenteric plexus, endothelial cells, and podocytes. In adult tissue, expression is restricted to smooth muscle, testes, and neuronal components. These components can be used as internal (endothelial cells, myenteric plexus) or external (podocytes in renal tissue) positive IHC controls. IHC represents a useful indirect readout for *NTRK* gene rearrangements. However, variable rates of sensitivity (75%–88%) and specificity (81%–96%) have been reported,^{51,52} which may be explained by the use of

different antibodies, different IHC detection protocols, and poor or excessive tissue fixation. Any of these variables can impact IHC staining and intensity. The overall positive and negative predictive values in one IHC study have been reported to be 11.2% and 99.8%, respectively (using pan-TRK antibody clone EPR17341).⁵¹ Moreover, sensitivity has been shown to vary according to the *NTRK* gene involved, with lower sensitivity reported for *NTRK3* (55%–79%) compared with *NTRK1* (88%–96%) and *NTRK2* (89%–100%).^{51,52} A TRK IHC signal should be considered as positive when staining of 1% of tumor cells is observed.⁵³ Furthermore, the subcellular pattern of pan-TRK IHC staining may indicate the nature of the underlying gene fusion, with nuclear staining suggestive of *NTRK3* fusions and moderate to strong, diffuse cytoplasmic staining suggestive of *NTRK1/NTRK2* fusions.^{49,53,54}

One benefit of IHC over molecular analyses is that it provides evidence of the expression of the protein target of TRK inhibitors. Of six patients with primary resistance to larotrectinib among the initial 55 patients treated in clinical trials, three had tumor material available for central analysis and in all three cases, pan-TRK IHC did not demonstrate elevated TRK protein expression, indicating that the rearrangements detected by molecular testing did not yield chimeric proteins with an intact TRK C-terminus in these cases. One additional patient harbored an *NTRK3* kinase domain mutation that conferred resistance.³⁸

IHC is widely available in clinical laboratories, allows a rapid turnaround time, and is far less expensive than FISH. Although more data on sensitivity and specificity are needed, pan-TRK IHC is considered to have a false-negative rate of ~10%.⁵² In a study of seven patients with soft tissue spindle cell tumors and *NTRK3* rearrangement detected by both IHC and FISH, rearrangements were only confirmed by RNA sequencing in three cases.³⁰ Therefore, sarcomas with a high probability of harboring an *NTRK* fusion but with negative pan-TRK IHC staining should be considered for confirmatory testing with a genomic method (FISH or MPS). IHC may prove to be a valuable screening tool to highlight *NTRK* rearrangements, with the exception of CNS and neuroendocrine tumors where IHC is not a reliable screening tool because of endogenous elevated TRK expression. Furthermore, many sarcomas with myogenic or neural differentiation may display focal TRK expression.⁵³ Thus, in these tumors, only diffuse staining should be considered positive. Strong TRK IHC staining can also be found in cases with *NTRK* gene amplification, supporting the requirement to confirm the presence of *NTRK* rearrangements with an orthogonal molecular method (Figure 1).³⁰

Reverse transcription polymerase chain reaction

RT-PCR uses primers flanking the breakpoint region in the transcript encoded by the fused genes, with the 3' primer annealing to an *NTRK* gene and the more 5' primer annealing to the relevant fusion partner gene. When present in the tumor, the targeted portion of the fusion transcript will be amplified yielding a positive RT-PCR result. RT-PCR is a widely established technique and is rapid and inexpensive. Multiplex RT-PCR can be carried out using primer sets specific to a number of known *NTRK* fusion genes in a single assay. However, this method does not detect *NTRK* gene fusions with unknown partner genes; thus, a negative RT-PCR result cannot exclude the presence of a fusion. Therefore, RT-PCR

is only recommended in settings where a specific type of fusion is expected following histologic-based triage, for instance, *ETV6-NTRK3* in infantile fibrosarcoma, or as a complementary method for gene rearrangements detected by FISH.

Massive parallel sequencing

MPS allows for the simultaneous detection of fusions between *NTRK1–3* and any number of fusion partner genes, depending upon the particular assay used. Targeted MPS with a panel of primers that hybridize to select regions in predefined genes is the preferred method. DNA-based MPS assays are not the best approach for identifying all *NTRK* fusions, especially those involving the *NTRK2* and *NTRK3* genes because of their large introns. Targeted RNA MPS allows for more systematic detection of *NTRK* fusion transcripts. Adequately designed targeted RNA MPS panels allow for the detection of novel *NTRK* gene fusion partners, and there are a number of commercially available assays that cover all three *NTRK* genes. However, it should be noted that different commercial panels have shown some remarkable differences in detection rate.⁵⁵ MPS is not routinely conducted in all clinical laboratories, has a relatively long turnaround time, and is quite expensive, particularly if only a limited number of tests are required. However, various groups are continuing to develop RNA MPS platforms that can detect in parallel the multitude of fusion genes observed in sarcomas.

In addition to functional *NTRK* fusion transcripts, RNA-based MPS assays may identify non-oncogenic aberrant *NTRK* rearrangements (incidental genomic alterations) that do not yield constitutively active fusion proteins. Clinicians should be aware of this possibility and understand how to interpret complex MPS data reports. If expression of the fusion protein is in doubt, IHC may be a useful confirmatory tool. Similarly, *NTRK* point mutations occur more often than gene fusions and may also be identified by MPS assays; however, these mutations are not considered predictive of treatment response.⁵⁶

TESTING FOR *NTRK* GENE FUSIONS IN SARCOMAS

Given the robust efficacy and favorable safety profiles of TRK inhibitors demonstrated in patients with TRK fusion sarcomas, testing for *NTRK* gene fusions should be incorporated into the clinical management of patients with sarcoma, with prioritization in specific stages and subtypes, as discussed below. The rarity of these oncogenic drivers presents a number of challenges, including the cost of testing, limited resources, limited tumor tissue, and the complexities of integrating a new molecular test into the current diagnostic workup. However, the overall benefit of molecular testing in the diagnosis and clinical management of patients with sarcoma has been demonstrated in large multicenter studies, similar to what has been shown for lung cancer.^{57,58} While sequence-based testing methods (RNA MPS or RT-PCR) are recommended for the detection of productive *NTRK* gene rearrangements, IHC with a validated antibody against TRK proteins (most easily with a pan-TRK antibody) may be used as a fast and less expensive pre-screening tool. Furthermore, selecting histotypes negative for pathognomonic genetic alterations (other translocations, kinase mutations, *MDM2/CDK4* amplification) could allow exclusion of ~45% of all sarcomas from *NTRK* gene fusion testing, given the mutual exclusivity of such driver alterations.^{59,60}

NTRK fusion testing may be prioritized in disease settings where TRK inhibitor therapy is most relevant, also considering that some of the recently reported *NTRK*-rearranged entities tend to behave indolently. The majority of sarcoma patients are diagnosed while still localized and these tumors are amenable to curative surgical resection without the need for systemic therapy. Therefore, *NTRK* fusion testing in primary, resectable sarcomas may not be necessary (except when used for definitive diagnosis, such as in the case of putative infantile fibrosarcomas). Nevertheless, for patients at high risk of relapse, *NTRK* gene fusion testing might provide clinically actionable information for later in the disease course. Testing for *NTRK* gene fusions should be carried out in patients with locally advanced, unresectable tumors or in those with metastatic disease failing conventional therapies.

Sarcomas with a high *NTRK* fusion frequency (priority 1)

Given the potential cost and resource limitations of universal testing, we propose a three-tiered diagnostic algorithm for the prioritization of *NTRK* gene fusion testing according to the likelihood of finding a fusion (Figure 2). The highest priority for *NTRK* fusion testing is given to the histologic subtypes that commonly or non-infrequently harbor *NTRK* gene fusions, such as infantile fibrosarcomas⁶¹ and *ALK* and *ROS1* fusion-negative inflammatory myofibroblastic tumors.⁶² These entities should be tested upfront for *NTRK* fusions in all situations⁵³ and the test should ideally be ordered by the pathologist following central pathologic diagnosis. In fact, *NTRK* fusion testing is often conducted as part of the diagnostic process for suspected infantile fibrosarcomas. For histologic subtypes with a high pre-test probability of harboring an *NTRK* fusion, we recommend the use of FISH, IHC, or MPS. A negative FISH result should be confirmed by MPS. For a positive FISH result, confirmation that the fusion is in-frame by MPS or RT-PCR should be considered in parallel to treatment. MPS confirmation of a negative IHC result is recommended for cases with typical histology. For cases with positive IHC results, treatment may be considered concurrently with confirmatory MPS.

Sarcomas with a low *NTRK* fusion frequency (priority 2)

NTRK gene fusions are thought essentially to be mutually exclusive to other primary oncogenic drivers.⁵⁹ In a study of patients with various tumor types, 31% of *NTRK* fusion-negative cases harbored activating MAPK pathway alterations compared with only 1.5% ($n = 1$) of *NTRK* fusion-positive cases.⁶⁰ In another study, among 103 sarcomas tested for recurrent kinase fusions in one study, one sample had an *NTRK1* gene fusion but no other concurrent fusions.⁶³ Therefore, for sarcoma subtypes where *NTRK* gene fusions are rare, *NTRK* fusion screening should only be routinely done in cases already known to lack canonical oncogene alterations, such as wild-type GISTs and sarcomas with complex genomics. Sarcomas with recurrent gene fusions, GISTs with *KIT*, *PDGFR*, *SDH*, *NF1*, or *BRAF* alterations, and liposarcomas with *MDM2* or *CDK4* amplification may be excluded from routine *NTRK* fusion testing. Of this subset, however, tumors that do not show specific lineage differentiation (i.e. positive only for vimentin) may be enriched in molecular alterations including *NTRK* fusions.

Sarcomas with canonical oncogene alterations (priority 3)

Very infrequent situations of *NTRK* gene fusions co-occurring with other driver alterations in untreated tumors have been reported; however, the *NTRK* fusion appears to exert oncogenic dominance in these rare cases.^{59,60} Therefore, *NTRK* fusion testing in tumors with canonical pathognomonic alterations may be valuable in a research context in order to provide data on frequency and clinical significance of co-occurring *NTRK* gene fusions. While *NTRK* gene fusions have been identified in a range of sarcoma subtypes (Table 1), comprehensive data on *NTRK* fusion frequency in different sarcoma subtypes are lacking. Therefore, the majority of soft tissue and bone sarcomas should continue to be studied until there are sufficient data to guide future diagnostic approaches. Comprehensive data about *NTRK* gene fusion frequency in different sarcoma subtypes and correlation with morphological features would better inform the optimal approach to *NTRK* gene fusion screening in sarcomas and should be collected. In this regard, a prospective registry and retrospective collection of TRK fusion sarcoma cases would be valuable and a study is planned in Spain and France where all soft tissue sarcomas will be prospectively screened with pan-TRK IHC, with positive cases then confirmed by MPS.

CLINICAL MANAGEMENT OF TRK FUSION SARCOMAS

The labeled indications for larotrectinib (FDA and EMA) and entrectinib (FDA) include patients for whom surgery is likely to result in severe morbidity or who have no satisfactory alternative therapy. Therefore, the advantages and disadvantages of TRK inhibitors compared with other available therapies should be discussed by the patient and the treating physician.

In addition to the overall efficacy of TRK inhibitors described earlier (Table 2), efficacy of neoadjuvant larotrectinib therapy has also been demonstrated in situations where surgery would otherwise result in life-changing operations (e.g. amputation). Five children with locally advanced TRK fusion sarcomas (three with infantile fibrosarcomas and two with other soft tissue sarcomas) achieved a partial response to neoadjuvant larotrectinib and underwent resection after a median of six treatment cycles. Resections were R0 (negative resection margins with no tumor at the inked resection margin) in three patients, R1 (microscopic residual tumor at the resection margin) in one patient and R2 (incomplete resection with macroscopic residual tumor) in one patient. Three patients achieved complete or near-complete pathological responses and at last follow-up remained disease-free 7–15 months after surgery.⁶⁴ While these data are encouraging, the question of if and when to discontinue TRK inhibitor therapy following a complete response still remains.

For patients with metastatic disease requiring systemic therapy, treatment with larotrectinib or entrectinib is approved after failure of standard therapies and may be valuable after standard first-line treatment given the rapid, durable responses and tolerability observed. In clinical trials of larotrectinib and entrectinib, responses were typically observed at the time of the first protocol-mandated tumor assessment, and pseudo-progression is uncommon with these therapies; therefore, it may be possible to quickly evaluate treatment response. However, it should be noted that no data exist for larotrectinib or entrectinib compared or

combined with standard systemic cytotoxic therapies. Furthermore, the long-term safety profile of TRK inhibitors remains unknown and requires further study.

NTRK gene fusions have been shown to persist in tumors over time,⁶⁰ suggesting that they remain the dominant oncogenic driver over the course of different treatments. This provides the rationale for a sequential TRK inhibitor treatment approach in patients with TRK fusion cancer, similar to current practice in oncogene-addicted (e.g. EGFR, ALK) NSCLC. The next-generation TRK inhibitors selitrectinib and repotrectinib have shown encouraging activity in patients who had progressed on larotrectinib or entrectinib due to acquired resistance mutations in the TRK kinase domain, including patients with sarcoma.^{65–67}

SUMMARY

The emergence of *NTRK* gene fusions as clinically actionable biomarkers marks a new era in precision oncology, with the tumor-agnostic approvals of larotrectinib and entrectinib representing milestones in drug development. TRK inhibitors provide new personalized treatment options with the potential to extend survival and improve quality of life in some patients with sarcoma harboring *NTRK* gene fusions. Integrating *NTRK* fusion testing into the current diagnostic workup of patients with sarcoma is particularly challenging due to the rarity of this biomarker. Here, we propose a diagnostic strategy to address this that considers disease stage and histologic and molecular subtypes to facilitate routine testing for TRK expression and subsequent testing for *NTRK* gene fusions.

Routine genome-wide MPS in sarcomas may not currently be cost-effective due to the small number of additional genomic alterations to be tested. However, IHC provides a valuable pre-screening tool and focused MPS panels, such as those that detect *NTRK* gene fusions and other key gene fusions in parallel, are particularly relevant for sarcomas. Further research is necessary to fully establish the sensitivity and specificity of pan-TRK IHC. Furthermore, multinational comparative studies are encouraged to increase the reproducibility of MPS assays. Finally, prospective studies will be essential to determine the frequency of *NTRK* gene fusions in different sarcoma subtypes and correlation with morphological, biological, and clinical features in order to better inform the optimal approach to *NTRK* gene fusion screening.

ACKNOWLEDGEMENTS

Under the authors' conceptual guidance, medical writing support was provided by Michael Sheldon, PhD and editorial support was provided by Annabel Ola, MSc, both of Scion, London, UK, according to Good Publication Practice guidelines and supported by an independent grant from Bayer HealthCare Pharmaceuticals, Inc.

FUNDING

GDD was supported in part by the Ludwig Center at Harvard; the Dr Miriam and Sheldon G. Adelson Medical Research Foundation; and the Pan Mass Challenge (no grant numbers). IMS is supported by the National Institutes of Health/National Cancer Institute (grant number K08 CA241085). JYB was supported by NetSARC (INCA & DGOS) and RREPS (INCA & DGOS), RESOS (INCA & DGOS), EURACAN (EC 739521), LYRICAN (INCA-DGOS-INSERM 12563), LabEx DEvweCAN (ANR-10-LABX-0061), Institut Convergence PLASCAN (17-CONV-0002), RHU4 DEPGYN (ANR-18-RHUS-0009).

DISCLOSURE

KB has received consultant fees from Bayer and Merck, and research support from Bayer, Merck, and Eli Lilly. GDD discloses scientific consultancy with sponsored research to Dana-Farber from Bayer, Pfizer, Novartis, Roche/Genentech, Epizyme, LOXO Oncology, AbbVie, GSK, Janssen, Pharma-Mar, ZioPharm, Daiichi Sankyo, Adaptimmune, and Mirati; scientific consultancy for GSK, EMD Serono, Sanofi, ICON plc, WCG/Arsenal Capital, Polaris Pharmaceuticals, MJ Hennessy/OncLive, C4 Therapeutics, Synlogic, and MED-SCAPE; consultant/SAB member with minor equity holding for G1 Therapeutics, Caris Life Sciences, Champions Biotechnology, Bessor Pharma, Erasca Pharmaceuticals, RELAY Therapeutics, and Caprion/HistoGeneX; board of directors member and scientific advisory board consultant with minor equity for Blueprint Medicines, Merrimack Pharmaceuticals (ended Oct 2019), and Translate BIO; royalties from Novartis to Dana-Farber for use of patent of imatinib in GIST; non-financial interests with McCann Health, Alexandria Real Estate Equities, and AACR Science Policy and Government Affairs Committee (Chair). JD discloses advisory/consultancy roles for Amgen, Novartis, Lilly, GSK, Pierre Fabre, and Eisai; institutional research funding from Novartis, Lilly, GSK, Roche/Genentech, BMS, AstraZeneca, and BeiGene. PH discloses consultancy fees from Roche and Pfizer, and research support from Novartis. HJ has a co-appointment at Orion Pharma, has received fees from Neutron Therapeutics, and owns stocks of Orion Pharma and Sartar Therapeutics. YKK discloses consultancy for Taiho, Ono, Merck, Daehwa, BMS, Astellas, Zymeworks, ALX ONCOLOGY, Amgen, Novartis, MacroGenics, and Surface Oncology. SP discloses grant support from Blueprint Medicines and Hutchison MediPharma; consultancy for Daiichi Sankyo, Epizyme, Dova, Decimera, Bayer, and Immune Design. FPL discloses advisory/consultancy roles for Bayer and Roche, and institutional research grants from Bayer. PR has received honoraria for lectures and advisory boards from Novartis, MSD, Roche, BMS, Sanofi, Merck, Amgen, Pfizer, Pierre Fabre, and Blueprint Medicines, outside the scope of this report. WDT discloses advisory/consultancy roles for Lilly, EMD Serono, Eisai, Janssen, Immune Design, Daiichi Sankyo, Blueprint Medicines, LOXO Oncology, GSK, Agios Pharmaceuticals, NanoCarrier, Deciphera, Certis Oncology Solutions, and Atropos Therapeutics; patent for CDK4 inhibitor companion diagnostic (14/854 329) pending to MSKCC/SKI; stock ownership in Certis Oncology Solutions and Atropos Therapeutics; participation in FDA ODAC meeting for pexidartinib. DT is the CEO of a non-profit company, Omico, which undertakes precision oncology activities across Australia. He has received honoraria or consultant fees from Roche, Pfizer, Bayer, AstraZeneca, Merck, and the Maine Cancer Genome Initiative. He has received research support from Roche, Pfizer, Bayer, AstraZeneca, Amgen, Eisai, Illumina, and Sun Pharma. JZ discloses honoraria from Pfizer, Merck Serono, Specialized Therapeutics, Targovax, Halozyme, Gilead Sciences, and Bayer; advisory/consultancy roles for Pfizer, Merck Serono, Targovax, MSD, Sirtex Medical, Halozyme, Lipotek, Novella, and Khloris Biosciences; institutional research funding from Bayer, Merck Serono, Roche, BMS, Pfizer, AstraZeneca, Specialized Therapeutics, Baxalta/Shire, Lilly, Boehringer-Ingelheim, and MSD; travel/accommodation/expenses from Merck Serono, AstraZeneca, MSD, Deciphera, and Sirtex; shareholder/stockholder/stock options in GW Pharmaceuticals, Aimmune, Vertex, Bluebird Bio, Alnylam, BioMarin, Sage Therapeutics, Dova Pharmaceuticals, Therapeutics MD, Juno Therapeutics, Kite Pharma, Kiadis Pharma, CSL Ltd, Cochlear, Amarin, Freq Therapeutics, Global Blood Therapeutics, Gilead, uniQure, Sangamo, Acceleron, Zogenix, Myovant Science, and Khloris Biosciences; board of directors for Praxis Australia; non-remunerated activities for Australian Clinical Trials Alliance (Chair), National Oncology Alliance (co-Chair), and All.Can Australia (co-Chair). All other authors have declared no conflicts of interest.

REFERENCES

1. Board WCoTE. Soft Tissue and Bone Tumours: WHO Classification of Tumours. 5th ed. France: Iarc; 2020.
2. Siegel RL, Miller KD, Jemal A. Cancer statistics, 2020. *CA Cancer J Clin.* 2020;70:7–30. [PubMed: 31912902]
3. Dangoor A, Seddon B, Gerrand C, et al. UK guidelines for the management of soft tissue sarcomas. *Clin Sarcoma Res.* 2016;6:20. [PubMed: 27891213]
4. Harris SJ, Maruzzo M, Thway K, et al. Metastatic soft tissue sarcoma, an analysis of systemic therapy and impact on survival. *J Clin Oncol.* 2015;33:10545.
5. Maki RG, Wathen JK, Patel SR, et al. Randomized phase II study of gemcitabine and docetaxel compared with gemcitabine alone in patients with metastatic soft tissue sarcomas: results of sarcoma alliance for research through collaboration study 002 [corrected]. *J Clin Oncol.* 2007;25:2755–2763. [PubMed: 17602081]
6. Corless CL, Fletcher JA, Heinrich MC. Biology of gastrointestinal stromal tumors. *J Clin Oncol.* 2004;22:3813–3825. [PubMed: 15365079]
7. Wardelmann E, Pauls K, Merkelbach-Bruse S, et al. Gastrointestinal stromal tumors carrying PDGFRalpha mutations occur preferentially in the stomach and exhibit an epithelioid or mixed phenotype. *Verh Dtsch Ges Pathol.* 2004;88:174–183. [PubMed: 16892550]
8. Corless CL, Schroeder A, Griffith D, et al. PDGFRA mutations in gastrointestinal stromal tumors: frequency, spectrum and in vitro sensitivity to imatinib. *J Clin Oncol.* 2005;23:5357–5364. [PubMed: 15928335]

9. Duensing A, Medeiros F, McConarty B, et al. Mechanisms of oncogenic KIT signal transduction in primary gastrointestinal stromal tumors (GISTs). *Oncogene*. 2004;23:3999–4006. [PubMed: 15007386]
10. Gastrointestinal Stromal Tumor Meta-Analysis Group. Comparison of two doses of imatinib for the treatment of unresectable or metastatic gastrointestinal stromal tumors: a meta-analysis of 1,640 patients. *J Clin Oncol*. 2010;28:1247–1253. [PubMed: 20124181]
11. Heinrich MC, Maki RG, Corless CL, et al. Primary and secondary kinase genotypes correlate with the biological and clinical activity of sunitinib in imatinib-resistant gastrointestinal stromal tumor. *J Clin Oncol*. 2008;26:5352–5359. [PubMed: 18955458]
12. Cocco E, Scaltriti M, Drilon A. NTRK fusion-positive cancers and TRK inhibitor therapy. *Nat Rev Clin Oncol*. 2018;15:731–747. [PubMed: 30333516]
13. Amatu A, Sartore-Bianchi A, Bencardino K, et al. Tropomyosin receptor kinase (TRK) biology and the role of NTRK gene fusions in cancer. *Ann Oncol*. 2019;30:viii5–viii15.
14. Cunningham ME, Greene LA. A function-structure model for NGF-activated TRK. *EMBO J*. 1998;17:7282–7293. [PubMed: 9857185]
15. Greco A, Villa R, Fusetti L, et al. The Gly571Arg mutation, associated with the autonomic and sensory disorder congenital insensitivity to pain with anhidrosis, causes the inactivation of the NTRK1/nerve growth factor receptor. *J Cell Physiol*. 2000;182:127–133. [PubMed: 10567924]
16. Indo Y, Tsuruta M, Hayashida Y, et al. Mutations in the TRKA/NGF receptor gene in patients with congenital insensitivity to pain with anhidrosis. *Nat Genet*. 1996;13:485–488. [PubMed: 8696348]
17. Klein R, Smeyne RJ, Wurst W, et al. Targeted disruption of the *trkB* neurotrophin receptor gene results in nervous system lesions and neonatal death. *Cell*. 1993;75:113–122. [PubMed: 8402890]
18. Xu B, Goulding EH, Zang K, et al. Brain-derived neurotrophic factor regulates energy balance downstream of melanocortin-4 receptor. *Nat Neurosci*. 2003;6:736–742. [PubMed: 12796784]
19. Yeo GSH, Connie Hung C-C, Rochford J, et al. A de novo mutation affecting human *TrkB* associated with severe obesity and developmental delay. *Nat Neurosci*. 2004;7:1187–1189. [PubMed: 15494731]
20. Cordon-Cardo C, Tapley P, Jing SQ, et al. The *trk* tyrosine protein kinase mediates the mitogenic properties of nerve growth factor and neurotrophin-3. *Cell*. 1991;66:173–183. [PubMed: 1649007]
21. Vaishnavi A, Le AT, Doebele RC. TRKking down an old oncogene in a new era of targeted therapy. *Cancer Discov*. 2015;5:25–34. [PubMed: 25527197]
22. Okamura R, Boichard A, Kato S, et al. Analysis of NTRK alterations in pan-cancer adult and pediatric malignancies: implications for NTRK-targeted therapeutics. *JCO Precis Oncol*. 2018;2018. 10.1200/PO.18.00183.
23. Amatu A, Sartore-Bianchi A, Siena S. NTRK gene fusions as novel targets of cancer therapy across multiple tumour types. *ESMO Open*. 2016;1:e000023. [PubMed: 27843590]
24. Kummar S, Lassen UN. TRK inhibition: a new tumor-agnostic treatment strategy. *Target Oncol*. 2018;13:545–556. [PubMed: 30276762]
25. Knezevich SR, McFadden DE, Tao W, et al. A novel ETV6-NTRK3 gene fusion in congenital fibrosarcoma. *Nat Genet*. 1998;18:184–187. [PubMed: 9462753]
26. Davis JL, Lockwood CM, Albert CM, et al. Infantile NTRK-associated mesenchymal tumors. *Pediatr Dev Pathol*. 2018;21:68–78. [PubMed: 28683589]
27. Chiang S, Cotzia P, Hyman DM, et al. NTRK fusions define a novel uterine sarcoma subtype with features of fibrosarcoma. *Am J Surg Pathol*. 2018;42:791–798. [PubMed: 29553955]
28. Haller F, Knopf J, Ackermann A, et al. Paediatric and adult soft tissue sarcomas with NTRK1 gene fusions: a subset of spindle cell sarcomas unified by a prominent myopericytic/haemangiopericytic pattern. *J Pathol*. 2016;238:700–710. [PubMed: 26863915]
29. Agaram NP, Zhang L, Sung YS, et al. Recurrent NTRK1 gene fusions define a novel subset of locally aggressive lipofibromatosis-like neural tumors. *Am J Surg Pathol*. 2016;40:1407–1416. [PubMed: 27259011]
30. Suurmeijer AJ, Dickson BC, Swanson D, et al. The histologic spectrum of soft tissue spindle cell tumors with NTRK3 gene rearrangements. *Genes Chromosomes Cancer*. 2019;58:739–746. [PubMed: 31112350]

31. Suurmeijer AJH, Dickson BC, Swanson D, et al. A novel group of spindle cell tumors defined by S100 and CD34 co-expression shows recurrent fusions involving RAF1, BRAF, and NTRK1/2 genes. *Genes Chromosomes Cancer*. 2018;57:611–621. [PubMed: 30276917]
32. Suurmeijer AJH, Kao YC, Antonescu CR. New advances in the molecular classification of pediatric mesenchymal tumors. *Genes Chromosomes Cancer*. 2019;58:100–110. [PubMed: 30187985]
33. Drilon A TRK inhibitors in TRK fusion-positive cancers. *Ann Oncol*. 2019;30:viii23–viii30.
34. Doebele RC, Davis LE, Vaishnavi A, et al. An oncogenic NTRK fusion in a patient with soft-tissue sarcoma with response to the tropomyosin-related kinase inhibitor LOXO-101. *Cancer Discov*. 2015;5:1049–1057. [PubMed: 26216294]
35. Ghilardi JR, Freeman KT, Jimenez-Andrade JM, et al. Administration of a tropomyosin receptor kinase inhibitor attenuates sarcoma-induced nerve sprouting, neuroma formation and bone cancer pain. *Mol Pain*. 2010;6:87. [PubMed: 21138586]
36. Vitrakvi. Summary of product characteristics. Available at https://www.ema.europa.eu/en/documents/product-information/vitrakvi-epar-product-information_en.pdf. Accessed September 19, 2020.
37. Vitrakvi prescribing information. Available at https://www.accessdata.fda.gov/drugsatfda_docs/label/2018/211710s000lbl.pdf. Accessed September 19, 2020.
38. Drilon A, Laetsch TW, Kummar S, et al. Efficacy of larotrectinib in TRK fusion-positive cancers in adults and children. *N Engl J Med*. 2018;378: 731–739. [PubMed: 29466156]
39. Hong DS, DuBois SG, Kummar S, et al. Larotrectinib in patients with TRK fusion-positive solid tumours: a pooled analysis of three phase 1/2 clinical trials. *Lancet Oncol*. 2020;21:531–540. [PubMed: 32105622]
40. Drilon A, DuBois SG, Farago AF, et al. Activity of larotrectinib in TRK fusion cancer patients with brain metastases or primary central nervous system tumors. *J Clin Oncol*. 2019;37:2006.
41. Doz F, Geoerger B, DuBois SG, et al. RARE-45. Activity of larotrectinib in TRK fusion cancer patients with primary central nervous system tumors. *Neuro-Oncology*. 2019;21:vi231.
42. Kummar S, Mascarenhas L, Geoerger B, et al. Patient-reported outcomes from two global multicenter clinical trials of children and adults with tropomyosin receptor kinase (TRK) fusion cancer receiving larotrectinib. *J Clin Oncol*. 2019;37:6602.
43. Demetri G, Albert CM, Tan DSW, et al. Larotrectinib efficacy and safety in patients with TRK fusion sarcomas. *Connective tissue oncology society (CTOS)*. Final program 2019, p40. Available at <https://www.ctos.org/Portals/0/PDF/2019%20CTOS%20Final%20Program.pdf>. Accessed September 19, 2020.
44. Anderson D, Ciomei M, Banfi P, et al. 310 inhibition of Trk-driven tumors by the pan-Trk inhibitor RXDX-101. *Eur J Cancer*. 2014;50:101.
45. Rozlytrek prescribing information. Available at https://www.accessdata.fda.gov/drugsatfda_docs/label/2019/212725s000lbl.pdf. Accessed September 19, 2020.
46. Doebele RC, Drilon A, Paz-Ares L, et al. Entrectinib in patients with advanced or metastatic NTRK fusion-positive solid tumours: integrated analysis of three phase 1–2 trials. *Lancet Oncol*. 2020;21:271–282. [PubMed: 31838007]
47. Liu SV, Paz-Ares L, Hu J, et al. Entrectinib in NTRK fusion-positive sarcoma: integrated analysis of patients enrolled in STARTRK-2, STARTRK-1 AND ALKA-372–001. *Connective tissue oncology society (CTOS)*. Final program 2019, p41. Available at <https://www.ctos.org/Portals/0/PDF/2019%20CTOS%20Final%20Program.pdf>. Accessed September 19, 2020.
48. Wong D, Yip S, Sorensen PH. Methods for identifying patients with tropomyosin receptor kinase (TRK) fusion cancer. *Pathol Oncol Res*. 2020;26:1385–1399. [PubMed: 31256325]
49. Penault-Llorca F, Rudzinski ER, Sepulveda AR. Testing algorithm for identification of patients with TRK fusion cancer. *J Clin Pathol*. 2019;72: 460–467. [PubMed: 31072837]
50. Davis JL, Lockwood CM, Stohr B, et al. Expanding the spectrum of pediatric NTRK-rearranged mesenchymal tumors. *Am J Surg Pathol*. 2018;43:435–445.
51. Gatalica Z, Xiu J, Swensen J, Vranic S. Molecular characterization of cancers with NTRK gene fusions. *Mod Pathol*. 2018;32:147–153. [PubMed: 30171197]

52. Solomon JP, Linkov I, Rosado A, et al. NTRK fusion detection across multiple assays and 33,997 cases: diagnostic implications and pitfalls. *Mod Pathol*. 2020;33:38–46. [PubMed: 31375766]
53. Solomon JP, Benayed R, Hechtman JF, Ladanyi M. Identifying patients with NTRK fusion cancer. *Ann Oncol*. 2019;30:viii16–viii22.
54. Marchio C, Scaltriti M, Ladanyi M, et al. ESMO recommendations on the standard methods to detect NTRK fusions in daily practice and clinical research. *Ann Oncol*. 2019;30:1417–1427. [PubMed: 31268127]
55. Pfarr N, Kirchner M, Lehmann U, et al. Testing NTRK testing: wet-lab and in silico comparison of RNA-based targeted sequencing assays. *Genes Chromosomes Cancer*. 2020;59:178–188. [PubMed: 31652375]
56. Hong DS, Bauer TM, Lee JJ, et al. Larotrectinib in adult patients with solid tumours: a multi-centre, open-label, phase I dose-escalation study. *Ann Oncol*. 2019;30:325–331. [PubMed: 30624546]
57. Gounder MM, Ali SM, Robinson V, et al. Impact of next-generation sequencing (NGS) on diagnostic and therapeutic options in soft-tissue and bone sarcoma. *J Clin Oncol*. 2017;35:11001.
58. Italiano A, Di Mauro I, Rapp J, et al. Clinical effect of molecular methods in sarcoma diagnosis (GENSARC): a prospective, multicentre, observational study. *Lancet Oncol*. 2016;17:532–538. [PubMed: 26970672]
59. Jiao X, Lokker A, Snider J, et al. Co-occurrence of *NTRK* fusions with other genomic biomarkers in cancer patients. *Ann Oncol*. 2019;30:v29–v30.
60. Rosen EY, Goldman DA, Hechtman JF, et al. TRK fusions are enriched in cancers with uncommon histologies and the absence of canonical driver mutations. *Clin Cancer Res*. 2020;26:1624–1632. [PubMed: 31871300]
61. Pavlick D, Schrock AB, Malicki D, et al. Identification of NTRK fusions in pediatric mesenchymal tumors. *Pediatr Blood Cancer*. 2017;64. 10.1002/pbc.26433.
62. Alassiri AH, Ali RH, Shen Y, et al. ETV6-NTRK3 is expressed in a subset of ALK-negative inflammatory myofibroblastic tumors. *Am J Surg Pathol*. 2016;40:1051–1061. [PubMed: 27259007]
63. Stransky N, Cerami E, Schalm S, et al. The landscape of kinase fusions in cancer. *Nat Commun*. 2014;5:4846. [PubMed: 25204415]
64. DuBois SG, Laetsch TW, Federman N, et al. The use of neoadjuvant larotrectinib in the management of children with locally advanced TRK fusion sarcomas. *Cancer*. 2018;124:4241–4247. [PubMed: 30204247]
65. Hyman D, Kummar S, Farago A, et al. Phase I and expanded access experience of LOXO-195 (BAY 2731954), a selective next-generation TRK inhibitor (TRKi). In: Proceedings of the 110th Annual Meeting of the American Association for Cancer Research. Atlanta, GA: AACR; 2019. Abstract CT127.
66. Drilon A, Ou S-HI, Cho BC, et al. Repotrectinib (TPX-0005) is a next-generation ROS1/TRK/ALK inhibitor that potently inhibits ROS1/TRK/ALK solvent-front mutations. *Cancer Discov*. 2018;8:1227–1236. [PubMed: 30093503]
67. Drilon A, Zhai D, Deng W, et al. Repotrectinib, a next generation TRK inhibitor, overcomes TRK resistance mutations including solvent front, gatekeeper and compound mutations. Presented at the AACR Annual Meeting 2019. 3 29-April 3, 2019; Atlanta, GA. Abstract# 4000 2019.
68. Bourgeois JM, Knezevich SR, Mathers JA, Sorensen PH. Molecular detection of the ETV6-NTRK3 gene fusion differentiates congenital fibrosarcoma from other childhood spindle cell tumors. *Am J Surg Pathol*. 2000;24:937–946. [PubMed: 10895816]
69. Bui NQ, Przybyl J, Trabucco SE, et al. A clinico-genomic analysis of soft tissue sarcoma patients reveals CDKN2A deletion as a biomarker for poor prognosis. *Clin Sarcoma Res*. 2019;9:12. [PubMed: 31528332]
70. Chang JC, Zhang L, Drilon AE, et al. Expanding the molecular characterization of thoracic inflammatory myofibroblastic tumors beyond ALK gene rearrangements. *J Thorac Oncol*. 2019;14:825–834. [PubMed: 30550870]

71. Chmielecki J, Bailey M, He J, et al. Genomic profiling of a large set of diverse pediatric cancers identifies known and novel mutations across tumor spectra. *Cancer Res.* 2017;77:509–519. [PubMed: 28069802]
72. Church AJ, Calicchio ML, Nardi V, et al. Recurrent EML4-NTRK3 fusions in infantile fibrosarcoma and congenital mesoblastic nephroma suggest a revised testing strategy. *Mod Pathol.* 2018;31:463–473. [PubMed: 29099503]
73. Croce S, Hostein I, Longacre TA, et al. Uterine and vaginal sarcomas resembling fibrosarcoma: a clinicopathological and molecular analysis of 13 cases showing common NTRK-rearrangements and the description of a COL1A1-PDGFB fusion novel to uterine neoplasms. *Mod Pathol.* 2019;32:1008–1022. [PubMed: 30877273]
74. Shi E, Chmielecki J, Tang CM, et al. FGFR1 and NTRK3 actionable alterations in “Wild-Type” gastrointestinal stromal tumors. *J Transl Med.* 2016;14:339. [PubMed: 27974047]
75. Surrey LF, MacFarland SP, Chang F, et al. Clinical utility of custom-designed NGS panel testing in pediatric tumors. *Genome Med.* 2019;11:32. [PubMed: 31133068]
76. Yamamoto H, Nozaki Y, Kohashi K, et al. Diagnostic utility of pan-Trk immunohistochemistry for inflammatory myofibroblastic tumours. *Histopathology.* 2020;76:774–778. [PubMed: 31578734]
77. Zhu G, Benayed R, Ho C, et al. Diagnosis of known sarcoma fusions and novel fusion partners by targeted RNA sequencing with identification of a recurrent ACTB-FOSB fusion in pseudomyogenic hemangioendothelioma. *Mod Pathol.* 2019;32:609–620. [PubMed: 30459475]
78. Hechtman JF, Benayed R, Hyman DM, et al. Pan-Trk immunohistochemistry is an efficient and reliable screen for the detection of NTRK fusions. *Am J Surg Pathol.* 2017;41:1547–1551. [PubMed: 28719467]
79. Rudzinski ER, Lockwood CM, Stohr BA, et al. Pan-Trk immunohistochemistry identifies NTRK rearrangements in pediatric mesenchymal tumors. *Am J Surg Pathol.* 2018;42:927–935. [PubMed: 29683818]
80. Hung YP, Jo VY, Hornick JL. Immunohistochemistry with a pan-TRK antibody distinguishes secretory carcinoma of the salivary gland from acinic cell carcinoma. *Histopathology.* 2019;75:54–62. [PubMed: 30801752]
81. Xu B, Haroon Al Rasheed MR, Antonescu CR, et al. Pan-Trk immunohistochemistry is a sensitive and specific ancillary tool for diagnosing secretory carcinoma of the salivary gland and detecting ETV6–NTRK3 fusion. *Histopathology.* 2020;76:375–382. [PubMed: 31448442]
82. Feng J, Ebata K, Hansen F, et al. 80PTRK wild-type and fusion protein expression in solid tumors: characterization by immunohistochemistry and in situ hybridization. *Ann Oncol.* 2018;29(suppl_6).
83. Murphy DA, Ely HA, Shoemaker R, et al. Detecting gene rearrangements in patient populations through a 2-step diagnostic test comprised of rapid IHC enrichment followed by sensitive next-generation sequencing. *Appl Immunohistochem Mol Morphol.* 2017;25:513–523. [PubMed: 27028240]

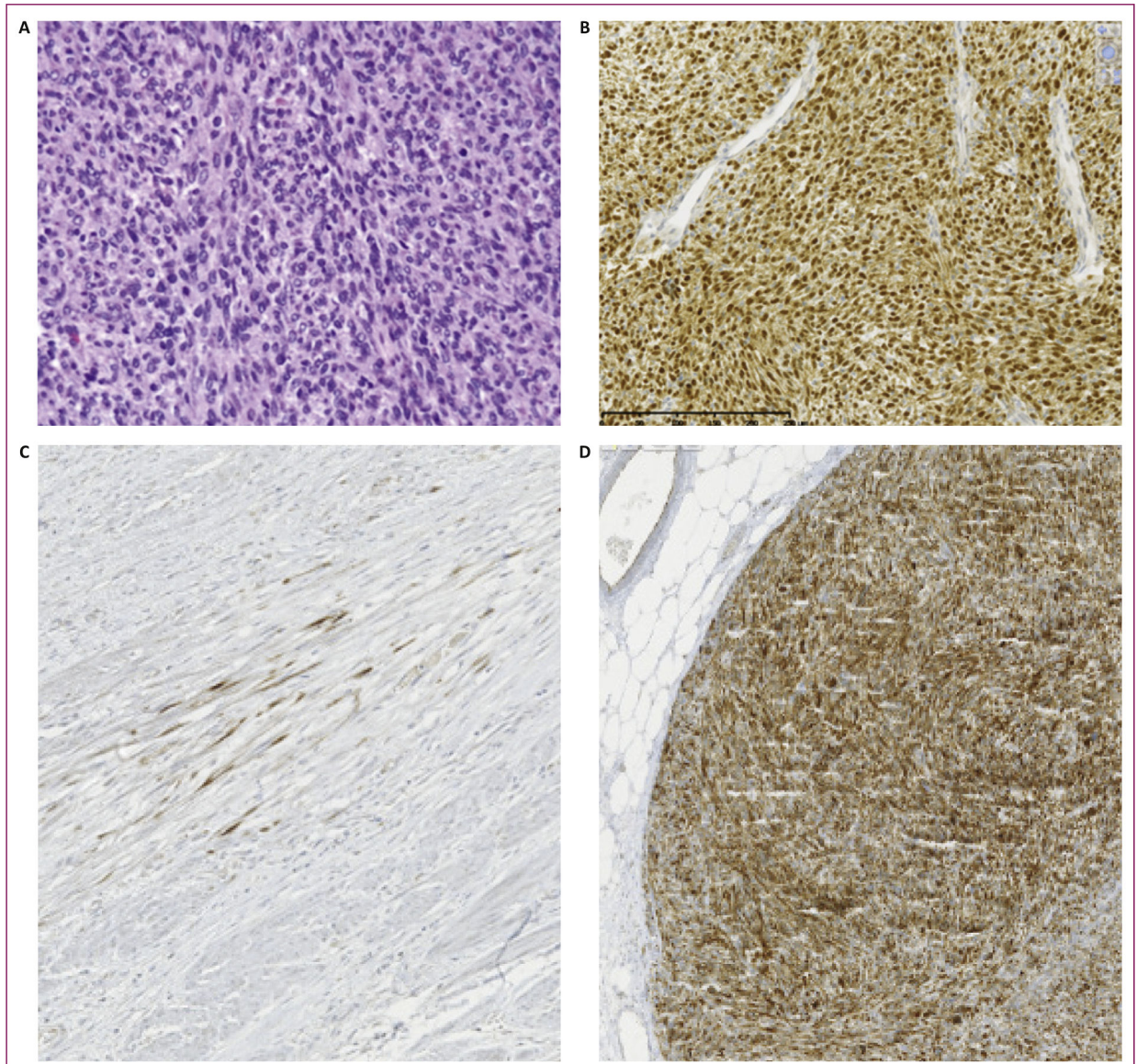

Figure 1. Examples of positive TRK IHC staining.

(A) *ETV6-NTRK3* fusion infantile fibrosarcoma stained by hematoxylin and eosin and (B) pan-TRK IHC with A7H6R clone (Cell Signaling Technology) and ultraView detection. (C) Focal staining in a leiomyosarcoma without *NTRK* gene alterations. (D) Intense staining in a leiomyosarcoma with *NTRK1* copy number gain. IHC, immunohistochemistry; *NTRK*, neurotrophic tyrosine receptor kinase receptor; TRK, tropomyosin receptor kinase.

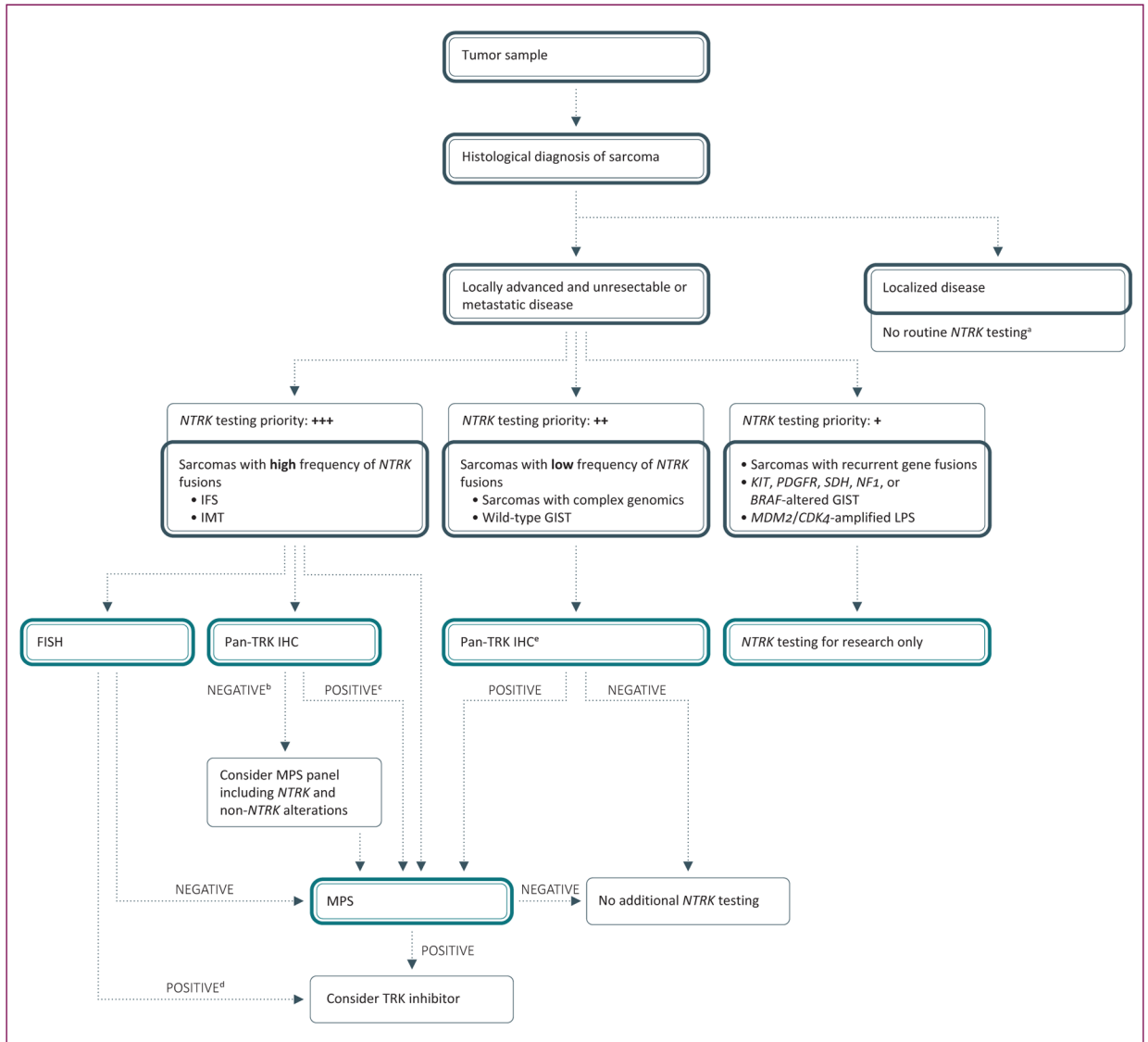

Figure 2. Recommended algorithm for *NTRK* gene fusion testing in sarcomas.

GIST, gastrointestinal stromal tumor; IFS, infantile fibrosarcoma; IHC, immunohistochemistry; IMT, inflammatory myofibroblastic tumor; LPS, liposarcoma; MPS, massive parallel sequencing; *NTRK*, neurotrophic tyrosine receptor kinase; RT-PCR, reverse transcription polymerase chain reaction; TRK, tropomyosin receptor kinase.

^a For patients at high risk of relapse, *NTRK* gene fusion testing might provide clinically actionable information for later in the disease course.

^b If histology is typical then confirmation by MPS is recommended.

^c Treatment may be considered concurrently with confirmatory MPS.

^d Consider parallel validation by MPS or RT-PCR to confirm that fusion is in-frame.

^e Avoid IHC screening in cases with myogenic and neural differentiation due to the high rate of false positivity.

Table 1.

Frequency of *NTRK* gene fusions identified in sarcomas

Study	Testing method	Proportion of <i>NTRK</i> fusions identified	<i>NTRK</i> fusion-positive sarcoma subtypes	<i>NTRK</i> genes and fusion partners involved
Agaram et al. ²⁹	FISH, RNA MPS	71% (10/14)	Lipofibromatosis-like neural tumor	1 <i>TPR-NTRK1</i> 1 <i>TPM3-NTRK1</i> 4 <i>LMNA-NTRK1</i> <i>ETV6-NTRK3</i>
Bourgeois et al. ⁶⁸	RT-PCR	91% (10/11)	IFS	NR
Bui et al. ⁶⁹	Targeted DNA MPS	0.7% (1/152)	Myopericytoma	<i>ETV6-NTRK3</i>
Chang et al. ⁷⁰	Targeted RNA MPS	33% (3/9)	IMT	NR
Chmielecki et al. ⁷¹	Targeted RNA MPS	1% (4/324)	IFS (<i>n</i> = 2), assorted soft tissue sarcoma (<i>n</i> = 1), hemangioma (<i>n</i> = 1), bone sarcoma (<i>n</i> = 1)	<i>SOSTM1-NTRK1</i> (<i>n</i> = 1), other fusions partners NR
Church et al. ⁷²	FISH	96% (25/26)	IFS	<i>NTRK3</i>
Croce et al. ⁷³	Targeted RNA MPS	54% (7/13)	Uterine and vaginal sarcomas resembling fibrosarcoma	6 <i>TPM3-NTRK1</i> , 1 <i>EML4-NTRK3</i>
Gatalica et al. ⁵¹	Targeted RNA MPS	0.4% (2/478)	1 STS (poorly differentiated sarcoma with possible myofibroblastic differentiation), 1 uterine sarcoma (intermediate to high-grade sarcoma of uterine origin, with myxoid stroma and no specific line of differentiation)	1 <i>TPM3-NTRK1</i> , 1 <i>SPECCIL-NTRK3</i>
Rosen et al. ⁶⁰	Targeted RNA MPS	1% (11/944)	Sarcoma NOS [9/770 (1%)], uterine sarcoma [2/174 (1%)]	NR
Shi et al. ⁷⁴	Targeted DNA MPS	0.5% (1/186) overall [4% (1/24) in quad-negative tumors]	GIST	<i>ETV6-NTRK3</i>
Solomon et al. ⁵²	Targeted DNA and/or RNA MPS	0.7% (13/1915)	IFS (<i>n</i> = 2), lipofibromatosis-like neural tumor (<i>n</i> = 2), uterine sarcoma (<i>n</i> = 2), uterine high-grade pleomorphic sarcoma, high-grade spindle cell sarcoma, malignant spindle cell sarcoma, spindle cell sarcoma, angiosarcoma, S-100 positive malignant spindle cell neoplasm, low grade sarcoma (all <i>n</i> = 1)	<i>LMNA-NTRK1</i> (<i>n</i> = 4), <i>TPM3-NTRK1</i> (<i>n</i> = 3), <i>ETV6-NTRK3</i> (<i>n</i> = 2), <i>TPR-NTRK1</i> , <i>TPM4-NTRK3</i> , <i>EEF1A1-NTRK3</i> , <i>PEAR1-NTRK1</i> (all <i>n</i> = 1)
Stransky et al. ⁶³	TCGA RNA-seq dataset	18% (3/17)	IMT	<i>ETV6-NTRK3</i>
Surrey et al. ⁷⁵	Targeted RNA MPS	1% (1/103)	Sarcoma	<i>TPM3-NTRK1</i>
Suurmeijer et al. ³¹	FISH, targeted RNA MPS	4% (2/45)	Sarcomas (other)	1 <i>TFG-NTRK3</i> , 1 <i>RBPMS-NTRK3</i>
Yamamoto et al. ⁷⁶	MPS (TBC), IHC	60% (15/25)	Malignant peripheral nerve sheath tumor-like	8 <i>LMNA-NTRK1</i> , 3 <i>TPM3-NTRK1</i> , 1 <i>SPECCIL-NTRK2</i> , 1 <i>TPR-NTRK1</i> , 2 <i>NTRK1</i> with unknown fusion partners
Zhu et al. ⁷⁷	Targeted RNA MPS	5% (2/40)	IMT	<i>ETV6-NTRK3</i>
		3% (5/184)	Lipofibromatosis-like neural tumor (<i>n</i> = 2), IFS (<i>n</i> = 1), IMT (<i>n</i> = 1), sarcoma NOS (<i>n</i> = 1)	2 <i>ETV6-NTRK3</i> 2 <i>TPM3-NTRK1</i> 1 <i>LMNA-NTRK1</i>

GIST, gastrointestinal stromal tumor; IFS, infantile fibrosarcoma; IHC, immunohistochemistry; IMT, inflammatory myofibroblastic tumor; LPS, liposarcoma; MPS, massive parallel sequencing; NOS, not otherwise specified; NR, not reported; RT-PCR, reverse transcription polymerase chain reaction; STS, soft tissue sarcoma; TCGA, The Cancer Genome Atlas.

Table 2.Efficacy of TRK inhibitors in patients with sarcoma harboring *NTRK* gene fusions^a

	Larotrectinib <i>n</i> = 71 ⁴³	Entrectinib <i>n</i> = 13 ⁴⁷
Objective response rate, %	87 (95% CI 77–94)	46 (95% CI 19–75)
Median duration of response, months	NE (range 1.6+ to 44.2+)	10.3 (95% CI 4.6–15.0)
Median progression-free survival, months	28.3 (95% CI 16.8-NE)	11.0 (95% CI 6.5–15.7)
Median overall survival, months	44.4 (95% CI 44.4-NE)	16.8 (95% CI 10.6–20.9)

CI, confidence interval; MPS, massive parallel sequencing; NE, not estimable; *NTRK*, neurotrophic tyrosine receptor kinase receptor; PCR, polymerase chain reaction; TRK, tropomyosin receptor kinase.

^aIn the larotrectinib clinical trials, *NTRK* gene fusions were detected by local MPS, according to the procedures and analytic pipelines established by each laboratory, or by FISH. All tests were carried out in a Clinical Laboratory Improvement Amendments-certified (or equivalent) laboratory. In the entrectinib clinical trials, *NTRK* gene fusions were detected by central RNA MPS (Trailblaze Pharos, Ignyta, San Diego, CA, USA) or local molecular testing (FISH, quantitative PCR, or DNA or RNA MPS).

Table 3.

Methods of *NTRK* gene fusion testing

	FISH	IHC	RT-PCR	MPS
Advantages	Available in many clinical laboratories Rapid turnaround time Relatively inexpensive	Widely available Rapid turnaround time Inexpensive Allows identification of specific cell types harboring the <i>NTRK</i> fusion	Widely available Rapid turnaround time nexpensive	Allows simultaneous detection of fusions between <i>NTRK1-3</i> and any number of known or novel fusion partner genes
Disadvantages	Requires specific expertise False negativity rate of ~30% Does not distinguish between in-frame and out-of-frame fusion events	Detection of wild-type protein expression, especially in tumors with neural and myogenic differentiation False negativity rate of ~10%; this rate may be higher in tumors harboring <i>NTRK3</i> fusions	Requires knowledge of fusion partner gene sequence Challenging to test for fusions involving multiple <i>NTRK</i> and fusion partner genes in parallel Relatively long turnaround time Relatively expensive	Not routinely conducted in all clinical laboratories DNA MPS may miss <i>NTRK2</i> and <i>NTRK3</i> fusions due to large introns RNA MPS requires high quality RNA Variable detection rates of different panels May identify non-oncogenic <i>NTRK</i> rearrangements

MPS, massive parallel sequencing; *NTRK*, neurotrophic tyrosine receptor kinase receptor.

Table 4.

Commercially available pan-TRK antibodies

Clone	Company	Label	Studies
EPR17341	Abcam	RUO	Hechtman et al. ⁷⁸ Leica Bond 3 (ER2 retrieval, dilution 6 µg/ml) Solomon et al. ⁵² Leica Bond 3 (ER2 retrieval, dilution 6 µg/ml) Gatalica et al. ⁵¹ Ventana Benchmark or Dako Autostainer Rudzinski et al. ⁷⁹ Ventana Benchmark (CC1 retrieval, 1:500 dilution) Hung et al. ⁸⁰ Manual (1/300 dilution) Xu et al. ⁸¹ Leica Bond 3
EPR17341 (prediluted)	Ventana	CE/IVD	Feng et al. ⁸² Ventana assay on dedicated platform
EPR18413	Abcam	RUO	Not reported
C17F1	Cell Signaling Technology	RUO	Murphy et al. ⁸³ Dako Autostainer (dilution 1:25, cocktail with anti-ALK and anti-ROS1 antibodies)
A7H6R	Cell Signaling Technology	RUO	Not reported

All antibodies are rabbit monoclonal and bind to the TRK C-terminal domain.

IVD, *in vitro* diagnostic; TRK, tropomyosin receptor kinase; RUO, research use only.