

a Symptoms of Early Dementia-11 Questionnaire (SED-11Q)

Date (MM/DD/YYYY) / /

Patient Name: Patient ID:

Respondent Name: Relationship:

Respondent-completed / Interview by Name:

How has the patient's daily life been for the last month?
Please answer the following questions by circling the appropriate responses (Exclude any difficulties caused by physical issues, e.g., pain).
Please ask for any help if needed.

He/she talks and asks about the same things repeatedly.	YES	NO	N/A
			Don't know
He/she has become unable to understand the context of facts.	YES	NO	N/A
He/she has become indifferent about clothing and other personal concerns.	YES	NO	N/A
He/she has begun to forget to turn off the faucet and/or close the door, and/or has become unable to clean up properly.	YES	NO	N/A
When doing two things at the same time, he/she forgets one of them.	YES	NO	N/A
He/she has become unable to take medication under proper management.	YES	NO	N/A
He/she has begun to take a longer time to do work (e.g., household chores), which could be done quickly before.	YES	NO	N/A
He/she has become unable to make a plan.	YES	NO	N/A
He/she cannot understand complex topics.	YES	NO	N/A
He/she has become less interested and willing, and stopped hobbies, etc.	YES	NO	N/A
He/she has become more irritable and suspicious than before.	YES	NO	N/A
TOTAL SED-11Q SCORE			
He/she has delusions, e.g., claims to have had valuables stolen.	YES	NO	N/A
He/she has illusions, e.g., sees something that isn't there.	YES	NO	N/A

If the answer is 'yes' to either of these 2 questions, then a more comprehensive medical consultation is recommended.

(For legend see next page.)

Results

Demographic data are shown in table 1. A higher score indicates more severe symptoms. The caregiver assessments were 2.46 ± 1.85 (mean \pm SD) in CDR 0.5, 6.36 ± 3.02 in CDR 1, and 9.00 ± 1.14 in CDR 2. Scores in CDR 2 were significantly higher than those in CDR 1, and those in CDR 1 were significantly higher than those in CDR 0.5. The patient assessments were 2.00 ± 1.78 in CDR 0.5, 2.55 ± 2.33 in CDR 1, and 1.33 ± 2.46 in CDR 2; there was no significant difference among the 3 groups. The discrepancy was 0.46 ± 1.61 in CDR 0.5, 3.81 ± 3.95 in CDR 1, and 7.67 ± 2.87 in CDR 2 (table 1). Concerning discrepancy, the caregiver assessment was significantly higher than the patient assessment in the CDR 1 and CDR 2 groups ($p < 0.001$ in both groups), but not in the CDR 0.5 group ($p = 0.641$). The discrepancy was significantly different among the groups ($p < 0.001$, fig. 2).

A correlation of the SED-11Q and the AQ-D was conducted with 43 pairs, and the scores of the evaluation using the SED-11Q were significantly correlated with those using the AQ-D: patient scores ($r = 0.549$, $p < 0.001$), caregiver scores ($r = 0.646$, $p < 0.001$), and discrepancy scores ($r = 0.669$, $p < 0.001$).

The correlation coefficients with DBD were $r = 0.132$ ($p = 0.236$) in patient scores, $r = 0.524$ ($p < 0.001$) in caregiver scores, and $r = 0.349$ ($p = 0.001$) in discrepancy scores. The correlation coefficients with GDS were $r = 0.561$ ($p < 0.001$) in patient scores, $r = -0.092$ ($p =$

b How do you feel?

Date (MM/DD/YYYY) / / ID:

Name: / /

Respondent-completed / Interview by Name:

How has your daily life been for the last month?
 Please answer the following questions by circling the appropriate responses (Exclude any difficulties caused by physical issues, e.g., pain).
 Please ask for any help if needed.

You talk and ask about the same things repeatedly.	YES	NO	N/A
			Don't know
You have become unable to understand the context of facts.	YES	NO	N/A
You have become indifferent about clothing and other personal concerns.	YES	NO	N/A
You have begun to forget to turn off the faucet and/or close the door, and/or have become unable to clean up properly.	YES	NO	N/A
When doing two things at the same time, you forget one of them.	YES	NO	N/A
You have become unable to take medication under proper management.	YES	NO	N/A
You have begun to take a longer time to do work (e.g., household chores), which could be done quickly before.	YES	NO	N/A
You have become unable to make a plan.	YES	NO	N/A
You cannot understand complex topics.	YES	NO	N/A
You have become less interested and willing, and stopped hobbies, etc.	YES	NO	N/A
You have become more irritable and suspicious than before.	YES	NO	N/A

TOTAL SED-11Q SCORE

Fig. 1. SED-11Q (a) and SED-11Qp (b). The SED-11Qp asks the same questions as the SED-11Q. However, the title was changed to avoid using the word 'dementia'. 'Patient Name' and 'Patient ID' were changed to 'Name' and 'ID'. Two additional questions about delusions and illusions in SED-11Q were not included in the SED-11Qp. The questionnaires can be completed by interview.

Table 1. Demographic data

	CDR 0.5 (n = 13)	CDR 1 (n = 73)	CDR 2 (n = 21)
Age, years	73.4±5.3	80.3±5.9	83.4±5.9
Gender (male/female)	8/5	26/47	7/14
MMSE	27.4±1.7	20.0±4.4	13.6±4.8
SED-11Q			
Caregivers	2.46±1.85	6.36±3.02	9.00±1.14
Patients	2.00±1.78	2.55±2.33	1.33±2.46
Discrepancy	0.46±1.61	3.81±3.95	7.67±2.87

With the exception of gender (number of patients) values represent mean ± SD. Values in parentheses represent the number of patients in the groups. The ages were significantly different between the groups (p < 0.001).

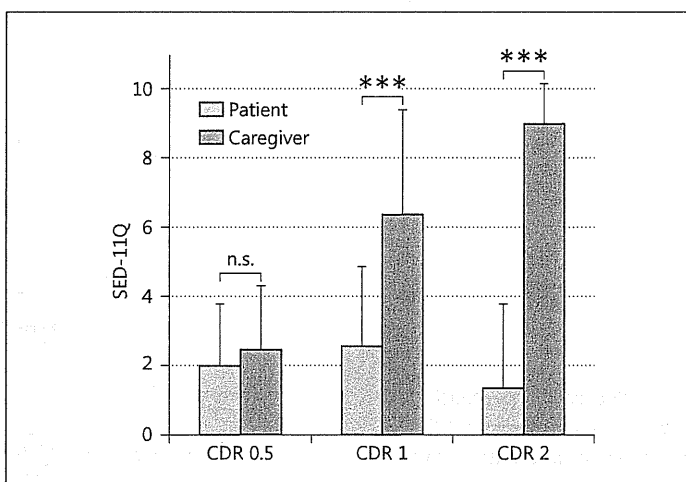

Fig. 2. Scores of the SED-11Q. A higher score indicates more severe symptoms. Caregiver assessments, which were regarded as the objective standard of patient dysfunction, increased as the disease progressed, whereas patient assessments were not significantly different among the 3 stages. The discrepancy between caregiver and patient scores indicated the severity of anosognosia. In the CDR 0.5 group, there was no significant difference, which suggested that patients retain self-awareness of the disease. In the CDR 1 and 2 groups, the caregiver assessment was significantly higher than the patient assessment, and the discrepancy was larger in the CDR 2 than in the CDR 1 group. *** $p < 0.001$.

0.538) in caregiver scores, and $r = -0.401$ ($p = 0.005$) in discrepancy scores. An analysis of subitems was conducted with patients in CDR 1 (fig. 3). Figure 3 shows the ratio of each item in CDR 1: both caregiver and patient aware, caregiver aware and patient unaware (anosognosia or hyponosognosia), caregiver unaware and patient aware (hypernosognosia), and both caregiver and patient unaware. The ratios of cases where patients were aware and caregivers were unaware were 9.6% in difficulties in cleaning up, 12.3% in forgetting one of two items, and 12.3% in time-consuming behavior.

Discussion

The present study showed that a short questionnaire based upon SED-11Q could reliably evaluate anosognosia in AD. This shows that the SED-11Q can serve a dual purpose in the clinical setting: caregiver assessment is useful for early detection of undiagnosed dementia, and the discrepancy between caregiver and patient assessment indicates the severity of anosognosia.

Anosognosia increases in severity with disease progression, as reported in previous studies [1, 2, 10]. In CDR 0.5, the discrepancy of the assessment between patient and caregiver was controversial [22–24], but this discrepancy was not significant in the current study.

Regarding BPSD, caregiver scores were moderately correlated with BPSD scores measured by the DBD. The correlations suggested that BPSD would be more severe as deficits become prominent in multiple domains in CDR 1. It is pointless to alert patients to their deficits, because decreased self-awareness of their deficits is one of the characteristic symptoms related to degeneration in AD. As previous studies suggested, caregivers who try to understand the meaning behind patients' words and action could be more successful at

Fig. 3. The ratio (percentile) is shown for each item in CDR 1: both caregiver and patient aware (Cg+ Pt+), caregiver aware and patient unaware (anosognosia or hyponosognosia, Cg+ Pt-), caregiver unaware and patient aware (hypernosognosia, Cg- Pt+), and both caregiver and patient unaware (Cg- Pt-). The ratios of cases in which patients were aware and caregivers were unaware were 9.6% in difficulties in cleaning up, 12.3% in forgetting one of two items, and 12.3% in time-consuming behavior.



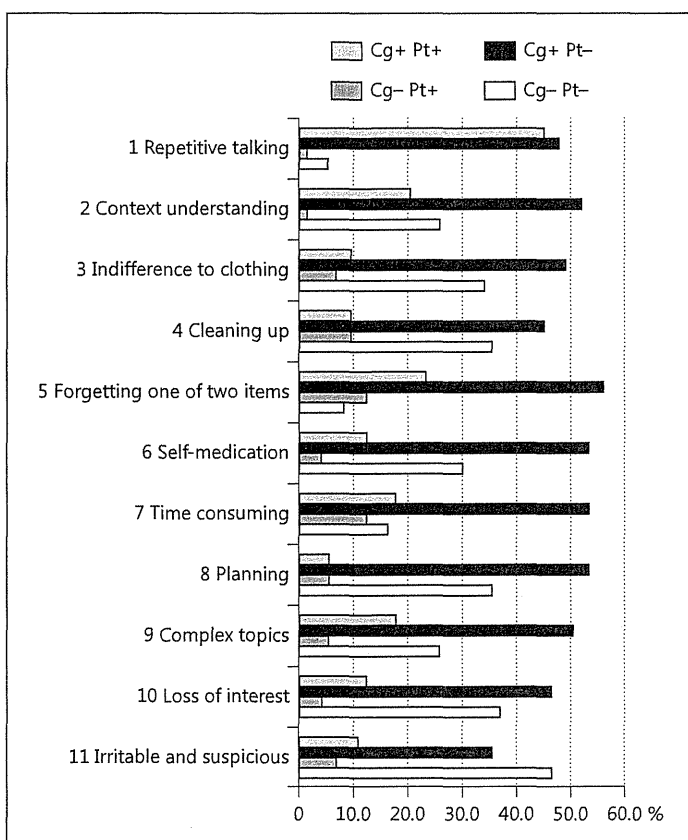

reducing BPSD; it is an efficient strategy for caregivers to accept the patients' perspectives, even when their behaviors are problematical [9, 25].

The SED-11Q serves as a coping resource to encourage families to understand and accept the patients' perspectives. A visual comparison of what was written by both patients and caregivers can have a positive effect on caregivers; many caregivers renewed their awareness regarding patients' thoughts and feelings, when they saw the completed questionnaire of the patients. Caregivers are also expected to notice that patients might feel distressed by the self-awareness of deficits even though the awareness is partial and insufficient. The depressive mood in patients measured by GDS was modestly correlated with patient assessments, agreeing with previous studies which reported that patient complaints of cognitive deficits are correlated with depressive symptoms rather than with cognitive decline [5, 26, 27]. On counseling, each item should be considered respectively. There could be some activities or functions that patients worry about more than caregivers, hypernosognosia, although generally patients had partial and/or insufficient awareness of their deficits. As shown in figure 3, there were certain deficits of hypernosognosia that were noticed by the patients but not by the caregivers: 9.6% in difficulties in cleaning up, 12.3% in forgetting one of two items, and 12.3% in time-consuming behavior. It becomes difficult for those in CDR 1 to function independently, even if compensatory strategies are employed. A deficit in cleaning up is a typical behavior of demented individuals with attentional decline. Forgetting one of two items and time-consuming behaviors are characteristic in those with difficulties in executive function. Such hypernosognosia should be carefully examined to understand what the patients feel distressed about. If the caregivers feel empathy for the patients' distress, the patients

would feel appreciated and respected and they might be less likely to act out their frustrations in an inappropriate manner.

Nondemented subjects with depression tend to have higher marks than their caregivers. For example, one typical subject with depression, who is not included in the current study, had a score of 7 of 11, while his spouse had a score of 2 of 11 (GDS 11/15, which suggested severe depression; MMSE 29/30). The SED-11Q could serve as a screening tool to differentiate between dementia and depression, and we are now collecting more data for further analysis.

In the present study, the subjects were restricted to AD patients. However, in practical use the SED-11Q can be applied to patients with other types of dementia for the evaluation of anosognosia. In our outpatient setting, we counsel caregivers using the SED-11Q, and interventional effects will be reported.

Acknowledgement

The authors thank all the study participants, Dr. Masamitsu Takatama, Geriatrics Research Institute and Hospital, Maebashi, and Rumi Shinohara and Yuko Tsunoda, Gunma University, Maebashi, for their support. Dr. H. Yamaguchi was supported by a Grant-in-Aid for Scientific Research from the Ministry of Education, Science, Sports, Culture, and Technology, Japan (23300197) and a Grant-in-Aid for Scientific Research (H24-Ninchisho-Ippan-002, H25-Ninchisho-Ippan-008) from the Ministry of Health, Labor, and Welfare, Japan.

References

- 1 Starkstein SE, Chemerinski E, Sabe L, Kuzis G, Petracca G, Teson A, Leiguarda R: Prospective longitudinal study of depression and anosognosia in Alzheimer's disease. *Br J Psychiatry* 1997;171:47–52.
- 2 Vasterling JJ, Seltzer B, Watrous WE: Longitudinal assessment of deficit unawareness in Alzheimer's disease. *Neuropsychiatry Neuropsychol Behav Neurol* 1997;10:197–202.
- 3 Salmon E, Ruby P, Perani D, Kalbe E, Laureys S, Adam S, Collette F: Two aspects of impaired consciousness in Alzheimer's disease. *Prog Brain Res* 2005;150:287–298.
- 4 Clare L, Markova I, Verhey F, Kenny G: Awareness in dementia: a review of assessment methods and measures. *Aging Ment Health* 2005;9:394–413.
- 5 Kashiwa Y, Kitabayashi Y, Narumoto J, Nakamura K, Ueda H, Fukui K: Anosognosia in Alzheimer's disease: association with patient characteristics, psychiatric symptoms and cognitive deficits. *Psychiatry Clin Neurosci* 2005;59:697–704.
- 6 Al-Aloucy MJ, Cotteret R, Thomas P, Volteau M, Benmaou I, Dalla Barba G: Unawareness of memory impairment and behavioral abnormalities in patients with Alzheimer's disease: relation to professional health care burden. *J Nutr Health Aging* 2011;15:356–360.
- 7 Neil W, Bowie P: Carer burden in dementia – assessing the impact of behavioural and psychological symptoms via self-report questionnaire. *Int J Geriatr Psychiatry* 2008;23:60–64.
- 8 Ballard CG, Gauthier S, Cummings JL, Brodaty H, Grossberg GT, Robert P, Lyketsos CG: Management of agitation and aggression associated with Alzheimer disease. *Nat Rev Neurol* 2009;5:245–255.
- 9 Skovdahl K, Kihlgren AL, Kihlgren M: Different attitudes when handling aggressive behaviour in dementia – narratives from two caregiver groups. *Aging Ment Health* 2003;7:277–286.
- 10 Maki Y, Amari M, Yamaguchi T, Nakaaki S, Yamaguchi H: Anosognosia: patients' distress and self-awareness of deficits in Alzheimer's disease. *Am J Alzheimers Dis Other Demen* 2012;27:339–345.
- 11 Mimura M: Memory impairment and awareness of memory deficits in early-stage Alzheimer's disease. *Tohoku J Exp Med* 2008;215:133–140.
- 12 Maki Y, Yamaguchi T, Yamaguchi H: Symptoms of Early Dementia-11 Questionnaire (SED-11Q): a brief informant-operated screening for dementia. *Dement Geriatr Cogn Disord Extra* 2013;3:131–142.
- 13 Morris JC: The Clinical Dementia Rating (CDR): current version and scoring rules. *Neurology* 1993;43:2412–2414.
- 14 Dubois B, Feldman HH, Jacova C, Dekosky ST, Barberger-Gateau P, Cummings J, Delacourte A, Galasko D, Gauthier S, Jicha G, Meguro K, O'Brien J, Pasquier F, Robert P, Rossor M, Salloway S, Stern Y, Visser PJ, Scheltens P: Research criteria for the diagnosis of Alzheimer's disease: revising the NINCDS-ADRDA criteria. *Lancet Neurol* 2007;6:734–746.

- 15 Grundman M, Petersen RC, Ferris SH, Thomas RG, Aisen PS, Bennett DA, Foster NL, Jack CR Jr, Galasko DR, Doody R, Kaye J, Sano M, Mohs R, Gauthier S, Kim HT, Jin S, Schultz AN, Schafer K, Mulnard R, van Dyck CH, Mintzer J, Zamrini EY, Cahn-Weiner D, Thal LJ: Mild cognitive impairment can be distinguished from Alzheimer disease and normal aging for clinical trials. *Arch Neurol* 2004;61:59–66.
- 16 Reisberg B, Ferris SH, Kluger A, Franssen E, Wegiel J, de Leon MJ: Mild cognitive impairment (MCI): a historical perspective. *Int Psychogeriatr* 2008;20:18–31.
- 17 Winblad B, Palmer K, Kivipelto M, Jelic V, Fratiglioni L, Wahlund LO, Nordberg A, Backman L, Albert M, Almkvist O, Arai H, Basun H, Blennow K, de Leon M, DeCarli C, Erkinjuntti T, Giacobini E, Graff C, Hardy J, Jack C, Jorm A, Ritchie K, van Duijn C, Visser P, Petersen RC: Mild cognitive impairment – beyond controversies, towards a consensus: report of the International Working Group on Mild Cognitive Impairment. *J Intern Med* 2004;256: 240–246.
- 18 Baumgarten M, Becker R, Gauthier S: Validity and reliability of the dementia behavior disturbance scale. *J Am Geriatr Soc* 1990;38:221–226.
- 19 Yesavage JA, Brink TL, Rose TL, Lum O, Huang V, Adey M, Leirer VO: Development and validation of a geriatric depression screening scale: a preliminary report. *J Psychiatr Res* 1982;17:37–49.
- 20 Migliorelli R, Teson A, Sabe L, Petracca G, Petracchi M, Leiguarda R, Starkstein SE: Anosognosia in Alzheimer's disease: a study of associated factors. *J Neuropsychiatry Clin Neurosci* 1995;7:338–344.
- 21 Sato J, Nakaaki S, Murata Y, Shinagawa Y, Matsui T, Hongo J, Tatsumi H, Akechi T, Furukawa TA: Two dimensions of anosognosia in patients with Alzheimer's disease: reliability and validity of the Japanese version of the Anosognosia Questionnaire for Dementia (AQ-D). *Psychiatry Clin Neurosci* 2007;61:672–677.
- 22 Kalbe E, Salmon E, Perani D, Holthoff V, Sorbi S, Elsner A, Weisenbach S, Brand M, Lenz O, Kessler J, Lueddecke S, Ortelli P, Herholz K: Anosognosia in very mild Alzheimer's disease but not in mild cognitive impairment. *Dement Geriatr Cogn Disord* 2005;19:349–356.
- 23 Onor ML, Trevisiol M, Negro C, Aguglia E: Different perception of cognitive impairment, behavioral disturbances, and functional disabilities between persons with mild cognitive impairment and mild Alzheimer's disease and their caregivers. *Am J Alzheimers Dis Other Demen* 2006;21:333–338.
- 24 Orfei MD, Varsi AE, Blundo C, Celia E, Casini AR, Caltagirone C, Spalletta G: Anosognosia in mild cognitive impairment and mild Alzheimer's disease: frequency and neuropsychological correlates. *Am J Geriatr Psychiatry* 2010;18:1133–1140.
- 25 Kitwood T, Bredin K: Towards a theory of dementia care: personhood and well-being. *Ageing Soc* 1992;12: 269–287.
- 26 Carr DB, Gray S, Baty J, Morris JC: The value of informant versus individual's complaints of memory impairment in early dementia. *Neurology* 2000;55:1724–1726.
- 27 Pearman A, Storandt M: Predictors of subjective memory in older adults. *J Gerontol B Psychol Sci Soc Sci* 2004; 59:P4–P6.

RESEARCH

Open Access

The type of A β -related neuronal degeneration differs between amyloid precursor protein (APP23) and amyloid β -peptide (APP48) transgenic mice

Ajeet Rijal Upadhaya^{1†}, Frederik Scheibe^{1†}, Irina Kosterin¹, Dorothee Abramowski², Janina Gerth³, Sathish Kumar³, Stefan Liebau⁴, Haruyasu Yamaguchi⁵, Jochen Walter³, Matthias Staufenbiel² and Dietmar Rudolf Thal^{1*}

Abstract

Background: The deposition of the amyloid β -peptide (A β) in the brain is one of the hallmarks of Alzheimer's disease (AD). It is not yet clear whether A β always leads to similar changes or whether it induces different features of neurodegeneration in relation to its intra- and/or extracellular localization or to its intracellular trafficking routes. To address this question, we have analyzed two transgenic mouse models: APP48 and APP23 mice. The APP48 mouse expresses A β ₁₋₄₂ with a signal sequence in neurons. These animals produce intracellular A β independent of amyloid precursor protein (APP) but do not develop extracellular A β plaques. The APP23 mouse overexpresses human APP with the Swedish mutation (KM670/671NL) in neurons and produces APP-derived extracellular A β plaques and intracellular A β aggregates.

Results: Tracing of commissural neurons in layer III of the frontocentral cortex with the Dil tracer revealed no morphological signs of dendritic degeneration in APP48 mice compared to littermate controls. In contrast, the dendritic tree of highly ramified commissural frontocentral neurons was altered in 15-month-old APP23 mice. The density of asymmetric synapses in the frontocentral cortex was reduced in 3- and 15-month-old APP23 but not in 3- and 18-month-old APP48 mice. Frontocentral neurons of 18-month-old APP48 mice showed an increased proportion of altered mitochondria in the soma compared to wild type and APP23 mice. A β was often seen in the membrane of neuronal mitochondria in APP48 mice at the ultrastructural level.

Conclusions: These results indicate that APP-independent intracellular A β accumulation in APP48 mice is not associated with dendritic and neuritic degeneration but with mitochondrial alterations whereas APP-derived extra- and intracellular A β pathology in APP23 mice is linked to dendrite degeneration and synapse loss independent of obvious mitochondrial alterations. Thus, A β aggregates in APP23 and APP48 mice induce neurodegeneration presumably by different mechanisms and APP-related production of A β may, thereby, play a role for the degeneration of neurites and synapses.

Keywords: Intracellular amyloid β -protein, Extracellular amyloid β -protein, Mitochondria, Dendrites, Toxicity, Degeneration

* Correspondence: Dietmar.Thal@uni-ulm.de

†Equal contributors

¹Institute of Pathology - Laboratory of Neuropathology, University of Ulm, Ulm, Germany

Full list of author information is available at the end of the article



Background

The deposition of amyloid A β -peptide (A β) in the human brain and the formation of neurofibrillary tangles (NFTs) are histopathological hallmarks of Alzheimer's disease (AD) [1,2]. Neuron loss, neuritic and synaptic degeneration are seen in addition to A β -plaque deposition and NFT formation and are assumed to represent the morphological correlative of cognitive decline [3-5].

A β is a proteolytic fragment derived from the amyloid precursor protein (APP) by β - and γ -secretase cleavage [6,7]. A β is the major component of extracellular senile plaques in the AD brain [2] and it has been considered to play a central role in AD pathogenesis [8]. In addition to extracellular A β -deposition, intracellular A β occurs in nerve cells in the AD brain [9,10] and in mouse models for AD [11-13]. The role of intracellular A β in neurodegeneration and the development of AD is discussed controversially. Mutant intracellular A β has been shown to induce hippocampal cell loss associated with endoplasmic reticulum stress and mitochondrial alterations in cell culture [14]. Memory impairment in APP-transgenic mice has been observed even after reduction of plaques. In these animals increased levels of intraneuronal A β were reported [15]. The new APP48 mouse model expresses a proenkephalin signal peptide (SPENK)-human wild type A β ₄₂ construct in neurons of the central nervous system (CNS), exhibits intracellular A β -aggregates in neurons in the absence of A β -plaques, and develops CA1 neuron loss and motor deficits [16]. The name APP48 mouse is misleading because A β is produced independent from APP in these mice but we used the name APP48 mouse here because this mouse model was already introduced to the scientific community with this name [16]. Although A β production in APP48 mice differs from APP-derived A β production and does not model AD, APP48 mice allow the analysis of intracellular A β toxicity independent of APP under artificial conditions. The APP23 mouse is an A β -plaque producing mouse model, which overexpresses human APP with the Swedish mutation (KM670/671NL) in CNS neurons. It exhibits dendrite degeneration, loss of CA1 neurons and of asymmetric synapses in the frontocentral cortex [17-19]. In this mouse model A β is generated by proteolytic processing of APP by β - and γ -secretases. It accumulates extracellularly in A β plaques and in intracellular aggregates [13,20]. Together, these mouse models offer the possibility to compare the effect of A β placed into the endoplasmic reticulum and the Golgi apparatus in APP48 mice with A β cleaved from APP in a post-Golgi compartment [21,22] in APP23 mice. Both mice have been demonstrated to express high amounts of the transgene mRNA in neurons of the neocortex and hippocampus in a similar distribution pattern [16,20] providing comparable transgene expression levels in the

respective neurons of these mouse models. Here, we investigated 1) any pathological abnormalities associated with APP-independent intracellular A β accumulation in APP48 mice and 2) whether APP and A β production by β - and γ -secretase is critical for neurodegeneration in APP23 mice rather than the mere presence of the A β peptide as in APP48 mice.

To address these objectives we studied dendritic morphology of frontocentral layer III pyramidal cells and synapse densities in the frontocentral cortex and the hippocampal sector CA1 of APP48 mice in comparison with APP23 and wild type mice. We determined the numbers of neurons in the frontocentral cortex as well as in the hippocampal sector CA1, and compared ultrastructural changes in neurons of APP23, APP48, and wild type mice.

Methods

Animals

APP48 mice were generated as described previously [16] and continuously back-crossed to C57BL/6. A murine Thy-1 expression cassette was used encoding the rat proenkephalin signal sequence followed by human wild type A β ₁₋₄₂ to drive neuron-specific expression of human wild type A β ₁₋₄₂. APP23 mice were generated as described previously [20] and continuously back-crossed to C57BL/6. The same murine Thy-1 cassette was used to drive neuron-specific expression of human APP751 with the Swedish double mutation 670/671 KM \rightarrow NL. Heterozygous female APP23 mice (3 months, n = 12; 15 months, n = 17) and female and male APP48 mice (3 months, n = 12; 18 months, n = 17) were analyzed. As control, respective female and male wild type littermates of 3 (n = 14), 15 (n = 10), and 18 months (n = 10) were used.

Animals were treated in agreement with the German and Swiss laws for the use of laboratory animals.

Tissue preparation and DiI tracing

For DiI tracing the brains of 3 and 18-months-old APP48, 3 and 15-month-old APP23, and of 3 and 15-18-month-old wild type mice were studied. Mice were anesthetized. Perfusion was performed transcardially with Tris-buffered saline (TBS) with heparin (pH 7.4) followed by the injection of 0.1 M PBS (pH 7.4) containing 2.6% paraformaldehyde (PFA), 0.8% iodoacetic acid, 0.8% sodium periodate and 0.1 M D-L lysine. The brains were removed in total and post-fixed in 2.6% phosphate-buffered PFA (pH 7.4) containing 0.8% iodoacetic acid, 0.8% sodium periodate and 0.1 M D-L lysine [23]. Three days later a single crystal (0.3 mm³) of the carbocyanine dye DiI (Molecular Probes, Eugene, OR, USA) was implanted into the left frontocentral cortex, 1 mm rostrally from the central sulcus, 2 mm laterally from the middle

line and 1 mm deep in the cortex as reported earlier [18]. This dye allows precise Golgi-like tracing of neurons in post-mortem fixed tissue in a quality similar to in vivo tracing methods [18]. After incubation in 2.6% phosphate-buffered PFA for at least 3 months at 37°C, 100 µm thick coronal vibratome sections were cut. All sections of a given mouse brain were separately stored and continuously numbered. Sections were temporarily mounted in TBS for microscopic analysis.

Microscopic and quantitative analysis

In layer III of the frontocentral cortex of the right hemisphere, contralateral to the implantation site of the tracer, the morphology of traced commissural neurons was examined. The traced neurons were assigned to different types according to their morphology [18] (Additional file 1). Then the number of traced commissural neurons of each type in wild type mice was counted and compared with that in APP23 and APP48 mice. For qualitative and quantitative analysis 10 consecutive sections (100-µm thickness each) representing a tissue block of 1 mm thickness were studied for each mouse. Analysis started at the anterior commissure setting the caudal limit of the investigated tissue block. For each coronal section, the medial boundary of the region investigated was set as the vertical line at the cingulum that separated the cingulate cortex from secondary motor cortex (M2). The horizontal boundary was set as the horizontal line separating the primary somatosensory cortex (S1) from the insular cortex.

For the qualitative analysis a laser scanning confocal microscope (Leica TCS NT, Leica, Bensheim, Germany) was used. Stacks of 2D images were superimposed digitally using the Image J Image Processing and Analysis software (NIH, Bethesda, MD, USA), and 3D data sets were generated for the visualization of neurons with their entire dendritic tree. For quantification, traced neurons in layer III were counted in the region of interest in 10 consecutive sections of the tissue block taken for qualitative and quantitative analysis using a fluorescence microscope (Leica DMLB, Leica). In so doing, we analyzed a cortex volume of 5–6 mm³ in each mouse. Mean and median values of the number of traced neurons were calculated and compared between wild type, APP23, and APP48 mice.

Immunohistochemistry

Immunohistochemistry was performed for the visualization of Aβ pathology as well as dendritic morphology in APP48 and APP23 mice. After formic acid pretreatment free-floating sections were incubated in goat anti-mouse immunoglobulin (IgG) to block cross-reactions with intrinsic mouse IgG as previously described [24]. To detect Aβ-positive material the sections were stained with monoclonal antibodies specifically detecting the C-terminus of

Aβ₄₂ (MBC42 [25], 1/200). In APP23 mice anti-Aβ₁₇₋₂₄ (4G8; 1/5000, Sigma-Aldrich, St. Louis, USA) was used to stain Aβ-deposits regardless of the Aβ₄₀ or Aβ₄₂ C-terminus. MBC40 ([25], 1/20) antibodies detecting exclusively the C-terminus of Aβ₄₀ were used in APP23 mice as well. N-terminal-truncated and pyroglutamate modified Aβ_{N3pE} was detected with anti-Aβ_{N3pE} (polyclonal rabbit, 1/100, additional microwave pretreatment, IBL International GmbH, Hamburg, Germany [26]). Phosphorylation of serine 8 of Aβ was detected with antibodies against phosphorylated Aβ (pAβ; SA5434, 1/5; 1E4E11, 1/50, additional microwave pretreatment [27,28]). The primary antibodies were detected with a biotinylated secondary antibody and the ABC complex (Vectastain, Vector laboratories (Burlingame, CA, USA)), and visualized with DAB [29]. Sections were mounted in Eukitt® (Kindler, Freiburg, Germany). The immunostained sections were analyzed with a Leica DMLB fluorescence microscope (Leica, Bensheim, Germany). Positive and negative controls were performed.

Protein extraction from brain tissue

Protein extraction was carried out from female APP23 (n = 4), APP48 (n = 4), and wild type littermates (n = 4) mouse brains, aged 9–11 months. Mice of this age were taken to demonstrate the differences in the biochemical distribution of Aβ in APP23 and APP48 mice.

Fresh frozen forebrain (0.4 g) was homogenized in 2 ml of 0.32 M sucrose dissolved in Tris-buffered saline (TBS) containing a protease and phosphatase inhibitor-cocktail (Complete and PhosphoSTOP, Roche, Mannheim, Germany) with Micropestle (Eppendorf, Hamburg, Germany) followed by sonication. The homogenate was centrifuged for 30 min at 14.000 × g at 4°C. The supernatant (S1) with the soluble and dispersible fraction not separated from one another was kept. The pellet (P1) containing the membrane-associated and the insoluble, plaque-associated fraction was resuspended in 2% SDS.

Ultracentrifugation of the supernatant S1 at 175.000 × g was used to separate the soluble, i.e. the supernatant after ultracentrifugation (S2), from the dispersible fraction, i.e. the resulting pellet (P2). The pellet P2 with the dispersible fraction was resuspended in TBS.

The SDS-resuspended pellet P1 was centrifuged at 14.000 × g. The supernatant (S3) was kept as membrane-associated SDS-soluble fraction. The pellet (P3) that remained was dissolved in 70% formic acid and dried in a vacuum centrifuge (Vacufuge, Eppendorf, Hamburg, Germany) and reconstituted in 100 µl of 2X LDS (lithium dodecyl sulfate) sample buffer (Invitrogen, Carlsbad, CA, USA) followed by heating at 70°C for 5 min. The resultant sample was considered as insoluble, plaque-associated fraction [30]. The total protein amounts of soluble, dispersible, and membrane-associated fractions

were determined using BCA Protein Assay (Bio-Rad, Hercules, CA, USA).

SDS-PAGE and western blot analysis

For SDS-PAGE, soluble (S2), dispersible (P2), membrane-associated (SDS-soluble; S3), and insoluble, plaque-associated (formic acid soluble; P3) fractions (50 µg total protein) were electrophoretically resolved in a precast NuPAGE 4-12% Bis-Tris gel system (Invitrogen). The protein load was controlled either by Ponceau S staining or β -actin (C4, 1/1000, Santa Cruz Biotechnology, Santa Cruz, CA, USA) immunoblotting.

A β was detected by western blotting with anti-A β_{1-17} (6E10, Covance, Dedham, USA, 1/1000). Blots were developed with an ECL detection system (Supersignal Pico Western system, ThermoScientific-Pierce, Waltham, MA, USA) and illuminated in ECL Hyperfilm (GE Healthcare, Buckinghamshire, UK).

A β ELISA

For analysis of A β by ELISA, forebrain homogenates from APP23 and APP48 mice of each age group (2–3 months: n = 6 (APP23), 6 (APP48); 15–18 months: n = 7 (APP23), 8 (APP48)) were homogenized, centrifuged and loaded on sandwich ELISA plates for quantification of A β peptides (A β_{42} : ELISA from Innogenetics, Ghent, Belgium) as previously described [18]. Standard curves were prepared with synthetic A β_{1-42} purchased from Bachem and diluted in extracts of non-transgenic mouse forebrain prepared in parallel as described above. Each sample was analyzed in duplicate.

Stereology

Six APP23, six APP48, and six wild type mice at the ages of 3 and 15-18-months, respectively, were chosen randomly for stereology. One brain section of the frontocentral cortex already quantified for the number of DiI-traced neurons was selected by chance and stained with aldehyde fuchsin-Darrow red. Quantification of neurons was performed according to the principles of unbiased stereology [31]. The frontocentral cortex volume was defined as the volume of the subfields M2, M1, S1 starting at the level of the anterior commissure as described previously [18]. The CA1 volume was measured in serial 100 µm thick sections of the entire mouse brain at 5x magnification. Neurons were counted in three different, randomly chosen microscopic fields (40x objective magnification) of an aldehyde fuchsin - Darrow red stained section of the frontocentral cortex and CA1, respectively. For optical dissection, stacks of 10 images in 2 µm focus distance were generated for each microscopic field. Only those neurons having nuclei with dark and round nucleoli visible in the center of soma in one of the stack-images were considered for quantification using the ImageJ software (NIH, Bethesda, USA). The

number of neurons in the frontocentral cortex and CA1 was calculated on the basis of the respective reference volumes and neuron densities.

Electron microscopy, immunoelectron microscopy and semiquantitative assessment of synapse densities and mitochondrial alterations

100 µm thick vibratome sections of the frontocentral cortex and of the hippocampus from six wild type, six APP23, and six APP48 mice, aged 3 and 15–18 months respectively, were flat-embedded in Epon (Fluka, Germany). A second vibratome section from each animal and region was flat embedded in LR-White-Resin (Hard-grade Acrylic Resin; London Resin Company, Berkshire, UK). A part of the frontocentral cortex covering all six cortical layers was dissected under microscopic control and pasted on Epon blocks with a drop of Epon. Likewise, a part of the CA1 subfield of the hippocampus with adjacent stratum oriens and radiatum was cut and pasted on a second Epon block ultrathin sections were cut at 70 nm. Epon sections were block stained with uranyl acetate and lead citrate, and viewed with a Philips EM400T 120KV (Philips, Eindhoven, The Netherlands), a Zeiss EM10 (Zeiss, Oberkochen, Germany), or a JEM-1400 (JEOL, Tokyo, JP) electron microscope. LR-White sections were immunostained with anti-A β_{42} (MBC42) and anti-A β_{1-17} (6E10, Covance, Dedham, USA, 1 mg/ml) antibodies and visualized with anti-mouse secondary antibodies (Aurion Immuno Gold Reagents & Accessories, Wageningen, The Netherlands) labeled with 10 nm nanogold particles. Digital pictures were taken.

Digital pictures from Epon embedded sections were taken from 20 soma- and plaque-free neuropil areas located in layers II-VI at 4600-times magnification. The numbers of the symmetric and asymmetric synapses were counted and the length of the synapses was determined with the ImageJ software (NIH, Bethesda, USA). The synaptic density was determined separately for symmetric and asymmetric synapses according to DeFelipe et al. [32] (synaptic density = number of synapse-profiles in a given area / length of synaptic profiles). These semiquantitative data were used to compare the synaptic densities between the different mouse lines. Asymmetric and symmetric synapses were distinguished according to published criteria [33,34].

Synaptic densities in the CA1 regions were measured in 10 randomly taken pictures of the stratum oriens and in 10 randomly taken pictures of the stratum radiatum at 4600-times magnification.

The frequency of dystrophic neurites was observed by counting the number of dystrophic neurites in the 20 pictures taken for the determination of the synapse densities. The criteria for the identification of dystrophic

neurites at the ultrastructural level were: neurite profiles with a disorganized cytoplasm, occurrence of multilamellar structures in the absence of ultrastructurally intact cell organelles in the area of the lesion, and an enlarged size compared with neighboring neuritic profiles (Figure 1) [19]. Neurites of apoptotic or necrotic neurons, which are not enlarged and do not accumulate multilamellar bodies, were not considered as dystrophic neurites. The number of such dystrophic neurites was determined in six APP23, six APP48 and six wild type mice, aged 3 and 15–18 months respectively, and used as a semiquantitative score for structural neuritic alterations.

To clarify whether APP-independent production of intraneuronal A β or APP-derived extra- and intracellular A β accumulation are critical for mitochondrial changes in neurons we compared mitochondrial alterations in frontocentral and CA1 neurons of six APP23, six APP48 and six wild type mice, aged 3 and 15–18 months respectively, at the electron-microscopic level. For this purpose we measured the area profiles from neuritic and somatic neuronal mitochondria as well as from the respective somata and peripheral neurites in plaque-free areas. Mitochondria in peripheral dendrites and axons were analyzed in the 20 pictures from soma- and plaque-free areas of the frontocentral cortex and in 20

pictures of the stratum oriens and radiatum of the CA1 hippocampal subfield also used for the assessment of synapse densities. The mitochondria in neuronal somata were studied in 40 pictures from 10 different, randomly taken, layer II - layer VI neurons of the frontocentral cortex and in 40 pictures from 10 randomly taken CA1 neurons at 6000-times magnification (4 pictures per neuron) in each individual mouse. The area profiles from morphologically intact mitochondria and from those with an altered ultrastructure, i.e. degeneration of cristae as described previously in prion disease [35], were separately obtained for somatic and peripheral neuritic mitochondria. Volume densities in percent of soma and neurite profiles were calculated according to the criteria for unbiased stereology [36] following the determinations provided in Table 1. Image processing and analysis software was used (ImageJ NIH, Bethesda, MD, USA) for this purpose. Assessments were performed without previous knowledge of the genotypes of the animals.

Statistical analysis

SPSS 19.0 (SPSS, Chicago, IL, USA) software was used to calculate statistical tests. Non-parametric tests were used to compare wild type, APP23, and APP48 mice. p-values were corrected for multiple testing using the Bonferroni method. Parametric data were analyzed by ANOVA with subsequent Games-Howell post-hoc test to correct for multiple testing or using the Welch test. The results of the statistical analysis are summarized in Additional file 2.

Results

Different patterns of A β -pathology in APP23 and APP48 mice

As previously published 15-month-old APP23 mice exhibited a high number of extracellular A β -plaques in the cerebral cortex (Figure 2a - indicated by arrows) as well as cerebral amyloid angiopathy as previously described in male and female animals [37]. Intracellular A β_{42} detectable with MBC42 was not abundant at the light microscopic level in this region neither in neurons nor in glial cells. MBC40-positive A β_{40} was observed in the perikarya of pyramidal neurons. At 3 months of age APP23 mice did not exhibit A β plaques or vascular A β deposits as previously described in male and female animals [37]. APP48 mice, on the other hand, did not show A β -plaques but intracellular accumulation of A β in dendritic threads, somatic granules in neurons, and in microglial A β -grains at 3 and 18 months of age (Figure 2b) [16]. This pathology was seen in male and female animals.

Modified A β such as A β_{N3pE} was detected in a large number of plaques in 15-month-old APP23 mice (Figure 2c). In APP48 mice only few dendritic threads exhibited A β_{N3pE} at 3 months of age (Figure 2d) whereas



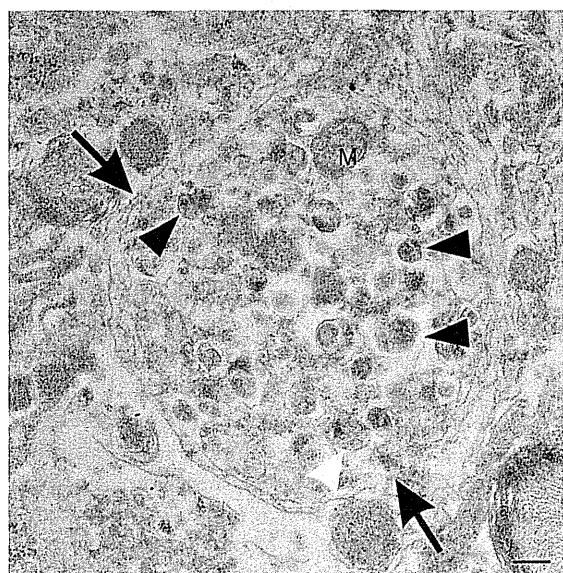

Figure 1 Identification of dystrophic neurites. Electron microscopy was used to identify dystrophic neurites (arrows) as previously described [19] and shown here in the frontocentral cortex of 15-month-old APP23 mice. Such neurites are characterized by neuritic swelling and contain vesicles with electron dense bodies (black arrowheads) probably representing autophagic vacuoles. Mitochondria in these neurites appear morphologically intact (M). Few multivesicular bodies are seen in these neurites as well (white arrowhead). The calibration bar corresponds to: 250 nm.

Table 1 Determinations of the parameters employed for quantification of mitochondrial alterations in neurites and nerve cell somata

Percentage of altered mitochondria in nerve cell somata =	$\frac{\left(\sum \text{area of altered mitochondria within nerve cell somata}\right)}{\sum \text{area of all mitochondria within nerve cell somata}} \times 100$
Percentage of altered mitochondria in neurites (axons and dendrites) =	$\frac{\left(\sum \text{area of altered mitochondria within neurites}\right) \times 100}{\sum \text{area of all mitochondria within neurites}}$
Mitochondrial volume density in the nerve cell somata =	$\frac{\left(\sum \text{area of all mitochondria within nerve cell somata}\right) \times 100}{\sum \text{area of nerve cell somata}}$
Mitochondrial volume density in neurites =	$\frac{\left(\sum \text{area of all mitochondria within neurites}\right) \times 100}{\sum \text{area of neurites}}$
Volume density of altered mitochondria in the nerve cell somata =	$\frac{\left(\sum \text{area of altered mitochondria within nerve cell somata}\right) \times 100}{\sum \text{area of nerve cell somata}}$
Volume density of altered mitochondria in neurites =	$\frac{\left(\sum \text{area of altered mitochondria within neurites}\right) \times 100}{\sum \text{area of neurites}}$

at 18 months of age a significant number of A β _{N3pE}-positive inclusions was observed as shown previously [16]. Phosphorylated A β (pA β) in APP23 mice was detected in plaques of 15 months old APP23 mice (Figure 2e). Intra-neuronal pA β in APP23 mice was apparent as previously reported in APP-PS1 transgenic animals [28]. Only single pA β -positive threads were stained in 3-month-old APP48 mice (Figure 2f) whereas a few more pA β -positive threads, grains and somatic granules were observed at 18 months of age.

Biochemical analysis revealed that 3-month-old APP48 mice contained ~70 times more total A β ₄₂ detected by ELISA than APP23 mice whereas at 15–18 months of age APP23 mice contained A β ₄₂ in a concentration ~17 fold higher than in APP48 mice (Figure 3a, Additional file 2a).

To document the distribution of A β aggregates we analyzed brain homogenates of 9-11-month-old APP23 and APP48 mice for A β in the soluble (S2), dispersible (P2), membrane-associated (S3) and insoluble fraction (P3). APP23 mice exhibited soluble, dispersible, membrane-associated and insoluble, plaque-associated A β (Figure 3b) as reported previously in detail [19]. In contrast, APP48 mice only exhibited dispersible, membrane-associated and insoluble, aggregated A β whereas soluble A β was not detectable (Figure 3b).

Degeneration of neurites and asymmetric synapses in APP23 but not in APP48 mice

Using retrograde tracing with DiI three types of commissural neurons were subclassified as previously published (Additional file 1) [18] in APP23, APP48, and wild type mice. Type I and type II commissural neurons exhibited alterations in the dendritic tree as well as a decrease in number in 15-month-old APP23 mice compared to wild

type littermates as previously reported [18] (Figure 4a-f, Additional file 2). Type III commissural neurons did not exhibit differences in their morphological appearance among APP48, APP23, and wild type littermates (Figure 4f). There were no significant differences in the numbers of type I, II, and III commissural neurons in 3- and 18-month-old APP48 mice and in 3-month-old APP23 mice compared to the respective wild type littermates (Figure 4c-i, Additional file 2b). Thus, 15-month-old APP23 mice exhibited dendritic degeneration of frontocentral commissural neurons whereas APP48 mice did not.

To confirm neuritic degeneration we used transmission electron microscopy to compare the presence of dystrophic neurites among APP23, APP48 and wild type mice. The frequency of dystrophic neurites was higher in the frontocentral cortex of 15-month-old APP23 mice when compared to 15-18-month-old APP48 and wild type mice (Figure 5, Additional file 2c). There were no differences in the frequency of dystrophic neurites between APP48 and wild type mice or between 3-month-old animals of each genotype (Figure 5).

Qualitative changes in synapse morphology other than the generation of dystrophic neurites in 15-month-old APP23 mice were not observed. Semiquantitative analysis of the densities of symmetric and asymmetric synapses showed a reduction of the density of asymmetric synapses in the frontocentral cortex of 3 and 15-month-old APP23 mice in comparison to WT mice. In the stratum radiatum and oriens of CA1 a similar trend was observed but did not reach significance. Such a reduction of asymmetric synapses was not observed in APP48 mice in comparison to wild type littermates. Moreover, 3-month-old APP48 mice exhibited more asymmetric synapses than wild type controls (Figure 6a, Additional file 2d). There were no significant differences

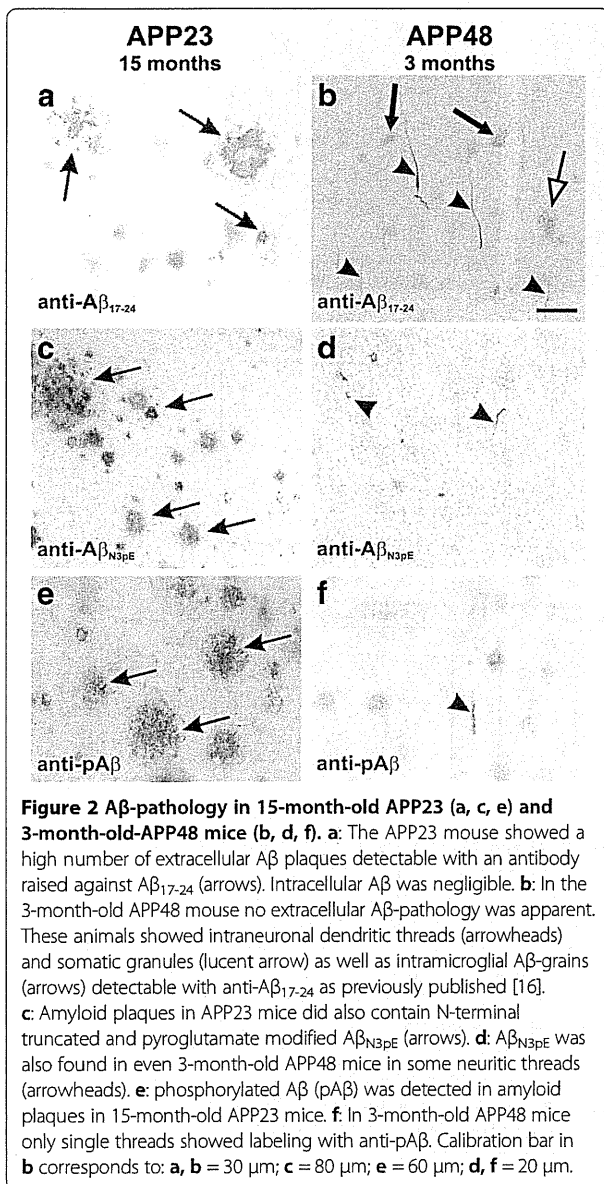

Figure 2 Aβ-pathology in 15-month-old APP23 (a, c, e) and 3-month-old-APP48 mice (b, d, f). **a:** The APP23 mouse showed a high number of extracellular Aβ plaques detectable with an antibody raised against Aβ₁₇₋₂₄ (arrows). Intracellular Aβ was negligible. **b:** In the 3-month-old APP48 mouse no extracellular Aβ-pathology was apparent. These animals showed intraneuronal dendritic threads (arrowheads) and somatic granules (lucent arrow) as well as intramicroglial Aβ-granules (arrows) detectable with anti-Aβ₁₇₋₂₄ as previously published [16]. **c:** Amyloid plaques in APP23 mice did also contain N-terminal truncated and pyroglutamate modified Aβ_{N3pE} (arrows). **d:** Aβ_{N3pE} was also found in even 3-month-old APP48 mice in some neuritic threads (arrowheads). **e:** phosphorylated Aβ (pAβ) was detected in amyloid plaques in 15-month-old APP23 mice. **f:** In 3-month-old APP48 mice only single threads showed labeling with anti-pAβ. Calibration bar in **b** corresponds to: **a**, **b** = 30 μm; **c** = 80 μm; **e** = 60 μm; **d**, **f** = 20 μm.

in the numbers of symmetric synapses among APP23, APP48, and WT mice (Figure 6b, Additional file 2d).

The number of asymmetric synapses increased with age in the frontocentral neocortex of wild type, APP23, and APP48 mice (Figure 6a, Additional file 2d). Such an increase in the number of asymmetric synapses with age was not seen in the stratum radiatum and oriens of CA1 (Figure 6a, Additional file 2d). The number of symmetric synapses did not differ between 3 and 15-18-month-old mice of each genotype (Figure 6b, Additional file 2d).

Immunoelectron microscopy showed Aβ within dendrites of 15-18-month-old APP23 and APP48 mice. In 15-month-old APP23 mice extracellular Aβ plaques contained fibrillar Aβ that could easily be labeled with

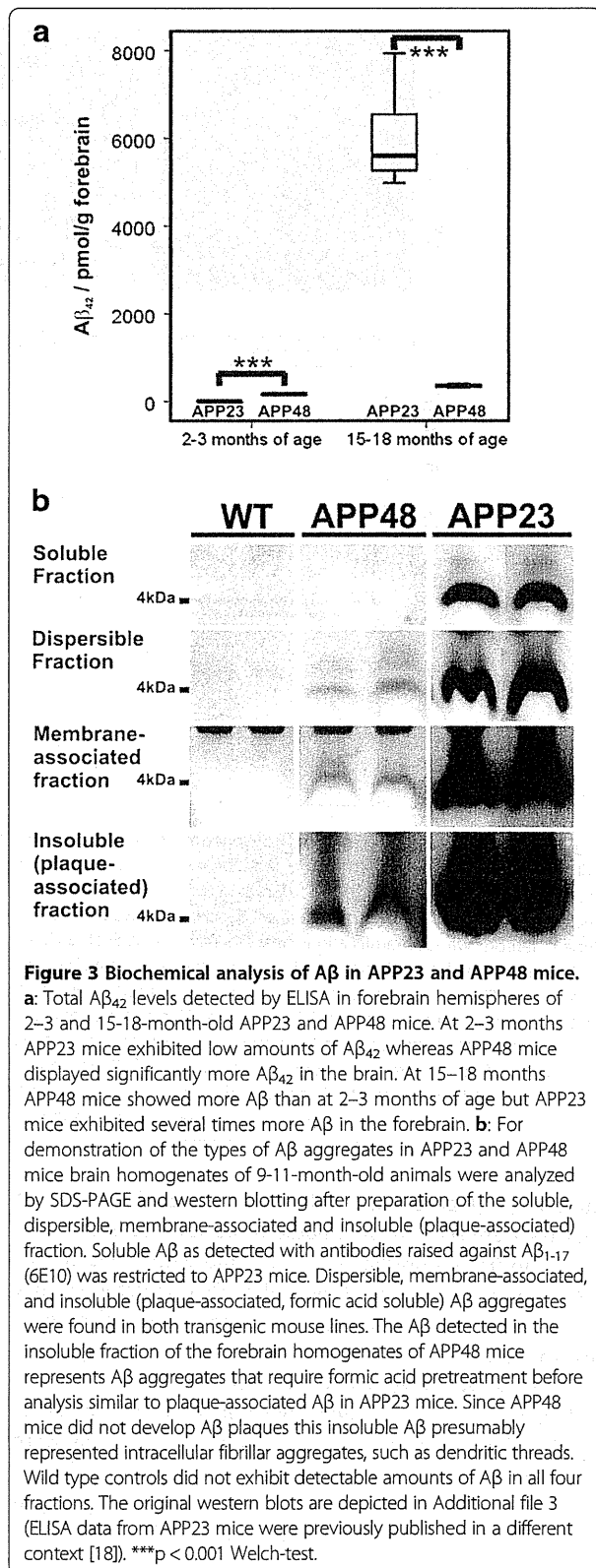

Figure 3 Biochemical analysis of Aβ in APP23 and APP48 mice. **a:** Total Aβ₄₂ levels detected by ELISA in forebrain hemispheres of 2-3 and 15-18-month-old APP23 and APP48 mice. At 2-3 months APP23 mice exhibited low amounts of Aβ₄₂ whereas APP48 mice displayed significantly more Aβ₄₂ in the brain. At 15-18 months APP48 mice showed more Aβ than at 2-3 months of age but APP23 mice exhibited several times more Aβ in the forebrain. **b:** For demonstration of the types of Aβ aggregates in APP23 and APP48 mice brain homogenates of 9-11-month-old animals were analyzed by SDS-PAGE and western blotting after preparation of the soluble, dispersible, membrane-associated and insoluble (plaque-associated) fraction. Soluble Aβ as detected with antibodies raised against Aβ₁₋₁₇ (6E10) was restricted to APP23 mice. Dispersible, membrane-associated, and insoluble (plaque-associated, formic acid soluble) Aβ aggregates were found in both transgenic mouse lines. The Aβ detected in the insoluble fraction of the forebrain homogenates of APP48 mice represents Aβ aggregates that require formic acid pretreatment before analysis similar to plaque-associated Aβ in APP23 mice. Since APP48 mice did not develop Aβ plaques this insoluble Aβ presumably represented intracellular fibrillar aggregates, such as dendritic threads. Wild type controls did not exhibit detectable amounts of Aβ in all four fractions. The original western blots are depicted in Additional file 3 (ELISA data from APP23 mice were previously published in a different context [18]). ***p < 0.001 Welch-test.



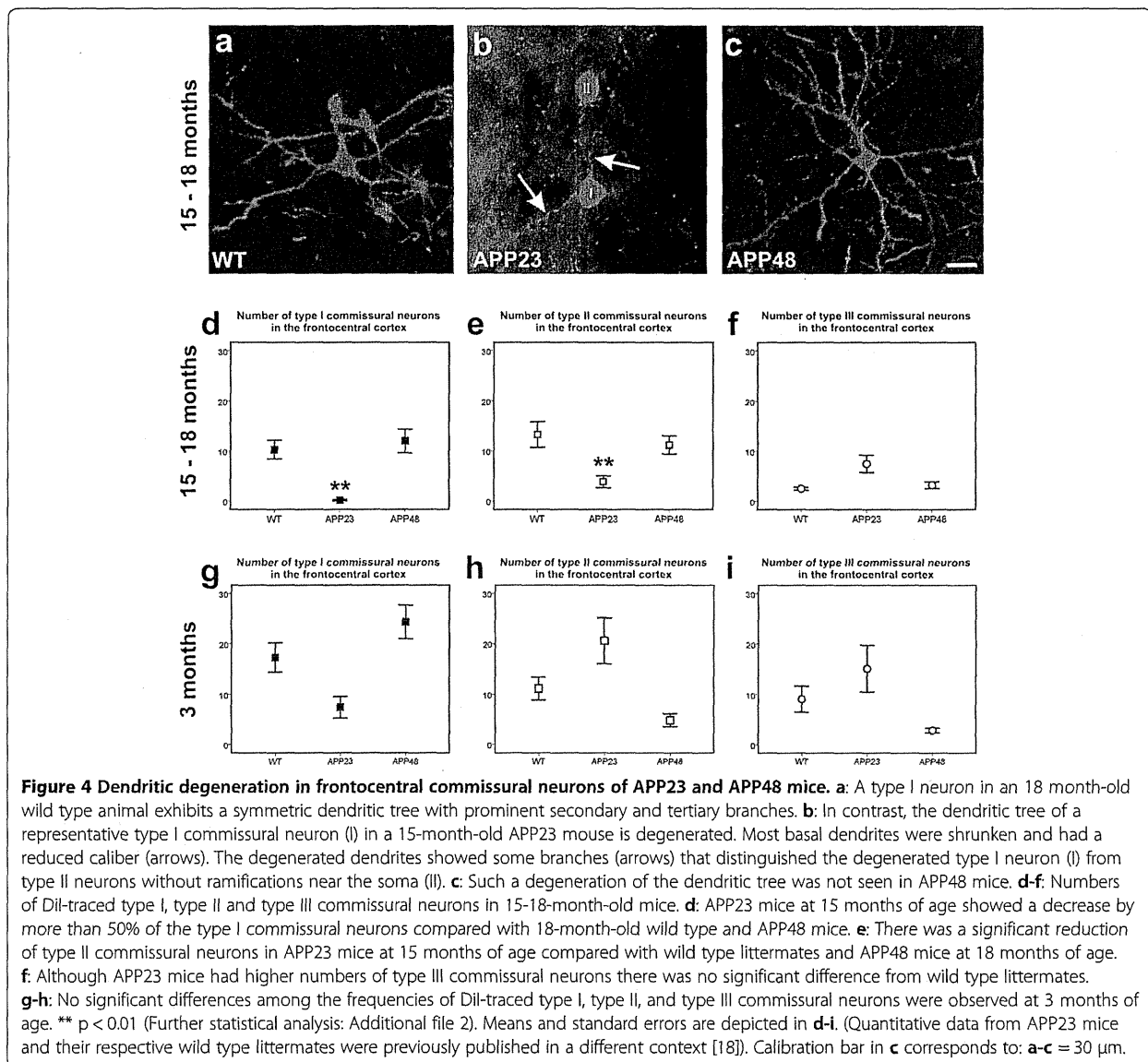

anti- $A\beta_{1-17}$ (Figure 7a, b). Plaque-associated dystrophic neurites were seen in the middle of bundles of extracellular $A\beta$ fibrils. No fibrillar $A\beta$ was found within neurites of APP23 mice. However, intracellular $A\beta$ was detected in a few of these dystrophic neurites near the membrane in electron dense spherical particles, which may represent non-fibrillar $A\beta$ oligomers or protofibrils (Figure 7c-e). In APP48 mice fibrillar $A\beta$ aggregates presumably representing the ultrastructural correlate of dendritic threads were found in the dendrites as seen morphologically in Epon-embedded tissue. These dendrites were not enlarged (Figure 7f). Immunoelectron microscopy with anti- $A\beta_{1-17}$ indicated that the fibrillar structures identified in the Epon-embedded sections contain $A\beta$ (Figure 7g) [16]. Organelles near dendritic threads in APP48 mice, thereby, did

not differ from that elsewhere in APP48 mouse neurons as demonstrated for a mitochondrion in Figure 7g (m).

Neuron loss in the CA1 subfield but not in the frontocentral cortex of APP48 and APP23 mice

The number of CA1 neurons was lower in 3- and 18-month-old APP48 mice compared to wild type animals indicating CA1 neuron loss in APP48 mice [16]. A decrease in the number of CA1 neurons was also observed in 3- and 15-month-old APP23 mice in comparison to wild type animals (Figure 6c, Additional file 2e) [19].

In contrast, the number of neurons in the frontocentral cortex of 15-18-month-old APP23 and APP48 mice was not significantly different from that in wild type mice (Figure 6d, Additional file 2e) [16]. Therefore, we



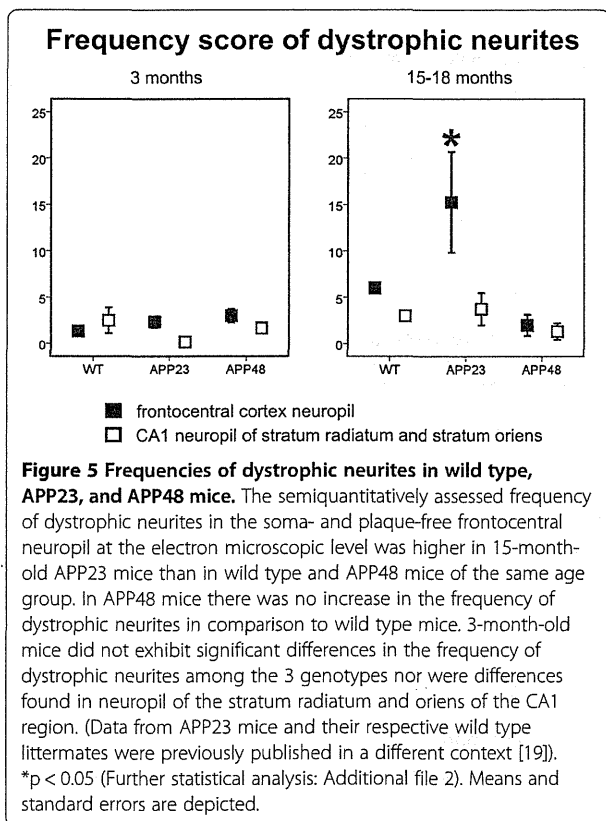

did not analyze 3-month-old animals for the numbers of frontocentral neurons.

Increased mitochondrial alterations in neuronal somata of APP48 but not of APP23 mice

The analysis of mitochondrial alterations in neurites and the somata of frontocentral neurons showed differences between 15-18-month-old WT, APP23, and APP48 mice (Figure 8a-f). Increased percentages and volume densities of altered mitochondria exhibiting destruction and rarefaction of the cristae membranes as depicted in Figure 8c were observed in somata of neurons from APP48 mice in contrast to predominantly ultrastructurally intact mitochondria in wild type and APP23 mice (Figure 8a, b, d, e, Additional file 2f,g). However, few altered mitochondria were also observed in wild type and APP23 mice. Such an increase in the percentage and volume density of altered mitochondria in APP48 mice was not observed in the hippocampal subfield CA1 and in the frontocentral neocortex of 3-month-old animals (Figure 8d, e, g, h, Additional file 2f, g). Neurites studied distant from nerve cell somata exhibited a small number of altered mitochondria in all mice but did not show differences in the percentage and volume densities of altered mitochondria among the three mouse lines at both ages and locations (Additional file 2i, j, Additional

file 3a-c). The volume densities of somatic and neuritic mitochondria in general, i.e. unaltered and altered mitochondria together, did not significantly differ in APP23, APP48 and wild type mice (Figure 8f, i, Additional file 2h, k, Additional file 3c, f).

In the neuronal somata, the percentages and volume densities of altered mitochondria in frontocentral and CA1 neurons increased with age (Figure 8d, e, g, h, Additional file 2f, g). The volume densities of all, altered and healthy-looking mitochondria increased in APP23 and APP48 mice with age whereas in wild type animals such an increase was not observed (Figure 8f, i, Additional file 2h).

In neuritic processes, an increase or at least an increasing trend with age in the percentages and volume densities of altered mitochondria was observed in the frontocentral cortex of APP23, APP48 and wild type mice (Additional file 2k, Additional file 4a, b). In the stratum radiatum and oriens neurites of CA1, the percentages and volume densities of altered mitochondria in 15-month-old APP23 mice were lower than in wild type mice whereas no differences were observed between 3-month-old APP23 and wild type mice as well as between APP48 mice of any age and wild type mice (Additional file 2k, Additional file 4d, e). In neurites, the volume densities of all, healthy-looking and altered mitochondria did not increase with age (Additional file 2k, Additional file 4c, f).

At the electron microscopic level A β was detected in lipofuscin granules or in association with other cytoplasmic material in neurons of APP23 (Figure 7c-e, Figure 9j, k) and APP48 mice as previously reported [16,19,38] with or without mitochondrial alterations. Even neurons of wild type mice without detectable A β contained single altered mitochondria. In 15-month-old APP23 mice A β was seen only in few mitochondria (Figure 9c) whereas most somatic and neuritic mitochondria did not contain A β -positive material (Figure 9b). In contrast, altered and non-altered mitochondria labeled for A β showing gold particles in association with mitochondrial membranes were often found in the nerve cell somata of 18-month-old APP48 mice (Figure 9d, e).

Discussion

This study shows that APP-derived extra- and intracellular A β pathology in 15-month-old APP23 mice was associated with neuron loss, synapse loss and with neuritic alterations in non-apoptotic and non-necrotic neurons. On the other hand, APP-independent intraneuronal accumulation of A β in the absence of A β plaques in APP48 mice lead to a loss of neurons in the CA1 region [16] and to mitochondrial alterations but not to neuritic and synaptic degeneration in non-apoptotic and non-necrotic neurons. Both, extracellular plaques in APP23

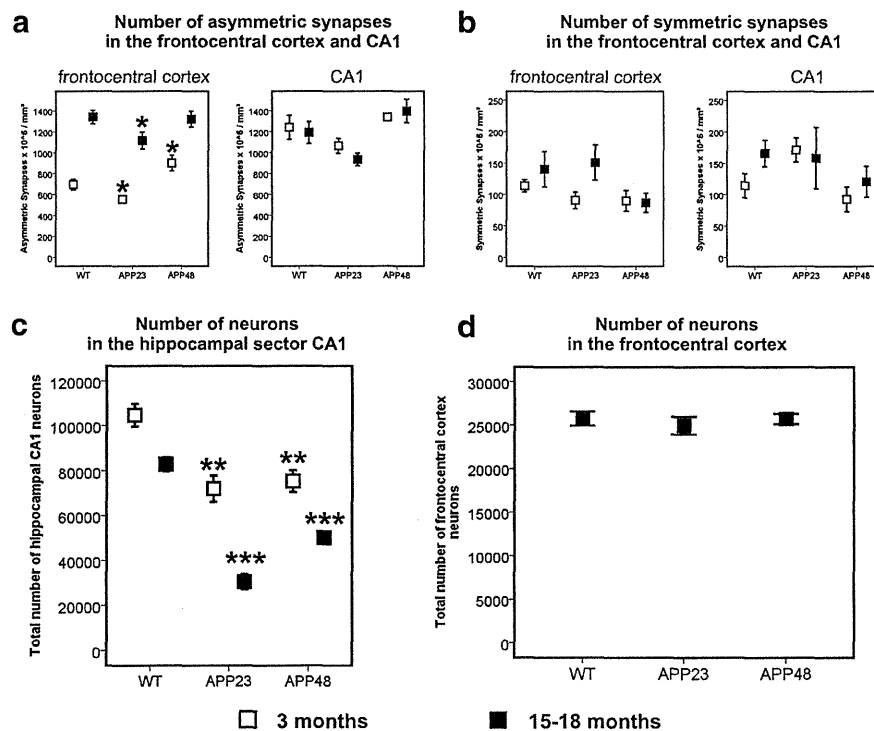

Figure 6 Synapse densities in wild type, APP23 and APP48 mice. a: Loss of asymmetric synapses in the frontocentral cortex of 3- and 15-month-old APP23 mice in comparison to wild type mice. 18-month-old APP48 and wild type mice did not differ significantly in the density of asymmetric synapses. At 3 months of age APP48 mice had even more asymmetric synapses than wild type animals. In CA1 there were also slightly less asymmetric synapses in APP23 mice than in wild type controls and APP48 mice. However, these differences were not significant. **b:** There were no significant differences in the number of symmetric synapses in the frontocentral cortex and in CA1 in 3- and 15-18-month-old animals. **c:** APP23 and APP48 mice of both age groups exhibited reduced numbers of CA1 neurons compared to wild type mice whereby CA1 neuron loss was most pronounced in APP23 mice. **d:** The number of neurons in the frontocentral cortex did not vary significantly among 15-18-month-old wild type, APP23, and APP48 mice. Therefore, younger animals were not studied for the number of neurons in the frontocentral cortex. * $p < 0.05$, ** $p < 0.01$, *** $p < 0.001$ (Further statistical analysis: Additional file 2). Means and standard errors are depicted. (Some data were previously published in a different context [16,19]).

mice and intraneuronal A β in APP48 mice also contained A β_{N3pE} and pA β .

APP23 and APP48 mice differ considerably with respect to the mechanism of transgenic, human A β generation. Cleavage of A β from APP with the Swedish mutation as in APP23 mice occurs after APP internalization from the membrane in the early endosomal compartment [22,39]. Once generated, A β is rapidly secreted into the extracellular space to a large extent. In APP48 mice, on the other hand, expression of A β_{42} with a cleaved signal sequence targets the released A β to the endoplasmic reticulum. Intracellular accumulation occurs in neurites and lysosomes whereas only very little A β_{42} is secreted into the extracellular space [16]. APP48 mice lack human APP and its metabolites except for A β_{42} whereas APP23 mice produce more A β_{40} than A β_{42} and, in addition to A β , N- and C-terminal fragments of APP. A transgenic mouse expressing only A β_{40} with a similar construct as used in APP48 mice for A β_{42}

did not show A β aggregation and neuronal degeneration [16]. In double transgenic animals, expressing both A β_{42} and A β_{40} constructs, a similar pattern of pathological lesions was observed as in APP48 mice [16] indicating that A β_{40} has only a marginal effect in these animals.

Both, APP23 and APP48 mice exhibited intracellular A β in the lysosomal compartment and in mitochondria whereas early endosomal A β was not seen in APP48 mice. The distribution of the transgene mRNA in the neocortex and the hippocampus as well as the expression levels were quite similar in APP23 and APP48 mice [16,20]. Accordingly, neocortical and hippocampal neurons did not vary much in the transgene expression levels in APP23 and APP48 mice. Both mouse models were used to determine the effects of A β under given artificial conditions. None of these two mouse models reflects human AD pathology because none showed significant neurofibrillary tangle pathology and both overexpressed a transgenic construct made to produce large amounts of A β [16,20].

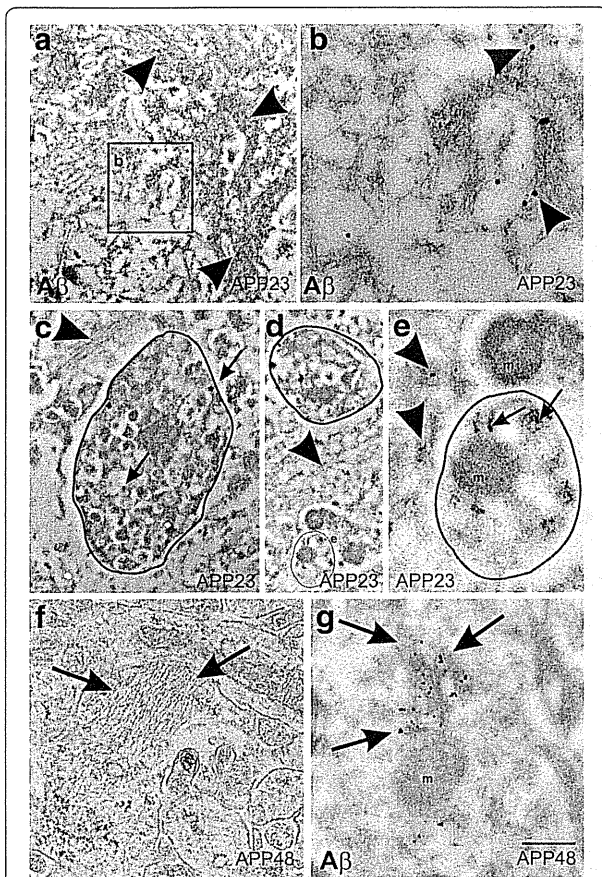

Figure 7 Electron microscopy and immunogold labeling of A β in APP23 and APP48 mice. **a, b:** Immunogold particles specifically labeled fibrillar A β (arrowheads) of a plaque in a 15-month-old APP23 mouse. At high magnification small amyloid fibrils were identified (arrowheads in **b**). They were located in the extracellular space. **c, d:** Dystrophic neurites (outlined structures) were associated with extracellular bundles of plaque-associated A β fibrils (arrowheads) in a 15-month-old APP23 mouse. Within the neurite, A β was localized in electron dense material near the surface as well as in the center of the neurite (arrows in **c**). **d:** A second dendrite without signs of dystrophy such as multilamellar bodies was also located near extracellular A β fibrils (outlined structure labeled with **e**). **e:** Higher magnification of this dendrite showed a dendrite cross section with an intact mitochondrion (m) and with condensed A β -positive material in the cytoplasm (arrows). Similar A β -positive material was found in the neighboring extracellular space (arrowhead). Both, intra- and extracellular A β aggregates did not exhibit fibrillar morphology. As such it is quite likely that these A β aggregates represent non-fibrillar oligomers and/or protofibrils occurring in the neighborhood of extracellular, plaque-associated A β fibrils. **f:** Fibrillar material (arrows) was observed in some dendrites of a 3-month-old APP48 mouse in an Epon-embedded, not immunostained section presumably representing the ultrastructural correlate for dendritic threads. **g:** Immunoelectron microscopy confirmed A β -positive material in fibrillar aggregates within dendritic threads labeled by gold particles (arrows) in APP48 mice. No A β was observed in the neighboring, non-altered mitochondrion (m). Calibration bar in **g** is valid for **a, b, c, d, e, f, g** = 350 nm.

Neurite and synapse degeneration in APP23 and APP48 mice

APP23 mice showed dendritic degeneration in DiI-traced commissural neurons, loss of asymmetric synapses and dystrophic neurites whereas none of these pathologies was observed in APP48 mice. In this context, it is important to note that fibrillar A β was present in dendrites of APP48 mice indicating that the mere presence of intracellular A β was not sufficient to induce this pathology. Accordingly, neuritic degeneration and loss of asymmetric synapses may either require high concentrations of extracellular A $\beta_{40/42}$ and/or the presence of APP and its metabolites including APP-derived A β as in APP23 mice. The amount of total A β_{42} determined by ELISA did not explain neuritic degeneration because APP48 mice contained more A β_{42} in the brain than 3–5 months old APP23 mice (see also [18]) although 5-month-old APP23 mice did already exhibit dendrite pathology as previously reported [18]. Consistent with our observations, the prevalence of high levels of extracellular A β aggregates, e.g. soluble A β oligomers and protofibrils and A β plaques have been shown to be associated with altered synapse function [40–42]. Neuritic alterations were frequently seen near amyloid plaques [43,44]. The electron microscopic detection of extracellular non-fibrillar and fibrillar A β -positive aggregates in association with dystrophic neurites in APP23 but not in APP48 mice further argues in favor of a critical role of extracellular A β in neuritic degeneration. Electrophysiological changes in response to extracellularly administered A β -aggregates were mainly reported for excitatory synapses [41,42]. Since asymmetric synapses represent mainly excitatory (glutamatergic) synapses [34] the loss of these synapses likely represented the result of toxic interactions with A β aggregates. We have detected A β within few dystrophic neurites in APP23 mice indicating that we cannot exclude a contribution of intraneuronal A β to neuritic degeneration.

The Bri-A β_{42} mouse, that produces only extracellular A β_{42} derived from an ABri-A β_{42} construct did not show behavioral changes but A β plaques [45]. Bri-A β_{40} mice expressing an ABri-A β_{40} construct did not even develop plaques. These findings may argue against a contribution of extracellular A β to A β toxicity. However, it is not yet clear whether the ABri-derived A β_{42} aggregates contain similar amounts of A β_{N3pE} and pA β as A β aggregates in APP23 or APP48 mice, whether APP expression or the presence of both, A β_{42} and A β_{40} , is required for extracellular A β toxicity, or whether this mouse model did not produce enough A β_{42} to cause symptoms.

APP_{E693 Δ} transgenic mice produce A β lacking glutamate-22 (E22 Δ). This mouse model does not develop amyloid plaques but APP-derived intracellular A β aggregates and synapse loss [12]. Exogenous synthetic A $\beta_{E22\Delta}$ also lead to synaptic alterations in hippocampal slice culture experiments or after intraventricular injection [46,47]. As

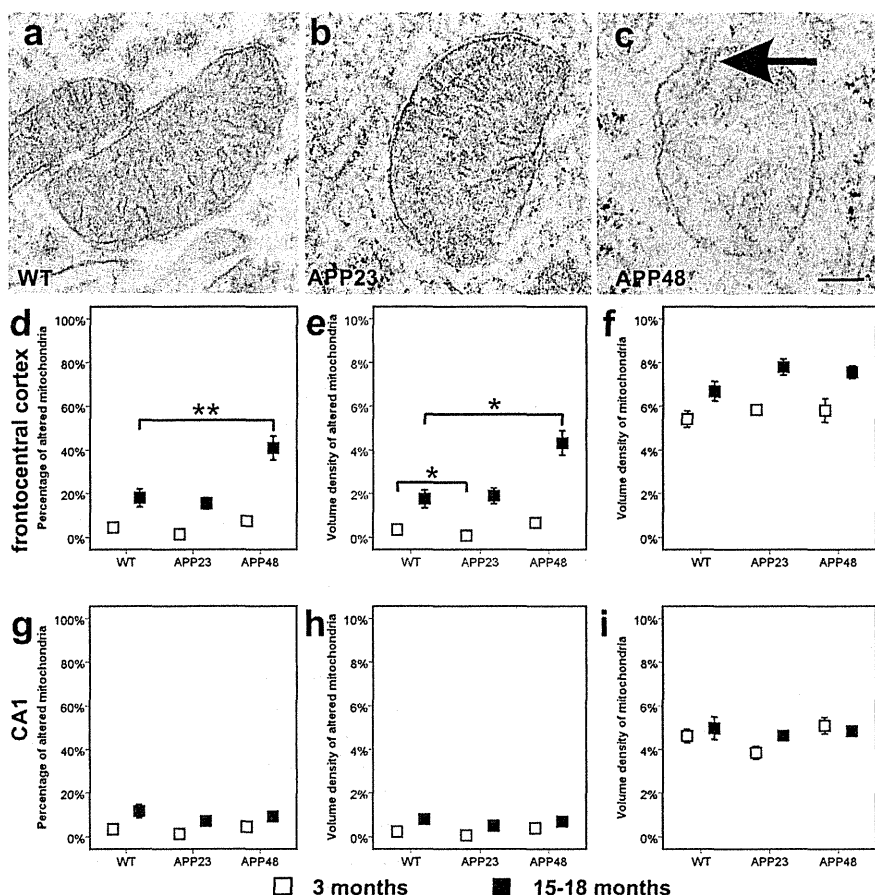

Figure 8 Electron microscopy of mitochondria in wild type, APP23, and APP48 mice. a-b: Electron microscopy showed predominantly non-altered mitochondria in nerve cell somata of wild type (WT) (a) and APP23 mice (b). c: More altered mitochondria in the nerve cell somata were observed in frontocentral neurons of 18-month-old APP48 mice. Mitochondrial alteration was characterized by a loss of mitochondrial cristae although the double membrane architecture and at least single christa structures (arrow) were preserved. d-f: The percentage of altered mitochondria in the nerve cell somata of 18-month-old APP48 mice was higher than in 15-18-month-old wild type and APP23 mice (d). The volume density of altered mitochondria in the frontocentral nerve cell somata of 18-month-old APP48 mice was increased in comparison to 15-18-month-old wild type and APP23 mice (e). At 3 months of age such differences in the presence of altered mitochondria were not observed. The total mitochondrial volume density, i.e. altered and non-altered mitochondria together, did not differ among the investigated mouse lines in both age groups (f). g-i: In CA1 there were no obvious changes in the percentage and volume density of altered mitochondria in the nerve cell somata. *p < 0.05, **p < 0.01 (Further statistical analysis: Additional file 2). Means and standard errors are depicted in d-f. Calibration bar in c is valid for: a-c = 150 nm.

such, neuritic changes and/or synapse pathology can be explained by APP-derived A β production regardless of the presence of A β plaques whereas such changes were not reported in APP48, Bri-A β_{42} and Bri-A β_{40} mice, which produce non-APP derived A β . A further argument for a role of APP in A β toxicity in APP23 mice is our recent finding of a coaggregation of A β with C-terminal APP fragments in dispersible A β aggregates [19] supporting the hypothesis that APP is a molecular target of A β toxicity [48].

Mitochondrial alterations in APP23 and APP48 mice

APP-independent intraneuronal A β production and accumulation in 18-month-old APP48 mice was associated

with more abundant structural mitochondrial alterations in somata of frontocentral nerve cells compared to APP23 and wild type mice. The increase of mitochondrial alterations in APP48 mice, however, was accompanied by the detection of A β in a moderate number of altered and non-altered neuronal somatic mitochondria whereas only few somatic mitochondria in APP23 mice exhibited A β and none in wild type animals. Several arguments suggest that the increase of mitochondrial alterations in APP48 mice was related to the presence of A β and may have functional consequences: 1) A β is capable of inducing apoptosis through the mitochondrial-caspase-3 pathway [49,50], 2) mitochondrial A β levels are associated with the extent of mitochondrial

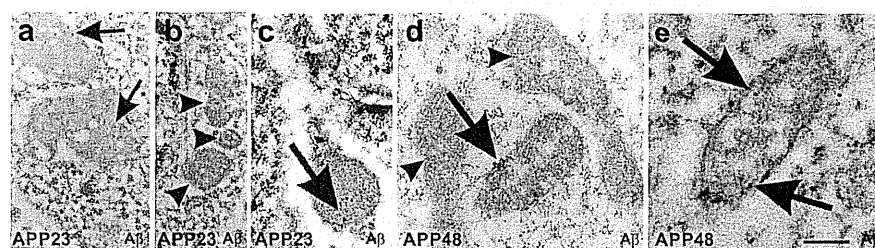

Figure 9 Immunoelectron microscopy of mitochondria in wild type, APP23, and APP48 mice. **a:** Immunoelectron microscopy revealed gold-labeled A β (arrows) within lipofuscin-like granules in the cytoplasm of frontocentral pyramidal neurons in 15-month-old APP23 mice. **b:** Most mitochondria in the somata of frontocentral pyramidal neurons in 15-month-old APP23 mice did not contain immunogold labeled A β -positive material (arrowheads). **c:** Only few neuronal mitochondria exhibited single gold particles in a 15-month-old APP23 mouse indicating anti-A β -positive material within these mitochondria (arrow). **d:** In a few mitochondria within frontocentral pyramidal nerve cell somata of 18-month-old APP48 mice we found immunogold labeled A β -positive material associated with the membranes of healthy-looking mitochondria (arrow). Neighboring non-altered mitochondria often did not contain A β (arrowheads). A β fibrils were not seen inside the mitochondria. **e:** Altered mitochondria within pyramidal neurons in the frontocentral cortex of a 18-month-old APP48 mouse also exhibited single gold particles in association with their membranes indicating the presence of A β (arrows) although A β fibrils were not observed inside the mitochondria. Due to the use of LR-white embedded tissue required for post-embedding immunoelectron microscopy (**a,b**) the tissue preservation was less good than in the Epon embedded sections used for the morphological analysis of the mitochondria (Figure 8a-c). Calibration bar in **e** is valid for: **a, b** = 540 nm, **c** = 325 nm, **d** = 288 nm, **e** = 180 nm.

dysfunction, oxidative stress and cognitive impairment in other AD mouse models and AD [51-55], and 3) histologically altered mitochondria showed a reduced number of cristae membranes presumably providing a morphological correlate for an impairment of mitochondrial function; they were found most frequently in APP48 mice which also contained more mitochondrial A β than APP23 mice. For APP23 mice, however, we cannot rule out that trophic effects reported for APP expression [56] compensate A β toxicity to mitochondria.

It is noteworthy that only mitochondria in the nerve cell somata showed increased alterations in APP48 mice whereas mitochondria in distal dendrites and axons did not exhibit differences in volume density as well as in the percentage of alterations among APP23, APP48, and wild type mice. Thus, APP-independent, intraneuronal A β_{42} exhibited its major toxic effects on mitochondria close to its production site in APP48 mice, i.e. close to the endoplasmic reticulum. Biochemical assessment of respiratory chain complex I and complex IV, α -ketoglutarate dehydrogenase, and tricarboxylic acid cycle enzyme activity in APP48 and wild type mice did not show significant differences in forebrain homogenates (data not shown). However, the local effect in the soma is probably not sufficient to reduce the overall activities in a brain homogenate.

Two types of A β -induced neurodegeneration in the frontocentral cortex: somatic type and neuritic type

In the frontocentral cortex of APP23 mice neuritic degeneration and asymmetric synapse loss was found in the absence of neuron loss suggesting that both events indicate a neuritic type of nerve cell degeneration with neuritic degeneration preceding nerve cell death. APP48

mice, on the other hand, showed a different type of nerve cell damage characterized by morphologically altered mitochondria in the cell soma and thread-like A β aggregates in dendrites. Although the appearance of the dendrites and axons was, except for the A β threads, morphologically normal and no synapse loss was observed, mitochondrial changes in nerve cell somata represented early signs of a somatic type of neurodegeneration. Since mitochondrial alterations caused by A β have been demonstrated to induce apoptosis [49,50] it is tempting to speculate that this type of somatic neurodegeneration with increased amounts of morphologically altered mitochondria finally results in apoptosis without the development of dystrophic neurites and dendrite degeneration before cell death. Hence, APP23 mice and APP48 mice develop two different types of nerve cell degeneration in the frontocentral cortex (Figure 10): 1) APP23 mice showed a neuritic type of neurodegeneration with early neuritic and synaptic degeneration but without increased numbers of altered mitochondria; 2) APP48 mice exhibited a somatic type of neurodegeneration with increased somatic mitochondrial degeneration but morphologically intact dendrites and axons.

APP48 and APP23 mice both showed neuron loss in the CA1 region as previously described [16,17,19]. It was not accompanied by a reduction in synaptic density suggesting replacement of lost synapses by surviving neurons. Except for A β plaques in APP23 mice and intracellular A β in both transgenic animals, significant reduction of synapse densities and mitochondrial alterations could not be identified in this brain region possibly because the more vulnerable CA1 neurons die faster than altered neurons in the frontocentral cortex



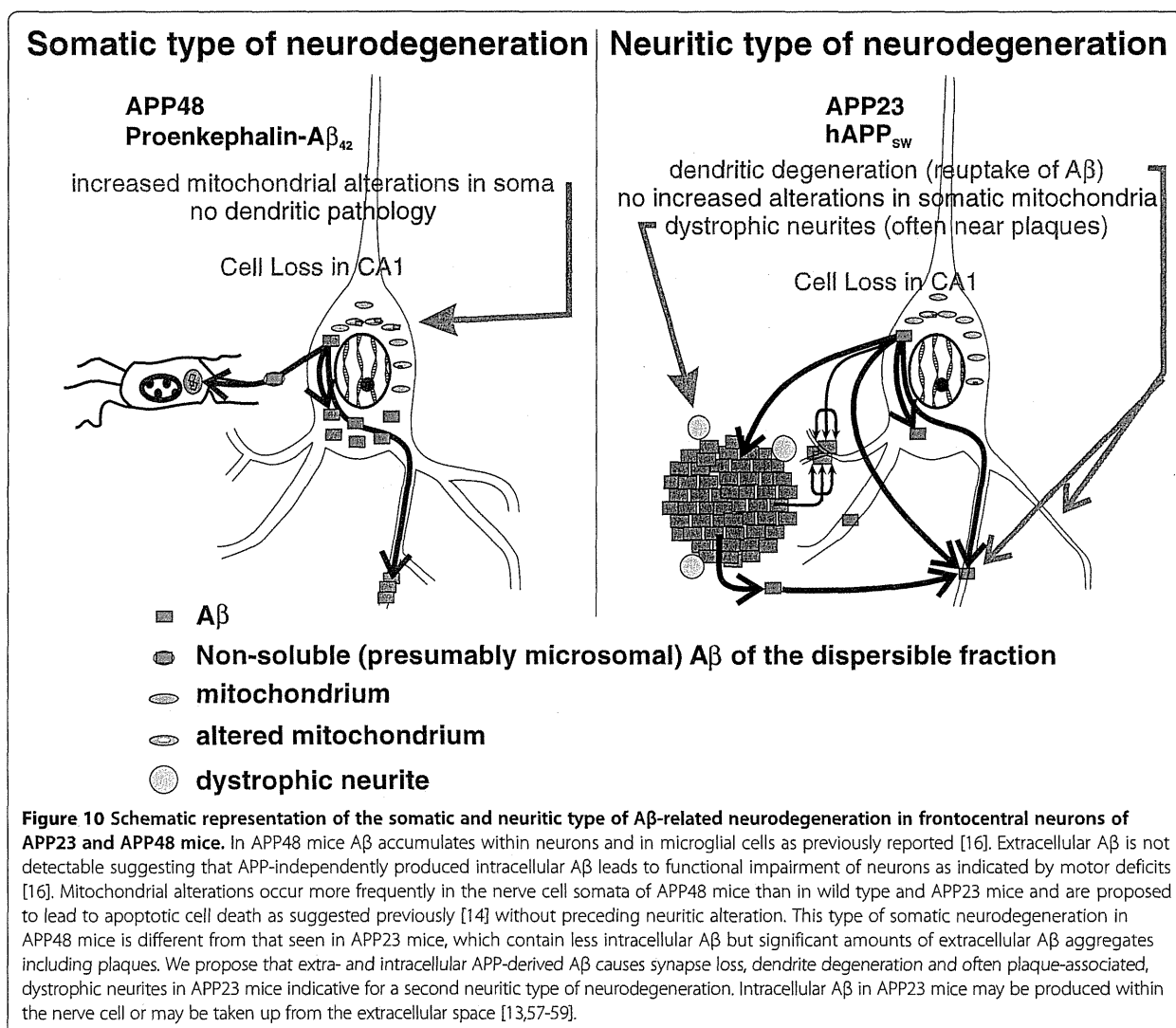

and do not accumulate at early stages of nerve cell degeneration. Since 3-month-old animals have more CA1 neurons than 15-18-month-old mice (Figure 6c) and the decrease in number was higher than the age-related loss of CA1 neurons in wild type mice it appears likely that the age-related loss of CA1 neurons is enhanced by A β toxicity in APP23 and APP48 mice.

Although both types of A β -related neurodegeneration were observed in artificial mouse models that were made to produce large amounts of A β there are arguments for the hypothesis that both mechanisms of A β -related neurodegeneration are relevant in AD: 1) synapse loss and dystrophic neurites especially around neuritic plaques are well known features of AD pathology [3,60,61] that might be explained in part by the neuritic type of A β -related neurodegeneration and 2) mitochondrial alterations are well known in AD cases as well [54] presumably

indicative for somatic type neurodegeneration in the presence of intracellular A β [10].

Conclusions

Our data suggest two independent mechanisms by which A β causes neurodegeneration (Figure 10): a neuritic type and a somatic type. The neuritic type of neurodegeneration is characterized by a loss of asymmetric synapses, degeneration of dendrites, occurrence of dystrophic neurites and is associated with the occurrence of APP-derived extra- and intracellular A β aggregates in APP23 mice. The somatic type of neurodegeneration shows mitochondrial alterations in the neuronal soma but no changes in neurite morphology of non-necrotic and non-apoptotic cells. It is linked to intraneuronal accumulation of APP-independently produced A β and functional changes in APP48 mice [16]. Both mechanisms may