Kumaki S, Sasahara Y, Kamachi Y, Muramatsu H, Morio T, Goi K, Sugita K, Urabe T, Takada H, Kojima S, Tsuchiya S, Hara T.	B-cell function after unrelated umbilical cord blood transplantation using a minimal-intensity conditioning regimen in patients with X-SCID.	Int J Hematol.	98	355-60	2013
Sugtita S, Ogawa M, Shimizu N, Morio T, Ohguro N, Nakai K, Maruyama K, Nagata K, Takeda A, Usui Y, Sonoda K, Takeuchi M, Mochizuki M.	Use of a comprehensive polymerase chain reaction system for diagnosis of ocular infectious diseases.	Ophthalmology.	120	1761-68	2013
Wada T, Muraoka M, Toma T, Imai T, Shigemura T, Agematsu K, Haraguchi K, Moriuchi H, Oh-Ishi T, Kitoh T, Ohara O, Morio T, Yachie A.	Rapid Detection of Intracellular p47phox and p67phox by Flow Cytometry; Useful Screening Tests for Chronic Granulomatous Disease.	J Clin Immunol	33	857-64	2013
Fukuda S, Nanki T, Morio T, Hasegawa H, Koike R, Miyasaka N.	Recurrent mitral valve regurgitation with neutrophil infiltration in a patient with multiple aseptic abscesses.	Mod Rheumatol.	in press		2013
Shimizu M, Kanegane H, Wada T, Motoyoshi Y, Morio T, Candotti F, Yachie A.	Aberrant glycosylation of IgA in Wiskott-Aldrich syndrome and X-linked thrombocytopenia.	J Allergy Clin Immunol	131	587-90	2013
Yoshimi A, Kamachi Y, Imai K, Watanabe N, Nakadate H, Kanazawa T, Ozono S, Kobayashi R, Yoshida M, Kobayashi C, Hama A, Muramatsu H, Sasahara Y, Jakob M, Morio T, Ehl S, Manabe A, Niemeyer C, Kojima S.	Wiskott–Aldrich syndrome presenting with a clinical picture mimicking juvenile myelomonocytic leukaemia.	Pediatr Blood Cancer	60	836-41	2013
Miyabe C, Miyabe Y, Miura NN, Takahashi K, Terashima Y, Morio T, Yamagata N, Ohno N, Shudo K, Suzuki J-I, Isobe M, Matsuhima K, Tsuboi R, Miyasaka N, Nanki T.	Am80, a retinoic acid receptor agonist, ameliorates murine vasculitis through the suppression of neutrophil migration and activation.	Arthritis Rheumatism.	65	503-12	2013
Kamae C, Nakagawa N, Sato H, Honma K, Mitsuiki N, Ohara O, Kanegane H, Pasic S, Pan-Hammerstrom Q, van Zelm MC, Morio T, Imai K, Nonoyama S.	Classification of common variable immunodeficiency by quantification of T cell receptor and Ig kappa-deleting recombination excision circles.	J Allerg Clin Immunol	131	1437-40	2013

Park TY, Kim SH, Shin YC, Lee NH, Lee RK, Shim JH, Glimcher LH, Mook-Jung I, Cheong E, Kim WK, Honda F, Morio T, Lim JS, Lee SK.	Amelioration of neurodegenerative diseases by cell death-induced cytoplasmic delivery of humanin.	J Control Release	166	307-15	2013
Kawasaki Y, Toyoda H, Otsuki S, Iwasa T, Iwamoto S, Azuma E, Itoh-Habe N, Wada H, Fujimura Y, Morio T, Imai K, Mitsuiki N, Ohara O, Komada Y.	A novel Wiskott-Aldrich syndrome protein mutation in an infant with thrombotic thrombocytopenic purpura.	Eur J Haematol	290	164-68	2013
Kobayashi Z, Akaza M, Numasawa Y, Ishihara S, Tomimitsu H, Nakamichi K, Saijo M, Morio T, Shimizu N, Sanjo N, Shintani S, Mizusawa H.	Failure of mefloquine therapy in progressive multifocal leukoencephalopathy: report of two Japanese patients without human immunodeficiency virus infection.	J Neurol Sci	324	190-94	2013
Isoda T, Takagi M, Piao J, Nakagama S, Sato M, Masuda K, Ikawa T, Azuma M, Morio T, Kawamoto H, Mizutani S.	Process for immune defect and chromosomal translocation during early thymocyte development lacking ATM.	Blood.	120 (4)	789-99	2012
Nakamura K, Du L, Tunuguntla R, Fike F, Cavalieri S, Morio T, Mizutani S, Brusco A, Gatti RA.	Functional characterization and targeted correction of ATM mutations identified in Japanese patients with ataxia-telangiectasia.	Hum Mutat.	33(1)	198-208	2012
Honda F, Kano H, Kanegane H, Nonoyama S, Kim ES, Lee SK, Takagi M, Mizutani S, Morio T.	The kinase Btk negatively regulates the production of reactive oxygen species and stimulation-induced apoptosis in human neutrophils.	Nat Immunol.	13(4)	369-78	2012
Honda F, Hane Y, Toma T, Yachie A, Kim ES, Lee SK, Takagi M, Mizutani S, Morio T.	Transducible form of p47phox and p67phox compensate for defective NADPH oxidase activity in neutrophils of patients with chronic granulomatous disease.	Biochem Biophys Res Commun.	417 (1)	162-8	2012

Sato R, Iiizumi S, Kim ES, Honda F, Lee SK, Adachi N, Koyama H, Mizutani S, Morio T.	Impaired cell adhesion, apoptosis, and signaling in WASP gene-disrupted Nalm-6 pre-B cells and recovery of cell adhesion using a transducible form of WASp.	Int J Hematol.	95(3)	299-310	2012
Miyabe C, Miyabe Y, Miura NN, Takahashi K, Terashima Y, Morio T, Yamagata N, Ohno N, Shudo K, Suzuki J-I, Isobe M, Matsuhima K, Tsuboi R, Miyasaka N, and Nanki T.	Am80, a retinoic acid receptor agonist, ameliorates murine vasculitis through the suppression of neutrophil migration and activation.	Arthritis Rheumatism.	65	503-12	2012
Nozaki T, Takada H, Ishimura M, Ihara K, Imai K, Morio T, Kobayashi M, Nonoyama S, Hara T.	Endocrine complications in primary immunodeficiency diseases in Japan.	Clinical Endocrinol.	77	628-34	2012
Nakajima K, Hayashi M, Tanuma N, Morio T.	An autopsy case of polymicrogyria and intracerebral calcification with death by intracerebral hemorrhage.	Neuropathology.	32	207-10.	2012
Jang SH, Lim JW, Morio T, Kim H.	Lycopene inhibits Helicobacter pylori-induced ATM/ATR-dependent DNA damage response in gastric epithelial AGS cells.	Free Radical Biol. Med.	52	607-15	2012
Kuramitsu M, Sato-Otsubo A, Morio T, Takagi M, Toki T, Terui K, RuNan W, Kanno H, Ohga S, Ohara A, Kojima S, Kitoh T, Goi K, Kudo K, Matsubayashi T, Mizue N, Ozeki M, Masumi A, Momose H, Takizawa K, Mizukami T, Yamaguchi K, Ogawa S, Ito E.	Extensive gene deletions in Japanese patients with Diamond–Blackfan anemia.	Blood.	119	2376-84	2012
Uchida Y, Matsubara K, Morio T, Kasawaki Y, Iwata A, Yura K, Kamimura K, Nigami H, Fukawya T.	Acute cerebellitis and concurrent encephalitis associated with parvovirus B19 infection.	Pediatr. Infect. Dis. J.	31	427	2012
Lee SW, Kim JH, Park MC, Park YB, Chae WJ, Morio T, Lee DH, Yang SH, Lee SK, Lee SK, Lee SK.	Alleviation of rheumatoid arthritis by cell-transducible methotrexate upon transcutaneous delivery.	Biomaterials.	33	1563-72	2012

Uchida Y, Matsubara K, Wada T, Oishi K, Morio T, Takada H, Iwata A, Yura K, Kamimura K, Nigami H, Fukuya T.	Recurrent bacterial meningitis by three different pathogens in an isolated asplenic child.	J Infect Chemother.	52	607-15	2012
Nagasawa M.	Epstein-Barr virus associated B cell lymphoma of recipient origin during the elimination of clonally infected T cells by allogeneic stem cell transplantation.	Case Rep Transplant.		164824	2012
Nagasawa M, Aoki Y.	A Pediatric Case of Systemic Lupus Erythematosus Developed 10 Years after Cord Blood Transplantation for Juvenile Myelomonocytic Leukemia.	Case Rep Transplant.		619126	2012
Kanegane H, Yang X, Zhao M, Yamato K, Inoue M, Hamamoto K, Kobayashi C, Hosono A, Ito Y, Nakazawa Y, Terui K, Kogawa K, Ishii E, Sumazaki R, Miyawaki T.	Clinical features and outcome of X-linked lymphoproliferative syndrome type 1 (SAP deficiency) in Japan identified by the combination of flow cytometric assay and genetic analysis.	Pediat Allergy Immunol	23	488-493	2012
Otsubo K, Horie S, Nomura K, Miyawaki T, Abe A, Kanegane H.	Acute promyelocytic leukemia following aleukemic leukemia cutis harboring NPM/RARA fusion gene.	Pediatr Blood Cancer	59	959-960	2012
Yang X, Wada T, Imadome K, Nishida N, Mukai T, Fujiwara M, Kawashima H, Kato F, Fujiwara S, Yachie A, Zhao X, Miyawaki T, Kanegane H.	Characterization of Epstein-Barr virus (EBV)-infected cells in EBV-associated hemophagocytic lymphohistiocytosis in two patients with X-linked lymphoproliferative syndrome type 1 and type 2.	Herpesviridae	3	1	2012
Yang X, Kanegane H, Nishida N, Imamura T, Hanamoto K, Miyashita R, Imai K, Nonoyama S, Sanayama K., Yamaide A, Kato F. Nagai K, Ishii E, van Zelm MC, Latour S, Zhao X D, Miyawaki T.	Clinical and Genetic Characteristics of XIAP Deficiency in Japan.	J Clin Immunol	32	411-420	2012

Shimizu M, Kuroda M, Sakashita N, Konishi M, Kaneda H, Igarashi N, Yamahana J, Taneichi H, Kanegane H, Ito M, Saito S, Ohta K, Taniguchi T, Furuichi K, Wada T, Nakagawa M, Yokoyama H, Yachie A.	Cytokine profiles of patients with enterohemorrhagic Escherichia coli O111-induced hemolytic-uremic syndrome.	Cytokine	60	694-700	2012
Oshima K, Nagase T, Imai K, Nonoyama S, Obara M, Mizukami T, Nunoi H, Kanegane H, Kuribayashi F, Amemiya S. Ohara O.	A dual reporter splicing assay using Halo Tag-containing proteins.	Curr Chem Genomics	6	27-37	2012
Nakaoka H, Kanegane H, Taneichi H, Miya K, Yang X, Nomura K, Takezaki S, Yamada M, Ohara O, Kamae C, Imai K, Nonoyama S, Wada T, Yachie A, Hershfield MS, Ariga T, Miyawaki T.	Delayed onset adenosine deaminase deficiency associated with acute disseminated encephalomyelitis.	Int J Hematol	95	692-696	2012
Mohammadzadeh I, Yeganeh M, Aghamohammadi A, Parvaneh N, Behniafard N, Abolhassani H, Tabassomi F, Hemmat M, Kanegane H, Miyawaki T, Ohara O, Rezaei N.	Severe primary antibody deficiency due to a novel mutation of micro heavy chain..	J Investig Allergol Clin Immunol	22	78-79	2012
Kanegane H, Taneichi H, Nomura K, Wada T, Yachie A, Imai K, Ariga T, Santisteban I, Hershfields MS, Miyawaki T.	Successful bone marrow transplantation with reduced intensity conditioning in a patient with delayed-onset adenosine deaminase deficiency.	Pediatr Transplant	17	E29-E32	2013
Morimoto A, Shimazaki C, Takahashi S, Yoshikawa K, Nishimura R, Wakita H, Kobayashi Y, Kanegane H, Tojo A, Imamura T, Imashuku S.; Japan LCH Study Group.	Therapeutic outcome of multifocal Langerhans cell histiocytosis in adults treated with the Special C regimen formulated by the Japan LCH Study Group.	Int J Hematol	97	103-108	2013
Nomura K, Hoshino A, Miyawaki T, Hama A, Kojima S, Kanegane H.	Neutropenia and myeloid dysplasia in a patient with delayed-onset adenosine deaminase deficiency.	Pediatr Blood Cancer.	60	885-886	2013

Marsh RA, Rao K, Satwani P, Lehmberg K, Müller I, Li D, Kim MO, Fischer A, Latour S, Sedlacek P, Barlogis V, Hamamoto K, Kanegane H, Milanovich S, Margolis DA, Dimmock D, Casper J, Douglas DN, Amrolia PJ, Veys P, Kumar AR, Jordan MB, Bleesing JJ, Filipovich AH.	Allogeneic hematopoietic cell transplantation for XIAP deficiency: an international survey reveals poor outcomes.	Blood	121	877-883	2013
Lee YW., Yang EA., Kang HJ., Yang X., Mitsuiki N., Ohara O., Miyawaki T., Kanegane H., and Lee JH.	Novel mutation of IL2RG gene in a Korean boy with X-linked severe combined immunodeficiency.	J Investig Allergol Clin Immunol	23	65-67	2013
Nishi M, Eguchi-Ishimae M, Wu Z, Gao W, Iwabuki H, Kawakami S, Tauchi H, Inukai T, Sugita K, Hamasaki Y, Ishii E, Eguchi M.	Suppression of the let-7b microRNA pathway by DNA hypermethylation in infant acute lymphoblastic leukemia with MLL gene rearrangements.	Leukemia.	27(2)	389-97	2013
Miura K, Sekine T, Takahashi K , Takita J, Harita Y, Ohki K, et al.	Mutational analyses of the ATP6V1B1 and ATP6V0A4 genes in patients with primary distal renal tubular acidosis	Nephrol Dial Transplant.	28(8)	2123-30	2013
Nishimura R, Takita J, Sato-Otsubo A, Kato M, et al.	Characterization of genetic lesions in rhabdomyosarcoma using a high-density single nucleotide polymorphism array.	Cancer Science	104 (7)	856-64	2013
Tumurkhuu M, Saitoh M, Takita J, Mizuno M, Mizuguchi M.	A novel SOS1 mutation in Costello/CFC syndrome affects singnaling in both RAS and PI3K pathways.	J Recept Signal Transduct.	33(2)	124-8	2012
Shinohara M, Saitoh M, Nishizawa D, Ikeda K, Hirose S, Takanashi J, Takita J, et al.	ADORA2A polymorphism predisposes children to encephalopathy with febrile status epilepticus.	Neurology	80(17)	1571-6	2013
Kato M, Yasui N, Seki M, Kishimoto H, Sato-Otsubo A, Hasegawa D, Kiyokawa N, Hanada R. Ogawa S, Manabe A, Takita J, Koh K.	Aggressive transformation of juvenile myelomonocytic leukemia associated with duplication of oncogenic KRAS in consequence of acquired uniparental disomy.	J Pediatr.	62(6)	1285-8	2013

Mori M, Hiwatari M, Takita J, Ida K, Kawaguchi H.	Successful syngeneic PBSC transplantation for a patient with refractory Evans syndrome.	Bone Marrow Transplant.	48	312-13	2012
Kato M, Shiozawa R, Koh K, Nagatoshi Y, Takita J, Ida K, Kikuchi A, Hanada R.	The Effect of the Order of Total Body Irradiation and Chemotherapy on Graft-Versus-Host Disease.	J Pediatr Hematol Oncol.	36(1)	e9-12	2014
Kato M, Horikoshi Y, Okamoto Y, Takahashi Y, Hasegawa D, Koh K, Takita J et al.	Second allogeneic hematopoietic SCT for relapsed ALL in children	Bone Marrow Transplant.	47	1307-11	2012
Shiba N, Park MJ, Taki T, Takita J et al.	CBL mutations in infant acute lymphoblastic leukaemia.	Br J Haematol.	156	672-4	2012
Miura K, Sekine T, Takamizawa M, Terashima H, Furuya A, Koh K, Takita J et al.	Early occurrence of nephrotic syndrome associated with cord blood stem cell transplantation.	Clin Exp Nephrol.	16	180-2	2012
Kawagishi, H.,Hashimoto, M., Nakamura, H., Tsugawa, T., Watanabe, A., Kontoyiannis, D. L., and Sugimoto, M.	HuR maintains replicative lifespan by suppressing ARF tumor suppressor.	Mol. Cell Biol.	33(10)	1886-900	2013
Gruber TA, Larson Gedman A, Zhang J, Koss CS, Marada S, Ta HQ, Chen SC, Su X, Ogden SK, Dang J, Wu G, Gupta V, Andersson AK, Pounds S, Shi L, Easton J, Barbato MI, Mulder HL, Manne J, Wang J, Rusch M, Ranade S, Ganti R, Parker M, Ma J, Radtke I, Ding L, Cazzaniga G, Biondi A, Kornblau SM, Ravandi F, Kantarjian H, Nimer SD, Döhner K, Döhner H, Ley TJ, Ballerini P, Shurtleff S, Tomizawa D, Adachi S, Hayashi Y, Tawa A, Shih LY, Liang DC, Rubnitz JE, Pui CH, Mardis ER, Wilson RK, Downing JR.	An Inv(16)(p13.3q24.3)-Encoded CBFA2T3-GLIS2 Fusion Protein Defines an Aggressive Subtype of Pediatric Acute Megakaryoblastic Leukemia.	Cancer Cell	22	683-697	2012

Doisaki S, Muramatsu H, Shimada A, Takahashi Y, Mori-Ezaki M, Sato M, Kawaguchi H, Kinoshita A, Sotomatsu M, Hayashi Y, Furukawa-Hibi Y, Yamada K, Hoshino H, Kiyoi H,	Somatic mosaicism for oncogenic NRAS mutations in juvenile myelomonocytic leukemia.	Blood	120	1485-1488	2012
Takita J, Yoshida K, Sanada M, Nishimura R, Okubo J, Motomura A, Hiwatari M, Oki K, Igarashi T, Hayashi Y, Ogawa S.	Novel splicing factor mutations in juvenile myelomonocytic leukemia.	Leukemia	26	1879-1898	2012
Yokoyama T, Toki T, Aoki Y, Kanezaki R, Park MJ, Kanno Y, Takahara T, Yamazaki Y, Ito E, Hayashi Y, Nakamura T.	Identification of TRIB1 R107L gain-of-function mutation in human acute megakaryocytic leukemia.	Blood	119	2608-2611	2012
Okubo J, Takita J, Chen Y, Oki K, Nishimura R, Kato M, Sanada M, Hiwatari M, Hayashi Y, Igarashi T, Ogawa S.	Aberrant activation of ALK kinase by a novel truncated form ALK protein in neuroblastoma.	Oncogene	31	4667-4676	2012
高木正稔, 今井耕輔, 森尾友宏, 水谷修紀.	原発性免疫不全症候群関連の免疫性血小板減少症	臨床血液	54(4)	357-64	2013
渡辺恵理, 阿部素子, 工藤寿子, 浜田聡, 糸洲倫江, 中内啓光, 森尾友宏, 渡辺信和	重症複合免疫不全症に対する臍帯血ミニ移植後の混合キメリズムの遷延	CYTOMETRY RESEARCH	23	41-9	2013
星野顕宏, 金兼弘和, 西田直徳, 野村恵子, 大賀正一, 宮脇利男	抗菌薬投与により治癒し得た再発性肝膿瘍を合併した慢性肉芽腫症の一例.	小児感染免疫	24	175-179	2012
道野淳子, 中出祥代, 佐竹伊津子, 西野主眞, 安村敏, 芳村直樹, 野村恵子, 金兼弘和	重症複合免疫不全症2例における同種骨髄細胞移植後のキメリズム解析.	日本輸血細胞治療学会誌	58	704-709	2012

書籍

著者氏名	論文タイトル名	書籍全体の編集者名	書　籍　名	出版社名	出版地	出版年	ページ
高木正稔	血液疾患の分子遺伝学的検査, 理解して出そう小児の検査	井田博幸	小児科診療増刊号	診断と治療社	東京	2013	172-177
高木正稔	自己免疫性リンパ増殖症候群(ALPS)およびALPS類縁疾患	近藤直実,平家俊男	自己炎症性疾患・自然免疫不全症とその近縁疾患	診断と治療社	東京	2012	296
高木正稔	がん化学療法（殺細胞剤）における副作用の疫学データと発現機序, 診断・治療の現状 腎尿細管転送障害症／ファンコニー症候群		副作用軽減化新薬開発	技術情報協会	東京	2012	35-40
水谷修紀	毛細血管拡張性運動失調		別冊日本臨床新領域症候群シリーズ(19) 先天代謝異常症候群(第2版)上 -病因・病態研究, 診断・治療の進歩	日本臨床社	大阪	2012	659-61
森尾友宏	原発性免疫不全症	福井次矢, 黒川清	ハリソン内科学第4版(原著第18版)	メディカル・サイエンス・インターナショ	東京	2013	2329-2339
森尾友宏	先天性免疫不全症 Wiskott-Aldrich症候群	遠藤文夫	最新ガイドライン準拠 小児科診断・治療指針	中谷書店	東京	2012	840
森尾友宏	リウマチ性疾患 アレルギー性疾患 先天性補体欠損症 免疫不全症.	門脇孝,永井良三	カラー版内科学	西村書店	東京	2012	1333
森尾友宏		新潟大学医歯学総合病院 生命科学医療センター	大学病院などの再生医療を支える細胞プロセッシング室運営マニュアル	星雲社	東京	2012	
森尾友宏	移植片対宿主病	大関武彦,古川漸,横田俊一郎,水口	今日の小児治療指針 第15版	医学書院	東京	2012	283-5

長澤正之, 水谷修紀	造血器腫瘍治療後の2次発がん		血液内科	科学評論社	東京	2012	718-25
長澤正之	臨床医学の展望2012 小児感染症学		日本医事新報	日本医事新報社	東京	2012	89-90
長澤正之	病期・病態・重症度からみた疾患別看護過程	井上智子, 佐藤千史	多剤耐性菌感染症第2版	医学書院	東京	2012	1334-41
金兼弘和	原発性免疫不全症.	大関武彦他	今日の小児治療指針第15版	医学書院	東京	2012	282-283
金兼弘和	免疫不全症- 4.免疫調節障害.	原 寿郎	小児の発熱A to Z-診断治療のTipsとPitfalls-	診断と治療社	東京	2012	174-177
金兼弘和	4.X連鎖リンパ増殖症候群(XLP).	近藤直実、平家俊男	自己炎症性疾患・自然免疫不全症とその近縁疾	診断と治療社	東京	2012	163-165
金兼弘和	Case 15. X連鎖リンパ増殖症候群(XLP)..	近藤直実、平家俊男	自己炎症性疾患・自然免疫不全症とその近縁疾	診断と治療社	東京	2012	230-233
西田直徳, 金兼弘和	コロナウイルス, ブニアウイルス, JCウイルス, プリオン	日本小児感染症学会	小児感染症マニュアル	東京医学社	東京	2012	548-561
滝田順子	貧血	五十嵐隆	こどもの病気ナビゲーター	メディカルレビュー社	東京	2012	117
滝田順子	血小板減少性紫斑病	五十嵐隆	こどもの病気ナビゲーター	メディカルレビュー社	東京	2012	116
滝田順子	アレルギー性紫斑病	五十嵐隆	こどもの病気ナビゲーター	メディカルレビュー社	東京	2012	115

Ⅴ. 別刷

Pediatr Blood Cancer 2013;60:836–841

Wiskott–Aldrich Syndrome Presenting With a Clinical Picture Mimicking Juvenile Myelomonocytic Leukaemia

Ayami Yoshimi, MD,[1]* Yoshiro Kamachi, MD,[2] Kosuke Imai, MD,[3] Nobuhiro Watanabe, MD,[4] Hisaya Nakadate, MD,[5] Takashi Kanazawa, MD,[6] Shuichi Ozono, MD,[7] Ryoji Kobayashi, MD,[8] Misa Yoshida, MD,[9] Chie Kobayashi, MD,[10] Asahito Hama, MD,[2] Hideki Muramatsu, MD,[2] Yoji Sasahara, MD,[11] Marcus Jakob, MD,[12] Tomohiro Morio, MD,[13] Stephan Ehl, MD,[14] Atsushi Manabe, MD,[15] Charlotte Niemeyer, MD,[1] and Seiji Kojima, MD[2]

Background. Wiskott–Aldrich syndrome (WAS) is a rare X-linked immunodeficiency caused by defects of the WAS protein (*WASP*) gene. Patients with WAS typically demonstrate micro-thrombocytopenia. ***Procedures.*** The report describes seven male infants with WAS that initially presented with leukocytosis, monocytosis, and myeloid and erythroid precursors in the peripheral blood (PB) and dysplasia in the bone marrow (BM), which was initially indistinguishable from juvenile myelomonocytic leukaemia (JMML). ***Results.*** The median age of affected patients was 1 month (range, 1–4 months). Splenomegaly was absent in four of these patients, which was unusual for JMML. A mutation analysis of genes in the RAS-signalling pathway did not support a diagnosis of JMML. Non-haematological features, such as eczema (n = 7) and bloody stools (n = 6), ultimately led to the diagnosis of WAS at a median age of 4 months (range, 3–8 months), which was confirmed by absent (n = 6) or reduced (n = 1) WASP expression in lymphocytes by flow cytometry (FCM) and a *WASP* gene mutation. Interestingly, mean platelet volume (MPV) was normal in three of five patients and six of seven patients demonstrated occasional giant platelets, which was not compatible with WAS. ***Conclusions.*** These data suggest that WAS should be considered in male infants presenting with JMML-like features if no molecular markers of JMML can be detected. Pediatr Blood Cancer 2013;60:836–841.
© 2012 Wiley Periodicals, Inc.

Key words: children; juvenile myelomonocytic leukaemia; Wiskott–Aldrich syndrome

INTRODUCTION

Wiskott–Aldrich syndrome (WAS) is a rare X-linked recessive disorder, characterized by micro-thrombocytopenia, eczematous skin disease, and recurrent infections. The incidence of WAS is 1–10 in 1 million male new-borns. Affected patients have a predisposition to autoimmune diseases and lymphoid malignancies [1,2]. The responsible gene is *WASP*, which encodes the 502 amino acid WASP protein [3]. WASP is expressed selectively in hematopoietic cells and is involved in cell signalling and cytoskeleton reorganization [3]. Specific types of defects in WASP are often but not invariably associated with the severity of disease and clinical phenotype. Lack of WASP expression causes the most severe phenotype (i.e., classic WAS), whereas inactivating *WASP* missense mutations allow residual protein expression and can cause less severe X-linked thrombocytopenia (XLT) [4,5]. Gain-of-function mutations generate X-linked neutropenia (XLN) [6,7].

Juvenile myelomonocytic leukaemia (JMML) is a rare disease in children that occurs with an estimated incidence of 1–2 cases per million [8]. JMML has characteristics of both myelodysplastic syndrome (MDS) and myeloproliferative disorders (MPD) and is categorized in the MDS/MPD category in the World Health Organization (WHO) classification [9–11]. Clinical and haematological manifestations of JMML include hepatosplenomegaly, skin rash, lymphadenopathy, leukoerythroblastosis, monocytosis, and thrombocytopenia. Recent studies show that deregulated activation of the RAS/MAPK signalling pathway plays a central role in the pathogenesis of JMML. Gene mutations in either the *RAS*, *PTPN11*, *NF1*, or *CBL* genes involved in this pathway are detected in about 80% of JMML patients [12–18].

Micro-thrombocytopenia is the key haematological finding in patients with WAS. However, myelopoiesis and erythropoiesis are usually not affected, despite the fact that WASP is expressed in various hematopoietic cells [19]. The present report describes seven cases of male infants with classical WAS who demonstrated haematological abnormalities mimicking JMML. Importantly, patients can present with JMML-like features before the full clinical manifestations of WAS become apparent. Moreover, nor-

[1]Department of Paediatrics and Adolescent Medicine, University of Freiburg, Freiburg, Germany; [2]Department of Paediatrics, Nagoya University Graduate School of Medicine, Nagoya, Japan; [3]Department of Paediatrics, Perinatal and Maternal Medicine, Tokyo Medical and Dental University, Tokyo, Japan; [4]Division of Haematology and Oncology, Children's Medical Center, Japanese Red Cross Nagoya First Hospital, Nagoya, Japan; [5]Department of Paediatrics, Kitasato University School of Medicine, Sagamihara, Japan; [6]Department of Paediatrics and Developmental Medicine, Gunma University Graduate School of Medicine, Gunma, Japan; [7]Department of Paediatrics and Child Health, Kurume University School of Medicine, Kurume, Japan; [8]Department of Paediatrics, Sapporo Hokuyu Hospital, Sapporo, Japan; [9]Division of Haemato-Oncology/Regeneration Medicine, Kanagawa Children's Medical Center, Kanagawa, Japan; [10]Department of Paediatrics, University of Tsukuba, Tsukuba, Japan; [11]Department of Paediatrics, Tohoku University Graduate School of Medicine, Sendai, Japan; [12]Department of Paediatrics and Adolescent Medicine, University of Regensburg, Regensburg, Germany; [13]Department of Paediatrics and Developmental Biology, Tokyo Medical and Dental University Graduate School of Medical and Dental Sciences, Tokyo, Japan; [14]Centre of Chronic Immunodeficiency, University of Freiburg, Freiburg, Germany; [15]Department of Paediatrics, St. Luke's International Hospital, Tokyo, Japan

Grant sponsor: Ministry of Health, Labour, and Welfare of Japan, Tokyo.

Conflict of interest: Nothing to report.

*Correspondence to: Ayami Yoshimi, MD, PhD, Department of Paediatrics and Adolescent Medicine, Paediatric Haematology and Oncology, University of Freiburg, Mathildenstrasse 1, 79106 Freiburg, Germany. E-mail: ayami.yoshimi@uniklinik-freiburg.de

Received 22 July 2012; Accepted 11 September 2012

© 2012 Wiley Periodicals, Inc.
DOI 10.1002/pbc.24359
Published online 28 September 2012 in Wiley Online Library (wileyonlinelibrary.com).

mal mean platelet volume (MPV) and the presence of the giant platelets complicated the diagnostic evaluation in some of our patients.

PATIENTS AND METHODS

Patients

In 2007, we described a case of a male patient (patient #1) with WAS who demonstrated JMML-like clinical features [20]. Briefly, thrombocytopenia was detected shortly after birth. He suffered from bloody diarrhoea from the age of 9 days. At the age of 42 days, leukocytosis with myeloid/erythroid precursors and monocytosis was detected. Bone marrow (BM) aspirates showed hypercellularity with significant predominance of myelopoiesis and dysplastic features. The morphological features were compatible with JMML. Subsequently, the white blood cell (WBC) count increased to 52.0×10^9/L with the appearance of peripheral blasts (3%) and persistent fever. Intravenous administration of various antibiotics had no effect on fever and leukocytosis. Oral 6-mercaptopurine (6-MP) was administered, which resulted in disappearance of leukocytosis. Positive results of cytomegalovirus (CMV)-IgM/IgG and a low level pp65 CMV-antigen (Ag) cells were transitionally noted without CMV-related symptoms. Intravenous administration of ganciclovir (GCV) led to the elimination of CMV-Ag but not to any improvement of JMML-like features. At the age of 7 months, mild atopic dermatitis-like eczema was recognized, which finally led to the clinical and molecular diagnosis of WAS.

The MDS committee of the Japanese Society of Paediatric Hematology/Oncology (JSPHO) study coordinating center of the European Working Group of MDS in Childhood (EWOG-MDS) perform the morphological review of peripheral blood (PB) and BM smears and laboratory examinations for the diagnosis of JMML in Japan and Germany, respectively. By January 2011, WAS was diagnosed in six Japanese males (including patient #1) and one German male who were initially referred with a suspected diagnosis of JMML. Patient #4 was recently reported [21]. Approval for the study was obtained from the institutional review board of Nagoya University, Nagoya, Japan, and University of Freiburg, Freiburg, Germany. Informed consent was provided by parents according to the Declaration of Helsinki.

Diagnostic Tests for Wiskott–Aldrich Syndrome

Intracellular WASP expression in lymphocytes was analysed by flow cytometry (FCM) by the standard method described previously [4,22]. DNA purification and sequencing of genomic DNA, RNA isolation, reverse transcription-polymerase chain reaction, and sequencing of cDNA for the mutational analysis of *WASP* gene was performed as reported previously [23].

Diagnostic Tests for Juvenile Myelomonocytic Leukemia

Mutational screening for *PTPN11*, *NRAS*, and *KRAS* genes was performed in six patients, as previously reported [24–27]. In patients #6 and #7, the c-CBL gene, which has been recently found in about 10% of JMML patients, was also screened as described previously [16,18]. None of the patients had clinical signs of neurofibromatosis type 1 (NF1). *In vitro* colony assay for granulocyte–macrophage colony stimulating factor (GM-CSF) hypersensitivity assay was performed as a supportive diagnostic tool for JMML as previously reported [28,29].

RESULTS

Clinical Characteristics and Laboratory Findings

The clinical characteristics of these patients are summarized in Table I. Thrombocytopenia and bloody diarrhoea were observed soon after birth in all patients except for patient #6. JMML-like clinical manifestations occurred within the first few months of life. Eczema developed between 0 and 3 months after birth in all patients. Splenomegaly was seen in three of seven patients and massive splenomegaly was present in two patients. At the presentation of JMML-like features, episodes of recurrent infections, which suggest an immunodeficiency, were not observed in any patients. However, in three patients, recurrent bacterial, or viral infections (cases #5, #6, and #7) were documented during the clinical course.

The laboratory findings at the presentation of JMML-like disease are summarized in Table II. The WBC count was increased in all patients except for in patient #7. Monocytosis and myeloid/erythroid precursors were seen in PB in all patients. All patients had anaemia. The MPV before platelet transfusions ranged between 6.9 and 7.9 fl (normal, 7.2–11.7 fl) in the five patients that were evaluated. Hb F levels were normal in three patients examined. The platelet morphology demonstrated anisocytosis in all patients. Occasional giant platelets, which are defined as platelets bigger than red cells, were observed in six patients. These features were unusual for WAS. Full BM with significant predominance of myelopoiesis and a marked left shift of the myeloid lineage was seen in all patients. The number of megakaryocytes was normal or increased. Dysplasia in megakaryopoiesis, myelopoiesis, and erythropoiesis was observed in seven, four, and four patients, respectively. The common dysplasia in the megakaryopoiesis included hypolobulations of nuclei and small megakaryocytes with single or double round nuclei. In the myelopoiesis, nuclear abnormalities such as double nuclei, ring nuclei, or pseudo-Pelger–Huet anomaly nuclei were often seen. The dysplasia of erythropoiesis was mild, if observed, and included nuclear lobulation and double nuclei. The karyotype was normal in all patients. The serum levels of immunoglobulin were variable (Table II). Evaluation of T cell function revealed normal responses to phytohemagglutinin and concanavalin A in the four patients that were examined. The numbers of peripheral T and B cells and the CD4/8 ratio were normal in four patients. Patient #7 demonstrated B-lymphocytopenia and an elevated CD4/8 ratio.

Diagnostic Tests for Juvenile Myelomonocytic Leukemia

Molecular analysis of *PTPN11*, *N-RAS*, and *K-RAS* genes (n = 7) and the c-*CBL* gene (n = 2) documented no mutations in any of the examined patients. *In vitro* GM-CSF hypersensitivity was performed in all patients but patient #1 and was positive only in patient #4.

Diagnostic Tests for Wiskott–Aldrich Syndrome

FCM analysis showed absent (n = 6) or reduced (n = 1) WASP expression in the lymphocytes, which led to the confirmation of a diagnosis of WAS (Table III). Mutations of *WASP* genes

Pediatr Blood Cancer DOI 10.1002/pbc

TABLE I. Clinical Features of the Patients

Patient	1	2	3	4	5	6	7
Age at the detection of thrombocytopenia	At birth	At birth	At birth	At birth	1 month	4 months	2 months
Age at the onset of JMML like haematological features	1 month	3 months	1 month	1 month	1 month	4 months	2 months
Age at the onset of eczema	1 month	3 months	Soon after birth	3 months	1 month	3 months	2 months
Age at the onset of bloody diarrhoea	At birth	20 days	At birth	1 week	1 month	No	1 month
Hepatomegaly/splenomegaly (cm under the costal margin)	Yes (3)/no	Yes (3)/yes#	No/no	No/no	No/no	Yes (5)/yes (7.5)	Yes (6)/yes (6)
Infectious episodes before the diagnosis of WAS	CMV antigenemia	No episode	No episode	No episode	Fever of unknown origin	Otitis media	Adenovirus and Rotavirus in stool
Infectious episodes between the diagnosis of WAS and HSCT	No episode	No episode	No episode	No episode	Bacterial and RSV pneumonia Rotavirus gastroenteritis	Otitis media Anal abscess	CMV pneumonia
HSCT (age)	10 months	10 months	17 months	4 months	18 months	13 months	7 months
Donor/stem cell source	U-CBT	MSD-BMT	U-CBT	MSD-BMT	1 antigen MMUD-BMT	MUD-BMT	MUD-BMT
Survival (age at the time of the last follow-up)	Alive (6 years 5 months)	Alive (5 years 4 months)	Alive (4 years 8 months)	Alive (12 months)	Alive (1 year 9 months)	Alive (1 year 6 months)	Alive (1 year 7 months)

JMML, juvenile myelomonocytic leukaemia; WAS, Wiskott–Aldrich syndrome; RSV, respiratory syncytial virus; CMV, cytomegalovirus; # splenomegaly was noted only by ultrasound; HSCT, hematopoietic stem cell transplantation; U-CBT, unrelated cord blood transplantation; MSD-BMT, bone marrow transplantation from an HLA matched sibling donor; MUD-BMT, BMT from an HLA matched unrelated donor; MMUD-BMT, BMT from an HLA-mismatched unrelated donor.

TABLE II. Laboratory Findings Accompanying the Juvenile Myelomonocytic Leukaemia-Like Haematological Features

Patient	1	2	3	4	5	6	7
Peripheral blood							
WBC count ($\times 10^9$/L)	35.5–50.0	12.0–18.0	13.5–22.1	15.0	35.0–50.0	6.0–12.0	7.5
Monocyte count ($\times 10^9$/L)	8.9	1.0–1.5	8	2.3	1.1	1.0–1.5	1.3
Blasts (%)	3	2	2	4	2	0	1
Immature myeloid/erythroid cells	Yes/Yes	Yes/Yes	Yes/Yes	Yes/Yes	Yes/Yes	Yes/Yes	Yes/Yes
Eosinophils (%)	3	12	4	7	2	5	2
Platelet count ($\times 10^9$/L)	44	40–90	31	24	53	11	26
MPV (fl)[a]	7.0	7.4	NE	6.9	7.5	NE	7.9
Platelet anisocytosis/giant platelets	Yes/Yes	Yes/Yes	Yes/Yes	Yes/No	Yes/Yes	Yes/Yes	Yes/Yes
Hb (g/dl)	8.9	8.0	9.2	6.1	11.6	9.5	8.0
Bone marrow							
Cellularity	Full[b]	Full	Full	Full	Full	Full	Full
M/E ratio	33	4	7	5.4	11	2	2
Blasts (%)	3.5	0.5	1	0	2	3.5	2
Karyotype	46,XY	46,XY	46,XY	46, XY	46, XY	46,XY	46,XY
Immunological examination							
Age at examination (months)	8	5	2	2	10	4	2/3/5
IgG (mg/dl)	2,554	468	638	102	792	3,780	1,170/2,120/2,070
IgM (mg/dl)	156	64	37	<5	33	353	122/244/156
IgA (mg/dl)	49	52	38	39	129	124	25/45.4/58.2
IgE (mg/dl)	494	368	89	8	16	1,330 (10 months)	258/693/7,995
LBT (PHA, ConA)	Normal	Normal	NE	NE	NE	Normal	Normal
CD4/8 ratio	Normal	Normal	NE	Normal	NE	Normal	Increased (7.0/22.2/1.1)

WBC, white blood cell; MPV, mean platelet volume; M/E myeloid-/erythroid-cells; LBT, lymphoblastic test; PHA, phytohemagglutinin; conA, concanavalin A; NE, not evaluated. [a]Normal range (7.2–11.7 fl). [b]The cellularity was high (full bone marrow), which was normal for infants.

varied between patients. In patient #1, sequencing of *WASP* cDNA identified five nucleotides (CCGGG) inserted at position c.387 in exon 4, causing a frameshift at codon 140 that gave rise to a premature stop signal at codon 262, as reported previously [20]. Patients #2 and #3 had previously known nonsense mutations in exon 1 and exon 4, which led to the absence of WASP expression and a moderate to severe clinical phenotype of WAS [4,30–32]. Patient #4 had a known deletion in intron 8, which cause a frameshift and absence of WASP expression [4,5]. Patient #5 had a known splice anomaly in intron 6, which reduced expression of WASP and led to a clinical phenotype of either XLP or WAS [4,32]. Patient #6 had known deletion in exon 1, which was associated with a classic WAS phenotype [33]. Patient #7 had a nonsense mutation in exon 1, which has not been previously described.

Clinical Course of Patients

Patient #1 received 6-MP to control leukocytosis. In other patients, the JMML-like features were stable until allogeneic hematopoietic stem cell transplantation (HSCT), which was performed at the age of 4–18 months. All patients are alive after HSCT at the time of the last follow-up (Table I). Graft failure was observed in patient #7, and a second HSCT is currently planned for this patient.

DISCUSSION

Although WASP is expressed ubiquitously in hematopoietic cells and although *in vitro* results suggest that WASP is involved in the proliferation and differentiation of all hematopoietic progenitors, overt defects are restricted to micro-thrombocytopenia and immune-dysfunction in classical WAS. We previously described a case of a male presenting with a clinical picture of JMML, in whom WAS was ultimately diagnosed (patient #1) [20]. These haematological abnormalities had not been previously reported in patients with WAS. Since then, we have encountered six additional patients with WAS who presented with similar clinical characteristics. Morphological features were not distinguishable from JMML. Moreover, normal MPV and the presence

TABLE III. Results of the Diagnostic Tests for Wiskott–Aldrich Syndrome

Patient	1	2	3	4	5	6	7
Age at examinations	8 months	4 months	4 months	3 months	8 months	4 months	3 months
WASP protein expression	Absence	Absence	Absence	Absence	Reduced	Absence	Absence
WASP mutation	Exon 4	Exon 1	Exon 4	Intron 8	Intron 6	Exon1	Exon 1
	c.387–421 ins 5nt	c.37C>T	c.424C>T	c.777+1_+4 delGTGA	c.559+5G>A	c.31delG	c.C55>T
Mutation type	Insertion	Nonsense	Nonsense	Deletion	Splice anomaly	Deletion	Nonsense
Predicted protein change	Frameshift stop aa 262	R13X	Q142X	Frameshift stop aa 246	Frameshift stop aa 190	Frameshift stop aa 37	Q19X

of giant platelets in three and six patients, respectively, initially argued against a diagnosis of WAS, because micro-thrombocytes are known as a key diagnostic feature of WAS and XLP. The JMML-like features developed shortly after birth in all patients, before the full clinical picture of WAS become apparent. In our patients with JMML-like features, signs of immune defects were not present. Without recent advances in molecular diagnostic tests for WAS and JMML, it might otherwise be impossible to establish a diagnosis of WAS in these patients. Absent or reduced WASP expression by FCM–WASP and detection of *WASP* mutation ultimately led to a diagnosis of WAS. The mutations were distributed in different exons and introns, and there was no clustering. Thrombocytopenia since birth and some of the observed clinical features (e.g., atopic dermatitis-like eczema, persistent bloody stool, lack of splenomegaly) were unusual for JMML but were compatible with WAS.

The deregulated RAS signalling pathway plays a central role in the pathogenesis of JMML, and mutational analyses of *PTPN11*, *RAS*, and *c-CBL* genes located in the RAS signalling pathway have become important diagnostic tests. Mutations of one of these genes and a clinical diagnosis of NF1 can be found in more than 80% of patients with JMML. However, in up to 20% of patients without any molecular markers, a diagnosis of JMML relies on unspecific clinical and laboratory observations. We suggest that WAS should be considered within the differential diagnosis in male infants with clinical features of JMML if no mutations of the RAS signalling pathway can be detected. Importantly, clinicians should not exclude a diagnosis of WAS if the MPV is normal or if giant platelets are present. Rarely, patients with WAS can present with normal or large platelets [34,35].

The pathogenesis of JMML-like feature in these patients is unknown. There is no evidence that WASP is related to the RAS signalling pathway. The activation of this pathway does not seem to be a major cause of JMML-like features in our patients, because GM-CSF hypersensitivity was demonstrated only in one of six patients examined. Patients with WAS have an increased risk of viral infections. CMV, Epstein–Barr virus (EBV) and human herpes virus-6 (HHV-6) infections can mimic JMML in infants [36,37]. However, extensive screening failed to detect viral infections at the time, at which these patients presented with JMML-like features, except for patient #1, in whom CMV antigen was detected.

Leukocyte adhesion deficiency (LAD)-1 is a rare immunodeficiency caused by a mutation in the beta-2 integrin gene. The firm adhesion of leukocyte to the blood vessel wall is defective in LAD-1, which results in leukocytosis, mimicking JMML [38]. A defect of leukocyte adhesion due to abnormal integrin beta clustering has been described in the context of WAS [39]. A mechanism similar to that seen in LAD1 may be present in WAS with JMML-like features.

A recent report showed that WASP localizes to not only the cytoplasm but also to the nucleus and has a role in the transcriptional regulation at the chromatin level in lymphocytes [40]. Active *WASP* mutations, which cluster within the GTP-ase binding domain of WASP (L270P, S272P, and I294T), cause XLN and myelodysplasia [6,7]. Further, increased apoptosis associated with increased genomic instability in myeloid cells and lymphocytes has been described in the context of active *WASP* mutations [41,42]. Further research may identify new roles of WASP in transcriptional regulation and genomic stability in haematopoiesis, which may explain the JMML-like features, seen in WAS patients.

In conclusion, WAS should be considered in the differential diagnosis in male infants presenting with JMML-like features if no molecular markers of JMML can be demonstrated. A normal MPV and the presence of giant platelets do not exclude a diagnosis of WAS. Clinical information, such as bloody stool and eczema, may be helpful in pursuing a diagnosis of WAS in an infant with JMML like features.

ACKNOWLEDGMENT

We thank the members of the MDS committee of the JSPHO and the EWOG-MDS. We also thank Dr. Masahumi Onodera (National Medical Center for Children and Mothers Research Institute, Tokyo, Japan) and Dr. Klaus Schwarz (Institute for Transfusion Medicine, University of Ulm, Ulm, Germany) for the mutational analysis of the *WASP* gene in patients #5 and #7, respectively. We also thank Dr. Eva Jacobsen and Dr. Ansgar Schulz (Department of Paediatrics and Adolescent Medicine, University Hospital Ulm, Ulm, Germany) for FACS analysis of WASP expression in patient #7 and thank Dr. Kenichi Koike (Shinshu University School of Medicine, Matsumoto, Japan), Dr. Christian Flotho and Dr. Thomas Gorr for the mutational analysis of *PTPN11*, *RAS*, *c-CBL* gens in patients #6 and #7.

REFERENCES

1. Bosticardo M, Marangoni F, Aiuti A, et al. Recent advances in understanding the pathophysiology of Wiskott–Aldrich syndrome. Blood 2009;113:6288–6295.
2. Thrasher AJ, Burns SO. WASP: A key immunological multitasker. Nat Rev Immunol 2010;10: 182–192.
3. Derry JM, Ochs HD, Francke U. Isolation of a novel gene mutated in Wiskott–Aldrich syndrome. Cell 1994;78:635–644.
4. Imai K, Morio T, Zhu Y, et al. Clinical course of patients with WASP gene mutations. Blood 2004;103:456–464.
5. Jin Y, Mazza C, Christie JR, et al. Mutations of the Wiskott–Aldrich syndrome protein (WASP): Hotspots, effect on transcription, and translation and phenotype/genotype correlation. Blood 2004;104:4010–4019.
6. Devriendt K, Kim AS, Mathijs G, et al. Constitutively activating mutation in WASP causes X-linked severe congenital neutropenia. Nat Genet 2001;27:313–317.
7. Ancliff PJ, Blundell MP, Cory GO, et al. Two novel activating mutations in the Wiskott–Aldrich syndrome protein result in congenital neutropenia. Blood 2006;108:2182–2189.
8. Hasle H, Wadsworth LD, Massing BG, et al. A population-based study of childhood myelodysplastic syndrome in British Columbia, Canada. Br J Haematol 1999;106:1027–1032.
9. Baumann I, Benett J, Niemeyer CM, et al. Juvenile myelomonocytic leukemia. In: Swerdlow S, Campo E, Harris N, et al, editors. WHO classification of tumors of haematopoietic and lymphoid tissues. Lyon: IARC Press; 2008. 82–86.
10. Niemeyer CM, Arico M, Basso G, et al. Chronic myelomonocytic leukemia in childhood: A retrospective analysis of 110 cases. European Working Group on Myelodysplastic Syndromes in Childhood (EWOG-MDS). Blood 1997;89:3534–3543.
11. Yoshimi A, Kojima S, Hirano N. Juvenile myelomonocytic leukemia: Epidemiology, etiopathogenesis, diagnosis, and management considerations. Paediatr Drugs 2010;12:11–21.
12. Tartaglia M, Niemeyer CM, Song X, et al. Somatic *PTPN11* mutations in juvenile myelomonocytic leukemia, myelodysplastic syndromes and acute myeloid leukemia. Nat Genet 2003;34:148–150.
13. Flotho C, Valcamonica S, Mach-Pascula S, et al. RAS mutations and clonality analysis in children with juvenile myelomonocytic leukemia (JMML). Leukemia 1999;13:32–37.
14. Side L, Taylor B, Cayouette M, et al. Homozygous inactivation of the NF1 gene in bone marrow cells from children with neurofibromatosis type 1 and malignant myeloid disorders. N Engl J Med 1997;336:1713–1720.
15. Le DT, Kong N, Zhu Y, et al. Somatic inactivation of *Nf1* in hematopoietic cells results in a progressive myeloproliferative disorder. Blood 2004;103:4243–4250.
16. Niemeyer CM, Kang MW, Shin DH, et al. Germline CBL mutations cause developmental abnormalities and predispose to juvenile myelomonocytic leukemia. Nat Genet 2010;42:794–800.
17. Loh ML, Sakai DS, Flotho C, et al. Mutations in CBL occur frequently in juvenile myelomonocytic leukemia. Blood 2009;114:1859–1863.
18. Muramatsu H, Makishima H, Jankowska AM, et al. Mutations of an E3 ubiquitin ligase c-Cbl but not TET2 mutations are pathogenic in juvenile myelomonocytic leukemia. Blood 2010;115: 1969–1975.
19. Kajiwara M, Nonoyama S, Eguchi M, et al. WASP is involved in proliferation and differentiation of human haemopoietic progenitors in vitro. Br J Haematol 1999;107:254–262.
20. Watanabe N, Yoshimi A, Kamachi Y, et al. Wiskott–Aldrich syndrome is an important differential diagnosis in male infants with juvenile myelomonocytic leukemialike features. J Pediatr Hematol Oncol 2007;29:836–838.
21. Sano H, Kobayashi R, Suzuki D, et al. Wiskott–Aldrich syndrome with unusual clinical features similar to juvenile myelomonocytic leukemia. Int J Hematol 2012;96:279–283.
22. Yamada M, Ariga T, Kawamura N, et al. Determination of carrier status for the Wiskott–Aldrich syndrome by flow cytometric analysis of Wiskott–Aldrich syndrome protein expression in peripheral blood mononuclear cells. J Immunol 2000;165:1119–1122.
23. Itoh S, Nonoyama S, Morio T, et al. Mutations of the WASP gene in 10 Japanese patients with Wiskott–Aldrich syndrome and X-linked thrombocytopenia. Int J Hematol 2000;71:79–83.

24. Yoshida N, Yagasaki H, Xu Y, et al. Correlation of clinical features with the mutational status of GM-CSF signaling pathway-related genes in juvenile myelomonocytic leukemia. Pediatr Res 2009;65: 334–340.
25. Yamamoto T, Isomura M, Xu Y, et al. PTPN11, RAS and FLT3 mutations in childhood acute lymphoblastic leukemia. Leuk Res 2006;30:1085–1089.
26. Mitani K, Hangaishi A, Imamura N, et al. No concomitant occurrence of the N-ras and p53 gene mutations in myelodysplastic syndromes. Leukemia 1997;11:863–865.
27. Tartaglia M, Martinelli S, Cazzaniga G, et al. Genetic evidence for lineage-related and differentiation stage-related contribution of somatic PTPN11 mutations to leukemogenesis in childhood acute leukemia. Blood 2004;104:307–313.
28. Emanuel PD, Bates LJ, Castleberry RP, et al. Selective hypersensitivity to granulocyte–macrophage colony-stimulating factor by juvenile chronic myeloid leukemia hematopoietic progenitors. Blood 1991;77:925–929.
29. Emanuel PD, Bates LJ, Zhu SW, et al. The role of monocyte-derived hemopoietic growth factors in the regulation of myeloproliferation in juvenile chronic myelogenous leukemia. Exp Hematol 1991;19: 1017–1024.
30. Jo EK, Futatani T, Kanegane H, et al. Mutational analysis of the WASP gene in 2 Korean families with Wiskott–Aldrich syndrome. Int J Hematol 2003;78:40–44.
31. Qasim W, Gilmour KC, Heath S, et al. Protein assays for diagnosis of Wiskott–Aldrich syndrome and X-linked thrombocytopenia. Br J Haematol 2001;113:861–865.
32. Lemahieu V, Gastier JM, Francke U. Novel mutations in the Wiskott–Aldrich syndrome protein gene and their effects on transcriptional, translational, and clinical phenotypes. Hum Mutat 1999;14:54–66.
33. Ariga T, Yamada M, Sakiyama Y. Mutation analysis of five Japanese families with Wiskott–Aldrich syndrome and determination of the family members' carrier status using three different methods. Pediatr Res 1997;41:535–540.
34. Patel PD, Samanich JM, Mitchell WB, et al. A unique presentation of Wiskott–Aldrich syndrome in relation to platelet size. Pediatr Blood Cancer 2011;56:1127–1129.
35. Knox-Macaulay HH, Bashawri L, Davies KE. X linked recessive thrombocytopenia. J Med Genet 1993;30:968–969.
36. Manabe A, Yoshimasu T, Ebihara Y, et al. Viral infections in juvenile myelomonocytic leukemia: Prevalence and clinical implications. J Pediatr Hematol Oncol 2004;26:636–641.
37. Herrod HG, Dow LW, Sullivan JL. Persistent Epstein–Barr virus infection mimicking juvenile chronic myelogenous leukemia: Immunologic and hematologic studies. Blood 1983;61:1098–1104.
38. Karow A, Baumann I, Niemeyer CM. Morphologic differential diagnosis of juvenile myelomonocytic leukemia–pitfalls apart from viral infection. J Pediatr Hematol Oncol 2009;31:380.
39. Zhang H, Schaff UY, Green CE, et al. Impaired integrin-dependent function in Wiskott–Aldrich syndrome protein-deficient murine and human neutrophils. Immunity 2006;25:285–295.
40. Taylor MD, Sadhukhan S, Kottangada P, et al. Nuclear role of WASp in the pathogenesis of dysregulated TH1 immunity in human Wiskott–Aldrich syndrome. Sci Transl Med 2010;2:37ra44.
41. Westerberg LS, Meelu P, Baptista M, et al. Activating WASP mutations associated with X-linked neutropenia result in enhanced actin polymerization, altered cytoskeletal responses, and genomic instability in lymphocytes. J Exp Med 2010;207:1145–1152.
42. Moulding DA, Blundell MP, Spiller DG, et al. Unregulated actin polymerization by WASp causes defects of mitosis and cytokinesis in X-linked neutropenia. J Exp Med 2007;204:2213–2224.

ORIGINAL ARTICLE CLINICAL IMMUNOLOGY

Clinical features and outcome of X-linked lymphoproliferative syndrome type 1 (SAP deficiency) in Japan identified by the combination of flow cytometric assay and genetic analysis

Hirokazu Kanegane[1], Xi Yang[1], Meina Zhao[1], Kazumi Yamato[2], Masami Inoue[3], Kazuko Hamamoto[4], Chie Kobayashi[5,6], Ako Hosono[7], Yoshikiyo Ito[8], Yozo Nakazawa[9], Kiminori Terui[10], Kazuhiro Kogawa[11], Eiichi Ishii[12], Ryo Sumazaki[6] & Toshio Miyawaki[1]

[1]Department of Pediatrics, Graduate School of Medicine, University of Toyama, Toyama, Japan; [2]Department of Pediatrics, Graduate School of Medicine, Osaka City University, Osaka, Japan; [3]Department of Hematology/Oncology, Osaka Medical Center and Research Institute for Maternal and Child Health, Izumi, Japan; [4]Department of Pediatrics, Hiroshima Red Cross Hospital and Atomic-bomb Survivors Hospital, Hiroshima, Japan; [5]Department of Pediatrics, Ibaraki Children's Hospital, Mito, Japan; [6]Department of Child Health, Institute of Clinical Medicine, University of Tsukuba, Tsukuba, Japan; [7]Department of Pediatrics, National Cancer Center Hospital, Tokyo, Japan; [8]Department of Hematology, Harasanshin Hospital, Fukuoka, Japan; [9]Department of Pediatrics, Shinshu University Graduate School of Medicine, Matsumoto, Japan; [10]Department of Pediatrics, Hirosaki University Graduate School of Medicine, Hirosaki, Japan; [11]Department of Pediatrics, National Defense Medical College, Tokorozawa, Japan; [12]Department of Pediatrics, Ehime University Graduate School of Medicine, Toon, Japan

To cite this article: Kanegane H, Yang Xi, Zhao M, Yamato K, Inoue M, Hamamoto K, Kobayashi C, Hosono A, Ito Y, Nakazawa Y, Terui K, Kogawa K, Ishii E, Sumazaki R, Miyawaki T. Clinical features and outcome of X-linked lymphoproliferative syndrome type 1 (SAP deficiency) in Japan identified by the combination of flow cytometric assay and genetic analysis. *Pediatric Allergy Immunology* 2012: **23**: 488–493.

Keywords
flow cytometry; genetic analysis; hematopoietic stem cell transplantation; SLAM-associated protein; X-linked lymphoproliferative syndrome

Correspondence
Hirokazu Kanegane, Department of Pediatrics, Graduate School of Medicine, University of Toyama, 2630 Sugitani, Toyama, Toyama 930-0194, Japan
Tel.: 81 76 434 7313
Fax: 81 76 434 5029
E-mail: kanegane@med.u-toyama.ac.jp

Accepted for publication 18 January 2012

DOI:10.1111/j.1399-3038.2012.01282.x

Abstract

Objective: X-linked lymphoproliferative syndrome (XLP) type 1 is a rare immunodeficiency, which is caused by mutations in *SH2D1A* gene. The prognosis of XLP is very poor, and hematopoietic stem cell transplantation (HSCT) is the only curative therapy. We characterized the clinical features and outcome of Japanese patients with XLP-1.

Methods: We used a combination of flow cytometric analysis and genetic analysis to identify XLP-1 and reviewed the patient characteristics and survival with HSCT.

Results: We identified 33 patients from 21 families with XLP-1 in Japan. Twenty-one of the patients (65%) who did not undergo a transplant died of the disease and complications. Twelve patients underwent HSCT, and 11 of these (92%) survived.

Conclusion: We described the clinical characteristics and outcomes of Japanese patients with XLP-1, and HSCT was the only curative therapy for XLP-1. The rapid and accurate diagnosis of XLP with the combination of flow cytometric assay and genetic analysis is important.

X-linked lymphoproliferative syndrome (XLP) is a rare inherited immunodeficiency estimated to affect approximately one in one million males, although it may be under-diagnosed (1). XLP is characterized by extreme vulnerability to Epstein–Barr virus (EBV) infection, and the major clinical phenotypes of XLP include fulminant infectious mononucleosis (FIM) or EBV-associated hemophagocytic lymphohistiocytosis (HLH) (60%), lymphoproliferative disorder (30%), and dysgammaglobulinemia (30%) (2). In addition, XLP is associated with a variety of other clinical manifestations including vasculitis, aplastic anemia, and pulmonary lymphoid granulomatosis. Patients with XLP often develop more than one phenotype over time.

The responsible gene was first identified as *SH2D1A/SLAM-associated protein (SAP)* located in the region of Xq25 (3–5). However, some of the presumed patients with

XLP do not harbor *SH2D1A* mutations, although they are clinically and even histologically similar to XLP patients with *SH2D1A* mutations. A second causative gene that encodes X-linked inhibitor of apoptosis protein (XIAP), namely *XIAP* or *BIRC4* gene, has been identified (6). Patients with XLP-2 (XIAP deficiency) sometimes present with splenomegaly and hemorrhagic colitis, but no lymphoma. The *SH2D1A* and *XIAP* genes are close together at Xq25, but the molecular pathogenesis and clinical features of these diseases seem to be distinct (7, 8).

The vast majority of patients with XLP die in childhood; the survival rate is very poor, even with treatment (2). Hematopoietic stem cell transplantation (HSCT) is the only curative therapy for XLP (9, 10). Therefore, rapid definitive diagnosis and immediate treatment are extremely significant for better prognosis and survival of patients with XLP. We previously established the anti-SAP monoclonal antibody (mAb) and applied it to flow cytometric diagnosis of patients with XLP-1 (11). We performed a nationwide survey for XLP-1 with the flow cytometric assay and genetic analysis and identified a total of 33 patients from 21 families with XLP-1 in Japan (11–15). In this study, we elucidated the clinical and genetic characteristics of these patients. Twelve patients with XLP-1 underwent HSCT, and 11 of these (92%) survived. We also describe the outcomes of HSCT in Japan.

Materials and methods

Study subjects

The subjects in this study were largely male patients with FIM or EBV–HLH treated until the end of 2011. In addition, a few male patients with lymphoma or hypogammaglobulinemia with unknown genetic origin were suspected of having XLP. After written informed consent was obtained, 5–10 ml of venous blood was collected into heparin-containing syringes and delivered to the laboratory. Patients and families provided informed consent for genetic analyses in accordance with the 1975 Declaration of Helsinki, and the study protocol was approved by the Ethics Committee of the University of Toyama. Several patients were described in our previous reports (11–15).

Flow cytometric analysis of SAP

Flow cytometric analysis of SAP was performed as previously described (11, 12). The peripheral blood mononuclear cells (PBMC) were isolated by Ficoll–Hypaque density gradient centrifugation and immediately fixed in 1% paraformaldehyde for 30 min at room temperature and then permeabilized in 0.5% saponin for 15 min on ice. To test the expression of SAP in lymphocytes, these cells were incubated with 2 μg/ml anti-SAP mAb, termed KST-3 (rat IgG1) or irreverent rat IgG1, for 20 min on ice and further stained with a 1:1000 dilution of FITC-labeled goat anti-rat IgG antibody (Zymed, South San Francisco, CA, USA) or Alexa Fluor 488-conjugated goat anti-rat IgG antibody (Molecular Probes, Eugene, OR, USA) for 20 min on ice. To evaluate SAP expression in $CD8^+$ T and NK cells, PBMC were stained with phycoerythrin (PE)-conjugated anti-CD8 and anti-CD56 mAbs (DAKO Japan, Kyoto, Japan), respectively, before cellular fixation and permeabilization. The stained cells were analyzed using a flow cytometer (EPICS XL-MCL; Beckman Coulter KK, Tokyo, Japan).

SH2D1A mutation detection

The *SH2D1A* mutations were detected by direct sequencing as described previously (5, 14). Genomic DNA was purified from PBMC with a QIAamp Blood Kit (Qiagen, Hilden, Germany) and amplified using primers encompassing each exon–intron boundary of the *SH2D1A* genes. The sequencing reaction was carried out using a BigDye Terminator Cycle Sequencing Kit (Applied Biosystems, Foster City, CA, USA) with an automated ABI PRISM 310 DNA sequencer (Applied Biosystems).

Results

SAP expression in patients with XLP-1

Fresh blood cells were available in 19 patients with XLP-1. All the examined patients demonstrated markedly deficient SAP expression in lymphocytes, especially in $CD8^+$ T cells and NK cells (Fig. 1 and Table 1).

SH2D1A mutations

All the mutations including unpublished data are summarized with the clinical data (Table 1). There were three gross deletions (the whole gene and two exons 3 and 4), four nonsense mutations (all Arg55stop), eight missense mutations (Ala3Ser, Tyr7Cys, two His8Asp, Gly27Ser, Asp33Tyr, Ser34Gly and Gly49Val), two small deletions (584delA and 1021delAA), two small insertions (312insG and 545insA), and two splicing anomalies (416C > T and IVS2 + 1G > A). The substitution of 416C with T revealed an aberrantly spliced cDNA with deletion of the last 22 bases of exon 1, and IVS2 + 1G > A resulted in skipping of exon 2.

Clinical characteristics of Japanese patients with XLP-1

Eighteen of the 33 patients (55%) had FIM or EBV–HLH, 12 patients (36%) had hypogammaglobulinemia, seven patients (21%) had malignant lymphoma or lymphoproliferative disease, and two patients (P4.2 and P7.2) had lymphocytic vasculitis. One patient (P7.1) had aplastic anemia. Twenty-seven patients (82%) were associated with EBV infection at the disease onset. Two patients (P16.1 and P19.3) presented with non-EBV–HLH. Interestingly, malignant lymphoma and lymphocytic vasculitis in P4.2 were not associated with EBV infection, but the patient later developed EBV–HLH at the age of 14 yr and died of HLH. Two patients (P17.2 and P21.1) had encephalitis: and P17.2 developed acute disseminated encephalomyelitis caused by human

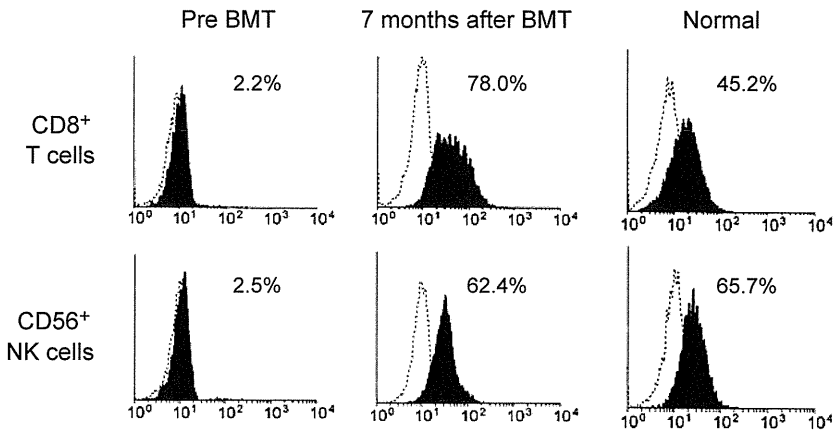

Figure 1 The SAP expression in CD8$^+$ T cells and NK cells from the patient (P16.1) and a normal adult donor. Dotted lines and shaded areas indicate staining by the control antibody and anti-SAP mAb (KST-3), respectively. A flow cytometric analysis demonstrated that deficient SAP expression in CD8$^+$ T cells and NK cells from the patient increased after he had undergone hematopoietic stem cell transplantation.

herpes virus 6 infection and P21.1 developed EBV encephalitis. Approximately 70% of the patients (23 of 33) were diagnosed by the time they were 5 yr of age, but two patients (P13.1 and P20.1) were diagnosed in adulthood. Eleven families (52%) had X-linked family histories. Ten patients (30%) presented with more than one clinical manifestation over time. Ten sibling cases were observed in this study, and seven families manifested different phenotypes. Fifteen patients (45%) were treated with intravenous immunoglobulin replacement therapy. In this study, the mortality rate was 21 of 32 patients (66%), and all the living patients were post-transplanted. Clinical characteristics of this study are summarized in comparison with those of previous study (Table 2).

Hematopoietic stem cell transplantation for patients with XLP-1

Twelve patients with XLP underwent HSCT in Japan (Table 3), and one patient (P9.2) died of *Pseudomonas* sepsis and multiple organ failure 14 days after HSCT. Two patients (P1.2 and P7.2) were transplanted from matched sibling donors, but the other patients were transplanted from matched or one-locus-mismatched unrelated donors, or mismatched familial donors. Various types of conditioning regimen were performed. Five patients (P1.2, P7.2, P9.1, P10.1, and P14.1) underwent HSCT following myeloablative conditioning, but the other patients did so following reduced intensity conditioning (RIC). Acute graft versus host disease (GVHD) was observed in 6 of 11 patients (Grade I, two patients; Grade II, three patients; Grade III, one patient). Chronic GVHD was observed in five patients, among whom 4 (P1.2, P7.2, P10.1, and P18.1) had extensive types and one (P14.1) had a limited type. Eleven patients (92%) have survived and had complete chimerism with a median follow-up of 7 yr and 9 months. A flow cytometric assay could be conducted to evaluate SAP expression in CD8$^+$ T cells and NK cells after HSCT in five patients (P7.2, P10.2, P16.1, P17.2, and P18.1). All the patients demonstrated an increase in SAP expression in CD8$^+$ T cells and NK cells after undergoing HSCT (Fig. 1).

Discussion

X-linked lymphoproliferative syndrome is a rare but life-threatening disease. A large cohort showed that most patients with XLP died by the age of 40 yr and more than 70% of the patients died before the age of 10 yr (2). Early diagnosis in non-familial cases may be difficult because XLP is heterogeneous in its clinical presentation. The ability to screen rapidly and make an accurate diagnosis of patients with XLP facilitates the initiation of life-saving treatment and preparation for HSCT. In a previous study, we generated an anti-SAP mAb, termed KST-3, which was applied to the flow cytometric evaluation of SAP deficiency (XLP-1) (11). All the patients evaluated in this study showed deficient SAP expression, although some patients with missense mutations might demonstrate normal expression of SAP, as shown in Western blotting (16).

Various types of *SH2D1A* mutation have been identified in Japan (11–15). The *SH2D1A*base (http://bioinf.uta.fi/SH2D1Abase) discloses that 133 unrelated patients were identified to have *SH2D1A* mutations. Missense and nonsense mutations appear in one-quarter each, and other types of mutation appear in half of the patients in this database. In the present study, Arg55stop mutations were most frequently found, in keeping with the *SH2D1A*base. No genotype and phenotype correlation was evident in this study, as well as in previous studies (1, 17).

Large cohort studies have shown that the major clinical phenotypes of XLP include FIM (60%), dysgammaglobulinemia (30%), and malignant lymphoma (30%) (1, 2). Aplastic anemia, lymphoid granulomatosis, and systemic vasculitis are minor clinical presentations at frequencies of approximately 3%. Although the present study included a limited number of patients with XLP-1, the distribution of the clinical manifestations seems to be similar to that in previous large studies