

## Cochlear Nerve Deficiency and Associated Clinical Features in Patients With Bilateral and Unilateral Hearing Loss

\*Atsuko Nakano, \*Yukiko Arimoto, and †Tatsuo Matsunaga

\*Division of Otolaryngology, Chiba Children's Hospital, Chiba, Japan, and †Department of Otolaryngology, National Hospital Organization, Tokyo Medical Center, Tokyo, Japan

**Objective:** To clarify the prevalence and clinical characteristics of cochlear nerve deficiency (CND) in patients with congenital bilateral and unilateral hearing loss.

**Study Design:** Retrospective case review.

**Setting:** Tertiary referral center.

**Patients:** One hundred fourteen children with bilateral and 56 children with congenital unilateral sensorineural hearing loss.

**Main Outcome Measures:** Review of medical records, audiologic tests, and imaging studies. Imaging studies were evaluated for the presence or absence of abnormalities in the bony cochlear nerve canal (BCNC), internal auditory canal (IAC), and inner ear.

**Results:** The prevalence of CND, whether unilateral or bilateral, was much higher in the unilateral than in the bilateral hearing loss group: 50% (28/56) versus 5.3% (6/114). Among the 6 children

with bilateral hearing loss and CND, 2 had bilateral BCNC stenosis alone, 2 had bilateral BCNC stenosis and unilateral IAC stenosis, 1 had unilateral BCNC stenosis alone, and 1 had unilateral IAC stenosis alone. All 28 children with unilateral hearing loss and CND had BCNC stenosis, whereas 9 (32.1%) also had concurrent IAC stenosis. Three of the 6 children with CND and bilateral hearing loss and 5 of the 28 children with CND and unilateral hearing loss also had other inner ear abnormalities.

**Conclusion:** Our results suggest differences in the causes and mechanisms of CND in children with bilateral versus unilateral hearing loss. **Key Words:** Bony cochlear nerve canal—Cochlear nerve deficiency—Computed tomography.

*Otol Neurotol* 34:554–558, 2013.

Diagnostic imaging plays a fundamental role both in identifying the causes of hearing problems and in developing appropriate treatment and support plans for individuals with bilateral and unilateral hearing loss. Recent technical advances have significantly improved the accuracy of computed tomography (CT) and magnetic resonance imaging (MRI) in the diagnosis of cochlear nerve deficiency (CND), a malformation often characterized by stenosis of the bony cochlear nerve canal (BCNC) or internal auditory canal (IAC) (1). CND also refers to cases in which T2-weighted MRI shows an absence of the cochlear nerve or a cochlear nerve with a caliber smaller than that of other nerves within the IAC (2). Although MRI is better suited for tracking nerve fibers (3,4), the evaluation time is much longer, which, for children, necessitates deep sedation. Thus, the initial diagnosis of

CND remains mostly based on CT findings and is later confirmed using MRI.

According to the findings of recent imaging research, CND is the most common cause of congenital unilateral deafness (2). It occurs less frequently in people with bilateral hearing loss than in those with unilateral hearing loss, but the true prevalence in the former is unknown (2). CND is thought to develop against a background of congenital hypoplasia or postnatal degeneration of the cochlear nerve (2), although the underlying causes and mechanisms remain largely undetermined. However, it has been established that CND involves cochlear nerve damage. Consequently, hearing aids and cochlear implants are thought to be less effective to ameliorate hearing loss in individuals with CND than in those with sensorineural hearing loss without CND (3,5,6). Nonetheless, the benefits of cochlear implants for CND patients with small (but not absent) cochlear nerves have been reported in several studies (5).

In the present work, the CT findings of children with congenital bilateral and unilateral hearing loss were retrospectively reviewed to determine the prevalence of CND and the associated clinical features.

Address correspondence and reprint requests to Atsuko Nakano, M.D., Ph.D., Division of Otolaryngology, Chiba Children's Hospital, 579-1 Heta-cho, Chiba-shi, Chiba 266-0007, Japan; E-mail: a.nkn@pref.chiba.lg.jp

The authors disclose no conflicts of interest.

## MATERIALS AND METHODS

### Subjects

This study consisted of 170 children with congenital sensorineural hearing loss who underwent temporal bone CT scanning from January 2009 to March 2011 at the Otorhinolaryngology Department of Chiba Children's Hospital, Chiba, Japan. The study population included children diagnosed with hearing loss either during the study period or those diagnosed with hearing loss before it but undergoing CT imaging for the first time during the study. Hearing loss was either bilateral (114/170) or unilateral (56/170). The age range for the 67 boys and 47 girls with bilateral hearing loss was 0 to 20 years, with a median age of 6 years. In the unilateral hearing loss group, the age range for the 31 boys and 25 girls was 0 to 13 years, with a median age of 4 years.

### Methods

Temporal bone scanning was performed using the LightSpeed VCT 64-slice scanner (GE Medical Systems, Milwaukee, WI, USA) with the following settings: detector configuration,  $2 \times 0.625$  mm; slice thickness, 0.625 mm; field of view,  $160 \times 160$  mm; resolution, 150 mA (60 mAs), 120 kVp; reconstruction matrix,  $512 \times 512$ . Coronal images were reconstructed with a slice thickness of 1.0 mm. BCNC stenosis, IAC caliber, and morphologic abnormalities of the inner ear were examined using the SDS Viewer software (TechMatrix, Tokyo, Japan). Diagnostic readings of the CT images were independently performed by 2 pediatric otorhinolaryngologists. For the purposes of this study, BCNC stenosis was defined as a BCNC diameter of 1.5 mm or less (7). IAC stenosis was defined as a maximal IAC diameter in the axial plane of 3 mm or less (8). Stenosis of the BCNC, ICA, or both, was classified as CND. Large vestibular aqueduct, a form of inner ear deformity, was defined as a vestibular aqueduct having a diameter of 1.5 mm or greater at the midpoint of the axial plane (7).

To evaluate hearing functions, auditory brainstem responses (ABRs) and distortion-product otoacoustic emission (DPOAE) tests were conducted, in addition to either pure tone audiometry or conditioned orientation reflex audiometry. The ABR recordings were obtained using Neuropack Sigma (Nihon Koden, Tokyo, Japan) while the children were naturally sleeping or under sedation. Stimulation with click sounds (100- $\mu$ s duration) was used to measure the wave-V amplitude of the responses. The maximum intensity of the click stimuli was set at 105 dB nHL, with the response categorized as negative if no V waves were elicited by the highest intensity stimuli. DPOAE tests were conducted using the GSI-60 system (Grason-Stadler, Eden Prairie, MN, USA) or EroScan (Maico Diagnostics, Eden Prairie, MN, USA), following a standard setup protocol for both tests. Hearing threshold levels were averaged for frequencies of 0.5, 1.0, 2.0, and 4.0 kHz, and hearing impairment was categorized as mild (20–40 dB), moderate (41–70 dB), severe (71–95 dB), or profound (>95 dB).

The  $\chi^2$  test, or Fisher's exact test, was used for statistical analysis.  $p < 0.05$  was considered as being statistically significant.

## RESULTS

Among the 170 children included in the study, 57 (33.5%) had 1 or more abnormal CT findings. Table 1 summarizes the CT outcomes for subjects with bilateral (114/170) and unilateral (56/170) hearing loss. In the

**TABLE 1.** Abnormal computed tomographic findings of all children in the study

| Abnormality                               | Bilateral hearing loss group (n = 114) |                   | Unilateral hearing loss group (n = 56) |                   |
|---|--|-------------------|--|-------------------|
|   | No.                                    | %                 | No.                                    | %                 |
| None                                      | 92                                     | 80.7 <sup>a</sup> | 21                                     | 37.5              |
| Small or absent bony cochlear nerve canal | 5                                      | 4.4               | 28                                     | 50.0 <sup>a</sup> |
| Small internal auditory canal             | 3                                      | 2.6               | 9                                      | 16.1 <sup>a</sup> |
| Inner ear abnormality                     | 16                                     | 14.0              | 10                                     | 17.9              |
| Enlarged vestibular aqueduct              | 3                                      | 2.6               | 4                                      | 7.1               |

<sup>a</sup>Statistically significant ( $p < 0.05$ ).

bilateral hearing loss group, 92 children (80.7%) had no detectable CT abnormalities, whereas 22 had bilateral anatomic abnormalities. In the unilateral hearing loss group, 21 (31.4%) children had no CT abnormalities in contrast to 35 children with anatomic abnormalities, either unilaterally or bilaterally. Comparison of the unilateral and bilateral hearing loss groups established that the former had a significantly higher prevalence of BCNC stenosis ( $p < 0.001$ ) and IAC stenosis ( $p < 0.001$ ). The prevalence of CND, either unilateral or bilateral, in this group was 50% (28/56) and, thus, much higher than in the bilateral hearing loss group (5.3%, 6/114). Figure 1 shows the distributions of BCNC and IAC stenosis in association with inner ear abnormalities in children with unilateral and bilateral hearing loss. Ears with CND and bilateral hearing loss had a higher rate (6/12, 50%) of inner ear abnormalities other than CND than those with CND and unilateral hearing loss (5/28, 17.9%). Enlarged vestibular aqueduct was found in 3 children with bilateral hearing loss and 4 children with unilateral hearing loss in the present study (Table 1), but none of the children with CND had enlarged vestibular aqueduct.

Table 2 shows the CT findings, audiologic features, and other associated clinical characteristics of the 6 children with bilateral hearing loss who were diagnosed with CND. Bilateral CND was diagnosed in 4 children and unilateral CND in 2. Two children had bilateral BCNC stenosis alone, 2 had bilateral BCNC stenosis and unilateral IAC stenosis, 1 had unilateral BCNC stenosis alone, and 1 had unilateral IAC stenosis alone. Three of these 6 children also had other inner ear bilateral abnormalities. Hearing loss was moderate to severe in CND ears, which also did not respond to ABR. In this group, one of the 7 ears had a positive DPOAE test. None of these 6 children were born prematurely or had a low birth weight. Three (Patients 3, 4, and 5) of the 6 were diagnosed with hearing loss during newborn screening, whereas the clinical histories for the other 3 suggested congenital non-progressive hearing loss.

Hearing loss was partially compensated by the use of hearing aids in 4 children (Patients 1, 2, 5, and 6). The remaining 2 children were not old enough at the time of this study to be evaluated for the effect of hearing aids. In 2 of the children (Patients 5 and 6) with hearing aids,



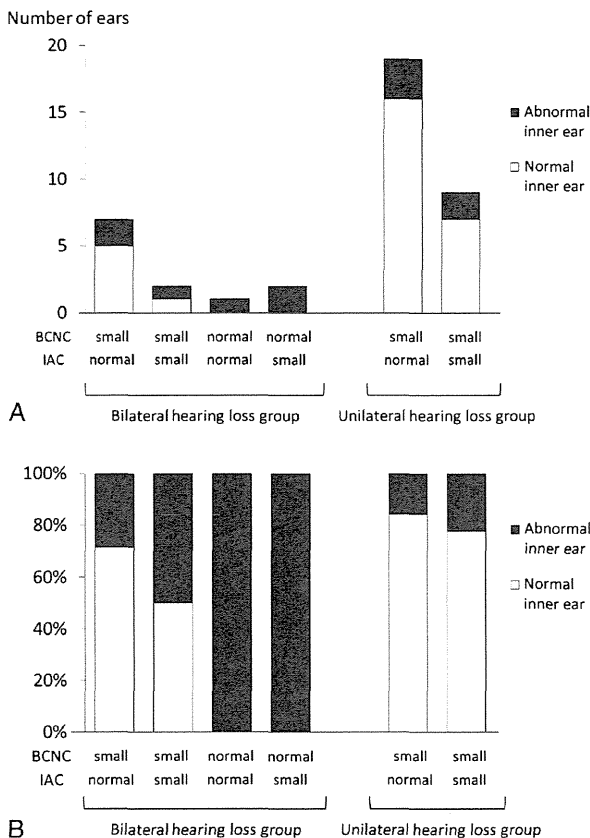

**FIG. 1.** Cochlear nerve deficiencies (CNDs) and associated inner ear abnormalities other than CND in children with bilateral and unilateral hearing loss group. *A*, The number of ears with normal or abnormal inner ear. *B*, The percentage of ears with normal or abnormal inner ear. CND was defined as a pathologically small BCNC, internal auditory canal (IAC), or both. Ears with (gray) and without (white) associated inner ear abnormalities other than CND are shown. Each ear of the children with bilateral hearing loss was assessed and counted separately because the respective CT findings differed.

effective amplification was achieved using the ear without CND. However, in the other 2 (Patients 1 and 2), the use of hearing aids did not produce the significant results expected from the pure tone test.

Table 3 summarizes the results for the 28 children with unilateral hearing loss who were diagnosed with CND. All of them had BCNC stenosis, including 9 (32.1%) with concurrent IAC stenosis. Five (17.9%) children also had other inner ear anomalies. Hearing loss in those children in whom pure tone audiometry could be performed was moderate to severe, with the ABR threshold ranging from 70 dB nHL to no response at all. DPOAE tests were positive in 1 of 15 ears tested. In the group with unilateral hearing loss, 2 children had an inner ear malformation in the normal-hearing ear, in addition to the ear with hearing loss. One of these children also had BCNC stenosis on the affected side and semicircular canal hypoplasia on the normal-hearing side; the other had bilateral large vestib-

ular aqueducts. Overall, in this group ( $n = 28$ ), 3 children had an extremely low birth weight ( $<1,000$  g), and 2 children had trisomy 21.

## DISCUSSION

In this study, CND was defined as stenosis of the BCNC, IAC, or both, as evaluated on CT scans. Four (3.5%) and 2 (1.8%) of the 114 children with bilateral hearing loss also had bilateral and unilateral CND, respectively. Although Adunka et al. (7) estimated that CND accounted for approximately 1% of newly diagnosed cases of sensorineural hearing loss, our results are consistent with a higher rate.

CND was detected in 50% (28/56) of children with unilateral hearing loss compared with 5.3% (6/114) with bilateral hearing loss. Song et al. (8) reported an IAC stenosis rate of 7% (23/322) in children with unilateral sensorineural hearing loss. MRI studies documented CND in 73% (1) and 60% (9) of children with unilateral hearing loss, indicating that this disorder is the most common type of malformation observed in the setting of congenital unilateral hearing loss. These findings are in agreement with our own observations, in which CND was more prevalent in children in whom congenital hearing loss was unilateral rather than bilateral.

In this study, in accordance with previous reports (8,10), CT abnormalities were significantly more prevalent among children with unilateral hearing loss than among those with bilateral hearing loss (62.5% versus 19.3%, respectively). By contrast, the prevalence of inner ear malformations other than CND did not significantly differ in children with bilateral versus unilateral hearing loss (14.0% and 17.9%, respectively). However, of the children diagnosed with CND, other inner ear malformations were noted in 3 of the 6 with bilateral hearing loss and 5 of the 28 with unilateral hearing loss. Although a statistically significant difference was not determined, because of the small number of participants in this study, additional abnormalities were more often present in those with CND and bilateral rather than unilateral hearing loss. Although the frequent association of CND with inner ear abnormalities other than CND was previously reported (5,10,11), this study is the first to compare the association of CND and other inner ear abnormality against a background of unilateral versus bilateral hearing loss.

Of the 6 children with bilateral hearing loss and CND, two (Patients 4 and 6) underwent brain MRI as part of an evaluation for psychomotor retardation, with subsequent findings of intracranial abnormalities. None of the children with unilateral hearing loss and unilateral CND underwent MRI because of the absence of specific clinical indications. Huang et al. (11) detected intracranial abnormalities in 60.0% and 15.8% of children with bilateral and unilateral CND, respectively. They speculated that bilateral CND is the result of an early developmental insult that affects both the hindbrain and cochlear formation, whereas unilateral CND was attributed to a later, localized insult confined to the cochlear inner hair cells, spiral ganglion,

**TABLE 2.** *Computed tomographic findings and other clinical features in children with bilateral hearing-impairment and cochlear nerve deficiency*

| Subject |     |       | Computed tomographic findings |                            |                 | Audiologic findings  |   |                         | Syndrome/<br>complication  |
|---------|-----|-------|-------------------------------|----------------------------|-----------------|----------------------|---|-------------------------|----------------------------|
| No.     | Age | Ear   | Bony cochlear<br>nerve canal  | Internal auditory<br>canal | Inner ear       | Hearing <sup>a</sup> | Auditory brainstem<br>response <sup>b</sup> | Otoacoustic<br>emission |                            |
| 1       | 7   | Right | <b>Small</b>                  | Normal                     | Normal          | Moderate             | NR  | Absent                  |                            |
|         |     | Left  | <b>Small</b>                  | Normal                     | Normal          | Profound             | NR  | Present                 |                            |
| 2       | 15  | Right | <b>Small</b>                  | Normal                     | Normal          | Moderate             | NA  | Absent                  |                            |
|         |     | Left  | <b>Small</b>                  | Normal                     | Normal          | Severe               | NA  | Absent                  |                            |
| 3       | 0   | Right | <b>Small</b>                  | <b>Small</b>               | Normal          | NA                   | NR  | NA                      | Trisomy 21                 |
|         |     | Left  | <b>Small</b>                  | Normal                     | Normal          | NA                   | NR  | NA                      |                            |
| 4       | 0   | Right | <b>Small</b>                  | <b>Small</b>               | <b>Abnormal</b> | NA                   | NR  | Absent                  | Brain abnormality          |
|         |     | Left  | <b>Small</b>                  | Normal                     | <b>Abnormal</b> | NA                   | NR  | Absent                  |                            |
| 5       | 4   | Right | Normal                        | Normal                     | <b>Abnormal</b> | Mild                 | 30  | Absent                  | Congenital facial<br>palsy |
|         |     | Left  | <b>Small</b>                  | Normal                     | <b>Abnormal</b> | Moderate             | NR  | Absent                  |                            |
| 6       | 4   | Right | Normal                        | <b>Small</b>               | <b>Abnormal</b> | Profound             | NR  | NA                      | Encephalocele              |
|         |     | Left  | Normal                        | Normal                     | <b>Abnormal</b> | Mild                 | 50  | NA                      |                            |

<sup>a</sup>Hearing, pure-tone audiometry.

<sup>b</sup>Auditory brainstem response thresholds (dBnHL).

NA indicates data not available; NR, no response.

or the cochlear nerve itself. Our results also suggest differences in the causes and mechanisms of CND in children with bilateral and unilateral hearing loss. Future research

into the cause and mechanisms of CND will contribute to the development of measures for its treatment and prevention.

**TABLE 3.** *Computed tomographic findings and other clinical features in children with unilateral hearing-impairment and cochlear nerve deficiency*

| Subject |     |       | Computed tomographic findings |                            |                 | Audiologic findings  |   |                         | Syndrome/<br>complication  |
|---------|-----|-------|-------------------------------|----------------------------|-----------------|----------------------|---|-------------------------|----------------------------|
| No.     | Age | Ear   | Bony cochlear<br>nerve canal  | Internal auditory<br>canal | Inner ear       | Hearing <sup>a</sup> | Auditory brainstem<br>response <sup>b</sup> | Otoacoustic<br>emission |                            |
| 1       | 0   | Right | Small                         | Normal                     | Normal          | NA                   | 90  | Absent                  |                            |
| 2       | 0   | Left  | Small                         | Normal                     | Normal          | NA                   | NR  | NA                      |                            |
| 3       | 0   | Right | Small                         | Normal                     | Normal          | NA                   | 80  | NA                      |                            |
| 4       | 0   | Right | Small                         | Normal                     | Normal          | NA                   | 105   | NA                      |                            |
| 5       | 0   | Right | Small                         | Normal                     | Normal          | NA                   | 90  | NA                      |                            |
| 6       | 1   | Left  | Small                         | Normal                     | Normal          | NA                   | 105   | Absent                  | Trisomy 21                 |
| 7       | 1   | Left  | Small                         | Normal                     | Normal          | NA                   | 60  | Absent                  |                            |
| 8       | 1   | Right | Small                         | Normal                     | Normal          | NA                   | 90  | Absent                  |                            |
| 9       | 2   | Left  | Small                         | Normal                     | Normal          | NA                   | 105   | Absent                  | Premature birth<br>(963 g) |
| 10      | 4   | Right | Small                         | Normal                     | Normal          | NA                   | 60  | Absent                  | Trisomy 21                 |
| 11      | 5   | Left  | Small                         | Normal                     | Normal          | profound             | NA  | NA                      |                            |
| 12      | 5   | Right | Small                         | Normal                     | Normal          | severe               | NA  | Absent                  |                            |
| 13      | 6   | Left  | Small                         | Normal                     | Normal          | profound             | 105   | NA                      |                            |
| 14      | 6   | Left  | Small                         | Normal                     | Normal          | profound             | 105   | Present                 |                            |
| 15      | 10  | Left  | Small                         | Normal                     | Normal          | moderate             | 70  | Absent                  |                            |
| 16      | 7   | Right | Small                         | Normal                     | Normal          | moderate             | NA  | Absent                  |                            |
| 17      | 2   | Right | Small                         | Normal                     | <b>Abnormal</b> | NA                   | 90  | NA                      |                            |
| 18      | 2   | Right | Small                         | Normal                     | <b>Abnormal</b> | NA                   | 70  | NA                      | dectylosymphysis           |
| 19      | 6   | Left  | Small                         | Normal                     | <b>Abnormal</b> | severe               | 90  | Absent                  |                            |
| 20      | 0   | Right | Small                         | <b>Small</b>               | Normal          | NA                   | NR  | Absent                  |                            |
| 21      | 0   | Right | Small                         | <b>Small</b>               | Normal          | NA                   | NR  | Absent                  | Premature birth<br>(615 g) |
| 22      | 0   | Right | Small                         | <b>Small</b>               | Normal          | NA                   | 105   | NA                      |                            |
| 23      | 1   | Right | Small                         | <b>Small</b>               | Normal          | NA                   | 70  | NA                      | Premature birth<br>(626 g) |
| 24      | 3   | Right | Small                         | <b>Small</b>               | Normal          | NA                   | 70  | NA                      |                            |
| 25      | 7   | Right | Small                         | <b>Small</b>               | Normal          | profound             | NA  | NA                      |                            |
| 26      | 8   | Right | Small                         | <b>Small</b>               | Normal          | profound             | NA  | Absent                  |                            |
| 27      | 0   | Right | Small                         | <b>Small</b>               | <b>Abnormal</b> | NA                   | 105   | NA                      |                            |
| 28      | 5   | Right | Small                         | <b>Small</b>               | <b>Abnormal</b> | Profound             | 70  | Absent                  |                            |

<sup>a</sup>Hearing, pure-tone audiometry.

<sup>b</sup>Auditory brainstem response thresholds (dB nHL).

## REFERENCES

1. Laury AM, Casey S, McKay S, et al. Etiology of unilateral neural hearing loss in children. *Int J Pediatr Otorhinolaryngol* 2009;73:417–27.
2. Glastonbury CM, Davidson HC, Harnsberger HR, et al. Imaging findings of cochlear nerve deficiency. *Am J Neuroradiol* 2002;23:635–43.
3. Adunka OF, Jewells V, Buchman CA. Value of computed tomography in the evaluation of children with cochlear nerve deficiency. *Otol Neurotol* 2007;28:597–604.
4. Roche JP, Huang BY, Castillo M, et al. Imaging characteristics of children with auditory neuropathy spectrum disease. *Otol Neurotol* 2010;31:780–8.
5. Buchman CA, Roush PA, Teagle HF, et al. Auditory neuropathy characteristics in children with cochlear nerve deficiency. *Ear Hear* 2006;27:399–408.
6. Kurz JW Jr, Lee KH, Isaacson B, et al. Cochlear implantation in children with cochlear nerve absence or deficiency. *Otol Neurotol* 2011;32:956–61.
7. Adunka OF, Roush PA, Teagle HFB, et al. Internal auditory canal morphology in children with cochlear nerve deficiency. *Otol Neurotol* 2006;27:793–800.
8. Song JJ, Choi HG, Oh SH, et al. Unilateral Sensorineural hearing loss in children: The importance of temporal bone computed tomography and audiometric follow-up. *Otol Neurotol* 2009;30:604–8.
9. Ito K, Ishimoto S, Karino S, et al. Isolated cochlear nerve hypoplasia with various internal auditory meatus deformities in children. *Ann Oto Rhinol Laryngol* 2007;116:520–4.
10. McClay JE, Booth TN, Parry DA, et al. Evaluation of pediatric sensorineural hearing loss with magnetic resonance imaging. *Arch Otolaryngol Head Neck Surg* 2010;134:945–52.
11. Huang BY, Roche JP, Buchman CA, et al. Brain stem and inner ear abnormalities in children with auditory neuropathy spectrum disorder and cochlear nerve deficiency. *Am J Neuroradiol* 2010;31:1972–9.



ELSEVIER

Contents lists available at SciVerse ScienceDirect

## International Journal of Pediatric Otorhinolaryngology

journal homepage: [www.elsevier.com/locate/ijporl](http://www.elsevier.com/locate/ijporl)

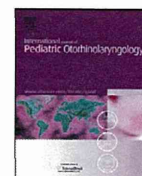

## High prevalence of inner-ear and/or internal auditory canal malformations in children with unilateral sensorineural hearing loss

Sawako Masuda<sup>a,\*</sup>, Satoko Usui<sup>a</sup>, Tatsuo Matsunaga<sup>b</sup>

<sup>a</sup> Department of Otorhinolaryngology, Institute for Clinical Research, National Mie Hospital, Tsu, Mie, Japan

<sup>b</sup> Department of Otolaryngology, Laboratory of Auditory Disorders, National Institute of Sensory Organs, National Tokyo Medical Center, Tokyo, Japan

## ARTICLE INFO

## Article history:

Received 14 August 2012

Received in revised form 29 October 2012

Accepted 3 November 2012

Available online 30 November 2012

## Keywords:

Unilateral sensorineural hearing loss

Temporal bone computed tomography

Malformation

Inner ear

Cochlear nerve canal

Internal auditory canal

## ABSTRACT

**Objective:** Radiological and genetic examination has recently advanced for diagnosis of congenital hearing loss. The aim of this study was to elucidate the prevalence of inner-ear and/or internal auditory canal malformations in children with unilateral sensorineural hearing loss (USNHL) for better management of hearing loss and genetic and lifestyle counseling.

**Methods:** We conducted a retrospective study of charts and temporal bone computed tomography (CT) findings of 69 consecutive patients 0–15 years old with USNHL. In two cases, genetic examination was conducted.

**Results:** Of these patients, 66.7% had inner-ear and/or internal auditory canal malformations. The prevalence of malformations in infants (age <1 year) was 84.6%, which was significantly higher than that in children 1–15 years old (55.8%;  $p < 0.01$ ). Almost half of the patients (32; 46.4%) had cochlear nerve canal stenosis; 13 of them had cochlear nerve canal stenosis alone, and in 19 it accompanied other malformations. Internal auditory canal malformations were observed in 22 subjects (31.8%), 14 (20.3%) had cochlear malformations, and 5 (7.2%) had vestibular/semicircular canal malformations. These anomalies were seen only in the affected ear, except in two of five patients with vestibular and/or semicircular canal malformations. Two patients (2.9%) had bilateral enlarged vestibular aqueducts. Mutations were found in *SLC26A4* in one of the two patients with bilateral large vestibular aqueducts. The prevalence of a narrow internal auditory canal was significantly higher in subjects with cochlear nerve canal stenosis (50.0%) than in subjects with normal cochlear nerve canals (11.1%;  $p < 0.01$ ). There were no correlations between the type and number of malformations and hearing level.

**Conclusions:** The prevalence of inner-ear and/or internal auditory canal malformations detected by high-resolution temporal bone CT in children with USNHL was very high. Radiological and genetic examination provided important information to consider the pathogenesis and management of hearing loss. Temporal bone CT should be recommended to children with USNHL early in life. *SLC26A4* mutation also should be examined in cases with bilateral enlarged vestibular aqueduct.

© 2012 Elsevier Ireland Ltd. All rights reserved.

### 1. Introduction

Abnormalities of the temporal bone have been associated with congenital sensorineural hearing loss (SNHL) since reported by Mondini in 1791 [1]. However, most cases of congenital SNHL were believed to be caused by abnormalities of the membranous labyrinth that could not be detected by conventional imaging techniques [2,3]. Conventional computed tomography (CT) could

identify congenital cochlear malformations such as complete labyrinthine aplasia (Michel deformity), a common cavity, cochlear aplasia/hypoplasia, and incomplete partition [2–4]. Because of improvements in high-resolution CT techniques, previously unrecognized bony abnormalities—including a large vestibular aqueduct, wide and stenotic internal auditory canal (IAC), and cochlear nerve canal (CNC) stenosis—have been reported [3,5]. Currently, abnormalities found by imaging techniques not only provide diagnostic information but also aid in genetic and lifestyle counseling [1] and guide clinicians to better management of hearing loss [6].

The aim of this study was to elucidate the prevalence of inner-ear and/or IAC malformations in children with unilateral SNHL (USNHL).

\* Corresponding author at: Department of Otorhinolaryngology, National Mie Hospital, 357 Osato-Kubota, Tsu, Mie 514-0125, Japan. Tel.: +81 59 232 2531; fax: +81 59 232 5994.

E-mail address: [masudas@mie-m.hosp.go.jp](mailto:masudas@mie-m.hosp.go.jp) (S. Masuda).

## 2. Patients and methods

We conducted a retrospective study of charts and temporal bone CT findings of consecutive USNHL patients 0–15 years old who were seen in the Department of Otorhinolaryngology of National Mie Hospital between January 2008 and December 2011. All procedures were approved by the Ethics Review Committee of National Mie Hospital.

### 2.1. Subjects

The study included 69 patients. USNHL was defined as a hearing threshold greater than 30 dB hearing level for at least one frequency (500–2000 Hz). Of the 69 patients, 32 were male and 37 were female. Their ages of diagnosis ranged from 0 to 15 years (mean  $\pm$  1 SD: 4.3  $\pm$  6.7 years, median: 4 years). The distribution of age was shown in Fig. S1. Twenty-six (37.3% of the subjects) were infants less than 1 year old. Twenty-two children had failed newborn hearing screening (NBHL) in unilateral ear and 21 of them identified USNHL in 1 year of age. One boy who had failed NBHL first visited ENT clinic and diagnosed USNHL at the age of 3 years. There was neither subjects who passed NBHL nor ones who suspected progressive hearing loss before their diagnosis. One subject had Down's syndrome and one had tetralogy of Fallot. Patients with middle ear diseases and abnormalities, conductive and combined hearing loss revealed by pure-tone audiometry, and obvious acquired hearing loss were excluded from the study.

Supplementary material related to this article found, in the online version, at <http://dx.doi.org/10.1016/j.ijporl.2012.11.001>.

### 2.2. Audiometric evaluations

Severity of hearing loss was defined from the pure-tone average as follows: hearing level of 21–40 dB, mild; 41–70 dB, moderate; 71–95 dB, severe; and greater than 95 dB, profound [7]. Pure-tone average was defined as the average hearing threshold at 500, 1000, and 2000 Hz. Thirty-four patients in this study were too young to be examined with pure-tone audiometry initially; for these patients, USNHL was determined on the basis of auditory brainstem response (ABR) and auditory steady state response (ASSR) using an Audera<sup>®</sup> system (Grason-Stadler). Distortion product otoacoustic emissions (DPOAE) and tympanometry were performed for all subjects.

### 2.3. Evaluation of temporal bone CT findings

All the patients underwent high-resolution CT of temporal bone using a single-slice helical CT (HiSpeed DX/i, GE Healthcare Japan

Ltd., Tokyo Hino, Japan). Contiguous 1 mm-thick sections parallel to the infraorbitomeatal line were acquired through the temporal bone, with a field of view of 230 mm, matrix size of 512  $\times$  512, in-plane pixel size of 0.45 mm  $\times$  0.45 mm, tube voltage of 120 kV, tube current of 150 mAs and a reconstruction kernel for bone.

CT results for each patient were examined by two otologists who did not know which ear had hearing loss. Classification of inner-ear and IAC malformations was based on Sennaroglu's classification [4] and modified as follows:

1. Cochlear malformations: Michel deformity, cochlear aplasia, common cavity deformity, cochlear hypoplasia, incomplete partition type I (IP-I), incomplete partition type II (IP-II: Mondini deformity).
2. Vestibular/semicircular canal malformations: absent vestibule, hypoplastic vestibule, dilated vestibule/absent semicircular canal, hypoplastic semicircular canal, enlarged semicircular canal.
3. IAC malformations: absent, narrow, enlarged.
4. Vestibular aqueduct finding: large.
5. CNC finding: stenosis.

We defined IAC as narrow when the diameter at the level of the porous of the IAC was less than 3 mm or 2 mm smaller than the normal side and as wide when greater than 10 mm. A large vestibular aqueduct was defined as being greater than 1.5 mm at the midpoint of the vestibular aqueduct on axial images [8]. The width of the CNC was measured at its midportion. The measurements were manually obtained using calipers [5]. CNC stenosis was defined as when the width was less than 1.5 mm [9]. An example of CNC stenosis in the right ear is shown in Fig. 1.

### 2.4. Genetic examinations

Patients with large vestibular aqueducts participated in genetic examination. Blood samples were obtained from the proband and his/her parents. DNA was extracted from blood samples using the Genra Puregene DNA isolation kit (Qiagen, Hamburg, Germany), and primers specific for *SLC26A4* (GenBank NG\_008489) were designed. Primer sequences for *SLC26A4* are listed in Table S1, supporting information. Screening for *SLC26A4* mutations was performed by bidirectional sequencing of amplicons generated by PCR amplification of each exon (exons 1–21) and splice sites using an Applied Biosystems 3730 DNA Analyzer (Applied Biosystems, Foster City, CA, USA) and analyzed by SeqScape v2.6 (Applied Biosystems). Examinations were conducted only after written informed consent had been obtained from each individual or parents of the patients.



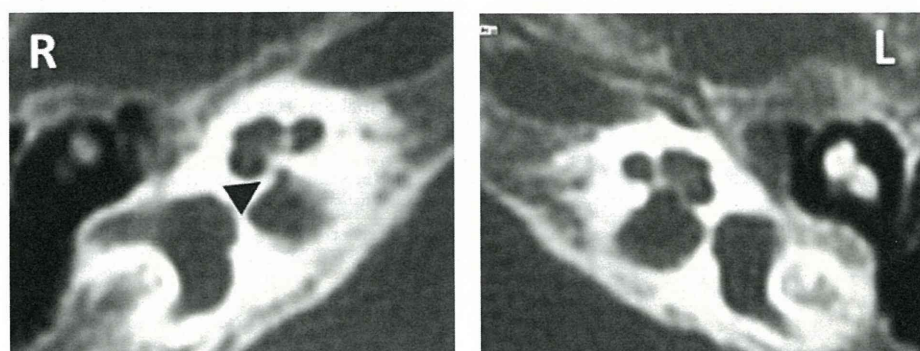

**Fig. 1.** Cochlear nerve canal stenosis demonstrated by transverse, thin-section CT scan of the temporal bone in three-month old boy. The left panel shows the hearing-impaired right ear (R), and the right panel shows the normal left ear (L). The arrowhead indicates the stenotic cochlear nerve canal in the right ear.

Supplementary material related to this article found, in the online version, at <http://dx.doi.org/10.1016/j.ijporl.2012.11.001>.

### 2.5. Statistical analysis

The significance of the prevalence of the inner-ear and/or IAC malformations between infants younger than 1 year of age and children from 1 to 15 years of age, and the association between the existence of malformations and hearing level was determined by the  $\chi^2$  test.

### 3. Results

The prevalence of inner-ear and/or IAC malformations is shown in Fig. 2. Of the 69 subjects, 66.7% had malformations. The prevalence of malformations in infants younger than 1 year of age (84.6%) was significantly higher than that in children 1–15 years of age (55.8%;  $p < 0.01$ ).

Table 1 shows the prevalence of each malformation. The most common anomaly was CNC stenosis of the affected ear, seen in 46.4% of the subjects. Next in frequency were IAC malformations, followed by cochlear malformations and vestibular and/or semicircular canal malformations. These anomalies were seen in the affected ear alone, except for two of five patients with vestibular and/or semicircular canal malformations. Two patients had bilateral enlarged vestibular aqueducts.

The combination of malformations we observed is summarized in Table 2. Of the 69 patients, 13 (18.8%) had CNC stenosis alone, 19 (27.5%) had CNC stenosis accompanied with other malformations, and 4 (5.8%) had narrow IAC alone. Two patients with bilateral enlarged vestibular aqueducts had cochlear or cochlear and vestibular/semicircular canal malformations. In both cases, unilateral hearing loss was found by newborn hearing screening. In one case, a 4-month-old boy, genetic examination identified a compound heterozygous mutation [p.T410M (c.1229C>T)/p.L743X (c.2228T>A)] in *SLC26A4* (Fig. S2). p.T410M was previously reported as a missense mutation [10] and p.L743X was previously reported as a nonsense mutation [11]. This nonsense substitution truncates the protein at codon 743, which is 38 amino acids from the end of the protein. This case was confirmed as Pendred syndrome. The hearing loss in his normal hearing ear developed at 1 year of age. In another case, a 2-month-old girl, pathological mutations were not found in *SLC26A4*. Her hearing level has been stable for 3 years.

Supplementary material related to this article found, in the online version, at <http://dx.doi.org/10.1016/j.ijporl.2012.11.001>.

Table 3 shows the relationship between CNC malformations and IAC malformations. Of 32 cases of CNC stenosis, 16 (50.0%)

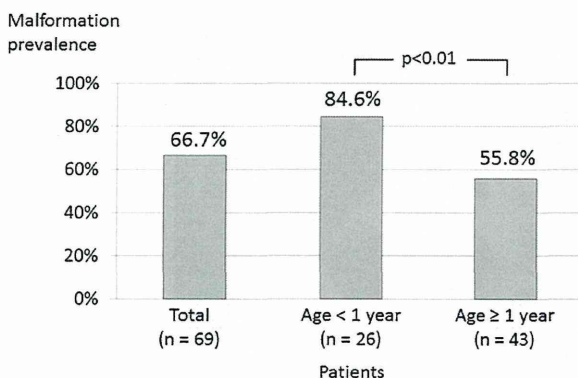

Fig. 2. Prevalence of inner-ear and/or internal auditory canal malformations found by temporal bone computed tomography.

Table 1  
Prevalence of each malformation.

| Malformation                              | Number (prevalence)   |
|---|-----------------------|
| Cochlea                                   | 14 (20.3%)            |
| Cochlear aplasia                          | 0                     |
| Common cavity deformity                   | 2 (2.9%)              |
| Cochlear hypoplasia                       | 1 (1.4%)              |
| Incomplete partition (IP-I, IP-II)        | 11 (15.9%)            |
| Vestibular/semicircular canal             | 5 <sup>a</sup> (7.2%) |
| Internal auditory canal                   | 22 (31.8%)            |
| Narrow                                    | 20 (29.0%)            |
| Enlarged                                  | 1 (1.4%)              |
| Absent                                    | 1 (1.4%)              |
| Vestibular aqueduct: enlarged (bilateral) | 2 (2.9%)              |
| Cochlear nerve canal: stenosis            | 32 (46.4%)            |

<sup>a</sup> Two cases had malformation in both ears.

Table 2  
Combination of malformations.

| Combination of malformations                    | Number (percentage)  |
|---|----------------------|
| CNC stenosis                                    | 13 (18.8)            |
| CNC stenosis + narrow IAC                       | 10 (14.5)            |
| CNC stenosis + narrow IAC + C malformations     | 5 (7.2)              |
| CNC stenosis + narrow IAC + V/SC malformations  | 1 <sup>a</sup> (1.4) |
| CNC stenosis + C malformations                  | 3 (4.3)              |
| Narrow IAC                                      | 4 (5.8)              |
| Large IAC                                       | 1 (1.4)              |
| C malformations                                 | 2 (2.9)              |
| C/V/SC malformations                            | 2 (2.9)              |
| V/SC malformations                              | 2 <sup>b</sup> (2.9) |
| Large VA + C malformations                      | 1 (1.4)              |
| Large VA + C malformations + V/SC malformations | 1 (1.4)              |
| CC with absent IAC                              | 1 (1.4)              |
| Normal  | 23 (33.3)            |
| Total   | 69 (100.0)           |

CNC stenosis, cochlear nerve canal stenosis; IAC, internal auditory canal; C, Cochlear; V/SC, vestibular/semicircular canal; VA, vestibular aqueduct; CC, common cavity.

<sup>a</sup> This patient had bilateral V/SC malformations.

<sup>b</sup> One patient had bilateral V/SC malformations.

were comorbid with narrow IAC. In 36 subjects with normal CNC, 4 (11.1%) had narrow IAC. The prevalence of narrow IAC was significantly higher in subjects with CNC stenosis than in subjects with normal CNC ( $p < 0.01$ ).

Table 4 shows the combination of malformations and hearing level. There were 6 cases of mild hearing loss, 13 cases of moderate hearing loss, 7 cases of severe hearing loss, and 43 cases of profound hearing loss. DPOAE was absent in the affected ear in all subjects, except for two patients with unilateral profound hearing loss with CNC stenosis and narrow IAC without cochlear/ vestibular/semicircular canal malformations. These two patients demonstrated normal responses in DPOAE in both ears. In one of these cases, ABR was performed. The threshold of wave V was 95 dBnHL (normal Hearing Level) in the affected ear and 20 dBnHL in the normal ear. This case was confirmed as unilateral auditory

Table 3  
Relationship between cochlear nerve canal malformations and internal auditory canal malformations.

| Cochlear nerve canal | Internal auditory canal |            |
|----------------------|-------------------------|------------|
| Stenosis             | Narrow                  | 16 (50.0%) |
|                      | Normal                  | 16 (50.0%) |
| Normal               | Narrow                  | 4 (11.1%)  |
|                      | Normal                  | 31 (86.1%) |
|                      | Large                   | 1 (2.8%)   |
| Absent               | Absent                  | 1 (100.0%) |



**Table 4**  
Combination of malformations and hearing level.

|  |                     | +              |                 | – |    | Total |   |    |    |
|--|---------------------|----------------|-----------------|---|----|-------|---|----|----|
|  |                     | +              |                 | – |    | +     |   | –  |    |
|  |                     | +              | –               | + | –  | +     | – | +  | –  |
| Cochlear nerve canal stenosis                        |                     | +              |                 | – |    |       |   |    |    |
| Narrow internal auditory canal                       |                     | +              |                 | – |    | +     |   | –  |    |
| Cochlear/vestibular/semicircular canal malformations |                     | +              |                 | – |    | +     |   | –  |    |
| Hearing level  | Mild (21–40 dB)     |                |                 | 1 |    |       | 1 |    |    |
|  | Moderate (41–70 dB) | 1              |                 |   | 3  |       |   | 1  | 4  |
|  | Severe (71–95 dB)   | 2              |                 |   | 1  |       |   | 1  | 3  |
|  | Profound (>95 dB)   | 4 <sup>a</sup> | 10 <sup>b</sup> | 2 | 9  | 2     | 4 | 12 | 43 |
| Total  |                     | 7              | 10              | 3 | 13 | 4     | 9 | 23 | 69 |

<sup>a</sup> One patient had common cavity with IAC deficiency.

<sup>b</sup> Two patients demonstrated normal distortion product otoacoustic emissions.

neuropathy spectrum disorder. There were no correlations between the hearing level and the existence of CNC stenosis, narrow IAC, or other malformations in subjects with absence of DPOAE.

#### 4. Discussion

The data in the present study showed a high prevalence of inner-ear and/or IAC malformations in pediatric USNHL. The prevalence was 84.6% in infants younger than 1 year of age. Most USNHL in these infants was considered as congenital, implying that more than 80% of the congenital USNHL was caused by morphological abnormality accompanied with bony anomalies.

The frequency of reported abnormal temporal bone findings in patients with USNHL varies from 7% to 44% [7]. Song et al. [8] studied CT of 322 children with USNHL and reported that 28.9% had malformations. Simons et al. [7] reported that the prevalence of CT abnormalities was 35% (29 of 83 cases), and the prevalence of magnetic resonance imaging (MRI) abnormalities was 25% (10 of 40 cases) in children with USNHL. However, they did not refer to the CNC.

The size of the CNC was first reported by Fatterpekar et al. in 2000 [5]. They demonstrated that the length and width of the CNC were significantly smaller ( $p < 0.05$ ) in patients with congenital SNHL who had “normal” findings at thin-section temporal bone CT than in the control group. In 2008, Kono [3] investigated 118 patients without inner-ear malformations among 160 patients with USNHL, and 60% showed a significant difference in the CNC diameters between the affected and unaffected sides. Kono suggested that a diameter of less than 1.7 mm on transverse images or less than 1.8 mm on coronal images was hypoplasia. Stjernholm et al. [12] suggested that if the CNC diameter was less than 1.4 mm, then the possibility of cochlear nerve abnormality should be considered. Recent studies [9,13] demonstrated that CNC stenosis with a diameter of 1.5 mm or less as assessed with CT suggested cochlear nerve deficiency or hypoplasia as assessed with MRI. Wilkins et al. [14] showed a significant correlation between the degree of CNC stenosis and the degree of hearing loss. In the present study with the definition that the diameter was less than 1.5 mm, 46.4% of the subjects had CNC stenosis.

The exact cause of narrow CNC is unclear. Proper development of the IAC requires the presence of a normal cochlear nerve as a stimulus for attaining normal adult dimensions [5]. There is a possibility that the normal development of the CNC similarly needs the nerve for stimulus [5,15]. Fatterpekar et al. [5] speculated that, in patients with abnormality involving the membranous labyrinth, inhibition of the normal trophic effects of nerve growth factors owing to a diminutive cochlear nerve results in a small CNC. That is to say, hypoplasia of the CNC might be secondary to a hypoplastic cochlear nerve associated with some abnormality of a membranous labyrinth that could not be

detected by current imaging techniques [3]. Very few of our subjects demonstrated a positive response in DPOAE, suggesting that at least the outer hair cells were affected or may not exist in most patients with USNHL.

The abnormalities found by imaging techniques provide information for diagnosis, management of hearing loss, and genetic and lifestyle counseling [1,6]. Congenital malformed inner ears may be associated with cerebrospinal fluid leakage, and thus development of meningitis is a very real possibility. Parents of children with inner-ear anomalies should be informed of the early symptoms and signs of meningitis. Consideration also should be given to immunization against common organisms implicated in meningitis [16]. Genetic examination should be recommended for patients with enlarged vestibular aqueducts. Pourouva et al. [17] recommend performing SLC26A4 mutation analysis, following GJB2 analysis, in all hearing loss patients with bilateral enlarged vestibular aqueduct and/or associated thyroid impairment. They also mentioned that it is not reasonable to test the SLC26A4 gene in children with sporadic deafness without knowledge of their temporal bone CT/MRI images or even with its normal result. Mutations in the SLC26A4 are responsible for Pendred syndrome [18] as well as DFNB4 (non-syndromic hearing loss with inner ear abnormalities—enlarged vestibular aqueduct and/or Mondini deformity) [19]. Pendred syndrome and bilateral enlarged vestibular aqueduct correlates with the presence of two mutant alleles of SLC26A4 [17,20,21]. Hearing loss in most patients with SLC26A4 mutations fluctuates and is progressive [22]. Mutations in SLC26A4 indicate the necessity for careful management of hearing and comorbidities, such as goiter.

The lack of MRI examination is one of the limitations in the present study. The results suggest the importance of temporal bone CT. Nevertheless, the risks of sedation/anesthesia for imaging in infants and young children, or indeed the radiation risk should be considered. The ideal imaging algorithm in children with unilateral or asymmetric SNHL is controversial [7]. MRI can detect soft-tissue abnormalities such as cochlear nerve deficiency with normal CNC and IAC. Simons et al. [7] suggested that virtually all children with SNHL should have an imaging study as part of their workup. They prefer high-resolution temporal bone CT as the initial study because of a high prevalence of positive findings and less cumbersome logistical issues. They also recommended that a negative CT scan should be followed by MRI to rule out SNHL caused by the central nervous system.

There are some other limitations regarding the current study. The first limitation is the diagnosis of SNHL. USNHL was determined on the basis of ABR and ASSR in 34 young patients. Middle-ear diseases and abnormalities were ruled out by CT and tympanometry; however, there is a possibility that some patients had conductive or combined hearing loss. Another limitation concerns the number of subjects. We examined 69 children, however, the evaluations should be needed in the larger group.

In conclusion, a high prevalence of inner-ear and/or IAC malformations was detected by high-resolution temporal bone CT in children with USNHL. Radiological and genetic examination provided important information concerning the pathogenesis and management of hearing loss. The results of this study supported the recommendation of temporal bone CT to children with USNHL early in life. Genetic examination of *SLC26A4* also should be performed in all cases with bilateral enlarged vestibular aqueduct. The study in the larger group will likely refine the clinical protocol.

#### Acknowledgment

This research was supported by a Grant-in-Aid for Clinical Research from the National Hospital Organization, Tokyo, Japan.

#### References

- [1] J.E. McClay, R. Tandy, K. Grundfast, S. Choi, G. Vezina, G. Zalzal, et al., Major and minor temporal bone abnormalities in children with and without congenital sensorineural hearing loss, *Arch. Otolaryngol. Head Neck Surg.* 128 (2002) 664–671.
- [2] J.D. Swartz, H.R. Harnsberger, The otic capsule and otodystrophies, in: J.D. Swartz, H.R. Harnsberger (Eds.), *Imaging of the Temporal Bone*, 3rd ed., Thieme, New York, 1998, pp. P240–P266.
- [3] T. Kono, Computed tomographic features of the bony canal of the cochlear nerve in pediatric patients with unilateral sensorineural hearing loss, *Radiat. Med.* 26 (2008) 115–119.
- [4] L. Sennaroglu, I. Saatci, A new classification for cochleovestibular malformations, *Laryngoscope* 112 (2002) 2230–2241.
- [5] G.M. Fatterpekar, S.K. Mukherji, J. Alley, Y. Lin, M. Castillo, Hypoplasia of the bony canal for the cochlear nerve in patients with congenital sensorineural hearing loss: initial observations, *Radiology* 215 (2000) 243–246.
- [6] R.S. Yiin, P.H. Tang, T.Y. Tan, Review of congenital inner ear abnormalities on CT temporal bone, *Br. J. Radiol.* 84 (2011) 859–863.
- [7] J.P. Simons, D.L. Mandell, E.M. Arjmand, Computed tomography and magnetic resonance imaging in pediatric unilateral and asymmetric sensorineural hearing loss, *Arch. Otolaryngol. Head Neck Surg.* 132 (2006) 186–192.
- [8] J.J. Song, H.G. Choi, S.H. Oh, S.O. Chang, C.S. Kim, J.H. Lee, Unilateral sensorineural hearing loss in children: the importance of temporal bone computed tomography audiometric follow-up, *Otol. Neurotol.* 30 (2009) 604–608.
- [9] M. Miyasaka, S. Nosaka, N. Morimoto, H. Taiji, H. Masaki, CT and MR imaging for pediatric cochlear implantation: emphasis on the relationship between the cochlear nerve canal and the cochlear nerve, *Pediatr. Radiol.* 40 (2010) 1509–1516.
- [10] B. Coyle, W. Reardon, J.A. Herbrick, L.C. Tsui, E. Gausden, J. Lee, et al., Molecular analysis of the *Pds* gene in Pendred syndrome (sensorineural hearing loss and goitre), *Hum. Mol. Genet.* 7 (1998) 1105–1112.
- [11] Y.Y. Yuan, P. Dai, Q.W. Zhu, D.Y. Kang, D.L. Huang, Sequencing analysis of whole *SLC26A4* gene related to IVS7-2A>G mutation in 1552 moderate to profound sensorineural hearing loss patients in China, *Zhonghua Er Bi Yan Hou Tou Jing Wai Ke Za Zhi* 44 (2009) 449–454.
- [12] C. Stjernholm, C. Muren, Dimensions of the cochlear nerve canal: a radioanatomic investigation, *Acta Otolaryngol.* 122 (2002) 43–48.
- [13] S. Komatsubara, A. Haruta, Y. Nagano, T. Kodama, Evaluation of cochlear nerve imaging in severe congenital sensorineural hearing loss, *ORL J. Otorhinolaryngol. Relat. Spec.* 69 (2007) 198–202.
- [14] A. Wilkins, S.P. Prabhu, L. Huang, P.B. Ogando, M.A. Kenna, Frequent association of cochlear nerve canal stenosis with pediatric sensorineural hearing loss, *Arch. Otolaryngol. Head Neck Surg.* 138 (2012) 383–388.
- [15] J.W. Casselman, F.E. Offeciers, P.J. Govaerts, R. Kuhweide, H. Geldof, T. Somers, et al., Aplasia and hypoplasia of the vestibulocochlear nerve: diagnosis with MR imaging, *Radiology* 202 (1997) 773–781.
- [16] P.G. Reilly, A.K. Lalwani, R.K. Jackler, Congenital anomalies of the inner ear, in: *Pediatric Otology and Neurotology*, Lippincott-Raven Publishers, Philadelphia, 1998, pp. 201–210.
- [17] R. Pourová, P. Janousek, M. Jurovcík, M. Dvoráková, M. Malíková, D. Rasková, et al., Spectrum and frequency of *SLC26A4* mutations among Czech patients with early hearing loss with and without Enlarged Vestibular Aqueduct (EVA), *Ann. Hum. Genet.* 74 (2010) 299–307.
- [18] L.A. Everett, B. Glaser, J.C. Beck, J.R. Idol, A. Buchs, M. Heyman, et al., Pendred syndrome is caused by mutations in a putative sulphate transporter gene (*PDS*), *Nat. Genet.* 17 (1997) 411–422.
- [19] S.P. Pryor, A.C. Madeo, J.C. Reynolds, N.J. Sarlis, K.S. Arnos, W.E. Nance, et al., *SLC26A4/PDS* genotype-phenotype correlation in hearing loss with enlargement of the vestibular aqueduct (EVA): evidence that Pendred syndrome and non-syndromic EVA are distinct clinical and genetic entities, *J. Med. Genet.* 42 (2005) 159–165.
- [20] C.C. Wu, Y.C. Lu, P.J. Chen, P.L. Yeh, Y.N. Su, W.L. Hwu, et al., Phenotypic analyses and mutation screening of the *SLC26A4* and *FOXI1* genes in 101 Taiwanese families with bilateral nonsyndromic enlarged vestibular aqueduct (DFNB4) or Pendred syndrome, *Audiol. Neurootol.* 15 (2010) 57–66.
- [21] T. Ito, B.Y. Choi, K.A. King, C.K. Zalewski, J. Muskett, P. Chattaraj, et al., *SLC26A4* genotypes and phenotypes associated with enlargement of the vestibular aqueduct, *Cell. Physiol. Biochem.* 28 (2011) 545–552.
- [22] H. Suzuki, A. Oshima, K. Tsukamoto, S. Abe, K. Kumakawa, K. Nagai, et al., Clinical characteristics and genotype-phenotype correlation of hearing loss patients with *SLC26A4* mutations, *Acta Otolaryngol.* 127 (2007) 1292–1297.