

Figure 1. Detection of CD74-ROS1 fusion transcripts in a non-small cell lung carcinoma (NSCLC). (A) cDNA derived from cancerous tissue of NSCLC was searched for fusion transcripts using RT-polymerase chain reaction (PCR) and subsequent agarose gel electrophoresis. A specific band was detected in case no. 45 using RT-PCR with a set of primers for the sequence at CD74 and at ROS1. The arrow indicates the PCR product. (B) RT-PCR analysis of cDNA derived from N and T in case no. 45 for the detection of CD74-ROS1 fusion transcripts. The arrow indicates the PCR product. (C) Sequencing analysis of the CD74-ROS1 fusion transcripts. A sequencing electropherogram showed the fusion occurred between exon 6 of CD74 and exon 34 of ROS1. M, size marker; N, non-cancerous tissue; T, cancerous tissue.

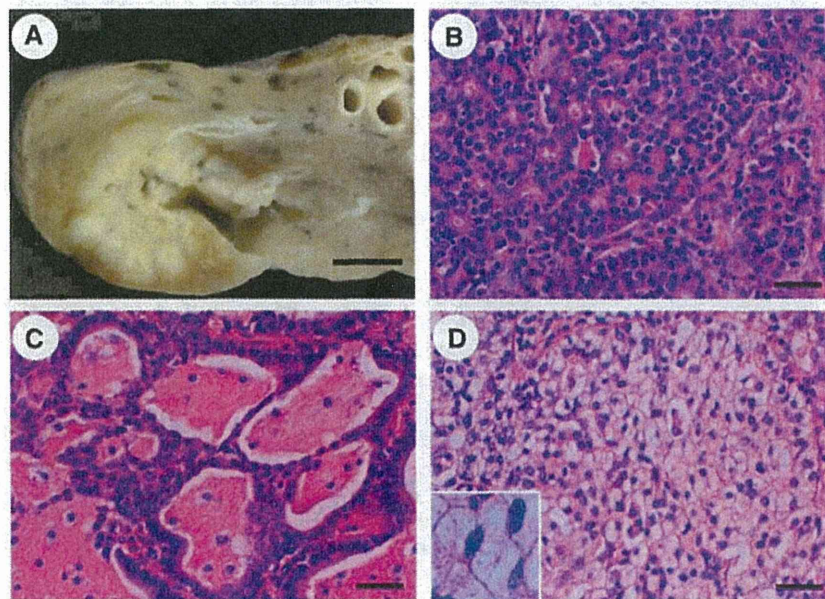

Figure 2. Pathohistological examination of non-small cell lung carcinoma (NSCLC) containing the CD74-ROS1 fusion transcript. (A) Macroscopic image of the lung carcinoma in case no. 45. A well-delineated, white, solid mass was seen in the lung parenchyma. (B) An acinar pattern was predominantly observed in this adenocarcinoma. (C) A cribriform structure associated with abundant extracellular mucus (mucinous cribriform pattern) was observed in a portion of the carcinoma. (D) A solid growth pattern containing signet-ring cells (solid signet-ring cell pattern) was observed in a portion of the carcinoma. The inset shows a magnified image of the signet-ring cells. (B-D) Hematoxylin and eosin stain. Scale bar, (A) 1 cm and (B-D) 50 μ m.

Detection of ALK gene fusion transcripts using RT-PCR. PCR was performed in 20- μ l reaction mixtures containing HotStarTaq DNA Polymerase (Qiagen) under the following conditions: 30 sec at 94°C, 30 sec at 61°C and 70 sec at 72°C for 45 cycles. A total of five different PCR-primer pairs for EML4-ALK and three PCR-primer pairs for KIF5B-ALK were used for the RT-PCR. The forward PCR primers were: 5'-CAAGATGGACGGTTTCGCCGGCAGTCTCG-3' for the sequence at exon 1 of EML4; 5'-ACAAATTCGAGCATCACCTTCTCC-3' for the sequence at exon 4 of EML4; 5'-GTG CAGTGTTTAGCATTCTTGGGG-3' for the sequence at exon 13 of EML4; 5'-CTGTGGGATCATGATCTGAATCCTG-3' for the sequence at exon 14 of EML4; 5'-CTTCCTGGCTGTAGG ATCTCATGAC-3' for the sequence at exon 19 of EML4; 5'-CACTATTGTAATTTGCTGCTCTCCATCATC-3' for the sequence at exon 10 of KIF5B; 5'-AATCTG

TCGATGCCCTCAGTGAAG-3' for the sequence at exon 17 of KIF5B; and 5'-TGATCGCAAACGCTATCAGCAAG-3' for the sequence at exon 24 of KIF5B. The reverse PCR primer used was the same, i.e., 5'-GAGGTCTTGCCAGCAAAGCAGTAG-3' for the sequence at exon 20 of ALK.

Results

In the present study, 114 NSCLCs were examined for SLC34A2-ROS1, EZR-ROS1, CD74-ROS1 and KIF5B-RET fusion transcripts using RT-PCR and subsequent sequencing analyses. Although the expression of SLC34A2-ROS1, EZR-ROS1 and KIF5B-RET fusion transcripts was not detected in any of the carcinomas, CD74-ROS1 fusion transcripts were detected in one (0.9%) NSCLC (Fig. 1). The CD74-ROS1 fusion transcripts were expressed in the

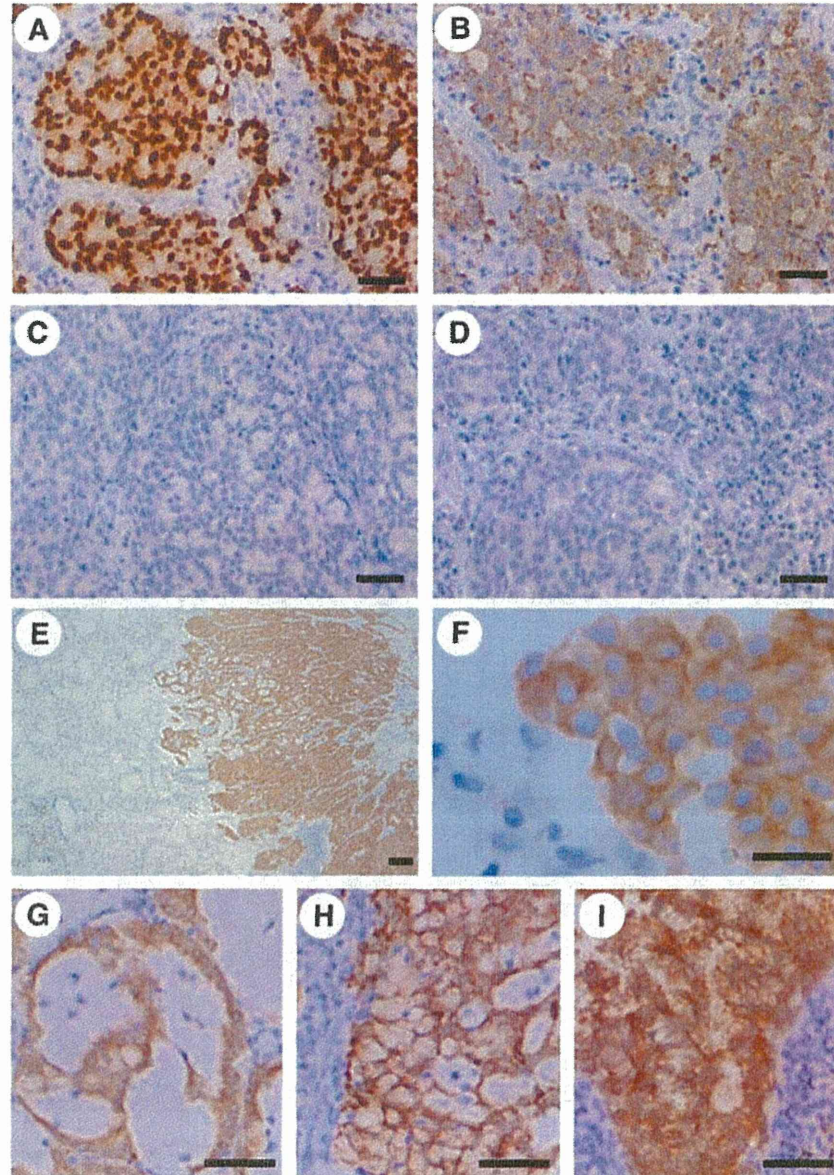

Figure 3. Immunohistochemical analysis of non-small cell lung carcinoma containing the CD74-ROS1 fusion transcript. The adenocarcinoma was immunohistochemically positive for (A) TTF-1 and (B) napsin A. The adenocarcinoma was immunohistochemically negative for (C) p63 and (D) chromogranin A. (E and F) The cancer-specific expression of ROS1 protein was detected. ROS1 protein was overexpressed specifically in the cytoplasm of the cancerous cells. Increased ROS1 expression in the (G) mucinous cribriform pattern and (H) solid signet-ring cell pattern of the adenocarcinoma. (I) Increased ROS1 expression in an adenocarcinoma that has metastasized to the mediastinal lymph node. Scale bar, (A-D and G-I) 50 μ m, (E) 200 μ m and (F) 20 μ m.

cancerous tissues but not in the non-cancerous tissues in the NSCLC case (case no. 45) (Fig. 1B). Sequencing of the RT-PCR product revealed that the fusion was between exon 6 of CD74 and exon 34 of ROS1 (Fig. 1C). The fusion was in-frame and allowed the transmembrane domain and the kinase domain of ROS1 to be retained. Case no. 45 was a 71-year-old woman who was a never-smoker. The NSCLC in this case was well-delineated and 3.0 cm in diameter (Fig. 2A). The histological classification was adenocarcinoma with a predominantly acinar pattern (Fig. 2B); a cribriform structure associated with abundant extracellular mucus (mucinous cribriform pattern) (Fig. 2C) and a solid growth pattern containing signet-ring cells (solid signet-ring cell pattern) (Fig. 2D) were partly observed. An immunohistochemical study revealed that

the adenocarcinoma was positive for TTF-1 and napsin A, but negative for CK14, p63, CD56, chromogranin A and synaptophysin (Fig. 3A-D), indicating that immunophenotype of the carcinoma was compatible with adenocarcinoma without neuroendocrine features. Furthermore, the cancer-specific overexpression of the ROS1 protein was detected using an immunohistochemical analysis (Fig. 3E-I), in agreement with the cancer-specific expression of the ROS1 fusion mRNA transcript (Fig. 1B). An increased ROS1 protein signal was detected diffusely in the adenocarcinoma, including the mucinous cribriform pattern, and solid signet-ring cell pattern and the ROS1 protein was localized in the cytoplasm of the carcinoma cells (Fig. 3E-H). ROS1 protein was also highly expressed in the adenocarcinoma metastases to the lymph

node (Fig. 3I). Additionally, after the surgical treatment, a brain metastasis of the adenocarcinoma was observed in the patient. The above findings suggest that CD74-ROS1 fusion transcripts are expressed in a subset of NSCLCs.

We next examined whether the NSCLC case containing the CD74-ROS1 fusion transcripts also contained previously reported driver mutations. Mutation cluster regions for *KRAS*, *EGFR*, *BRAF* and *PIK3CA* (18-20) were searched for somatic mutations and the expression of EML4-ALK and KIF5B-ALK fusion transcripts (1-5) was examined; however, no somatic mutations in exons 2 and 3 of *KRAS*, exons 19 and 21 of *EGFR*, exons 11 and 15 of *BRAF*, or exons 9 and 20 of *PIK3CA* and no expression of EML4-ALK or KIF5B-ALK fusion transcripts were detected. We also performed a mutational analysis of the entire coding region of *p53* of the carcinoma that contained CD74-ROS1 fusion transcripts. The case was found to be heterozygous for the Arg and Pro alleles of the *p53* p.Arg72Pro genetic polymorphism, which is associated with a functional difference (21); however, no somatic *p53* mutations were detected.

Discussion

In the present study, the expression of CD74-ROS1 fusion transcripts was found in one (0.9%) of the 114 NSCLCs that were examined, but the expression of SLC34A2-ROS1, EZR-ROS1, or KIF5B-RET fusion transcripts was not detected in any of the NSCLCs. The detected fusion occurred between exon 6 of CD74 and exon 34 of ROS1 and was observed in a non-smoker female. Histologically, the carcinoma was an adenocarcinoma with a predominant acinar pattern; a mucinous cribriform pattern and a solid signet-ring cell pattern were also observed in a portion of the adenocarcinoma. ROS1 protein was over-expressed in a cancer-specific manner at both the primary site and the lymph node metastases. No somatic mutations were detected in the mutation cluster regions of the *KRAS*, *EGFR*, *BRAF* and *PIK3CA* genes and the entire coding region of *p53* in the carcinoma, and the expression of EML4- and KIF5B-ALK fusions was also not detected. These results suggest that CD74-ROS1 fusion contributes to the carcinogenesis of this NSCLC case as a driver mutation.

To date, ROS1 fusion transcripts have been detected in 0.7-1.9% of NSCLC patients (Chinese, Japanese, white and Caucasian populations) (5,9,10,12,14,15,17). The analytical methods used in the above-mentioned reports varied and RT-PCR, fluorescence *in situ* hybridization and immunohistochemical analyses have been used to search for NSCLCs containing ROS1 fusion products (5,9,10,12,14,15,17). Considering our results (0.9% of Japanese NSCLC patients) and the results of the above-mentioned previous papers, racial differences in the frequency of ROS1 fusion-positive NSCLC are thought to be minimal, although distinct analytical methods were used in the various reports. Approximately 1.6 million new lung cancers are diagnosed each year worldwide (22); if NSCLC comprises 90% of these cancers, 1.45 million new cases of NSCLC are diagnosed every year. Since the prevalence of ROS1 fusion is ~1% of all NSCLCs, ~14,500 new patients have ROS1 fusion-positive NSCLC. Recently, ROS1 inhibition was shown to lead to the suppression of the proliferation of cells containing ROS1 fusion *in vitro* (12,14);

furthermore, crizotinib, a small molecule inhibitor against ROS1 kinase in addition to ALK kinase, was shown to exhibit antitumor properties in a patient with NSCLC containing an ROS1 fusion (12,14). Thus, patients with ROS1 fusion-positive NSCLC may comprise a novel subclass that could benefit clinically from ROS1 inhibition.

In our CD74-ROS1 fusion-positive case, no other oncogenic driver mutations were detected. Oncogenic driver mutations are responsible for the initiation and progression of NSCLCs, and they differ from passenger mutations in that they are also found within the cancer genomes but exist as a by-product of cancer cell development (10,13,18,19). In general, oncogenic driver mutations are mutually exclusive (10). ROS1 fusion-positive cases reported in two previous studies (4,17) were negative for alterations in the *ALK*, *RET*, *EGFR* and *KRAS* genes. Thus, our results for the driver mutation search are compatible with the results of these previous reports, suggesting that ROS1 fusion is mutually exclusive with other oncogenic driver mutations in NSCLC.

A mucinous cribriform pattern and a solid signet-ring cell pattern were observed in a portion of the adenocarcinoma in the present case. Yoshida *et al* (17) recently reported that one-third of ROS1 fusion-positive NSCLCs contain a mucinous cribriform pattern and one-third contain a solid signet-ring cell pattern. Of note, both patterns are frequently observed in ALK-rearranged NSCLC (4,23,24). Thus, both a mucinous cribriform pattern and a solid signet-ring cell pattern may be common pathohistological characteristics of ROS1 and ALK fusion-positive NSCLCs. We also showed that the ROS1 protein was highly expressed in both histological patterns in our case, and an increased ROS1 protein expression in both components has not previously been demonstrated, suggesting a novel finding of the present study. These results indicate that ROS1 is involved in the morphogenesis of the patterns.

EGFR mutations and EML4-ALK fusions are preferentially associated with NSCLC in non-smokers (4,18,19). Our CD74-ROS1 fusion-positive case was a never-smoker. In three previous reports, ROS1 fusion was frequently found in the NSCLCs of never-smokers (4,12,17); however, this characteristic was not detected in another report (14). The accumulation of ROS1 fusion-positive cases with information on the smoking history is required to better understand the role of ROS1 fusion in NSCLCs.

In conclusion, our CD74-ROS1 fusion-positive NSCLC in conjunction with previously detected ROS1 fusion-positive NSCLCs suggested that ROS1 fusion is involved in the carcinogenesis of a subset of NSCLCs and may significantly aid in elucidating the characteristics of ROS1 fusion-positive NSCLC in the future.

Acknowledgements

The authors acknowledge Ms. S. Izumo (Hamamatsu University School of Medicine) for her technical assistance. The present study was supported in part by a Grant-in-Aid from the Ministry of Health, Labour and Welfare (21-1), a Grant-in-Aid from the Japan Society for the Promotion of Science (22590356), a Grant-in-Aid from the Ministry of Education, Culture, Sports, Science and Technology (221S0001) and the Smoking Research Foundation.

References

- Soda M, Choi YL, Enomoto M, Takada S, Yamashita Y, Ishikawa S, Fujiwara S, Watanabe H, Kurashina K, Hatanaka H, Bando M, Ohno S, Ishikawa Y, Aburatani H, Niki T, Sohara Y, Sugiyama Y and Mano H: Identification of the transforming EML4-ALK fusion gene in non-small-cell lung cancer. *Nature* 448: 561-566, 2007.
- Shinmura K, Kageyama S, Tao H, Bunai T, Suzuki M, Kamo T, Takamochi K, Suzuki K, Tanahashi M, Niwa H, Ogawa H and Sugimura H: EML4-ALK fusion transcripts, but no NPM-, TPM3-, CLTC-, ATIC-, or TFG-ALK fusion transcripts, in non-small cell lung carcinomas. *Lung Cancer* 61: 163-169, 2008.
- Shinmura K, Kageyama S, Igarashi H, Kamo T, Mochizuki T, Suzuki K, Tanahashi M, Niwa H, Ogawa H and Sugimura H: EML4-ALK fusion transcripts in immunohistochemically ALK-positive non-small cell lung carcinomas. *Exp Ther Med* 1: 271-275, 2010.
- Takeuchi K, Soda M, Togashi Y, Suzuki R, Sakata S, Hatano S, Asaka R, Hamanaka W, Ninomiya H, Uehara H, Lim Choi Y, Satoh Y, Okumura S, Nakagawa K, Mano H and Ishikawa Y: RET, ROS1 and ALK fusions in lung cancer. *Nat Med* 18: 378-381, 2012.
- Lipson D, Capelletti M, Yelensky R, Otto G, Parker A, Jarosz M, Curran JA, Balasubramanian S, Bloom T, Brennan KW, Donahue A, Downing SR, Frampton GM, Garcia L, Juhn F, Mitchell KC, White E, White J, Zvirko Z, Peretz T, Nechushtan H, Soussan-Gutman L, Kim J, Sasaki H, Kim HR, Park SI, Ercan D, Sheehan CE, Ross JS, Cronin MT, Jänne PA and Stephens PJ: Identification of new ALK and RET gene fusions from colorectal and lung cancer biopsies. *Nat Med* 18: 382-384, 2012.
- Casalupe F, Sgambato A, Maione P, Rossi A, Ferrara C, Napolitano A, Palazzolo G, Ciardiello F and Gridelli C: ALK inhibitors: a new targeted therapy in the treatment of advanced NSCLC. *Target Oncol* 8: 55-67, 2013.
- Shaw AT and Solomon B: Targeting anaplastic lymphoma kinase in lung cancer. *Clin Cancer Res* 17: 2081-2086, 2011.
- O'Bryant CL, Wenger SD, Kim M and Thompson LA: Crizotinib: a new treatment option for ALK-positive non-small cell lung cancer. *Ann Pharmacother* 47: 189-197, 2013.
- Rikova K, Guo A, Zeng Q, Possemato A, Yu J, Haack H, Nardone J, Lee K, Reeves C, Li Y, Hu Y, Tan Z, Stokes M, Sullivan L, Mitchell J, Wetzel R, Macneill J, Ren JM, Yuan J, Bakalarski CE, Villen J, Kornhauser JM, Smith B, Li D, Zhou X, Gygi SP, Gu TL, Polakiewicz RD, Rush J and Comb MJ: Global survey of phosphotyrosine signaling identifies oncogenic kinases in lung cancer. *Cell* 131: 1190-1203, 2007.
- Li C, Fang R, Sun Y, Han X, Li F, Gao B, Iafrate AJ, Liu XY, Pao W, Chen H and Ji H: Spectrum of oncogenic driver mutations in lung adenocarcinomas from East Asian never smokers. *PLoS One* 6: e28204, 2011.
- Kohno T, Ichikawa H, Totoki Y, Yasuda K, Hiramoto M, Nammo T, Sakamoto H, Tsuta K, Furuta K, Shimada Y, Iwakawa R, Ogiwara H, Oike T, Enari M, Schetter AJ, Okayama H, Haugen A, Skaug V, Chiku S, Yamanaka I, Arai Y, Watanabe S, Sekine I, Ogawa S, Harris CC, Tsuda H, Yoshida T, Yokota J and Shibata T: KIF5B-RET fusions in lung adenocarcinoma. *Nat Med* 18: 375-377, 2012.
- Bergethon K, Shaw AT, Ou SH, Katayama R, Lovly CM, McDonald NT, Massion PP, Siwak-Tapp C, Gonzalez A, Fang R, Mark EJ, Batten JM, Chen H, Wilner KD, Kwak EL, Clark JW, Carbone DP, Ji H, Engelman JA, Mino-Kenudson M, Pao W and Iafrate AJ: ROS1 rearrangements define a unique molecular class of lung cancers. *J Clin Oncol* 30: 863-870, 2012.
- Seo JS, Ju YS, Lee WC, Shin JY, Lee JK, Bleazard T, Lee J, Jung YJ, Kim JO, Shin JY, Yu SB, Kim J, Lee ER, Kang CH, Park IK, Rhee H, Lee SH, Kim JJ, Kang JH and Kim YT: The transcriptional landscape and mutational profile of lung adenocarcinoma. *Genome Res* 22: 2109-2119, 2012.
- Davies KD, Le AT, Theodoro MF, Skokan MC, Aisner DL, Berge EM, Terracciano LM, Cappuzzo F, Incarbono M, Roncalli M, Alloisio M, Santoro A, Camidge DR, Varela-Garcia M and Doebele RC: Identifying and targeting ROS1 gene fusions in non-small cell lung cancer. *Clin Cancer Res* 18: 4570-4579, 2012.
- Rimkunas VM, Crosby KE, Li D, Hu Y, Kelly ME, Gu TL, Mack JS, Silver MR, Zhou X and Haack H: Analysis of receptor tyrosine kinase ROS1-positive tumors in non-small cell lung cancer: identification of a FIG-ROS1 fusion. *Clin Cancer Res* 18: 4449-4457, 2012.
- Yokota K, Sasaki H, Okuda K, Shimizu S, Shitara M, Hikosaka Y, Moriyama S, Yano M and Fujii Y: *KIF5B/RET* fusion gene in surgically-treated adenocarcinoma of the lung. *Oncol Rep* 28: 1187-1192, 2012.
- Yoshida A, Kohno T, Tsuta K, Wakai S, Arai Y, Shimada Y, Asamiya H, Furuta K, Shibata T and Tsuda H: ROS1-rearranged lung cancer: a clinicopathologic and molecular study of 15 surgical cases. *Am J Surg Pathol* 37: 554-562, 2013.
- Schmid K, Oehl N, Wrba F, Pirker R, Pirker C and Filipits M: EGFR/KRAS/BRAF mutations in primary lung adenocarcinomas and corresponding locoregional lymph node metastases. *Clin Cancer Res* 15: 4554-4560, 2009.
- Pao W and Girard N: New driver mutations in non-small-cell lung cancer. *Lancet Oncol* 12: 175-180, 2011.
- Ulivi P, Romagnoli M, Chiadini E, Casoni GL, Capelli L, Zoli W, Saragoni L, Dubini A, Tesei A, Amadori D and Poletti V: Assessment of *EGFR* and *K-ras* mutations in fixed and fresh specimens from transesophageal ultrasound-guided fine needle aspiration in non-small cell lung cancer patients. *Int J Oncol* 41: 147-152, 2012.
- Thomas M, Kalita A, Labrecque S, Pim D, Banks L and Matlaszewski G: Two polymorphic variants of wild-type p53 differ biochemically and biologically. *Mol Cell Biol* 19: 1092-1100, 1999.
- Jemal A, Bray F, Center MM, Ferlay J, Ward E and Forman D: Global cancer statistics. *CA Cancer J Clin* 61: 69-90, 2011.
- Rodig SJ, Mino-Kenudson M, Dacic S, Yeap BY, Shaw A, Barletta JA, Stubbs H, Law K, Lindeman N, Mark E, Janne PA, Lynch T, Johnson BE, Iafrate AJ and Chirieac LR: Unique clinicopathologic features characterize ALK-rearranged lung adenocarcinoma in the western population. *Clin Cancer Res* 15: 5216-5223, 2009.
- Jokoji R, Yamasaki T, Minami S, Komuta K, Sakamaki Y, Takeuchi K and Tsujimoto M: Combination of morphological feature analysis and immunohistochemistry is useful for screening of EML4-ALK-positive lung adenocarcinoma. *J Clin Pathol* 63: 1066-1070, 2010.

CD74-ROS1 fusion transcripts in resected non-small cell lung carcinoma

SHUN MATSUURA^{1,2}, KAZUYA SHINMURA¹, TAKAHARU KAMO¹, HISAKI IGARASHI¹,
KYOKO MARUYAMA¹, MARI TAJIMA¹, HIROSHI OGAWA⁴, MASAYUKI TANAHASHI⁵, HIROSHI NIWA⁵,
KAZUHITO FUNAI³, TAKASHI KOHNO⁶, TAKAFUMI SUDA² and HARUHIKO SUGIMURA¹

Departments of ¹Tumor Pathology, ²Internal Medicine 2 and ³Surgery 1, Hamamatsu University School of Medicine, Hamamatsu, Shizuoka 431-3192; Divisions of ⁴Pathology and ⁵Thoracic Surgery, Respiratory Disease Center, Seirei Mikatahara General Hospital, Hamamatsu, Shizuoka 433-8558; ⁶Division of Genome Biology, National Cancer Center Research Institute, Chuo-ku, Tokyo 104-0045, Japan

Received April 11, 2013; Accepted June 7, 2013

DOI: 10.3892/or.2013.2630

Abstract. The recent discovery of fusion oncokines in a subset of non-small cell lung carcinomas (NSCLCs) is of considerable clinical interest, since NSCLCs that express such fusion oncokines are reportedly sensitive to kinase inhibitors. To better understand the role of recently identified ROS1 and RET fusion oncokines in pulmonary carcinogenesis, we examined 114 NSCLCs for SLC34A2-ROS1, EZR-ROS1, CD74-ROS1 and KIF5B-RET fusion transcripts using RT-polymerase chain reaction and subsequent sequencing analyses. Although the expression of SLC34A2-ROS1, EZR-ROS1, or KIF5B-RET fusion transcripts was not detected in any of the cases, the expression of CD74-ROS1 fusion transcripts was detected in one (0.9%) of the 114 NSCLCs. The fusion occurred between exon 6 of CD74 and exon 34 of ROS1 and was an in-frame alteration. The mutation was detected in a woman without a history of smoking. Histologically, the carcinoma was an adenocarcinoma with a predominant acinar pattern; notably, a mucinous cribriform pattern and a solid signet-ring cell pattern were also observed in part of the adenocarcinoma. ROS1 protein overexpression was immunohistochemically detected in a cancer-specific manner in both the primary cancer and the lymph node metastatic cancer. No somatic mutations were detected in the mutation cluster regions of the *KRAS*, *EGFR*, *BRAF* and *PIK3CA* genes and the entire coding region of *p53* in the carcinoma, and the expression of ALK fusion was negative. The above results suggest

that CD74-ROS1 fusion is involved in the carcinogenesis of a subset of NSCLCs and may contribute to the elucidation of the characteristics of ROS1 fusion-positive NSCLC in the future.

Introduction

The *ALK* fusion gene is a key oncogenic driver in a subset of patients with non-small cell lung carcinomas (NSCLCs) (1-5). EML4-ALK, consisting of the N-terminal portion of EML4 ligated to the intracellular region of the receptor-type protein tyrosine kinase ALK, has been detected in ~2-7% of NSCLC patients (1-6). EML4-ALK-positive NSCLC is associated with several characteristics, such as early-onset, a never- or light-smoking history, adenocarcinoma and mutual exclusiveness with *EGFR* or *KRAS* mutations (7). Recently, crizotinib, a small molecule inhibitor of ALK, was shown to selectively inhibit the growth of ALK-positive NSCLC (6-8), indicating that a subclass of NSCLC patients are likely to benefit clinically from an ALK inhibitor. Therefore, molecular data regarding oncogenic fusion may have a significant clinical impact.

Both ROS1 and RET receptor tyrosine kinases have recently been identified as oncogenic fusions in NSCLC (4,5,9-17). The expression of these fusion proteins transforms noncancerous cells (4,14). Among some types of such fusion forms, SLC34A2-ROS1, EZR-ROS1, CD74-ROS1 and KIF5B-RET are relatively recurrent (4,5,9-17). However, since the incidence of ROS1 or RET fusions is less than that of ALK fusions in NSCLC, only a small number of NSCLC patients with ROS1 or RET fusions has thus far been identified. In the present study, to contribute to the elucidation of the characteristics of ROS1 or RET fusion-positive NSCLC, we examined 114 NSCLCs derived from Japanese patients for the expression of ROS1 and RET fusion transcripts and pathohistologically and molecularly characterized those fusions that were detected.

Materials and methods

Primary lung carcinoma. Samples of surgical specimens were obtained from 114 NSCLC patients who underwent surgery for

Correspondence to: Dr Kazuya Shinmura, Department of Tumor Pathology, Hamamatsu University School of Medicine, 1-20-1 Handayama, Higashi Ward, Hamamatsu, Shizuoka 431-3192, Japan
E-mail: kzshinmu@hama-med.ac.jp

Key words: fusion gene, non-small cell lung carcinoma, ROS1, CD74, RET, ALK

cancer at Mikatahara Seirei General Hospital and Hamamatsu University Hospital. Informed consent to use the resected tissues for genetic analysis was obtained from all the patients and the study was approved by the Institutional Review Boards (IRBs) of Hamamatsu University School of Medicine and Mikatahara Seirei General Hospital. The clinicopathological profiles of the cases are shown in Table I. The staging and histological classification were based on the World Health Organization system.

Detection of ROS1 and RET gene fusion transcripts using reverse transcription (RT)-polymerase chain reaction (PCR). Total RNA was extracted from the lung tissue samples using an RNeasy kit (Qiagen, Valencia, CA, USA) and was converted to first-strand cDNA using a SuperScript First-Strand Synthesis System for RT-PCR (Invitrogen, Carlsbad, CA, USA) according to the supplier's protocol. PCR was performed in 20- μ l reaction mixtures containing HotStarTaq DNA Polymerase (Qiagen). The following PCR primers were used: 5'-GGGATTGGGATATTGATTTTAC-3' and 5'-AGCTCA GCCAACTCTTTGTCT-3' for the SLC34A2-ROS1 fusion transcript; 5'-ACCGTGGAGAGAGAGAAAGAG-3' and 5'-AGCTCAGCCAACTCTTTGTCT-3' for the EZR-ROS1 fusion transcript; 5'-ATTGGCTCCTGTTTGAAATG-3' and 5'-TTATAAGCACTGTCACCCCTTC-3' for the CD74-ROS1 fusion transcript; and 5'-TCGGCAACTTTAGCGAGTAT-3' and 5'-TTCTCTTTCAGCATCTTCACG-3' for the KIF5B-RET fusion transcript. The PCR products were fractionated using electrophoresis on an agarose gel and were stained with ethidium bromide. PCR-amplified products were purified with ExoSAP-IT (GE Healthcare Bio-Science, Piscataway, NJ, USA) and were sequenced directly using a BigDye[®] Terminator Cycle Sequencing Reaction Kit and the ABI 3130 Genetic Analyzer (both from Applied Biosystems, Tokyo, Japan).

Immunohistochemical staining. Sections of formalin-fixed, paraffin-embedded tissue samples were used for immunohistochemical staining performed using the EnVision (Dako ChemMate) kit (Dako, Kyoto, Japan). The primary antibodies were as follows: anti-thyroid transcription factor-1 (TTF-1), anti-napsin A, anti-CK14 (all from Novocastra Laboratories, Newcastle, UK), anti-p63 (Japan Tanner, Osaka, Japan), anti-CD56 (Novocastra Laboratories), anti-chromogranin A (Dako), anti-synaptophysin (Novocastra Laboratories) and anti-ROS1 (clone D4D6; Cell Signaling Technology, Beverly, MA, USA). Hematoxylin and eosin (H&E) staining was also performed.

Mutation search. Genomic DNA was extracted from the lung tissue samples containing ROS1 fusion transcripts using a DNeasy kit (Qiagen) and was examined for somatic mutations in the DNA sequences of mutation cluster regions (hot spots) in the *KRAS*, *EGFR*, *BRAF* and *PIK3CA* genes and in the entire coding sequence of the *p53* gene. PCR amplification was performed in 20- μ l reaction mixtures containing HotStarTaq DNA Polymerase (Qiagen). The following PCR primers were used: 5'-AAAGGTACTGGTGGAGTATTTG-3' and 5'-GTCCTGCACCAGTAATATGC-3' for *KRAS* (exon 2); 5'-AATCCAGACTGTGTTTCTCC-3' and 5'-ATATTATATC ATGGCATTAGC-3' for *KRAS* (exon 3); 5'-GCAATATCAGCC

Table I. Summary of the clinicopathological profiles of the patients.

Characteristic	n
No. of patients	114
Age, years (mean \pm SD)	68.5 \pm 6.0
Gender, n (%)	
Male	87 (76.3)
Female	27 (23.7)
Smoking, n (%)	
Current smokers	49 (43.0)
Ex-smokers	37 (32.5)
Non-smokers	28 (24.5)
Histology, n (%)	
Adenocarcinoma	69 (60.5)
Squamous cell carcinoma	39 (34.2)
Adenosquamous cell carcinoma	4 (3.5)
Others	2 (1.8)
Stage, n (%)	
I	54 (47.4)
II	33 (28.9)
III	27 (23.7)
IV	0 (0.0)

SD, standard deviation.

TTAGGTGCGGTC-3' and 5'-CATAGAAAGTGAACATTTA GGATGTG-3' for *EGFR* (exon 19); 5'-CTAACGTTCCGACG CATAAGTCC-3' and 5'-GCTGCGAGCTCACCCAGAAT GTCTGG-3' for *EGFR* (exon 21); 5'-AATTTTTCTTAAAG GGGATCTCTTCC-3' and 5'-GCGAACAGTGAATATTT CCTTTG-3' for *BRAF* (exon 11); 5'-ACCTAAACTCTTCAT AATGCTTGCTC-3' and 5'-CTTCAATGACTTTCTAGTAA CTCAGCAG-3' for *BRAF* (exon 15); 5'-TTAGATTGGTT CTTTCTGTCTCTG-3' and 5'-TCCAATAGGTATGGTAA AAACATGC-3' for *PIK3CA* (exon 9); 5'-GTGACATT TGAGCAAAGACCTG-3' and 5'-CTGTTTCATGGATTGT GCAATTC-3' for *PIK3CA* (exon 20); 5'-TTGGAAGTG TCTCATGCTGG-3' and 5'-AAGAGCAGTCAGAGGACC AGG-3' for *p53* (exons 2 and 3); 5'-ACCTGGTCCTCT GACTGCTC-3' and 5'-TTGAAGTCTCATGGAAGCCAG-3' for *p53* (exon 4); 5'-TTGTGCCCTGACTTTCAACTC-3' and 5'-ACCAGCCCTGTCGTCTCTC-3' for *p53* (exon 5); 5'-TCAGATAGCGATGGTGAGCAG-3' and 5'-GGAGGT CAAATAAGCAGCAGG-3' for *p53* (exon 6); 5'-CTCATC TTGGGCCTGTGTTATC-3' and 5'-GAAGAAATCGGTA AGAGGTGGG-3' for *p53* (exon 7); 5'-CTGCCTCTTGCTT CTCTTTTCC-3' and 5'-ACTTTTCCACTTGATAAGAGGT CCC-3' for the *p53* (exons 8 and 9); 5'-ATACTTACTTCT CCCCTCCTCTG-3' and 5'-GGATGAGAATGGAATCCT ATGG-3' for *p53* (exon 10); and 5'-TGATGTCATCTC TCCTCCCTG-3' and 5'-TTGCAAGCAAGGGTTCAAAG-3' for *p53* (exon 11). Sequencing was performed as described above.

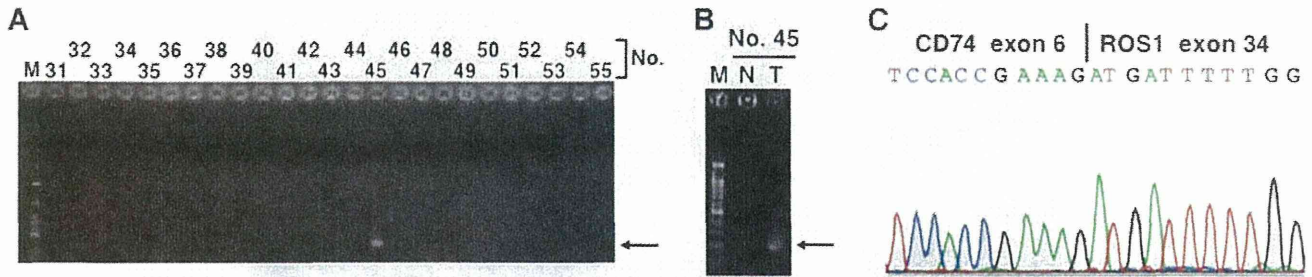

Figure 1. Detection of CD74-ROS1 fusion transcripts in a non-small cell lung carcinoma (NSCLC). (A) cDNA derived from cancerous tissue of NSCLC was searched for fusion transcripts using RT-polymerase chain reaction (PCR) and subsequent agarose gel electrophoresis. A specific band was detected in case no. 45 using RT-PCR with a set of primers for the sequence at CD74 and at ROS1. (B) RT-PCR analysis of cDNA derived from N and T in case no. 45 for the detection of CD74-ROS1 fusion transcripts. The arrow indicates the PCR product. (C) Sequencing analysis of the CD74-ROS1 fusion transcripts. A sequencing electropherogram showed the fusion occurred between exon 6 of CD74 and exon 34 of ROS1. M, size marker; N, non-cancerous tissue; T, cancerous tissue.

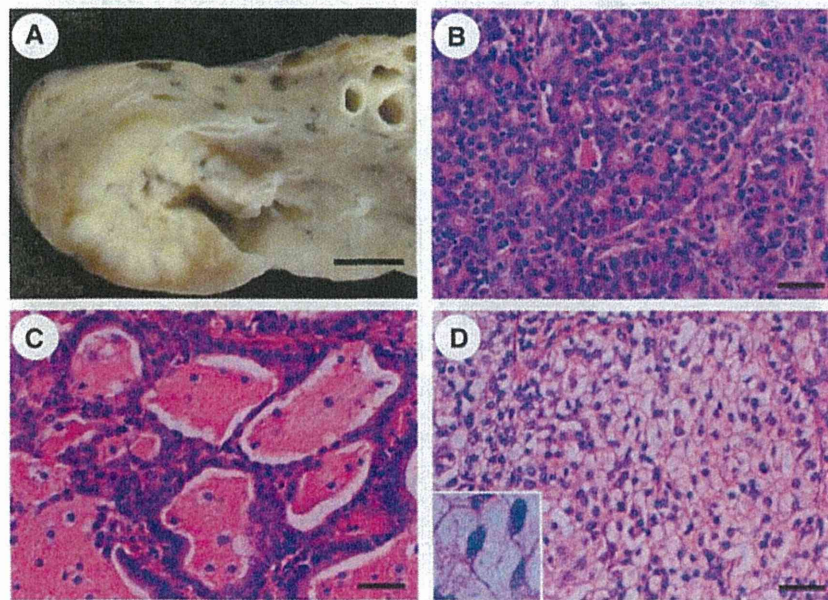

Figure 2. Pathohistological examination of non-small cell lung carcinoma (NSCLC) containing the CD74-ROS1 fusion transcript. (A) Macroscopic image of the lung carcinoma in case no. 45. A well-delineated, white, solid mass was seen in the lung parenchyma. (B) An acinar pattern was predominantly observed in this adenocarcinoma. (C) A cribriform structure associated with abundant extracellular mucus (mucinous cribriform pattern) was observed in a portion of the carcinoma. (D) A solid growth pattern containing signet-ring cells (solid signet-ring cell pattern) was observed in a portion of the carcinoma. The inset shows a magnified image of the signet-ring cells. (B-D) Hematoxylin and eosin stain. Scale bar, (A) 1 cm and (B-D) 50 μ m.

Detection of ALK gene fusion transcripts using RT-PCR. PCR was performed in 20- μ l reaction mixtures containing HotStarTaq DNA Polymerase (Qiagen) under the following conditions: 30 sec at 94°C, 30 sec at 61°C and 70 sec at 72°C for 45 cycles. A total of five different PCR-primer pairs for EML4-ALK and three PCR-primer pairs for KIF5B-ALK were used for the RT-PCR. The forward PCR primers were: 5'-CAAGATGGACGGTTTCGCCGGCAGTCTCG-3' for the sequence at exon 1 of EML4; 5'-ACAAATTCGAGCATC ACCTTCTCC-3' for the sequence at exon 4 of EML4; 5'-GTG CAGTGTTTAGCATTCTTGGGG-3' for the sequence at exon 13 of EML4; 5'-CTGTGGGATCATGATCTGAATC CTG-3' for the sequence at exon 14 of EML4; 5'-CTTCCT GGCTGTAGG ATCTCATGAC-3' for the sequence at exon 19 of EML4; 5'-CACTATTGTAATTTGCTGCTCTCCATC ATC-3' for the sequence at exon 10 of KIF5B; 5'-AATCTG

TCGATGCCCTCAGTGAAG-3' for the sequence at exon 17 of KIF5B; and 5'-TGATCGCAAACGCTATCAGCAAG-3' for the sequence at exon 24 of KIF5B. The reverse PCR primer used was the same, i.e., 5'-GAGGTCTTGCCAGCAAAG CAGTAG-3' for the sequence at exon 20 of ALK.

Results

In the present study, 114 NSCLCs were examined for SLC34A2-ROS1, EZR-ROS1, CD74-ROS1 and KIF5B-RET fusion transcripts using RT-PCR and subsequent sequencing analyses. Although the expression of SLC34A2-ROS1, EZR-ROS1 and KIF5B-RET fusion transcripts was not detected in any of the carcinomas, CD74-ROS1 fusion transcripts were detected in one (0.9%) NSCLC (Fig. 1). The CD74-ROS1 fusion transcripts were expressed in the

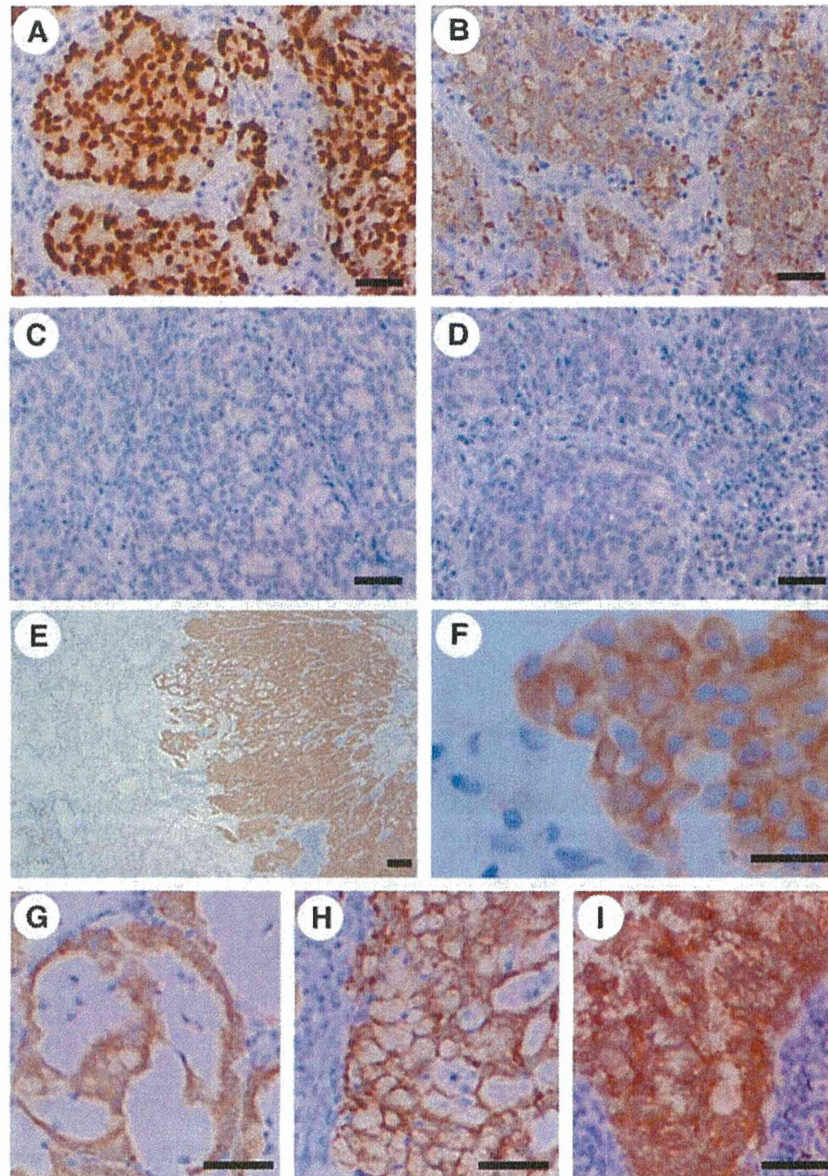

Figure 3. Immunohistochemical analysis of non-small cell lung carcinoma containing the CD74-ROS1 fusion transcript. The adenocarcinoma was immunohistochemically positive for (A) TTF-1 and (B) napsin A. The adenocarcinoma was immunohistochemically negative for (C) p63 and (D) chromogranin A. (E and F) The cancer-specific expression of ROS1 protein was detected. ROS1 protein was overexpressed specifically in the cytoplasm of the cancerous cells. Increased ROS1 expression in the (G) mucinous cribriform pattern and (H) solid signet-ring cell pattern of the adenocarcinoma. (I) Increased ROS1 expression in an adenocarcinoma that has metastasized to the mediastinal lymph node. Scale bar, (A-D and G-I) 50 μ m, (E) 200 μ m and (F) 20 μ m.

cancerous tissues but not in the non-cancerous tissues in the NSCLC case (case no. 45) (Fig. 1B). Sequencing of the RT-PCR product revealed that the fusion was between exon 6 of CD74 and exon 34 of ROS1 (Fig. 1C). The fusion was in-frame and allowed the transmembrane domain and the kinase domain of ROS1 to be retained. Case no. 45 was a 71-year-old woman who was a never-smoker. The NSCLC in this case was well-delineated and 3.0 cm in diameter (Fig. 2A). The histological classification was adenocarcinoma with a predominantly acinar pattern (Fig. 2B); a cribriform structure associated with abundant extracellular mucus (mucinous cribriform pattern) (Fig. 2C) and a solid growth pattern containing signet-ring cells (solid signet-ring cell pattern) (Fig. 2D) were partly observed. An immunohistochemical study revealed that

the adenocarcinoma was positive for TTF-1 and napsin A, but negative for CK14, p63, CD56, chromogranin A and synaptophysin (Fig. 3A-D), indicating that immunophenotype of the carcinoma was compatible with adenocarcinoma without neuroendocrine features. Furthermore, the cancer-specific overexpression of the ROS1 protein was detected using an immunohistochemical analysis (Fig. 3E-I), in agreement with the cancer-specific expression of the ROS1 fusion mRNA transcript (Fig. 1B). An increased ROS1 protein signal was detected diffusely in the adenocarcinoma, including the mucinous cribriform pattern, and solid signet-ring cell pattern and the ROS1 protein was localized in the cytoplasm of the carcinoma cells (Fig. 3E-H). ROS1 protein was also highly expressed in the adenocarcinoma metastases to the lymph

node (Fig. 3I). Additionally, after the surgical treatment, a brain metastasis of the adenocarcinoma was observed in the patient. The above findings suggest that CD74-ROS1 fusion transcripts are expressed in a subset of NSCLCs.

We next examined whether the NSCLC case containing the CD74-ROS1 fusion transcripts also contained previously reported driver mutations. Mutation cluster regions for *KRAS*, *EGFR*, *BRAF* and *PIK3CA* (18-20) were searched for somatic mutations and the expression of EML4-ALK and KIF5B-ALK fusion transcripts (1-5) was examined; however, no somatic mutations in exons 2 and 3 of *KRAS*, exons 19 and 21 of *EGFR*, exons 11 and 15 of *BRAF*, or exons 9 and 20 of *PIK3CA* and no expression of EML4-ALK or KIF5B-ALK fusion transcripts were detected. We also performed a mutational analysis of the entire coding region of *p53* of the carcinoma that contained CD74-ROS1 fusion transcripts. The case was found to be heterozygous for the Arg and Pro alleles of the *p53* p.Arg72Pro genetic polymorphism, which is associated with a functional difference (21); however, no somatic *p53* mutations were detected.

Discussion

In the present study, the expression of CD74-ROS1 fusion transcripts was found in one (0.9%) of the 114 NSCLCs that were examined, but the expression of SLC34A2-ROS1, EZR-ROS1, or KIF5B-RET fusion transcripts was not detected in any of the NSCLCs. The detected fusion occurred between exon 6 of CD74 and exon 34 of ROS1 and was observed in a non-smoker female. Histologically, the carcinoma was an adenocarcinoma with a predominant acinar pattern; a mucinous cribriform pattern and a solid signet-ring cell pattern were also observed in a portion of the adenocarcinoma. ROS1 protein was over-expressed in a cancer-specific manner at both the primary site and the lymph node metastases. No somatic mutations were detected in the mutation cluster regions of the *KRAS*, *EGFR*, *BRAF* and *PIK3CA* genes and the entire coding region of *p53* in the carcinoma, and the expression of EML4- and KIF5B-ALK fusions was also not detected. These results suggest that CD74-ROS1 fusion contributes to the carcinogenesis of this NSCLC case as a driver mutation.

To date, ROS1 fusion transcripts have been detected in 0.7-1.9% of NSCLC patients (Chinese, Japanese, white and Caucasian populations) (5,9,10,12,14,15,17). The analytical methods used in the above-mentioned reports varied and RT-PCR, fluorescence *in situ* hybridization and immunohistochemical analyses have been used to search for NSCLCs containing ROS1 fusion products (5,9,10,12,14,15,17). Considering our results (0.9% of Japanese NSCLC patients) and the results of the above-mentioned previous papers, racial differences in the frequency of ROS1 fusion-positive NSCLC are thought to be minimal, although distinct analytical methods were used in the various reports. Approximately 1.6 million new lung cancers are diagnosed each year worldwide (22); if NSCLC comprises 90% of these cancers, 1.45 million new cases of NSCLC are diagnosed every year. Since the prevalence of ROS1 fusion is ~1% of all NSCLCs, ~14,500 new patients have ROS1 fusion-positive NSCLC. Recently, ROS1 inhibition was shown to lead to the suppression of the proliferation of cells containing ROS1 fusion *in vitro* (12,14);

furthermore, crizotinib, a small molecule inhibitor against ROS1 kinase in addition to ALK kinase, was shown to exhibit antitumor properties in a patient with NSCLC containing an ROS1 fusion (12,14). Thus, patients with ROS1 fusion-positive NSCLC may comprise a novel subclass that could benefit clinically from ROS1 inhibition.

In our CD74-ROS1 fusion-positive case, no other oncogenic driver mutations were detected. Oncogenic driver mutations are responsible for the initiation and progression of NSCLCs, and they differ from passenger mutations in that they are also found within the cancer genomes but exist as a by-product of cancer cell development (10,13,18,19). In general, oncogenic driver mutations are mutually exclusive (10). ROS1 fusion-positive cases reported in two previous studies (4,17) were negative for alterations in the *ALK*, *RET*, *EGFR* and *KRAS* genes. Thus, our results for the driver mutation search are compatible with the results of these previous reports, suggesting that ROS1 fusion is mutually exclusive with other oncogenic driver mutations in NSCLC.

A mucinous cribriform pattern and a solid signet-ring cell pattern were observed in a portion of the adenocarcinoma in the present case. Yoshida *et al* (17) recently reported that one-third of ROS1 fusion-positive NSCLCs contain a mucinous cribriform pattern and one-third contain a solid signet-ring cell pattern. Of note, both patterns are frequently observed in ALK-rearranged NSCLC (4,23,24). Thus, both a mucinous cribriform pattern and a solid signet-ring cell pattern may be common pathohistological characteristics of ROS1 and ALK fusion-positive NSCLCs. We also showed that the ROS1 protein was highly expressed in both histological patterns in our case, and an increased ROS1 protein expression in both components has not previously been demonstrated, suggesting a novel finding of the present study. These results indicate that ROS1 is involved in the morphogenesis of the patterns.

EGFR mutations and EML4-ALK fusions are preferentially associated with NSCLC in non-smokers (4,18,19). Our CD74-ROS1 fusion-positive case was a never-smoker. In three previous reports, ROS1 fusion was frequently found in the NSCLCs of never-smokers (4,12,17); however, this characteristic was not detected in another report (14). The accumulation of ROS1 fusion-positive cases with information on the smoking history is required to better understand the role of ROS1 fusion in NSCLCs.

In conclusion, our CD74-ROS1 fusion-positive NSCLC in conjunction with previously detected ROS1 fusion-positive NSCLCs suggested that ROS1 fusion is involved in the carcinogenesis of a subset of NSCLCs and may significantly aid in elucidating the characteristics of ROS1 fusion-positive NSCLC in the future.

Acknowledgements

The authors acknowledge Ms. S. Izumo (Hamamatsu University School of Medicine) for her technical assistance. The present study was supported in part by a Grant-in-Aid from the Ministry of Health, Labour and Welfare (21-1), a Grant-in-Aid from the Japan Society for the Promotion of Science (22590356), a Grant-in-Aid from the Ministry of Education, Culture, Sports, Science and Technology (221S0001) and the Smoking Research Foundation.

References

- Soda M, Choi YL, Enomoto M, Takada S, Yamashita Y, Ishikawa S, Fujiwara S, Watanabe H, Kurashina K, Hatanaka H, Bando M, Ohno S, Ishikawa Y, Aburatani H, Niki T, Sohara Y, Sugiyama Y and Mano H: Identification of the transforming EML4-ALK fusion gene in non-small-cell lung cancer. *Nature* 448: 561-566, 2007.
- Shinmura K, Kageyama S, Tao H, Bunai T, Suzuki M, Kamo T, Takamochi K, Suzuki K, Tanahashi M, Niwa H, Ogawa H and Sugimura H: EML4-ALK fusion transcripts, but no NPM-, TPM3-, CLTC-, ATIC-, or TFG-ALK fusion transcripts, in non-small cell lung carcinomas. *Lung Cancer* 61: 163-169, 2008.
- Shinmura K, Kageyama S, Igarashi H, Kamo T, Mochizuki T, Suzuki K, Tanahashi M, Niwa H, Ogawa H and Sugimura H: EML4-ALK fusion transcripts in immunohistochemically ALK-positive non-small cell lung carcinomas. *Exp Ther Med* 1: 271-275, 2010.
- Takeuchi K, Soda M, Togashi Y, Suzuki R, Sakata S, Hatano S, Asaka R, Hamanaka W, Ninomiya H, Uehara H, Lim Choi Y, Satoh Y, Okumura S, Nakagawa K, Mano H and Ishikawa Y: RET, ROS1 and ALK fusions in lung cancer. *Nat Med* 18: 378-381, 2012.
- Lipson D, Capelletti M, Yelensky R, Otto G, Parker A, Jarosz M, Curran JA, Balasubramanian S, Bloom T, Brennan KW, Donahue A, Downing SR, Frampton GM, Garcia L, Juhn F, Mitchell KC, White E, White J, Zwirko Z, Peretz T, Nechushtan H, Soussan-Gutman L, Kim J, Sasaki H, Kim HR, Park SI, Ercan D, Sheehan CE, Ross JS, Cronin MT, Janne PA and Stephens PJ: Identification of new ALK and RET gene fusions from colorectal and lung cancer biopsies. *Nat Med* 18: 382-384, 2012.
- Casaluce F, Sgambato A, Maione P, Rossi A, Ferrara C, Napolitano A, Palazzolo G, Ciardiello F and Gridelli C: ALK inhibitors: a new targeted therapy in the treatment of advanced NSCLC. *Target Oncol* 8: 55-67, 2013.
- Shaw AT and Solomon B: Targeting anaplastic lymphoma kinase in lung cancer. *Clin Cancer Res* 17: 2081-2086, 2011.
- O'Bryant CL, Wenger SD, Kim M and Thompson LA: Crizotinib: a new treatment option for ALK-positive non-small cell lung cancer. *Ann Pharmacother* 47: 189-197, 2013.
- Rikova K, Guo A, Zeng Q, Possemato A, Yu J, Haack H, Nardone J, Lee K, Reeves C, Li Y, Hu Y, Tan Z, Stokes M, Sullivan L, Mitchell J, Wetzel R, Macneill J, Ren JM, Yuan J, Bakalarski CE, Villen J, Kornhauser JM, Smith B, Li D, Zhou X, Gygi SP, Gu TL, Polakiewicz RD, Rush J and Comb MJ: Global survey of phosphotyrosine signaling identifies oncogenic kinases in lung cancer. *Cell* 131: 1190-1203, 2007.
- Li C, Fang R, Sun Y, Han X, Li F, Gao B, Iafrate AJ, Liu XY, Pao W, Chen H and Ji H: Spectrum of oncogenic driver mutations in lung adenocarcinomas from East Asian never smokers. *PLoS One* 6: e28204, 2011.
- Kohno T, Ichikawa H, Totoki Y, Yasuda K, Hiramoto M, Nammo T, Sakamoto H, Tsuta K, Furuta K, Shimada Y, Iwakawa R, Ogiwara H, Oike T, Enari M, Schetter AJ, Okayama H, Haugen A, Skaug V, Chiku S, Yamanaka I, Arai Y, Watanabe S, Sekine I, Ogawa S, Harris CC, Tsuda H, Yoshida T, Yokota J and Shibata T: KIF5B-RET fusions in lung adenocarcinoma. *Nat Med* 18: 375-377, 2012.
- Bergethon K, Shaw AT, Ou SH, Katayama R, Lovly CM, McDonald NT, Massion PP, Siwak-Tapp C, Gonzalez A, Fang R, Mark EJ, Batten JM, Chen H, Wilner KD, Kwak EL, Clark JW, Carbone DP, Ji H, Engelman JA, Mino-Kenudson M, Pao W and Iafrate AJ: ROS1 rearrangements define a unique molecular class of lung cancers. *J Clin Oncol* 30: 863-870, 2012.
- Seo JS, Ju YS, Lee WC, Shin JY, Lee JK, Bleazard T, Lee J, Jung YJ, Kim JO, Shin JY, Yu SB, Kim J, Lee ER, Kang CH, Park IK, Rhee H, Lee SH, Kim JI, Kang JH and Kim YT: The transcriptional landscape and mutational profile of lung adenocarcinoma. *Genome Res* 22: 2109-2119, 2012.
- Davies KD, Le AT, Theodoro MF, Skokan MC, Aisner DL, Berge EM, Terracciano LM, Cappuzzo F, Incarbone M, Roncalli M, Alloisio M, Santoro A, Camidge DR, Varella-Garcia M and Doebele RC: Identifying and targeting ROS1 gene fusions in non-small cell lung cancer. *Clin Cancer Res* 18: 4570-4579, 2012.
- Rimkunas VM, Crosby KE, Li D, Hu Y, Kelly ME, Gu TL, Mack JS, Silver MR, Zhou X and Haack H: Analysis of receptor tyrosine kinase ROS1-positive tumors in non-small cell lung cancer: identification of a FIG-ROS1 fusion. *Clin Cancer Res* 18: 4449-4457, 2012.
- Yokota K, Sasaki H, Okuda K, Shimizu S, Shitara M, Hikosaka Y, Moriyama S, Yano M and Fujii Y: KIF5B/RET fusion gene in surgically-treated adenocarcinoma of the lung. *Oncol Rep* 28: 1187-1192, 2012.
- Yoshida A, Kohno T, Tsuta K, Wakai S, Arai Y, Shimada Y, Asamura H, Furuta K, Shibata T and Tsuda H: ROS1-rearranged lung cancer: a clinicopathologic and molecular study of 15 surgical cases. *Am J Surg Pathol* 37: 554-562, 2013.
- Schmid K, Oehl N, Wrba F, Pirker R, Pirker C and Filipits M: EGFR/KRAS/BRAF mutations in primary lung adenocarcinomas and corresponding locoregional lymph node metastases. *Clin Cancer Res* 15: 4554-4560, 2009.
- Pao W and Girard N: New driver mutations in non-small-cell lung cancer. *Lancet Oncol* 12: 175-180, 2011.
- Ulivi P, Romagnoli M, Chiadini E, Casoni GL, Capelli L, Gurioti C, Zoli W, Saragoni L, Dubini A, Tesi A, Amadori D and Poletti V: Assessment of EGFR and K-ras mutations in fixed and fresh specimens from transesophageal ultrasound-guided fine needle aspiration in non-small cell lung cancer patients. *Int J Oncol* 41: 147-152, 2012.
- Thomas M, Kalita A, Labrecque S, Pim D, Banks L and Matlashewski G: Two polymorphic variants of wild-type p53 differ biochemically and biologically. *Mol Cell Biol* 19: 1092-1100, 1999.
- Jemal A, Bray F, Center MM, Ferlay J, Ward E and Forman D: Global cancer statistics. *CA Cancer J Clin* 61: 69-90, 2011.
- Rodig SJ, Mino-Kenudson M, Dacic S, Yeap BY, Shaw A, Barletta JA, Stubbs H, Law K, Lindeman N, Mark E, Janne PA, Lynch T, Johnson BE, Iafrate AJ and Chirieac LR: Unique clinicopathologic features characterize ALK-rearranged lung adenocarcinoma in the western population. *Clin Cancer Res* 15: 5216-5223, 2009.
- Jokoji R, Yamasaki T, Minami S, Komuta K, Sakamaki Y, Takeuchi K and Tsujimoto M: Combination of morphological feature analysis and immunohistochemistry is useful for screening of EML4-ALK-positive lung adenocarcinoma. *J Clin Pathol* 63: 1066-1070, 2010.