図5,DHPNおよびNNK誘発ラット肺における候補マーカーの検討



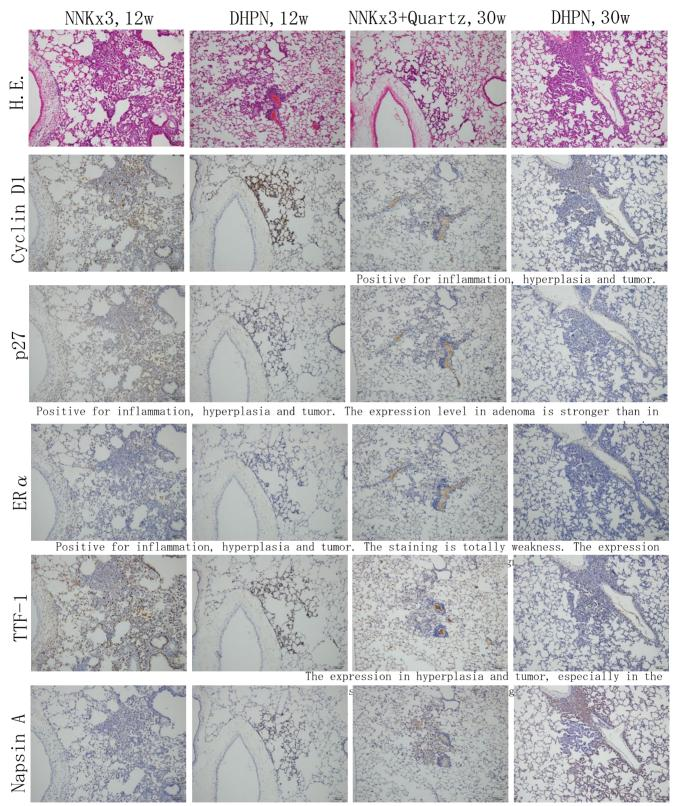

In the inflammation, positive for macrophages in the alveoli is observed but less for the walls of the alveoli. The expression is decreasing with malignant potential in tumor.

図6、微粒子気管内投与ラット肺(炎症性変化)におけるNapsin Aの検討

