

Sarcoidosis is known to be complicated by a variety of immunological diseases including malignant lymphoma, autoimmune diseases and multiple myeloma, and scleroedema is associated with infections, paraproteinaemia and multiple myeloma. Some previous studies have shown an increase in amounts of pro $\alpha$ 1(I) collagen mRNA in both sarcoidosis and scleroedema lesions.<sup>5</sup> Some common factors in the pathogenesis of two diseases might therefore be involved in this patient.

**D. Inokuma, D. Sawamura,\* A. Shibaki, R. Abe and H. Shimizu**

*Department of Dermatology, Hokkaido University Graduate School of Medicine, North 15 West 7, Kita-ku, Sapporo, 060-8638, Japan; and \*Department of Dermatology, Hirosaki University Graduate School of Medicine, Hirosaki City, Japan*

*E-mail: inokuma@med.hokudai.ac.jp*

*Conflict of interest: none declared.*

*Accepted for publication 7 January 2009*

## References

- 1 Young RJ III, Gilson RT, Yanase D *et al.* Cutaneous sarcoidosis. *Int J Dermatol* 2001; **40**: 249–53.
- 2 Farrell AM, Branfoot AC, Moss J *et al.* Scleredema diabeticorum of Buschke confined to the thighs. *Br J Dermatol* 1996; **134**: 1113–15.
- 3 Basarab T, Burrows NP, Munn SE *et al.* Systemic involvement in scleredema of Buschke associated with IgG-kappa paraproteinaemia. *Br J Dermatol* 1997; **136**: 939–42.
- 4 Ratip S, Akin H, Ozdemirli M *et al.* Scleredema of Buschke associated with Waldenstrom's macroglobulinaemia. *Br J Dermatol* 2000; **143**: 450–2.
- 5 Tasanen PO. Demonstration of increased levels of type I collagen mRNA using quantitative polymerase chain reaction in fibrotic and granulomatous skin diseases. *Br J Dermatol* 1998; **139**: 23–6.

Table 2 Confounding factors in skin sensitivity testing

Menstrual cycle <sup>4</sup>
Concentration of test substance <sup>4,6,10</sup>
Dose of test substance <sup>6,10</sup>
Batch volume <sup>6</sup>
Purity of test substance <sup>6,10</sup>
Test substance vehicle <sup>6</sup>
Length of exposure <sup>6</sup>
Time of occlusion <sup>6</sup>
Release of test substance from chamber <sup>6</sup>
Enhancement of penetration <sup>6</sup>
Method of evaluation <sup>4-7</sup>
Time of evaluation after exposure <sup>2,4,6,7</sup>
Humidity <sup>6,10</sup>
Water vapour gradient <sup>6</sup>
Impairment of skin barrier <sup>6</sup>
Anatomical site <sup>6</sup>
Intrinsic level of skin sensitivity <sup>6</sup>
Booster effect <sup>8</sup>
Individual variation <sup>8,10</sup>
Skin temperature <sup>6</sup>
Ultraviolet exposure <sup>6</sup>
Age <sup>6</sup>
Sex <sup>6</sup>
Race <sup>6</sup>
Circadian rhythms <sup>10</sup>
Concomitant medications <sup>10</sup>

effect of reproductive hormones on skin disorders have been somewhat hampered, however, by the fact that individual patient sensitivity varies widely and by a body of research that has employed diverse research parameters, such as dosage, testing sites, concentration, vehicle of irritant delivery, and method of assessment. Further research, with strict attention to standardizing experimental parameters and limiting compounding factors, will help to elucidate the biochemical basis for the observed effects of progesterone and oestrogen levels on skin health. Dermatologists should be aware that the menstrual cycle can affect the sensitivity of women to primary irritants and can affect their allergic response.

Feminine Clinical Sciences,  
The Procter and Gamble Company,  
Winton Hill Business Centre,  
6110 Centre Hill Road, PO Box 136,  
Cincinnati, OH 45224, U.S.A.

\*San Gallicano Dermatological Institute,  
Rome, Italy

†Department of Dermatology,  
School of Medicine, University of California,  
San Francisco, CA, U.S.A.  
E-mail: farage.m@pg.com

M.A. FARAGE  
E. BERARDESCA\*  
H.I. MAIBACH†

## References

- 1 Itsekson A, Lazarov A, Cordoba M et al. Premenstrual syndrome and associated skin diseases related to hypersensitivity to female sex hormones. *J Reprod Med* 2004; **49**:195–9.
- 2 Kirmaz C, Yuksel H, Mete N et al. Is the menstrual cycle affecting the skin prick test reactivity? *Asian Pac J Allergy Immunol* 2004; **22**:197–203.
- 3 Agarwal S, Shukla HS, Verma M et al. Investigation of lymphocyte subpopulations and hypersensitivity skin tests during the menstrual cycle and pregnancy. *Ann Chir Gynaecol* 1982; **71**:117–21.
- 4 Bonamonte D, Foti C, Antelmi AR et al. Nickel contact allergy and menstrual cycle. *Contact Dermatitis* 2005; **52**:309–13.
- 5 Kiriya K, Sugiura H, Uehara M. Premenstrual deterioration of skin symptoms in female patients with atopic dermatitis. *Dermatology* 2003; **206**:110–12.
- 6 Agner T. Noninvasive measuring methods for the investigation of irritant patch test reactions. a study of patients with hand eczema, atopic dermatitis and controls. *Acta Derm Venereol (Stockh)* 1992; **173** (Suppl.):1–26.
- 7 Tamer E, Ikizoglu G, Toy GG et al. Comparison of nickel patch test reactivity in phases of the menstrual cycle. *Int J Dermatol* 2003; **42**:455–8.
- 8 Rohold AE, Halkier-Sørensen L, Andersen KE et al. Nickel patch test reactivity and the menstrual cycle. *Acta Derm Venereol (Stockh)* 1994; **74**:383–5.
- 9 Kemmett D, Tidman MJ. The influence of the menstrual cycle and pregnancy on atopic dermatitis. *Br J Dermatol* 1991; **125**:59–61.
- 10 Hindsén M, Bruze M, Christensen OB. Individual variation in nickel patch test reactivity. *Am J Contact Dermat* 1999; **10**:62–7.
- 11 Drexler B, Landthaler M, Hohenleutner S. The menstrual cycle and the skin. In: *The Vulva: Anatomy, Physiology, and Pathology* (Farage M, Maibach H, eds). New York: Informa Healthcare, 2006; 167–79.

Key words: allergic response, atopic dermatitis, menstruation, oestrogen, progesterone, skin testing

Conflicts of interest: none declared.

## Autoantibodies against type XVII collagen C-terminal domain in a patient with bullous pemphigoid associated with psoriasis vulgaris

DOI: 10.1111/j.1365-2133.2008.08961.x

SIR, Bullous pemphigoid (BP) has been reported to develop occasionally in patients with psoriasis vulgaris.<sup>1,2</sup> BP with psoriasis vulgaris is typically associated with autoantibodies against type XVII collagen (Col17) with the main antigenic site occurring within the noncollagenous 16a (NC16a) domain.<sup>2</sup> We report the first patient with BP associated with psoriasis vulgaris whose autoantibodies targeted the C-terminal domain of Col17. In addition, our patient also exhibited gastric carcinoma, similar to other patients with BP in whom internal malignancies have been reported.

A 64-year-old Japanese man with 6-year history of psoriasis vulgaris presented with an extensive eruption that had started 3 days previously with numerous pruritic, tense bullae on a background of psoriatic plaques over his entire body (Fig. 1a). Palmoplantar bullous lesions were also severe (Fig. 1b) and there were erosions on his lips (Fig. 1c) but not on the genital area nor on the oral mucosa. He had never received psoralen + ultraviolet (UV) A (PUVA) or narrowband UVB therapy.

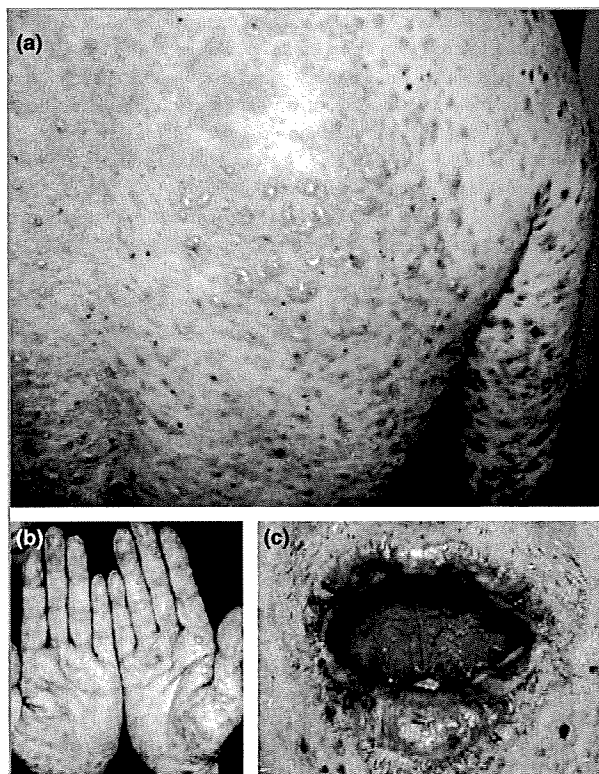

Fig 1. Clinical features. (a) Tense bullae and psoriatic plaques on the back. (b) Bullae and oedematous erythema on the palms. (c) Erosion on the lips.

Skin biopsies were taken from two psoriatic plaques, one with and one without a blister. Histopathology of the first biopsy showed subepidermal blistering with an abundant infiltrate mainly of neutrophils and lymphocytes, and a small number of eosinophils. Parakeratosis and regular acanthosis were also seen around the roof of the blister (Fig. 2a). Histology of the typical psoriatic plaque without a blister demonstrated psoriatic-like regular acanthosis, parakeratosis, a subepidermal neutrophilic abscess and limited eosinophilic infiltration in the dermis (Fig. 2b).

Direct immunofluorescence (IF) from the specimen around the blister revealed linear C3 and IgG deposits along the basement membrane zone but no IgA or IgM deposits (Fig. 3a). Indirect IF (IIF), using normal human skin as substrate, demonstrated a high titre of circulating IgG autoantibodies against the dermal-epidermal junction ( $> 1 : 160$ ). IIF on  $1 \text{ mol L}^{-1}$  NaCl-split skin revealed linear IgG deposition on both epidermal and dermal sides of the split ( $> 1 : 40$ ) (Fig. 3b). Using an enzyme-linked immunosorbent assay (ELISA) to measure IgG against the NC16a domain of Col17, the index value was low at 12 IU (normal  $< 9$ ). Immunoblot assays revealed that the patient sera reacted with the recombinant C-terminal domain of Col17<sup>3</sup> and with BP230 using human epidermal extracts (Fig. 3c). Autoantibodies against the 290-kDa epidermolysis bullosa acquisita (EBA) antigen, anti-p200 pemphigoid antigen, laminin 332 chains and recombinant Col17 NC16a domain were not detected by immunoblot.

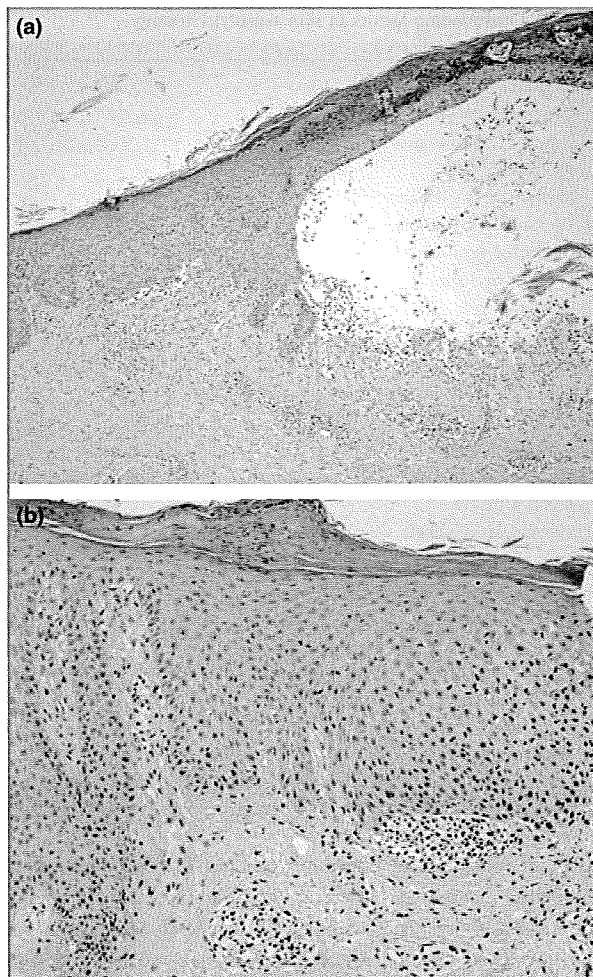

Fig 2. (a) Subepidermal blister with an abundant infiltrate of neutrophils and lymphocytes in a specimen from a bulla on the psoriatic plaque. (b) Subepidermal neutrophilic abscess with neutrophils in a specimen from a psoriatic plaque without bullae (haematoxylin and eosin).

The patient also had the complication of gastric cancer discovered through gastric fibrescope examination. Biopsy revealed a carcinoma *in situ*. Computed tomography did not show any metastases of this gastric cancer. We diagnosed our patient as having BP with antibodies positive for the anti-Col17 C-terminal domain, associated with psoriasis vulgaris and gastric carcinoma. Administration of oral prednisolone 35 mg daily ( $0.5 \text{ mg kg}^{-1}$  daily) improved skin and oral involvement and he remained well controlled with prednisolone 10 mg daily. The gastric carcinoma *in situ* was removed endoscopically.

It is widely thought that BP is a subepidermal autoimmune blistering disease with autoantibodies against Col17 involving the skin and mucosa. BP is particularly associated with autoantibodies to Col17, with the major antigenic site being within the extracellular NC16a domain. ELISA using NC16a recombinant protein fragments is a valuable tool for the definite diagnosis of BP and for repeated, consistent monitoring of disease activity. Recent studies, however, have demonstrated

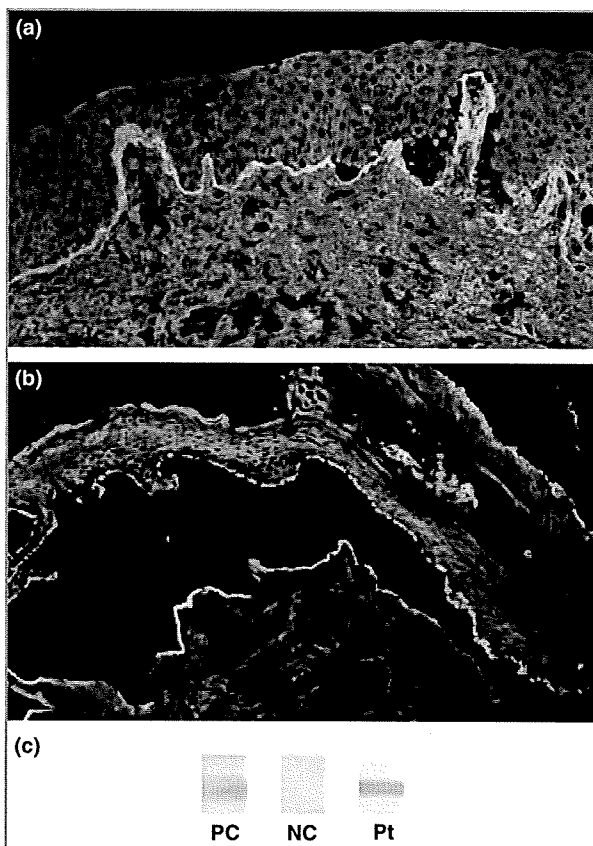

Fig 3. (a) Direct immunofluorescence from a specimen around the blister revealed a linear IgG deposition along the basement membrane zone. (b) Indirect immunofluorescence on  $1 \text{ mol L}^{-1}$  NaCl-split skin revealed a linear IgG deposition on both sides of the epidermal and the dermal separation. (c) Immunoblot analysis using Col17 C-terminal recombinant protein. Lane 1, serum from a patient with mucous membrane pemphigoid (PC); lane 2, normal control serum (NC); lane 3, the patient's serum (Pt).

that the reactivity of BP sera is not restricted to the NC16a domain.<sup>4</sup> It has been reported that 9% of BP sera do not react with the NC16a domain in immunoblot analysis. Moreover, in 20 cases of mucous membrane pemphigoid, nine sera recognized the NC16a domain, and three of the 20 sera reacted with epitopes in either the mid-portion or the C-terminus of Col17.<sup>5</sup>

IIF on  $1 \text{ mol L}^{-1}$  NaCl-split skin revealed linear deposition of antibodies to the C-terminal domain of Col17 on only the epidermal side but, in our case, IIF revealed deposition on both epidermal and dermal sides of the split. We performed immunoblot assays of autoantibodies against the 290-kDa EBA antigen, anti-p200 pemphigoid antigen, laminin 332 chains and recombinant Col17 NC16a domain, but all were negative. In a previous report, antibasement membrane zone antibodies reacting to both the dermal and epidermal sides were demonstrated by IIF in 2% of cases of BP, and the C-terminal domain of Col17 is present in the lamina densa under the lamina lucida, so it is possible for antibodies to the C-terminal to react to both epidermal and dermal sides in split-skin IIF.

The combination of psoriasis with autoimmune subepidermal bullous disease, for instance BP,<sup>1,2</sup> linear IgA bullous dermatosis<sup>6,7</sup> or EBA,<sup>8</sup> has been reported. Recently, especially in the Japanese population, several cases of the combination of psoriasis with anti-p200 pemphigoid have been reported.<sup>1,2,9</sup> Autoantibodies to p200 protein were not detected in the present case by immunoblot assay. To the best of our knowledge there have not been any previous reports of patients with BP associated with psoriasis vulgaris whose sera reacted with the C-terminal domain of Col17. There have been several reports on the association between BP and psoriasis vulgaris but the pathogenic significance of this relationship is unknown. There have been no reports which showed the association of other diseases with antibodies to the C-terminal domain, and the causal relationship is also not clear. PUVA or UVB therapy for psoriasis may trigger the development of BP but our patient had not received any PUVA or UVB therapy.<sup>10</sup>

We have described the first case of psoriasis vulgaris with BP autoantibodies against the C-terminal of Col17 protein which was successfully treated. We hope that any future cases may shed more light on the pathomechanisms of this disease.

Department of Dermatology,  
Hokkaido University Graduate School of Medicine,  
N 15 W 7, Kita-ku, Sapporo 060-8638, Japan  
\*Sapporo Railway Hospital, Sapporo, Japan  
†Department of Dermatology,  
Kurume University School of Medicine, Kurume, Japan  
E-mail: inokuma@med.hokudai.ac.jp

D. INOKUMA  
K. KODAMA\*  
K. NATSUGA  
M. KASAI\*  
M. ABE\*  
W. NISHIE  
R. ABE  
T. HASHIMOTO†  
H. SHIMIZU

## References

- Kirtschig G, Chow ET, Venning VA et al. Acquired subepidermal bullous diseases associated with psoriasis: a clinical, immunopathological and immunogenetic study. *Br J Dermatol* 1996; **135**:738–45.
- Yasuda H, Tomita Y, Shibaki A et al. Two cases of subepidermal blistering disease with anti-p200 or 180-kD bullous pemphigoid antigen associated with psoriasis. *Dermatology* 2004; **209**:149–55.
- Nie Z, Hashimoto T. IgA antibodies of cicatricial pemphigoid sera specifically react with C-terminus of BP180. *J Invest Dermatol* 1999; **112**:254–5.
- Calabresi V, Carrozzo M, Cozzani E et al. Oral pemphigoid autoantibodies preferentially target BP180 ectodomain. *Clin Immunol* 2007; **122**:207–13.
- Shinojima Y, Ochiai T, Kawamura A et al. A case of bullous pemphigoid associated with autoantibodies targeting antigenic sites other than the NC16a domain of BP180. *Clin Exp Dermatol* 2005; **30**:503–5.
- Cooke N, Jenkinson H, Wojnarowska F et al. Coexistence of psoriasis and linear IgA disease in a patient with recent herpes zoster infection. *Clin Exp Dermatol* 2005; **30**:643–5.
- Takagi Y, Sawada S, Yamauchi M et al. Coexistence of psoriasis and linear IgA bullous dermatosis. *Br J Dermatol* 2000; **142**:513–16.
- Hoshina D, Sawamura D, Nomura T et al. Epidermolysis bullosa acquisita associated with psoriasis vulgaris. *Clin Exp Dermatol* 2007; **32**:516–18.

9 Yamane N, Sawamura D, Nishie W et al. Anti-p200 pemphigoid in a 17-year-old girl successfully treated with systemic corticosteroid and dapson. *Br J Dermatol* 2007; **156**:1075–8.

10 Perl S, Rappersberger K, Fodinger D et al. Bullous pemphigoid induced by PUVA therapy. *Dermatology* 1996; **193**:245–7.

Key words: bullous pemphigoid, Col17 C-terminal domain, psoriasis vulgaris

Conflicts of interest: none declared.

### Folliculosebaceous cystic hamartoma differentiates toward the infundibulum, sebaceous duct and sebaceous cells: immunohistochemical study of keratins and filaggrin

DOI: 10.1111/j.1365-2133.2008.08964.x

SIR, Folliculosebaceous cystic hamartoma (FSCH) is a rare cutaneous hamartoma with varying proportions of epithelial

components and mesenchymal overgrowth.<sup>1</sup> The epithelial components consist of an infundibular cystic structure to which mature sebaceous lobules are attached via sebaceous ducts. The histogenesis of FSCH remains unclear.

We report a case of FSCH occurring on the nasolabial fold in an elderly Japanese man. To determine the differentiation of FSCH, we performed an immunohistochemical study of keratins<sup>2,3</sup> and filaggrin<sup>4</sup> (filament aggregating protein). To our knowledge, this is the first report of FSCH with an immunohistochemical study of keratins and filaggrin. Since this tumour was first described by Kimura et al. in 1991,<sup>1</sup> about 30 cases have been reported.<sup>5</sup>

A 78-year-old man presented with a 3-year history of a slow-growing, pink-yellow, elastic hard, pedunculated asymptomatic nodule 17 × 13 mm in size on the right side of his nose. Specimens were fixed in neutral formalin, embedded in paraffin and stained with haematoxylin and eosin. Serial sections were used for the immunohistochemical study. We used 10 antikeratin antibodies: 34βB4 [keratin 1 (K1)], LP5K (K7), LP3K (K8), LHP1 (K10), LL022 (K14), LHK15 (K15), LL025

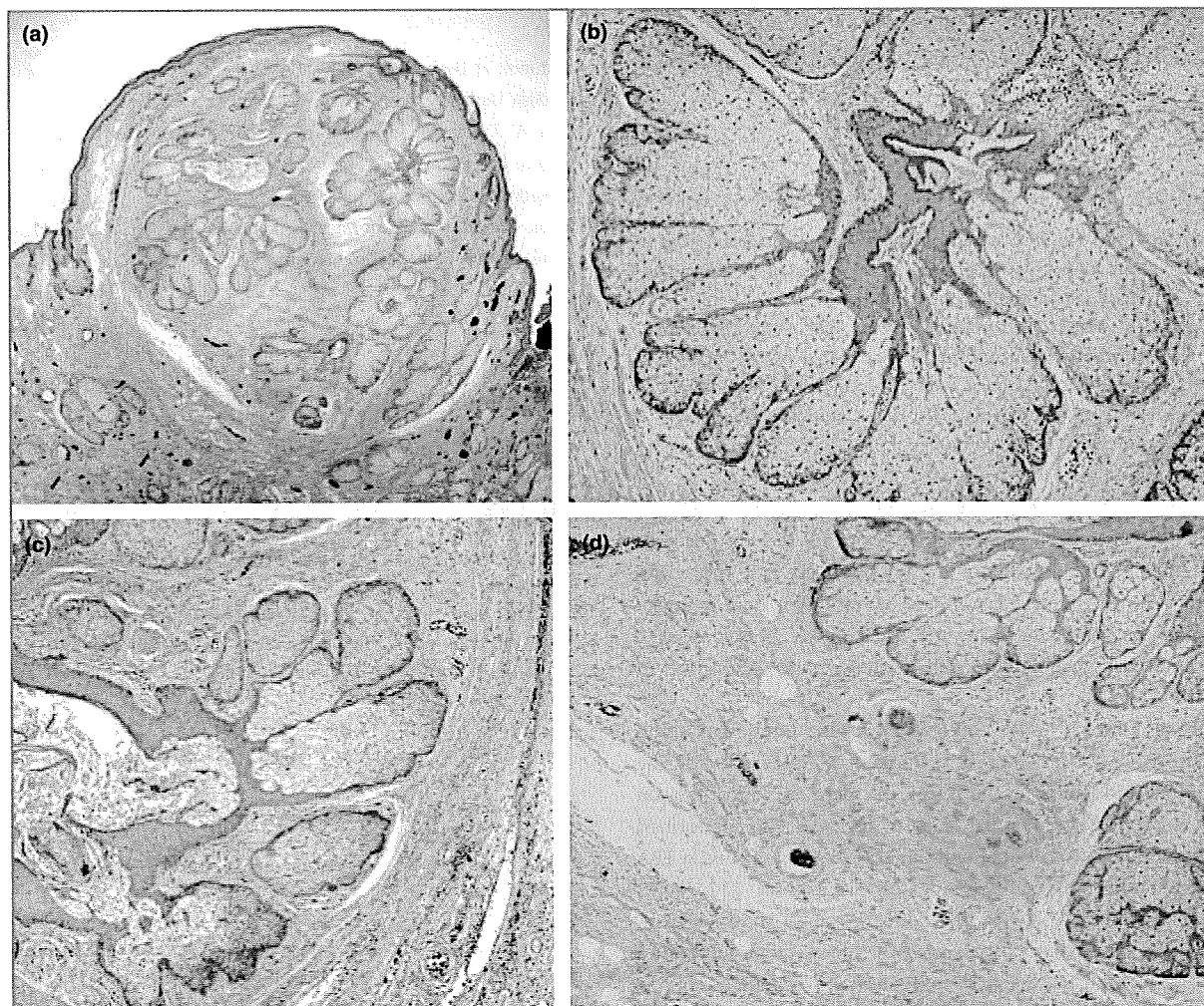

Fig 1. Haematoxylin and eosin staining. (a) The tumour in the dermis and was sharply demarcated from adjacent compressed fibrous tissue of the surrounding dermis by prominent clefs. (b) 'Folliculosebaceous units', which consist of infundibular cystic structures, sebaceous duct-like structures and hypertrophic sebaceous lobules, surrounded by lamellar fibroplasia. (c) Sebaceous duct-like structure. (d) Fibroepithelial unit.

# Analysis of Taiwanese ichthyosis vulgaris families further demonstrates differences in *FLG* mutations between European and Asian populations

C-K. Hsu,\*†‡ M. Akiyama,\* I. Nemoto-Hasebe,\* T. Nomura,\*§ A. Sandilands,§ S-C. Chao,† J.Y-Y. Lee,† H-M. Sheu,† W.H.I. McLean§ and H. Shimizu\*

\*Department of Dermatology, Hokkaido University Graduate School of Medicine, North 15 West 7, Kita-ku, Sapporo 060-8638, Japan

†Department of Dermatology and ‡Institute of Clinical Medicine, College of Medicine, National Cheng Kung University Hospital, Tainan, Taiwan

§Epithelial Genetics Group, Division of Molecular Medicine, University of Dundee, Colleges of Life Sciences and Medicine, Dentistry and Nursing, Dundee, U.K.

## Summary

### Correspondence

Masashi Akiyama.

E-mail: akiyama@med.hokudai.ac.jp

### Accepted for publication

24 December 2008

### Key words

atopic eczema, filaggrin, *FLG*, ichthyosis, mutation

### Conflicts of interest

W.H.I.M. has filed patents relating to genetic testing and therapy development aimed at the filaggrin gene.

DOI 10.1111/j.1365-2133.2009.09112.x

**Background** Mutations in the gene encoding filaggrin (*FLG*) were identified to underlie ichthyosis vulgaris (IV) and also shown to predispose to atopic eczema. Until now, no *FLG* mutations have been described in the Taiwanese population. **Objectives** To elucidate filaggrin mutations in the Taiwanese population and further to clarify the population genetics of filaggrin gene mutations in the Asian populations.

**Methods** In the present study, 12 individuals from four unrelated Taiwanese IV families were examined for *FLG* mutations. We carried out comprehensive sequencing of the entire *FLG* coding region using an overlapping polymerase chain reaction strategy.

**Results** We identified three *FLG* mutations in the Taiwanese IV families. One mutation E1795X was a previously unidentified *FLG* mutation, which might be specific to the Taiwanese. Interestingly, another *FLG* mutation 3321delA is prevalent in the Japanese population and the other mutation Q2417X was found in the Singaporean Chinese population. No *FLG* mutation identified in the white European population was found in the Taiwanese population.

**Conclusions** The present findings suggest that the Taiwanese population, as an East Asian group, share *FLG* mutations with both the Japanese and the Singaporean Chinese population. In addition, these results exemplify differences in the population genetics of filaggrin between Europe and Asia.

Ichthyosis vulgaris (IV; OMIM 146700) is a common inherited skin disorder exhibiting scaling and dry skin that is particularly prominent on the extensor surfaces of limbs and the lower abdomen, and is associated with palmoplantar hyperlinearity.<sup>1–3</sup> Histologically, IV is characterized by a decrease in the size and number or complete absence of keratohyaline granules in the upper epidermis.<sup>1</sup> Loss-of-function mutations in the profilaggrin/filaggrin gene (*FLG*) which resides within the epidermal differentiation complex on chromosome 1q21 have been identified as the cause of IV.<sup>2</sup> After establishment of sequencing methods for the entire *FLG* coding region,<sup>4</sup> 22 nonsense or frameshift mutations in *FLG* have been reported to date.<sup>5</sup> Most *FLG* mutations are specific to particular ancestral groups, such as the white European,<sup>4</sup> Japanese<sup>6,7</sup> and Singaporean Chinese populations.<sup>8</sup>

In this study, we identified three *FLG* mutations in Taiwanese IV families. One mutation E1795X was a previously

unidentified *FLG* mutation which might be specific to the Taiwanese population. The other two mutations were recurrent mutations previously identified in the Japanese or the Singaporean Chinese population, but not in the white European population. These results exemplify differences in the population genetics of filaggrin between Europe and Asia.

## Materials and methods

### Patients

In total, 12 individuals from four unrelated Taiwanese IV families, designated families 1–4, were examined for *FLG* mutations (Fig. 1). The diagnosis of IV was established from clinical features of variable scaling on the extremities, dry skin, palmoplantar hyperlinearity, early onset and a positive family history. These Taiwanese families had no traceable Japanese or



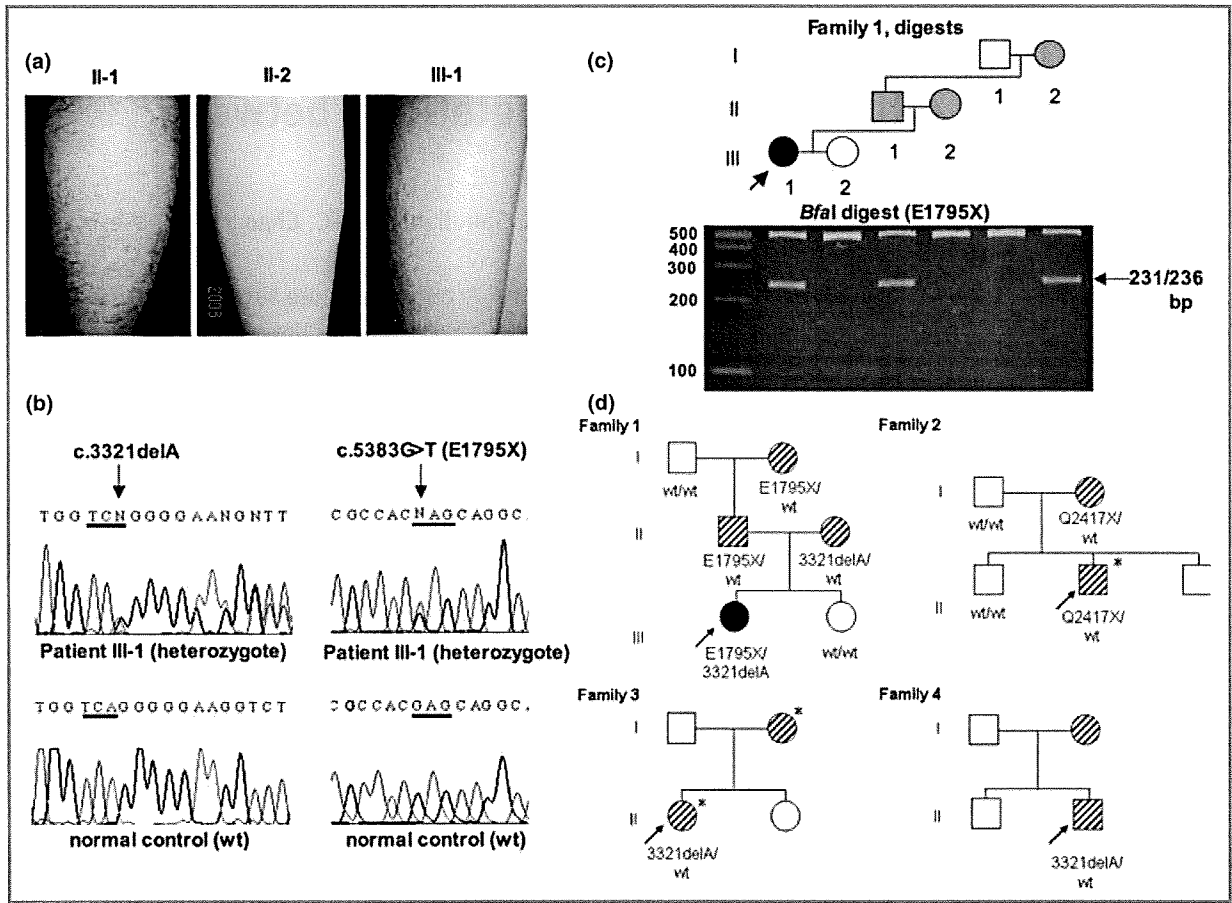

**Fig 1.** *FLG* mutations in Taiwanese ichthyosis vulgaris (IV) families. (a) Fine scaling on the patients with IV in family 1. The proband (III-1) showed a more severe IV phenotype than her father (II-1) and mother (II-2). (b) The proband of family 1 was a compound heterozygote for a deletion mutation c.3321delA and a previously unidentified nonsense mutation c.5383G>T (E1795X). (c) Verification of the mutation E1795X by *Bfal* restriction enzyme digestion: 467-bp fragments amplified from the mutant alleles are digested into 236-bp and 231-bp fragments, whereas those from wild-type alleles are uncut. The polymerase chain reaction products from I-2, II-1 and III-1 (heterozygotes for E1795X) revealed two bands, 467-bp and 236-bp/231-bp bands, because 236-bp and 231-bp products were detected as one overlapping band in this gel electrophoresis. I-1, II-2 and III-2 had only wild-type alleles. (d) Family trees and *FLG* mutations in the IV families studied. Solid symbols refer to the marked IV presentation; cross-hatched symbols refer to the milder IV presentation. In addition, three of 10 patients with IV had concomitant dermatologist-diagnosed atopic eczema (\*). wt, wild-type for *FLG* mutations.

European ancestry, and they were all from the southeast coast of China. We performed a skin biopsy from the upper left arm of the proband in family 4. Light microscopy and immunohistochemical staining were performed as previously described<sup>6</sup> and showed mild hyperkeratosis with a marked reduction in epidermal filaggrin expression compared with healthy individuals.

### Mutation detection

Genomic DNA samples from peripheral blood cells of the patients and their family members were analysed for filaggrin mutations. The medical ethical committee at Hokkaido University Graduate School of Medicine and the Human Experiment and Ethics Committee of National Cheng Kung University Hospital approved all the studies. The study was conducted according to the Declaration of Helsinki Principles. Participants or their legal guardians gave their written, informed consent.

All samples from the four IV families were screened for the six previously reported Japanese-specific mutations (3321delA, S1695X, Q1701X, S2554X, S2889X and S3296X),<sup>6,7,9</sup> as well as the six mutations found in Singaporean Chinese (441delA, 1249insG, Q2417X, E2422X, 7945delA and R4307X).<sup>8</sup> *FLG* mutations were studied by direct sequencing, fluorescent polymerase chain reaction (PCR) and/or enzyme digestion assays as described previously.

To identify further mutations, we carried out comprehensive sequencing of the *FLG* gene using an overlapping PCR strategy that allows routine diagnostic sequencing of the entire filaggrin coding sequence.<sup>4</sup>

### Results

We identified two recurrent mutations: 3321delA, previously reported in the Japanese population, in three families (families

1, 3 and 4) and Q2417X, previously reported in the Singaporean Chinese population, in one family (family 2) of the four Taiwanese IV families studied here (Fig. 1).

Sequencing of the entire coding region of *FLG* revealed a previously unidentified *FLG* mutation, E1795X, in the proband, her father and paternal grandmother of family 1 (Fig. 1). Presence of the mutation E1795X was confirmed by enzyme digestion assay using restriction enzyme *Bfa*I (Fig. 1). This mutation was not detected in 50 unrelated control alleles. The proband in family 1 was compound heterozygous for E1795X and 3321delA and showed a much more severe phenotype than that of her parents, consistent with the reported semidominant pattern of inheritance.<sup>2</sup>

### Discussion

Previously reported *FLG* mutations seem to be population specific. Several prevalent *FLG* mutations were reported in the European populations.<sup>4</sup> However, these mutations were rarely

found in the Japanese<sup>6</sup> or in the Singaporean Chinese populations.<sup>8</sup> The Japanese and the Singaporean Chinese populations were reported to have *FLG* mutations specific to their own populations (Fig. 2).<sup>6-8</sup> In a single case, the European-specific mutation R501X was identified in a Japanese family;<sup>10</sup> however, haplotype analysis showed that the mutation was not inherited from a European ancestor but recurred *de novo* in Japan.

Until now, no *FLG* mutations have been described in the Taiwanese population. In the present study, we identified three *FLG* mutations in the Taiwanese population. Interestingly, one *FLG* mutation 3321delA is prevalent in the Japanese population.<sup>6,9</sup> Another mutation Q2417X was found in the Singaporean Chinese population.<sup>8</sup> The remaining mutation, E1795X, is a previously unidentified *FLG* mutation which might be unique in the Taiwanese population. The Taiwanese are a mixture of people originating from both south and north China, and native Taiwanese people. The Japanese population comprises native Japanese and immigrants from the Asian

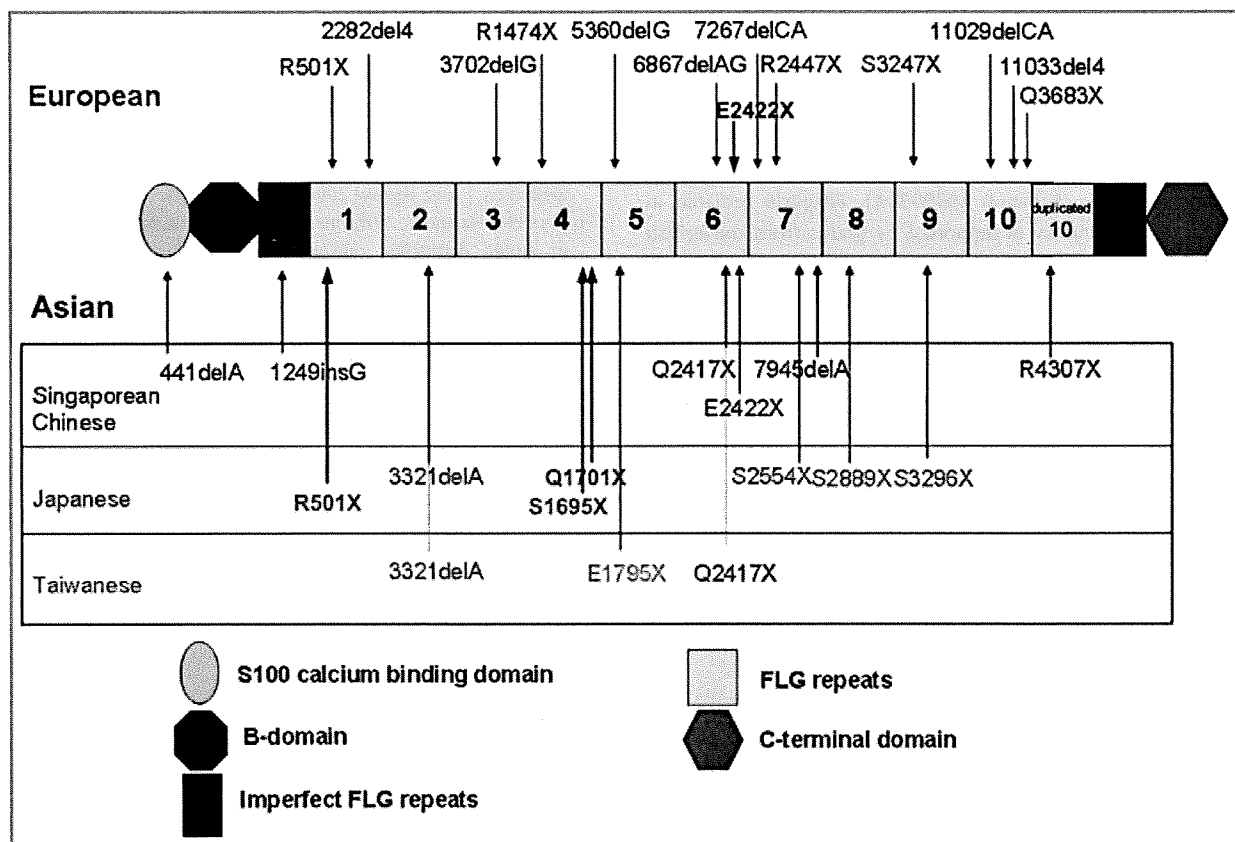

Fig 2. Difference in *FLG* mutations between European and Asian populations. Molecular structure of profilaggrin and *FLG* mutations detected among the European (top) and the Asian (bottom) populations. Profilaggrin contains 10–12 highly homologous filaggrin-repeat domains. *FLG* mutations among the European and the Asian populations appear to be unique. The previously identified *FLG* mutation 3321delA in the Japanese population (red) and Q2417X in the Singaporean Chinese population (blue) are found in the present Taiwanese IV families. E1795X is a previously unidentified mutation. Interestingly, the Taiwanese population shares *FLG* mutations with both the Singaporean Chinese population (Q2417X) and the Japanese population (3321delA), although the Singaporean Chinese population and the Japanese population do not share any of the known *FLG* mutations.



continent via Korea or China. Thus, the present results might be reasonable from the aspect of East Asian population genetics.

None of the previously reported *FLG* mutations identified in the European population was found in the Taiwanese population. The present results further support the notion that *FLG* mutation spectra of the white European and the Asian ancestral groups are different, as 25–50% of patients with atopic eczema are expected to harbour *FLG* mutations.<sup>4,6</sup> In such patients, skin barrier defects due to filaggrin deficiency are thought to play an essential role in the pathogenesis of the disease.<sup>11,12</sup> Thus, it is very important and useful for us to know whether a patient with atopic eczema has an *FLG* mutation or not, when we see the patient. However, every population is likely to have a unique set of *FLG* mutations. Specifically, we cannot use the prevalent European *FLG* mutations to screen Asian patients with atopic eczema. For the proper population-specific mutation screening, we have to obtain information on prevalent *FLG* mutations in each population. It is therefore important to clarify the worldwide population genetics of *FLG* mutations.

### Acknowledgments

We thank the patients for their generous cooperation and Ms Akari Nagasaki for her fine technical assistance on this project. We thank Dr James R. McMillan for proofreading of this manuscript. This work was supported in part by Grants-in-Aid from the Ministry of Education, Science, Sports, and Culture of Japan to M.A. (Kiban B 20390304). Filaggrin research in the McLean laboratory is supported by grants from the British Skin Foundation, the National Eczema Society, the Medical Research Council (reference number G0700314) and donations from anonymous families affected by eczema in the Tayside Region of Scotland.

### References

- 1 Sybert VP, Dale BA, Holbrook KA. Ichthyosis vulgaris: identification of a defect in synthesis of filaggrin correlated with an absence of keratohyaline granules. *J Invest Dermatol* 1985; **84**:191–4.
- 2 Smith FJ, Irvine AD, Terron-Kwiatkowski A *et al.* Loss-of-function mutations in the gene encoding filaggrin cause ichthyosis vulgaris. *Nat Genet* 2006; **38**:337–42.
- 3 Akiyama M, Shimizu H. An update on molecular aspects of the non-syndromic ichthyoses. *Exp Dermatol* 2008; **17**:373–82.
- 4 Sandilands A, Terron-Kwiatkowski A, Hull PR *et al.* Comprehensive analysis of the gene encoding filaggrin uncovers prevalent and rare mutations in ichthyosis vulgaris and atopic eczema. *Nat Genet* 2007; **39**:650–4.
- 5 O'Regan GM, Sandilands A, McLean WHI, Irvine AD. Filaggrin in atopic dermatitis. *J Allergy Clin Immunol* 2008; **122**:689–93.
- 6 Nomura T, Akiyama M, Sandilands A *et al.* Specific filaggrin mutations cause ichthyosis vulgaris and are significantly associated with atopic dermatitis in Japan. *J Invest Dermatol* 2008; **128**:1436–41.
- 7 Nomura T, Akiyama M, Sandilands A *et al.* Prevalent and rare mutations in the gene encoding filaggrin in Japanese patients with ichthyosis vulgaris and atopic dermatitis. *J Invest Dermatol* 2008; DOI 10.1038/jid.2008.372.
- 8 Chen H, Ho JC, Sandilands A *et al.* Unique and recurrent mutations in the filaggrin gene in Singaporean Chinese patients with ichthyosis vulgaris. *J Invest Dermatol* 2008; **128**:1669–75.
- 9 Nomura T, Sandilands A, Akiyama M *et al.* Unique mutations in the filaggrin gene in Japanese patients with ichthyosis vulgaris and atopic dermatitis. *J Allergy Clin Immunol* 2007; **119**:434–40.
- 10 Hamada T, Sandilands A, Fukuda S *et al.* De novo occurrence of the filaggrin mutation p.R501X with prevalent mutation c.3321delA in a Japanese family with ichthyosis vulgaris complicated by atopic dermatitis. *J Invest Dermatol* 2008; **128**:1323–5.
- 11 Elias PM, Hatano Y, Williams ML. Basis for the barrier abnormality in atopic dermatitis: outside-inside-outside pathogenic mechanisms. *J Allergy Clin Immunol* 2008; **121**:1337–43.
- 12 Nemoto-Hasebe I, Akiyama M, Nomura T *et al.* Clinical severity correlates with impaired barrier in filaggrin-related eczema. *J Invest Dermatol* 2009; **129**:682–9.

## Deficient deletion of apoptotic cells by macrophage migration inhibitory factor (MIF) overexpression accelerates photocarcinogenesis

Ayumi Honda<sup>1,2,†</sup>, Riichiro Abe<sup>2,†</sup>, Yoko Yoshihisa<sup>1</sup>,  
Teruhiko Makino<sup>1</sup>, Kenji Matsunaga<sup>1</sup>, Jun Nishihira<sup>3</sup>,  
Hiroshi Shimizu<sup>2</sup> and Tadamichi Shimizu<sup>1,\*</sup>

<sup>1</sup>Department of Dermatology, Graduate School of Medicine and Pharmaceutical Sciences, University of Toyama, Sugitani, Toyama 930-0194, Japan, <sup>2</sup>Department of Dermatology, Hokkaido University Graduate School of Medicine, Sapporo 060-8638, Japan and <sup>3</sup>Department of Medical Information, Hokkaido Information University, Ebetsu 069-8585, Japan

\*To whom correspondence should be addressed. Tel: +81 76 434 7305;  
Fax: +81 76 434 5028;  
Email: shimizut@med.u-toyama.ac.jp

**Chronic ultraviolet (UV) exposure can increase the occurrence of p53 mutations, thus leading to a dysregulation of apoptosis and the initiation of skin cancer. Therefore, it is extremely important that apoptosis is induced quickly after UV irradiation, without any dysregulation. Recent studies have suggested a potentially broader role for macrophage migration inhibitory factor (MIF) in growth regulation via its ability to antagonize p53-mediated gene activation and apoptosis. To further elucidate the possible role of MIF in photocarcinogenesis, the acute and chronic UVB effect in the skin was examined using macrophage migration inhibitory factor transgenic (MIF Tg) and wild-type (WT) mice. The MIF Tg mice exposed to chronic UVB irradiation began to develop skin tumors after ~14 weeks, whereas the WT mice began to develop tumors after 18 weeks. A higher incidence of tumors was observed in the MIF Tg in comparison with the WT mice after chronic UVB irradiation. Next, we clarified whether the acceleration of photo-induced carcinogenesis in the MIF Tg mice was mediated by the inhibition of apoptosis. There were fewer sunburned cells in the epidermis of the MIF Tg mice than the WT mice after acute UVB exposure. The epidermis derived from the MIF Tg mice exhibited substantially decreased levels of p53, bax and p21 after UVB exposure in comparison with the WT mice. Collectively, these findings suggest that chronic UVB exposure enhances MIF production, which may inhibit the p53-dependent apoptotic processes and thereby induce photocarcinogenesis in the skin.**

### Introduction

Exposure to ultraviolet (UV) radiation leads to various acute deleterious cutaneous effects including sunburn and immunosuppression and also long-term consequences such as premature aging and the potential development of skin cancers (1). UV radiation, particularly UVB, which has a wavelength of between 280 and 320 nm, has been suggested epidemiologically and has been demonstrated experimentally to be the pivotal causal factor for skin cancer in humans and other animals (2). Chronic UVB-induced inflammation and directly damaged DNA can be correlated with skin tumor formation (3,4). Furthermore, the inability to adequately repair DNA after UVB irradiation can result in the formation of skin cancers (5). Chronic UV exposure can increase p53 mutations, thus leading to a dysregulation of apoptosis, an expansion of mutated keratinocytes and the initiation of skin cancer (6).

**Abbreviations:** CPD, cyclobutane pyrimidine dimer; IL, interleukin; MIF, macrophage migration inhibitory factor; MIF Tg, macrophage migration inhibitory factor transgenic; mRNA, messenger RNA; PBS, phosphate-buffered saline; TUNEL, terminal deoxynucleotidyl transferase nick end labeling; TNF, tumor necrosis factor; UV, ultraviolet; WT, wild-type.

<sup>†</sup>These authors contributed equally to this work.

There is emerging evidence that keratinocytes participate in cutaneous inflammatory reactions and immune responses by producing a variety of cytokines. UV irradiation may trigger cutaneous inflammatory responses by stimulating epidermal keratinocytes to produce biologically potent cytokines such as interleukin (IL)-1 (7,8), IL-6 (9) and tumor necrosis factor (TNF)- $\alpha$  (10). These cytokines are involved not only in the mediation of local inflammatory reactions but also play discrete roles in tumor promotion (11).

The cytokine macrophage migration inhibitory factor (MIF) was first discovered 40 years ago as a T-cell-derived factor that inhibited the random migration of macrophages (12,13). Recently, MIF was reevaluated as a proinflammatory cytokine and pituitary-derived hormone that potentiates endotoxemia (14). Subsequent work has showed that T cells and macrophages secrete MIF in response to glucocorticoids as well as upon activation by various proinflammatory stimuli (15). It has been reported that MIF is expressed primarily in T cells and macrophages; however, recent studies have revealed this protein to be ubiquitously expressed in various cells (16–20). Skin melanoma cells express MIF messenger RNA (mRNA) and produce MIF protein (21). The expression of MIF mRNA and the production of MIF protein have been shown to be much higher in human melanoma cells than in cultured normal melanocytes. Therefore, MIF functions as a novel growth factor that stimulates uncontrolled growth and invasion of tumor cells (16,21,22). In addition, recent studies have suggested a potentially broader role for MIF in growth regulation because of its ability to antagonize p53-mediated gene activation and apoptosis (23,24).

In the skin, keratinocytes are capable of producing a variety of cytokines and are thought to be a principal source of cytokines from the epidermis after UV irradiation. Previous studies have shown enhanced MIF production in the skin after UVB irradiation (25,26). Solar UV light is a combination of both UVB and UVA wavelengths, each of which stimulate MIF production in both keratinocytes and fibroblasts in the skin. To further elucidate the possible role of MIF in UV-induced carcinogenesis and cell apoptosis, the acute and chronic effect of UVB in skin carcinogenesis was examined using macrophage migration inhibitory factor transgenic (MIF Tg) mice.

### Materials and methods

#### Materials

The following materials were obtained from commercial sources. The Isogen RNA extraction kit was obtained from Nippon Gene (Tokyo, Japan); the DNA random primer labeling kit from Takara (Kyoto, Japan); [<sup>32</sup>P]dCTP from DuPont-NEN (Boston, MA); anti-CPDs polyclonal antibody from Cosmo Bio Co, Ltd (Tokyo, Japan); anti-p53 polyclonal antibody from Novocastra Lab (Newcastle, UK); anti-p21 polyclonal antibody and anti-BAX polyclonal antibody from Santa Cruz Biotechnology (Santa Cruz, CA) and anti- $\beta$ -actin antibodies purchased from Sigma-Aldrich Co (St Louis, MO); the western blot detection system was obtained from Cell Signaling Technology (Beverly, MA). The anti-MIF polyclonal antibody was prepared as described previously (27). The Cell Death Detection Kit was provided from Roche Molecular Biochemicals (Indianapolis, IN). Other reagents were of analytical grade.

#### Mice

The MIF-overexpressed transgenic mice were established following cDNA microinjection and the physical and biochemical characteristics, including body weight, blood pressure, serum levels of cholesterol and blood sugar, were normal as reported previously (28). The expression of the transgene was regulated by a hybrid promoter composed of the cytomegalovirus enhancer and  $\beta$ -actin/ $\beta$ -globin promoter, as reported previously (29). Strain of original MIF-Tg is ICR and backcrossed with C57BL/6 for at least 10 generations. Tg mice were maintained by heterozygous sibling mating. Transgenic and wild-type (WT) mice were maintained under specific-pathogen-free conditions at the Institute for Animal Experiments of Hokkaido University School of Medicine. Experiments using mice were conducted according to the guidelines set out by

the Hokkaido University Institutional Animal Care and Use Committee under an approved protocol. All experiments were performed on 8-week-old male adult mice.

#### UVB irradiation

UVB light source was a FL20SE30 (Clinical Supply Co, Tokyo, Japan) fluorescent lamp that emits 1.0 mW/cm<sup>2</sup> of UV between 280 and 370 nm (peak 305 nm) at a distance of 25 cm, as measured by UV radiometer (Torex Co, Tokyo, Japan). In short-term UVB experiments, MIF Tg and WT mice had their backs shaved with electric clippers and exposed to 200 mJ/cm<sup>2</sup> UVB. After UVB irradiation, the mice were euthanized at the indicated time points. Skin sections were excised from the dorsal surface and used for western blot analyses or immunohistochemical staining. In some experiments for UVB-induced cutaneous inflammation, UVB radiation was administered three times weekly (on days 1, 3 and 5) and skin was obtained on day 7. To examine UVB-induced carcinogenesis, MIF Tg and WT mice had their backs shaved with electric clippers once a week and were UVB irradiated in separate compartments of a modified mouse cage. An incrementally graded UV protocol was used (30): three times weekly a UV dose was delivered of 2.25 kJ/m<sup>2</sup> for 12 treatments (weeks 1–4), 4.05 kJ/m<sup>2</sup> for 24 treatments (weeks 5–12), 5.1 kJ/m<sup>2</sup> for 12 treatments (weeks 13–16) and 6 kJ/m<sup>2</sup> for 33 treatments (week 17 to the end of the experiment at the 27th week).

#### Skin tumors

Mice were monitored for tumor formation each week. The time to tumor development was taken as the time up to the appearance of a palpable swelling >1 mm subsequently diagnosed as a tumor on histopathological examination after 27 weeks. The tumor size was estimated after 27 weeks using orthogonal linear measurements made with Vernier calipers according to the following formula: volume (mm<sup>3</sup>) = [(width, mm)<sup>2</sup> × (length, mm)]/2. The tumors were excised and preserved in 10% formalin, sectioned, stained with hematoxylin and eosin and examined microscopically. The groups each contained 12 MIF Tg and 12 WT mice.

#### Northern blot analysis

Total cellular RNA was isolated from the epidermis using an Isogen extraction kit according to the manufacturer's protocol. The epidermis was separated from the dermis by incubation in 0.5% dispase in RPMI 1640 at 37°C for 1 h. RNA was quantified by spectrophotometry and equal amounts of RNA (10 µg) from each sample were loaded on a formaldehyde–agarose gel. The gel was stained with ethidium bromide to visualize the RNA standards and the RNA was transferred onto a nylon membrane. Fragments obtained by restriction enzyme treatment for MIF and glyceraldehyde-3-phosphate dehydrogenase were labeled with [ $\alpha$ -<sup>32</sup>P]dCTP using a DNA random primer labeling kit. Hybridization was carried out using the mouse MIF cDNA probe as previously described (28). The membrane was washed twice with 2× saline and sodium citrate (16.7 mM NaCl, 16.7 mM sodium citrate) at 22°C for 5 min, twice with 0.2× saline and sodium citrate containing 0.1% sodium dodecyl sulfate at 65°C for 15 min and twice with 2× saline and sodium citrate at 22°C for 20 min prior to autoradiography. A quantitative densitometric analysis was performed using an MCID Image Analyzer (Fuji Film, Tokyo, Japan). The density of MIF bands was normalized by the intensities of glyceraldehyde-3-phosphate dehydrogenase.

#### Western blot analysis

The epidermis of each mouse was homogenized with a Polytron homogenizer (Kinematica, Lausanne, Switzerland). The protein concentrations of the cell homogenates were quantified using a Micro BCA protein assay reagent kit. Equal amounts of homogenates were dissolved in a 20 µl solution contained of Tris–HCl, 50 mM (pH 6.8), containing 2-mercaptoethanol (1%), sodium dodecyl sulfate (2%), glycerol (20%) and bromophenol blue (0.04%) and the samples were heated to 100°C for 5 min. The samples were then subjected to sodium dodecyl sulfate–polyacrylamide gel electrophoresis and electrophoretically transferred onto a nitrocellulose membrane. The membranes were blocked with 1% non-fat dry milk powder in phosphate-buffered saline (PBS), probed with antibodies against p53, bax and p21 and subsequently reacted with secondary IgG antibodies coupled with horseradish peroxidase. The resultant complexes were processed for the detection system according to the manufacturer's protocol. The relative amounts of proteins associated with specific antibodies were normalized according to the intensities of  $\beta$ -actin.

#### Immunohistochemical analysis

Five micrometers thick section of dorsal skin were fixed in 10% neutral buffered formalin. After deparaffinization, the sections were treated with target retrieval solution (DAKO, Carpinteria, CA), washed three times with PBS and incubated in H<sub>2</sub>O<sub>2</sub>/methanol/PBS solution (1:50:50) for 15 min to block endogenous peroxidase activity. After three washes in PBS with 0.5% Tween, the

sections were preincubated for 10 min in 10% normal goat serum in PBS and then were incubated with the first antibody overnight at 4°C. After three washes in PBS plus 0.5% Tween, the sections were incubated for 1 h at room temperature with the secondary antibodies. After washing in PBS, staining was performed using the Vectastain Elite ABC kit with diaminobenzidine as the chromagen, according to the manufacturer's instructions (Vector Laboratories, Burlingame, CA). As a negative control, the tissue sections were stained with normal serum and the secondary antibody.

**UVB-induced apoptosis in cultured keratinocytes of MIF Tg and WT.** Mouse keratinocyte (second passage) from MIF Tg or C57BL/6 mice were irradiated with UVB at 50 mJ/cm<sup>2</sup>. After 24 h, irradiated cells were analyzed for terminal deoxynucleotidyl transferase nick end labeling (TUNEL) assay or western blot for p53.

**TUNEL assay.** Cells undergoing apoptosis were detected using TUNEL according to the manufacturer's recommended procedure (R&D Systems, Minneapolis, MN). For statistical analysis, apoptotic cells were counted by light microscopy ( $\times 100$ ) and expressed as the mean number ( $\pm$ SD) of apoptotic cells per section. Five random fields per section (one section per mouse, five mice per group) were analyzed.

Cultured apoptotic cells were also detected using TUNEL. Incorporated fluorescein was detected by anti-fluorescein monoclonal antibody Fab fragments from sheep, conjugated with alkaline phosphatase.

#### Statistics

Values are expressed as the mean  $\pm$  SEM of the respective test or control group. Statistical significance between the control group and test groups was evaluated by either the Student's *t*-test or one-way analysis of variance.

## Results

#### Enhanced expression of MIF in MIF Tg mice epidermis

MIF expression in the MIF Tg mouse epidermis was first examined after UVB irradiation. Northern blot analysis revealed that 16 h after 200 mJ/cm<sup>2</sup> UVB irradiation, MIF Tg mice showed higher levels of MIF mRNA expression even before irradiation. After UVB exposure, the MIF mRNA expression dramatically increased in comparison with that of the WT mice (Figure 1).



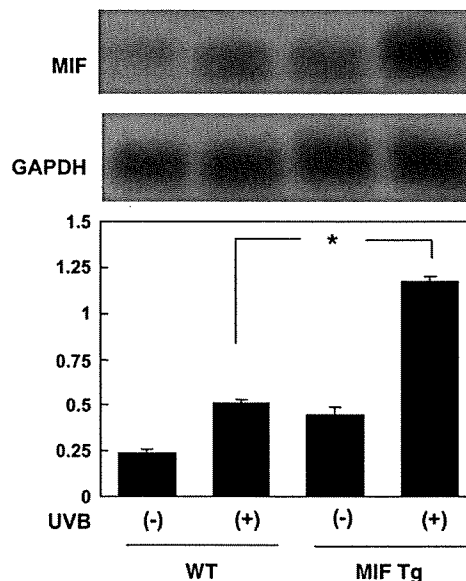

**Fig. 1.** Enhanced expression of MIF in the MIF Tg mouse epidermis after UV exposure. The expression of MIF mRNA was examined. Total RNA was isolated at 16 h after UVB (200 mJ/cm<sup>2</sup>) and analyzed by northern blotting. MIF Tg mice ( $n = 5$ ) showed higher levels of MIF mRNA expression even before irradiation. After UVB exposure, MIF mRNA expression dramatically increased in comparison with that of WT mice ( $n = 5$ ). The experiments were repeated three times with similar results.



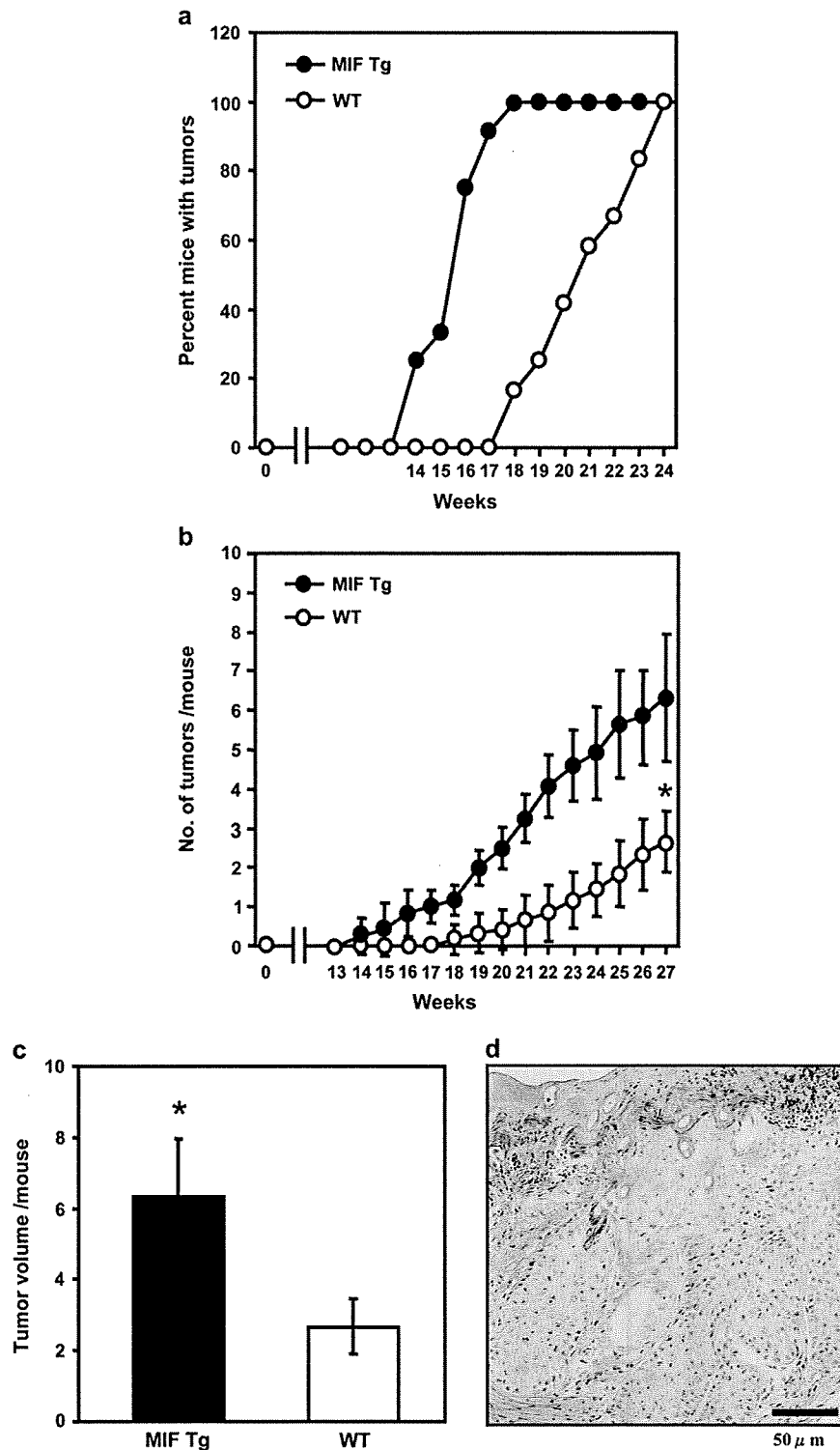

**Fig. 2.** Accelerated UVB-induced carcinogenesis in the MIF Tg mice. (a) MIF Tg and WT mice were subjected to chronic UVB. The details of the protocols are described in Materials and Methods. The formation of skin tumors was determined on a weekly basis. MIF Tg mice exposed to chronic UVB began to develop skin tumors after ~14 weeks, whereas the WT mice began to develop tumors after 18 weeks. (b) The incidence of skin tumors was recorded weekly and a tumor was considered to occur when an outgrowth of >1 mm in diameter was observed. MIF Tg mice developed a higher number of tumors in each mouse in comparison with WT mice (\**P* < 0.001). (c) The mice were UVB irradiated as in (b). At the end of study at week 27, the volume of all tumors on each mouse was recorded (\**P* < 0.001). (d) The histopathology of well-differentiated squamous cell carcinoma from an MIF Tg mouse. Scale bar indicates 100 μm (hematoxylin and eosin staining).

*Sensitivity of MIF Tg mice to the development of skin tumors elicited by chronic exposure to UVB*

To examine the role of MIF for chronic UV-induced carcinogenesis, MIF Tg and WT mice were subjected to chronic UVB as described in the Materials and Methods and followed up for the formation of skin tumors on a weekly basis. The MIF Tg mice exposed to chronic UVB began to develop skin tumors after ~14 weeks, whereas WT mice began to develop tumors after 18 weeks (Figure 2a). The mean time for tumor development in MIF Tg mice was after  $110.3 \pm 9.0$  days, whereas it was  $147.0 \pm 15.5$  days in WT mice. MIF Tg mice developed a higher number of tumors in each mouse in comparison with WT mice. At the 27th week, the average number of tumors per mouse was  $6.33 \pm 1.61$  in the MIF Tg mice, whereas there were only  $2.67 \pm 0.78$  in the WT mice ( $P < 0.001$ ; Figure 2b). The volume of tumors developed in UVB-irradiated MIF Tg mice was significantly higher in comparison with that of WT mice ( $P < 0.001$ ) (Figure 2c). Tumors measuring  $<2$  mm in diameter proved to be too small for a reliable histological analysis and were assumed to be papillomas. Lesions that were ~2 mm in diameter had multilayered epithelia with irregular

cells. These lesions were similar to actinic keratosis, and some large tumors ( $>3$  mm in diameter) were diagnosed as well-differentiated SCC (Figure 2d). Twelve unirradiated MIF Tg mice and 12 unirradiated WT mice developed no tumors during the course of this study.

*TUNEL-positive cells in UV-irradiated MIF Tg mouse epidermis*

The possible role of MIF in UV-induced cell apoptosis was examined using MIF Tg and WT mice. Twenty-four hours after  $200 \text{ mJ/cm}^2$  UVB irradiation, large numbers of sunburned cells and TUNEL-positive cells were detected in the WT mice, whereas, there were fewer sunburned cells and TUNEL-positive cells detected in MIF Tg mice (Figure 3a). Thereafter, the number of TUNEL-positive nuclei in the MIF Tg mice was compared with that in the WT mice. MIF Tg mice showed a significantly smaller number of apoptotic cells than the WT mice ( $P < 0.01$ ; Figure 3b).

*Immunohistochemistry: accumulation of DNA damages in the epidermis following UVB.* We then investigated cyclobutane pyrimidine dimers (CPD), as UV-induced DNA damage photoproduct



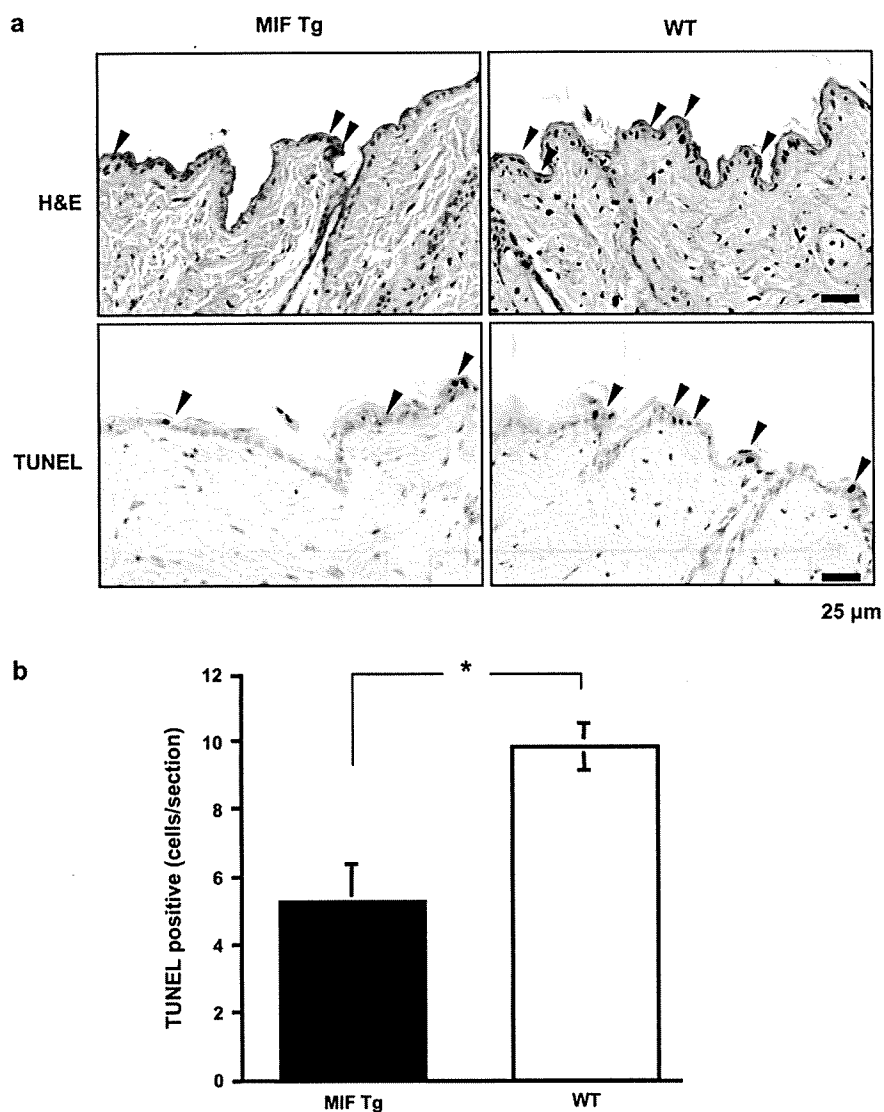

**Fig. 3.** Sunburn cells in UV-irradiated MIF Tg mouse epidermis. (a) Hematoxylin and eosin (H&E) staining and TUNEL assay for the detection of apoptotic cells in the epidermis of MIF Tg and WT mice skin 24 h after UVB irradiated ( $200 \text{ mJ/cm}^2$ ). Sunburn cells and TUNEL-positive cells are indicated by arrowheads. The scale bar indicates  $25 \mu\text{m}$ . (b) The numbers of TUNEL-positive nuclei of MIF Tg mice were compared with the WT mice. Each value represents the mean  $\pm$  SEM ( $n = 5$ ). Smaller numbers of TUNEL-positive cells were observed in the MIF Tg in comparison with the WT mouse skin ( $*P < 0.01$ ).

(31) in UVB-irradiated skin. Twenty-four or 48 hours after 200 mJ/cm<sup>2</sup> UVB irradiation, a large number of CPD-positive cells was detected in MIF Tg mice. Whereas, there were fewer CPD-positive cells detected in WT mice (Figure 4a). Thereafter, the number of CPD-positive cell in the MIF Tg mice was significantly higher compared with that in the WT mice ( $P < 0.001$ ; Figure 4b).

*p53, bax and p21 expression in UV-irradiated MIF Tg mice epidermis*  
 p53 is a key factor in the photoreactive process and bax and p21 are important downstream proteins regulated by p53. To further confirm the role of MIF in influencing p53-mediated gene activation, the time course for the induction of p53, bax and p21 in 200 mJ/cm<sup>2</sup> UVB-irradiated mouse epidermis was investigated by western blot analysis with specific antibodies. The epidermis derived from MIF Tg mice exhibited decreased induction levels of p53 at 12 and 24 h after irradiation in comparison with the WT mice (Figure 5a). Similarly, the induction levels of bax and p21 from the MIF Tg mice substantially decreased in comparison with those of the WT mice at 48 and 72 h after UVB exposure. An immunohistochemical analysis revealed that at 24 h after UVB irradiation, intense nuclear p53 immunostaining was observed in the WT mice epidermis. In contrast, nuclear p53 immunostaining was low in the MIF Tg mice (Figure 5b). Similarly, at 48 h after UVB irradiation, a low level of p21 expression in and around the nuclei was observed in the MIF

Tg mice in comparison with the WT mice. Bax immunoreactivity was both perinuclear and cytoplasmic and the MIF Tg mice showed a lower expression level compared with that of the WT mice at 48 h (Figure 5b).

*UVB-induced cutaneous inflammation in MIF Tg and WT mice*

UVB-induced infiltration of leukocytes is a major source of inflammatory reactions. Therefore, the effect of UVB-induced infiltration was examined in MIF Tg and WT mice after three courses of UVB exposure. UVB exposure in the MIF Tg mice resulted in greater leukocyte infiltration than in the UVB-irradiated WT mice skin ( $P < 0.05$ ; Figure 6).

*UVB-induced apoptosis in cultured keratinocytes of MIF Tg and WT mice*

To confirm that MIF overexpression prevents keratinocyte apoptosis, cultured keratinocyte from the MIF Tg or the WT mice were irradiated with UVB at 50 mJ/cm<sup>2</sup>. After 24 h, irradiated cells were analyzed for TUNEL assay or western blot for p53. As shown in Figure 7a and b, apoptotic keratinocytes (TUNEL positive) from MIF Tg mice were significantly reduced compared with that of WT mice ( $P < 0.005$ ). Furthermore p53 expression of MIF Tg keratinocytes was also lower than that of WT mice (Figure 7c).



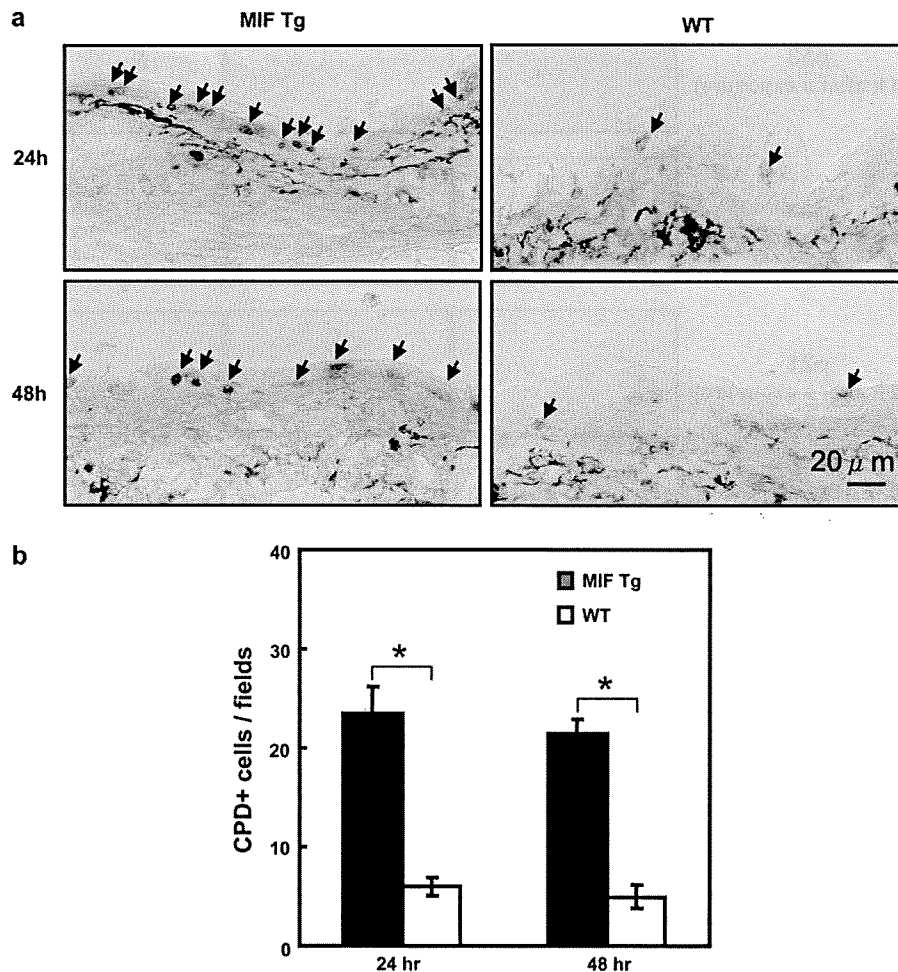

**Fig. 4.** CPD-positive cells in UV-irradiated MIF Tg mouse epidermis. (a) CPD staining in the epidermis of MIF Tg and WT mice skin 24 or 48 h after UVB irradiated (200 mJ/cm<sup>2</sup>). CPD-positive cells indicated by arrowheads. Scale bar indicates 20 µm. (b) The numbers of CPD-positive cells of MIF Tg mice were compared with WT mice. Each value represents the mean ± SEM ( $n = 5$ ) ( $*P < 0.001$ ).



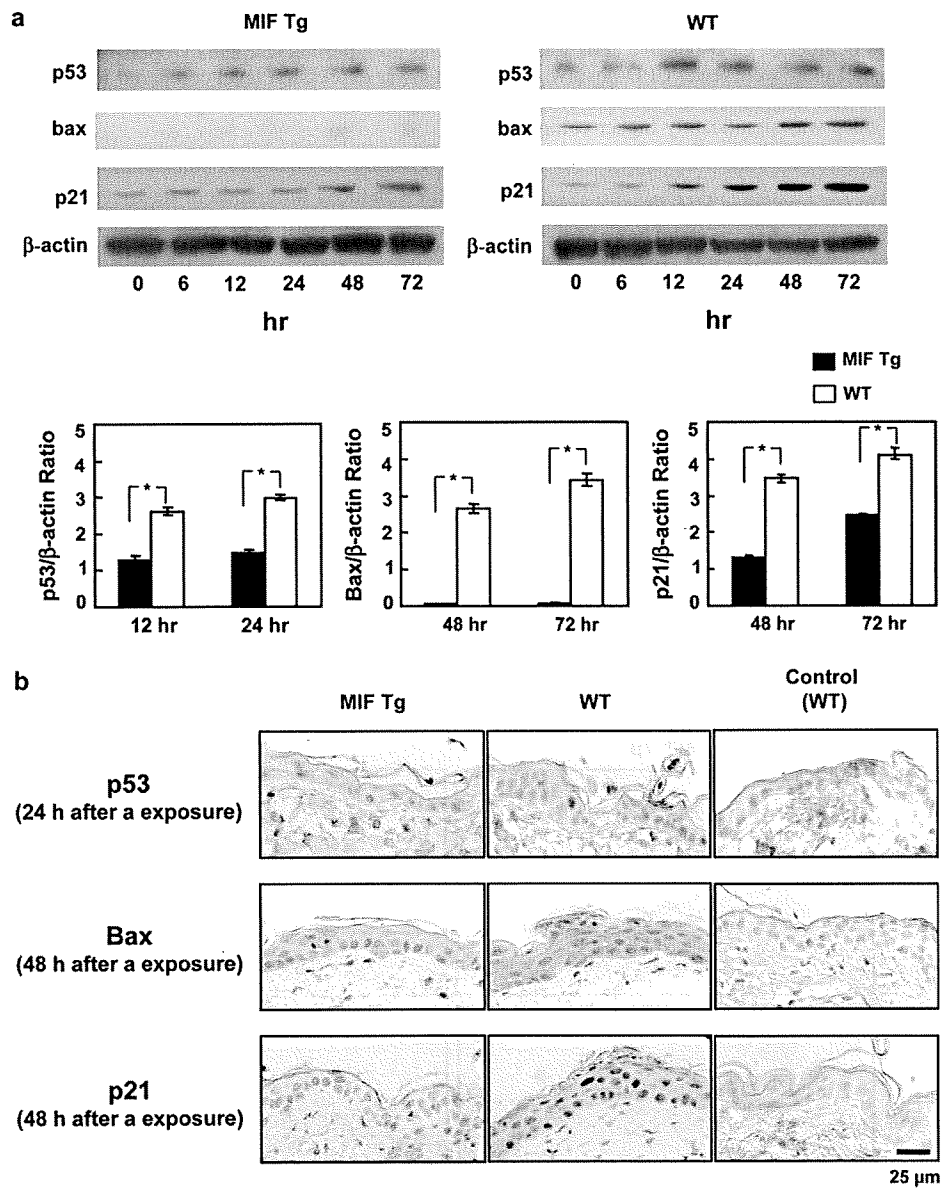

**Fig. 5.** p53, bax and p21 protein expression in UV-irradiated MIF Tg and WT mice epidermis. **(a)** Western blot analysis of p53, bax and p21 protein expression in unirradiated (0 h) and UVB-irradiated MIF Tg and WT mice skin at various time points. The relative amounts of protein associated with specific antibodies were normalized by the intensities of  $\beta$ -actin ( $*P < 0.0001$ ,  $**P < 0.001$ ,  $n = 3$ ). The data shown are representative of three independent experiments. **(b)** Immunohistochemical analysis for p53, bax and p21 proteins in UVB-irradiated MIF Tg and WT mice skin at 24 h of p53 and at 48 h of bax and p21 immunoreactivity. This experiment was repeated three times with similar results. The scale bar indicates 25  $\mu$ m.

**Discussion**

Chronic exposure to solar UV irradiation leads to photoaging, immunosuppression and ultimately carcinogenesis in the skin. Apoptosis and enhanced DNA repair are important p53-mediated responses (32). UVB-induced DNA lesions contribute to cell cycle arrest, DNA repair and finally apoptosis when DNA damage is beyond repair. p53/p21 are responsible for these adaptive protective responses. Moreover, p53 also directly participates in the initiation and regulation of the DNA repair procedure. Therefore, it is extremely important that apoptosis is induced quickly after UV irradiation, without any dysregulation. The current study demonstrated that an earlier onset of carcinogenesis and a higher incidence of tumors were observed in the MIF Tg mice compared with the WT mice after chronic UVB irradiation. In addition, the UVB-induced

apoptosis of epidermal keratinocytes was inhibited in the MIF Tg mice. Significantly fewer TUNEL-positive cells were detected in MIF Tg mice in comparison with WT mice. There was a decreased expression of apoptosis-regulatory genes, p53, bax and p21 in MIF Tg mice after UVB irradiation in this study. A previous study has already confirmed that similar protective effects were observed in response to acute UVB light in the MIF Tg mice cornea (33). MIF is upregulated by UVB irradiation in mouse cornea and MIF Tg mice had less apoptotic cells. TUNEL staining in the cornea shows a significantly smaller number of TUNEL-positive nuclei in the MIF Tg mice compared with the WT mice after UV exposure (33).

MIF is a cytokine that not only plays a critical role in several inflammatory conditions but also inhibits p53-dependent apoptotic processes (23,24,34). Hudson *et al.* (23) reported that MIF



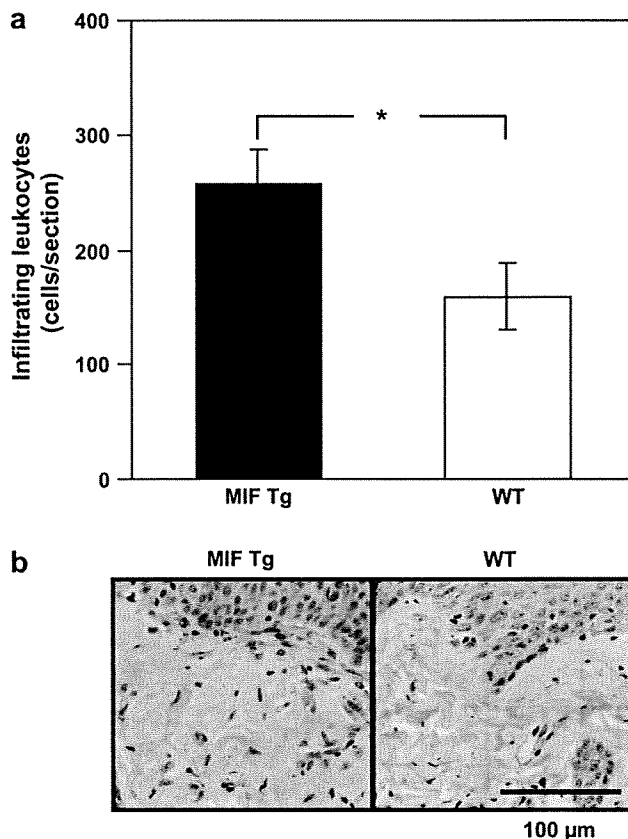

**Fig. 6.** UVB-induced cutaneous inflammation in MIF Tg and WT mice. (a) After three courses of UVB exposure, skin was obtained on day 7 and the paraffin-embedded skin samples (5 µm thick) were processed for routine hematoxylin and eosin staining following a standard protocol. Infiltrating leukocytes (monocyte/macrophages and neutrophils) of the MIF Tg mice were compared with the WT mice. Each value represents the mean ± SEM ( $n = 5$ ). UVB exposure of MIF Tg mice resulted in greater leukocyte infiltration than that observed in UVB-irradiated WT mice skin (\*  $P < 0.05$ ). (b) Representative examples of micrographs of hematoxylin and eosin staining are shown from experiments conducted using skin samples ( $n = 5$ ) that had identical patterns. Bar = 100 µm.

treatment was able to overcome p53 activity and inhibited its transcriptional activity. Recently, Martin *et al.* (35) reported that MIF-deficient mice showed significant increases in p53 activity following acute UVB irradiation, and MIF-deficient mice showed a reduction in tumor incidence in comparison with WT mice following chronic UVB exposure. Previous data from other groups and the current findings suggest that MIF has an inhibitory effect on UVB-induced photodamage by blocking the relevant expression of apoptosis-regulatory genes p53, bax and p21 and MIF plays an important role in UVB-induced tumor development and progression.

The present study also demonstrated that UVB exposure in MIF Tg mice resulted in greater leukocyte infiltration than that of the UVB-irradiated WT mice skin. UVB irradiation enhances the expression of MIF in the epidermis (25) and MIF Tg mice showed higher levels of MIF mRNA expression after UVB exposure in this study. UVB stimulates the production of several proinflammatory cytokines in the skin and these cytokines are known to be involved in the induction of skin carcinogenesis (11,36). For example, TNF- $\alpha$  is the essential cytokine in tumor promotion in mouse skin. Tumor promotion by 12-*O*-tetradecanoylphorbol-13-acetate on the skin of TNF- $\alpha$ -deficient mice decreased in comparison with WT mice. Similarly, tumor promotion in IL-6-deficient mice was significantly de-

creased by 12-*O*-tetradecanoylphorbol-13-acetate compared with the WT mice (11). UVB-induced inflammatory responses, such as the production of cytokines and the infiltration of inflammatory cells, are clearly linked to the development of skin tumors (3,4). The inhibition of this inflammatory response via topical application of an anti-inflammatory drug inhibits the acute inflammatory responses after UVB exposure and decreases tumor formation after chronic exposure (37). MIF has a direct proinflammatory role in inflammatory conditions and tumorigenesis (38). Once released, MIF acts as a proinflammatory cytokine to induce expression of other inflammatory cytokines, including IL-1, IL-6 and TNF- $\alpha$ . Therefore, intense inflammation in MIF Tg mice in response to UVB irradiation was found to correlate with the early onset of carcinogenesis and the higher incidence of tumors after chronic UVB irradiation.

MIF has a wider spectrum of action and exhibits proneoplastic activity. In many tumor cells and pretumor states, increased MIF mRNA can be detected in prostate (39), colon (40) and hepatocellular cancers (41), adenocarcinomas of the lung (42), glioblastomas (43) and melanomas (9). The role of MIF in proneoplastic activity has been examined by several groups. Fingerle *et al.* reported that embryonic fibroblasts from MIF deficient mice exhibit p53-dependent growth alterations, increased p53 transcriptional activity and resistance to ras-mediated transformation (23,24,34). Concurrent deletion of the p53 gene *in vivo* reversed the observed phenotype of cells deficient in MIF. *In vivo* studies showed that fibrosarcomas are smaller in size and have a lower mitotic index in MIF deficient mice relative to their WT counterparts. They concluded direct genetic evidence for a functional link between MIF and the p53 tumor suppressor (23,24,34). The effectiveness of an anti-MIF antibody on reducing tumor growth and neovascularization in lymphoma cells and vascular endothelial cells *in vivo* has been reported (22). Consistent with this finding, anti-MIF antibodies are effective in reducing tumor angiogenesis in melanoma cells (21). This was demonstrated *in vitro* by recombinant MIF in fibroblasts, where growth factor-induced stimulation of these cells resulted in increased MIF concentrations, activation of the ERK-MAP kinase pathway and a subsequent increase in cell proliferation (44). Meyer-Siegler *et al.* (45) has also shown that the addition of TGF $\beta$  results in increased MIF expression in a colon cancer cell line. Furthermore, Abe *et al.* (46) observed an increase in cytotoxic T lymphocytes following MIF inhibition as a result of specific antibodies. Moreover, the number of apoptotic tumor cells increased following MIF inhibition. Tumors arising in the MIF knock-down cells grew less rapidly and also showed an increased degree of apoptosis (47). These findings therefore suggest that once keratinocytes are mutated by UVB-induced DNA damage, they may develop into tumor cell, suggested that MIF has a dual role by promoting tumor cell growth and inhibiting the apoptotic processes.

In conclusion, chronic UVB irradiation induces early onset of skin carcinogenesis and the high incidence of tumors in MIF Tg mice. These findings suggest that chronic UVB exposure enhances MIF production, which may inhibit the p53-dependent apoptotic processes, enhance intensive inflammation and thereby induce photocarcinogenesis in the skin. Consequently, this newly identified mechanism may contribute to our overall understanding of photo-induced skin damage, which results in carcinogenesis. These findings are promising for the potential development of MIF inhibitors for therapeutic use and the treatment of photodamaged skin.

#### Funding

Ministry of Education, Science and Culture of Japan (No. 20591337).

#### Acknowledgements

*Conflict of Interest Statement:* None declared.





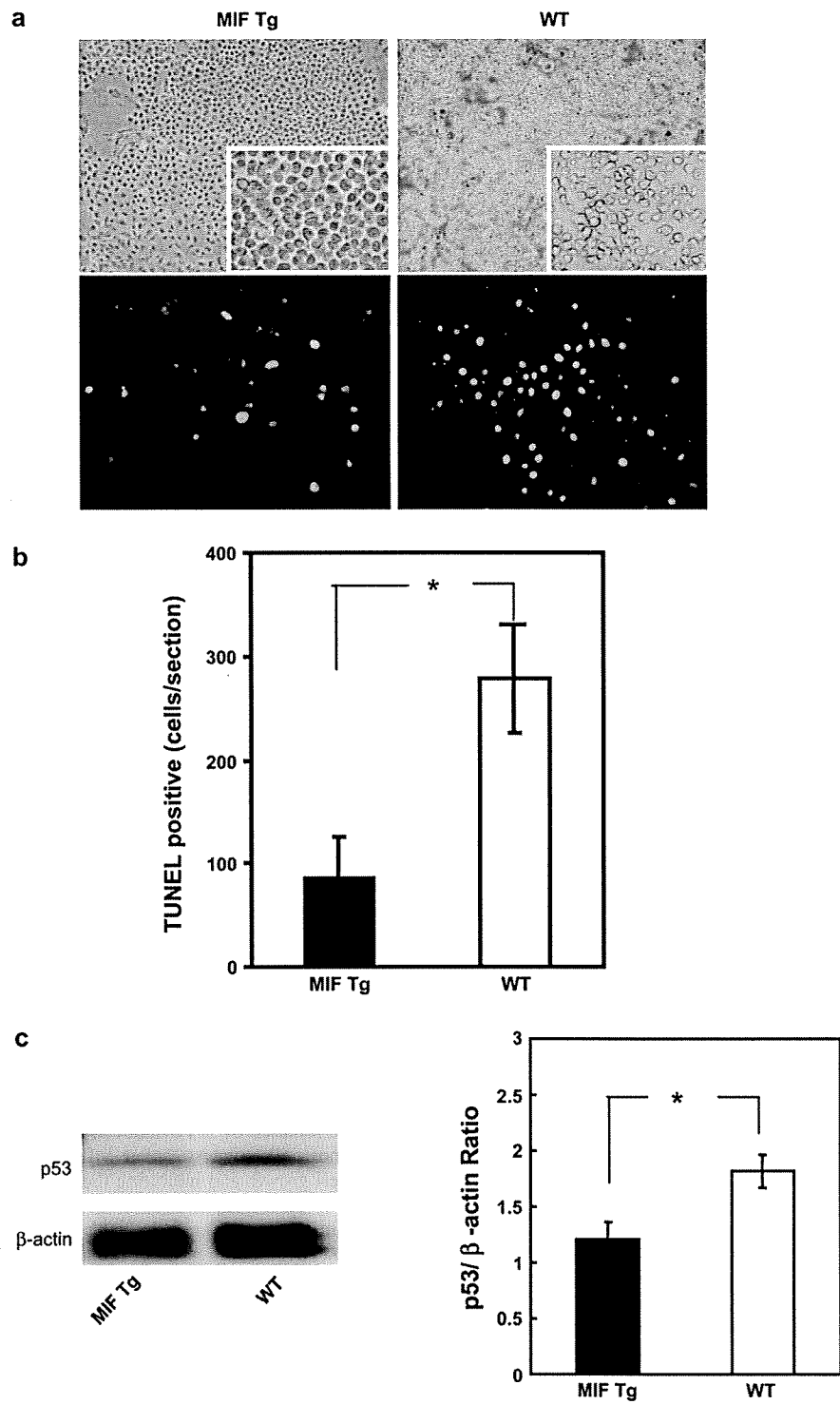

**Fig. 7.** UVB-induced apoptosis in cultured keratinocytes of MIF Tg and WT. (a) Cultured keratinocyte from the MIF Tg or WT mice were irradiated with UVB at 50 mJ/cm<sup>2</sup>. After 24 h, irradiated cells were analyzed for TUNEL assay. Upper panels indicate morphological pictures. Lower panels indicate TUNEL assay. (b) Apoptotic keratinocytes (TUNEL positive) from MIF Tg mice were significantly reduced compared with that of WT mice (\**P* < 0.005). (c) p53 protein expression of UVB-irradiated keratinocytes were analyzed using western blot. The relative amounts of proteins associated with specific antibodies were normalized by the intensities of  $\beta$ -actin. These data shown are representative of three independent experiments. p53 expression of MIF Tg keratinocytes was lower than that of WT mice (\**P* < 0.005).

## References

- Young, A.R. (1990) Cumulative effects of ultraviolet radiation on the skin: cancer and photoaging. *Semin. Dermatol.*, **9**, 25–31.
- Kraemer, K.H. (1997) Sunlight and skin cancer: another link revealed. *Proc. Natl Acad. Sci. USA*, **94**, 11–14.
- Fischer, S.M. *et al.* (1999) Chemopreventive activity of celecoxib, a specific cyclooxygenase-2 inhibitor, and indomethacin against ultraviolet light-induced skin carcinogenesis. *Mol. Carcinog.*, **25**, 231–240.
- Pentland, A.P. *et al.* (1999) Reduction of UV-induced skin tumors in hairless mice by selective COX-2 inhibition. *Carcinogenesis*, **20**, 1939–1944.
- Cleaver, J.E. *et al.* (2002) UV damage, DNA repair and skin carcinogenesis. *Front Biosci.*, **7**, d1024–d1043.
- Stenback, F. *et al.* (1998) p53 expression in skin carcinogenesis and its relationship to cell proliferation and tumour growth. *Eur. J. Cancer*, **34**, 1415–1424.
- Ansel, J.C. *et al.* (1988) The expression and modulation of IL-1 alpha in murine keratinocytes. *J. Immunol.*, **140**, 2274–2278.
- Kupper, T.S. *et al.* (1987) Interleukin 1 gene expression in cultured human keratinocytes is augmented by ultraviolet irradiation. *J. Clin. Invest.*, **80**, 430–436.
- Kirnbauer, R. *et al.* (1991) Regulation of epidermal cell interleukin-6 production by UV light and corticosteroids. *J. Invest. Dermatol.*, **96**, 484–489.
- Kock, A. *et al.* (1990) Human keratinocytes are a source for tumor necrosis factor alpha: evidence for synthesis and release upon stimulation with endotoxin or ultraviolet light. *J. Exp. Med.*, **172**, 1609–1614.
- Suganuma, M. *et al.* (2002) Discrete roles of cytokines, TNF-alpha, IL-1, IL-6 in tumor promotion and cell transformation. *Int. J. Oncol.*, **20**, 131–136.
- Bloom, B.R. *et al.* (1966) Mechanism of a reaction *in vitro* associated with delayed-type hypersensitivity. *Science*, **153**, 80–82.
- David, J.R. (1966) Delayed hypersensitivity *in vitro*: its mediation by cell-free substances formed by lymphoid cell-antigen interaction. *Proc. Natl Acad. Sci. USA*, **56**, 72–77.
- Bernhagen, J. *et al.* (1993) MIF is a pituitary-derived cytokine that potentiates lethal endotoxaemia. *Nature*, **365**, 756–759.
- Calandra, T. *et al.* (1994) The macrophage is an important and previously unrecognized source of macrophage migration inhibitory factor. *J. Exp. Med.*, **179**, 1895–1902.
- Lanahan, A. *et al.* (1992) Growth factor-induced delayed early response genes. *Mol. Cell Biol.*, **12**, 3919–3929.
- Wistow, G.J. *et al.* (1993) A macrophage migration inhibitory factor is expressed in the differentiating cells of the eye lens. *Proc. Natl Acad. Sci. USA*, **90**, 1272–1275.
- Bucala, R. (1996) MIF re-discovered: pituitary hormone and glucocorticoid-induced regulator of cytokine production. *Cytokine Growth Factor Rev.*, **7**, 19–24.
- Bacher, M. *et al.* (1997) Migration inhibitory factor expression in experimentally induced endotoxemia. *Am. J. Pathol.*, **150**, 235–246.
- Nishihira, J. (2000) Macrophage migration inhibitory factor (MIF): its essential role in the immune system and cell growth. *J. Interferon Cytokine Res.*, **20**, 751–762.
- Shimizu, T. *et al.* (1999) High expression of macrophage migration inhibitory factor in human melanoma cells and its role in tumor cell growth and angiogenesis. *Biochem. Biophys. Res. Commun.*, **264**, 751–758.
- Chesney, J. *et al.* (1999) An essential role for macrophage migration inhibitory factor (MIF) in angiogenesis and the growth of a murine lymphoma. *Mol. Med.*, **5**, 181–191.
- Hudson, J.D. *et al.* (1999) A proinflammatory cytokine inhibits p53 tumor suppressor activity. *J. Exp. Med.*, **190**, 1375–1382.
- Nemajerova, A. *et al.* (2007) Impaired DNA damage checkpoint response in MIF-deficient mice. *EMBO J.*, **26**, 987–997.
- Shimizu, T. *et al.* (1999) Ultraviolet B radiation upregulates the production of macrophage migration inhibitory factor (MIF) in human epidermal keratinocytes. *J. Invest. Dermatol.*, **112**, 210–215.
- Watanabe, H. *et al.* (2004) Ultraviolet A-induced production of matrix metalloproteinase-1 is mediated by macrophage migration inhibitory factor (MIF) in human dermal fibroblasts. *J. Biol. Chem.*, **279**, 1676–1683.
- Shimizu, T. *et al.* (1997) Macrophage migration inhibitory factor is an essential immunoregulatory cytokine in atopic dermatitis. *Biochem. Biophys. Res. Commun.*, **240**, 173–178.
- Sasaki, S. *et al.* (2004) Transgene of MIF induces podocyte injury and progressive mesangial sclerosis in the mouse kidney. *Kidney Int.*, **65**, 469–481.
- Akagi, Y. *et al.* (1997) Transcriptional activation of a hybrid promoter composed of cytomegalovirus enhancer and beta-actin/beta-globin gene in glomerular epithelial cells *in vivo*. *Kidney Int.*, **51**, 1265–1269.
- Noonan, F.P. *et al.* (2000) Accelerated ultraviolet radiation-induced carcinogenesis in hepatocyte growth factor/scatter factor transgenic mice. *Cancer Res.*, **60**, 3738–3743.
- Arad, S. *et al.* (2008) Topical thymidine dinucleotide treatment reduces development of ultraviolet-induced basal cell carcinoma in Ptch-1<sup>+/-</sup> mice. *Am. J. Pathol.*, **172**, 1248–1255.
- Levine, A.J. (1997) p53, the cellular gatekeeper for growth and division. *Cell*, **88**, 323–331.
- Kitaichi, N. *et al.* (2008) Macrophage migration inhibitory factor ameliorates UV-induced photokeratitis in mice. *Exp. Eye Res.*, **86**, 929–935.
- Fingerle-Rowson, G. *et al.* (2003) The p53-dependent effects of macrophage migration inhibitory factor revealed by gene targeting. *Proc. Natl Acad. Sci. USA*, **100**, 9354–9359.
- Martin, J. *et al.* (2008) Macrophage migration inhibitory factor (MIF) plays a critical role in pathogenesis of ultraviolet-B (UVB)-induced nonmelanoma skin cancer (NMSC). *FASEB J.*, **23**, 720–730.
- Moore, R.J. *et al.* (1999) Mice deficient in tumor necrosis factor-alpha are resistant to skin carcinogenesis. *Nat. Med.*, **5**, 828–831.
- Wilgus, T.A. *et al.* (2003) Inhibition of cutaneous ultraviolet light B-mediated inflammation and tumor formation with topical celecoxib treatment. *Mol. Carcinog.*, **38**, 49–58.
- Bach, J.P. *et al.* (2008) Role of MIF in inflammation and tumorigenesis. *Oncology*, **75**, 127–133.
- Meyer-Siegler, K. *et al.* (1998) Expression of macrophage migration inhibitory factor in the human prostate. *Diagn. Mol. Pathol.*, **7**, 44–50.
- Legendre, H. *et al.* (2003) Prognostic values of galectin-3 and the macrophage migration inhibitory factor (MIF) in human colorectal cancers. *Mod. Pathol.*, **16**, 491–504.
- Ren, Y. *et al.* (2003) Macrophage migration inhibitory factor: roles in regulating tumor cell migration and expression of angiogenic factors in hepatocellular carcinoma. *Int. J. Cancer*, **107**, 22–29.
- Kamimura, A. *et al.* (2000) Intracellular distribution of macrophage migration inhibitory factor predicts the prognosis of patients with adenocarcinoma of the lung. *Cancer*, **89**, 334–341.
- Rogge, L. (2002) A genomic view of helper T cell subsets. *Ann. N. Y. Acad. Sci.*, **975**, 57–67.
- Takahashi, N. *et al.* (1998) Involvement of macrophage migration inhibitory factor (MIF) in the mechanism of tumor cell growth. *Mol. Med.*, **4**, 707–714.
- Meyer-Siegler, K.L. *et al.* (2006) Inhibition of macrophage migration inhibitory factor or its receptor (CD74) attenuates growth and invasion of DU-145 prostate cancer cells. *J. Immunol.*, **177**, 8730–8739.
- Abe, R. *et al.* (2001) Regulation of the CTL response by macrophage migration inhibitory factor. *J. Immunol.*, **166**, 747–753.
- Hagemann, T. *et al.* (2007) Ovarian cancer cell-derived migration inhibitory factor enhances tumor growth, progression, and angiogenesis. *Mol. Cancer Ther.*, **6**, 1993–2002.

Received March 2, 2009; revised June 15, 2009; accepted June 20, 2009

parapoxviruses and the identification of a 39 kDa immunodominant protein. *Arch Virol* 1998; **143**: 2289–303.

- 5 Torfason EG, Gunadottir S. Polymerase chain reaction for laboratory diagnosis of orf virus infections. *J Clin Virol* 2002; **24**: 79–84.

### Melanonychia caused by *Stenotrophomonas maltophilia*

doi: 10.1111/j.1365-2230.2008.02752.x

Subungual melanomas often present initially as brown to black nail pigmentation, thus it is important to make a precise diagnosis in cases of melanonychia. Infection or colonization with bacteria or fungi is also known to cause melanonychia.<sup>1</sup> We describe a case of melanonychia caused by *Stenotrophomonas maltophilia* that was suspected to be melanoma.

A 54-year-old man was referred with a 1-year history of an enlarging area of pigmentation in the right great toenail. He was in good health and was taking no medication.

On examination, the great toe nail on his right foot showed partial thickening, onycholysis and irregular pigmentation over most of the nail plate (Fig. 1). Pigmentation of the proximal or lateral nail folds (Hutchinson's sign) was not observed.

Microscopy with potassium hydroxide showed no fungal component in the nail specimen. An excisional biopsy specimen was taken from the pigmented portion of the nail and underlying nail bed showed a large number of Gram-negative bacilli and dark-brown to black pigmentation within the nail plate. The pigmentation in the section disappeared after melanin digestion. Neither melanocyte proliferation nor hypermelanosis was observed in the underlying hyponychium.

Bacterial culture from the nail samples grew *S. maltophilia*, although fungal culture was negative. From these findings, the diagnosis of melanonychia due to *S. maltophilia* was established. After the resection operation, there was no further recurrence of nail pigmentation.

Melanonychia may be due to exogenous substances including bacterial, mycotic and blood pigments, or endogenous melanin pigmentation.<sup>1–3</sup> Bacterial pigmentation, most commonly due to *Pseudomonas aeruginosa* or *Proteus* spp., has a greenish or greyish hue.<sup>2</sup> However, in the present case, the colour was almost black. Melanocytic lesions were excluded by the excisional biopsy of the pigmented nail plate and underlying hyponychium, and the patient was diagnosed with melanonychia due to *S. maltophilia*.

To our knowledge, this is the first case report of melanonychia caused by *S. maltophilia*. *Stenotrophomonas maltophilia* is a nonfermentative Gram-negative bacillus



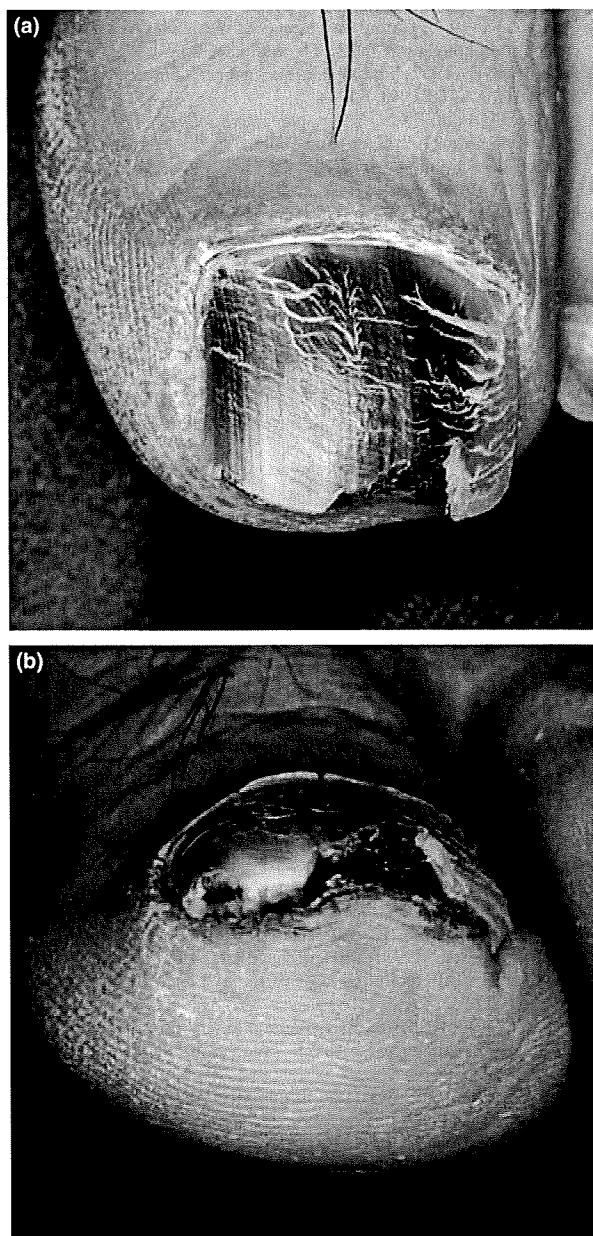

**Figure 1** Black discoloration of the first toe nail on the right foot. (a) The thickened, partly onycholytic nail plate with the intact nail fold. The distal portion of the nail had been cut into sections. (b) Pigmentation, mainly in the nail plate but also on the nail bed.

found in various environments such as water, soil, plants and food and in hospitals.<sup>4</sup> *Stenotrophomonas maltophilia* has emerged as an important pathogen capable of causing a broad spectrum of clinical syndromes including pneumonia, bacterial sepsis, urinary tract infections, endocarditis, meningitis and a variety of skin presentations including cellulitis, erythematous nodules, skin ulcers and acral necrosis.<sup>4</sup> *Stenotrophomonas maltophilia* is known to express the tyrosinase gene *mel* and has been shown to

produce melanin.<sup>5</sup> Production of melanin is thought to be linked to protection against environmental insults such as antibiotics.<sup>6</sup> The melanin derived from *S. maltophilia* probably contributed to the pigmentation of the nail plate in this case. Melanonychia caused by *S. maltophilia* may be misdiagnosed as a melanocytic lesion, because a Fontana–Masson stain is positive for nail melanin pigmentation due to *S. maltophilia*, which differs from the fluorescein and pyocyanin pigmentation due to *Pseudomonas aeruginosa*. The present case suggests that non-*Pseudomonas aeruginosa* bacteria such as *S. maltophilia* should be included in the list of causes of a black nail.

**E. Hamasaka, M. Akiyama, H. Hata, S. Aoyagi and H. Shimizu**

Department of Dermatology, Hokkaido University Graduate School of Medicine, North 15 West 7, Kita-ku, Sapporo 060-8638, Japan

E-mail: akiyama@med.hokudai.ac.jp

Conflict of interest: none declared.

Accepted for publication 12 November 2007

## References

- 1 Braun RP, Baran R, Le Gal FA *et al*. Diagnosis and management of nail pigmentations. *J Am Acad Dermatol* 2007; **56**: 835–47.
- 2 Haneke E, Baran R. Longitudinal melanonychia. *Dermatol Surg* 2001; **27**: 580–4.
- 3 Parlak AH, Goksugur N, Karabay O. A case of melanonychia due to *Candida albicans*. *Clin Exp Dermatol* 2006; **31**: 398–400.
- 4 Nicodemo AC, Garcia Paez JJ. Antimicrobial therapy for *Stenotrophomonas maltophilia* infections. *Eur J Clin Microbiol Infect Dis* 2007; **26**: 229–37.
- 5 Wang G, Aazaz A, Peng Z, Shen P. Cloning and overexpression of a tyrosinase gene *mel* from *Pseudomonas maltophilia*. *FEMS Microbiol Lett* 2000; **185**: 23–7.
- 6 Tan C-K, Liaw S-J, Yu C-J *et al*. Extensively drug-resistant *Stenotrophomonas maltophilia* in a tertiary care hospital in Taiwan: microbiologic characteristics, clinical features, and outcomes. *Diagn Microbiol Infect Dis* 2008; **60**: 205–10.

## A case of solitary collagenoma localized on the upper lip mimicking mucocele

doi: 10.1111/j.1365-2230.2008.02754.x

Collagenomas are rare hamartomatous malformations of the dermis, characterized by a proliferation of normal collagen tissue. We present a case of isolated (solitary) collagenoma arising in the upper lip, an uncommon location for this disease, and clinically mimicking mucocele.

A 56-year-old Japanese woman was referred to us with a 3-month history of an asymptomatic soft mass on the left upper lip. She was otherwise in good health. Her medical history was not relevant, and there was no family history of a similar disorder.

Physical examination found a slightly raised, soft, elastic, bluish-white nodule on the inner surface of the left upper labial mucosa (Fig. 1). The lesion was well demarcated, and measured 5 mm in diameter with a round shape and smooth surface. No lesions were observed on the trunk, limbs or any other body sites.

Because of the suspicion of mucocele, an excisional skin biopsy was taken for both diagnostic and therapeutic purposes. Histopathological examination found an increased number of collagen bundles in the dermis, which were arranged randomly (Fig. 2a). The collagen bundles stained strongly with Azan–Mallory stain, showing an intense blue colour (Fig. 2b). The lesion had no capsule and was relatively well-defined. Elastic van Gieson stain showed a mild decrease in elastic bundles. Based on the histopathological findings, a diagnosis of solitary collagenoma was made.

Collagenomas, also known as connective tissue naevi of the skin (hamartomas), are composed predominantly of collagen. According to the classification of the genetic inheritance pattern, they are classified as either inherited or acquired.<sup>1,2</sup> The inherited group includes familial cutaneous collagenoma and shagreen patches of tuberous sclerosis, which are inherited in an autosomal dominant matter. The acquired group includes eruptive collagenomas and isolated collagenomas. In both familial and eruptive collagenomas, lesions are characterized clinically by asymptomatic, multiple, skin-coloured papules and nodules distributed symmetrically on the trunk and upper arms.<sup>1,2</sup> In contrast, isolated collagenoma is sporadic, localized to only one body region, and not associated with any disease.

In our patient, the diagnosis of isolated collagenoma, rather than eruptive collagenoma, was made because the lesion was a solitary nodule on the lip, and the patient had no family history of the condition.

The aetiology of collagenomas is still unknown. However, acquired collagenomas occur commonly on trauma-



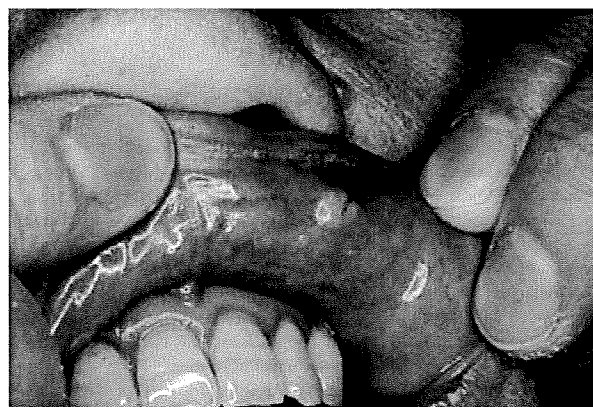

**Figure 1** A bluish-white nodule mimicking a mucocele on the inner mucosa of the upper lip.