mutations located in different parts of OPTN protein may originate in the modifications of different protein binding sites. OPTN was originally reported as the second protein (FIP-2) interacting with adenovirus protein E3-14.K (Li et al., 1998) and utilizing TNF-alpha or Fas-ligand pathways to mediate apoptosis, inflammation, and vasoconstriction (Sarfarazi et al., 2003). OPTN is known to interact with a number of proteins to perform multiple cellular functions: Rab8 for vesicle trafficking, Huntingtin for membrane trafficking, transcription factor IIIA and FOS for transcriptional activation (Rezaie et al., 2002; Hattula et al., 2000). Because OPTN is capable of interacting with multiple proteins, it is feasible that the E50K mutation can cause glaucoma by functionally affecting one or more protein interactions. Due to the location of the E50K mutation at the N-terminus of the OPTN protein, we speculated that interaction with Rab8 would be affected. Rab8 belongs to a family of small GTP-binding proteins which act as regulators of multiple cellular processes. Rab GTPases regulate all stages of membrane trafficking, including vesicle transport, cargo sorting, transport, tethering, and fusion (Zerial et al., 2001). Rab8 has been shown to be involved in polarized membrane transport and regulation of vesicular transport from the trans-golgi network (Huber et al., 1993). Docking and fusion of rhodopsin is impaired in photoreceptors by mutated Rab8 (Moritz et al., 2001), while treatment with antisense oligo to Rab8 inhibited membrane traffic in hippocampal neurons leading to

inhibition of neurite outgrowth. The Rab8 GTPase regulates apical protein localization in intestinal cells and cooperates with Bardet-Biedl syndrome proteins to promote ciliary membrane biogenesis (Sato et al., 2007; Nachury et al., 2007). Recently, OPTN was demonstrated to protect survival of NIH3T3 cells under oxidative stress by relocating to the nucleus in a Rab8-dependent manner, while OPTN E50K lost the ability to translocate itself to the nucleus (De Marco et al., 2006). OPTN was shown to be a link between Rab8 and myosin VI to Golgi complex. It plays a central role in Golgi ribbon formation and exocytosis (Sahlender et al., 2005). These data suggest that OPTN-Rab8 interaction is essential for Rab8 function and that disruption of Rab8-OPTN interaction may cause irregular transport within the cells. Gene mutations observed in NTG patients including E50K were located near the first zinc-finger domain which was predicted to be a binding site for Rab8 (Hattula et al., 2000). Additionally, glutamic acid at amino acid 50 is well conserved in 8 different species. Our data demonstrate that E50K mutation abolished interaction of OPNT with all forms of Rab8 on the Golgi complex.

Finally, we identified a three generation family with 4 NTG patients, all of whom carry the OPTN E50K mutation (Fig. 8). OCT analysis demonstrated morphological abnormality at the NFL, GCL and IPL in NTG patients as seen in OPTN E50K Tg mice (Fig. 8). These observation follow previous glaucoma reports showing thinning of the

NFL, GCL, IPL, and INL even before the detectable visual field changes occur (Tan et al., 2008; Guedes et al., 2003; Medeiros et al., 2005; Wassle et al., 1989).

In summary, we have proven that the E50K mutation in the *OPTN* gene can lead to NTG in mice. Although further studies are required to fully understand the detailed mechanism of disease progression, we obtained basic information about the affects of E50K mutation at molecular, cellular, and tissue levels. Due to the fact that OPTN interacts with multiple proteins involved in multiple levels of regulation, it is likely that different mutations in the *OPTN* gene may affect diverse cellular pathways. If Rab8 function is altered by *OPTN* mutation, it is likely that exocytosis of proteins regulated by the vesicle transport are affected in RGC or astrocytes. Following this path, the next question would be whether such alteration of protein secretion really exists, and what protein(s) would be involved. If these proteins can be identified, it may serve as potential therapeutic approach to treat patients with *OPTN* E50K mutation.

Reference

Alward WL, Kwon YH, Kawase K, Craig JE, Hayreh SS, Johnson AT, Khanna CL, Yamamoto T, Mackey DA, Roos BR, Affatigato LM, Sheffield VC, Stone EM (2003) Evaluation of optineurin sequence variations in 1,048 patients with open-angle glaucoma. Am J Ophthalmol 136:904-910.

Anborgh PH, Godin C, Pampillo M, Dhami GK, Dale LB, Cregan SP, Truant R, Ferguson SS (2005) Inhibition of metabotropic glutamate receptor signalling by the huntingtin binding protein optineurin. J Biol Chem 280:34840-34848.

Aung T, Rezaie T, Okada K, Viswanathan AC, Child AH, Brice G, Bhattacharya SS, Lehmann OJ, Sarfarazi M, Hitchings RA (2005) Clinical features and course of patients with glaucoma with the E50K mutation in the optineurin gene. Invest Ophthalmol Vis Sci 46:2816-2822.

Chalasani ML, Radha V, Gupta V, Agarwal N, Balasubramanian D, Swarup G (2007) A glaucoma-associated mutant of optineurin selectively induces death of retinal ganglion cells which is inhibited by antioxidants. Invest Ophthal Vis Sci 48:1607-1614.

Coban BE, Pearcb AC, Jokelainen PT, Bobr DF (2003) Optic disc imaging in conscious rats and mice. Invest Ophthal Vis Sci 44:160-163.

Colland F, Jacq X, Trouplin V, Mousin C, Groizeleau C, Hamburger A, Meil A, Wojcik J, Legrain P, Gauthier JM (2004) Functional proteomics mapping of a human signaling pathway. Genome Res 14 :1324-1332.

De Marco N, Buono M, Troise F, Diez-Roux G (2006) Optineurin increases cell survival and translocates to the nucleus in a Rab8-dependent manner upon an apoptotic stimulus. J Biol Chem 281:16147-16156.

Faber PW, Barnes GT, Srinidhi J, Chen J, Gusella JF, MacDonald ME (1998) Huntingtin interacts with a family of WW domain proteins. Hum Molec Genet 7:1463-1474.

Guedes V, Schuman JS, Hertzmark E, Wollstein G, Correnti A, Mancini R, Lederer D, Voskanian S, Velazquez L, Pakter HM, Pedut-Kloizman T, Fujimoto JG, Mattox C (2003) Optical coherence tomography measurement of macular and nerve fiber layer thickness in normal and glaucomatous human eyes. Ophthalmology 110:177-89.

Hama H, Saito A, Takeda T, Tanuma A, Xie Y, Sato K, Kazama JJ, Gejyo F (2004) Evidence Indicating that renal tubular metabolism of leptin is mediated by megalin but

not by the leptin receptors. *Endocrinol* 145:3935-3940.

Harada T, Harada C, Nakamura K, Quah HM, Okumura A, Namekata K, Saeki T, Aihara M, Yoshida H, Mitani A, Tanaka K (2007) The potential role of glutamate transporters in the pathogenesis of normal tension glaucoma. J Clin Invest 117:1763-70.

Hattula K, Peranen J (2000) FIP-2, a coiled-coil protein, links Huntingtin to Rab8 and modulates cellular morphogenesis. Curr Biol 10:1603-1606.

Howell GR, Libby RT, Jakobs TC, Smith RS, Phalan FC, Barter JW, Barbay JM, Marchant JK, Mahesh N, Porciatti V, Whitmore AV, Masland RH, John SW (2007) Axons of retinal ganglion cells are insulted in the optic nerve early in DBA/2J glaucoma. J Cell Biol 179:1523-37.

Huber LA, Pimplikar S, Parton RG, Virta H, Zerial M, Simons K (1993) Rab8, a small GTPase involved in vesicular traffic between the TGN and the basolateral plasma membrane. J Cell Biol 123:35-45.

Iwase A, Suzuki Y, Araie M, Yamamoto T, Abe H, Shirato S, Kuwayama Y, Mishima HK, Shimizu H, Tomita G, Inoue Y, Kitazawa Y; Tajimi Study Group, Japan Glaucoma Society (2004) The prevalence of primary open-angle glaucoma in Japanese: the Tajimi Study. Ophthalmology 111:1641-8.

Jakobs TC, Libby RT, Ben Y, John SW, Masland, RH (2005) Retinal ganglion cell degeneration is topological but not cell type specific in DBA/2J mice. J Cell Biol 171:313-325.

Li Y, Kang J, Horwitz MS (1998) Interaction of an adenovirus E3 14.7-kilodalton protein with a novel tumor necrosis factor alpha-inducible cellular protein containing leucine zipper domains. Mol Cell Biol 18:1601-1610.

Machida S, Gotoh Y, Toba Y, Ohtaki A, Kaneko M, Kurosaka D (2008) Correlation between photopic negative response and retinal nerve fiber layer thickness and optic disc topography in glaucomatous eyes. Invest Ophthalmol Vis Sci 49:2201-7.

Medeiros FA, Zangwill LM, Bowd C, Vessani RM, Susanna R Jr, Weinreb RN (2005) Evaluation of retinal nerve fiber layer, optic nerve head, and macular thickness

measurements for glaucoma detection using optical coherence tomography. Am J Ophthalmol 139:44-55.

Miyamoto-Sato E, Ishizaka M, Horisawa K, Tateyama S, Takashima H, Fuse S, Sue K, Hirai N, Masuoka K, Yanagawa H (2005) Cell-free cotranslation and selection using in vitro virus for high-throughput analysis of protein-protein interactions and complexes. Genome Res 15:710-717.

Monemi S, Spaeth G, DaSilva A, Popinchalk S, Ilitchev E, Liebmann J, Ritch R, Heon E, Crick RP, Child A, Sarfarazi M (2005) Identification of a novel adult-onset primary open-angle glaucoma (POAG) gene on 5q22.1. Hum Mol Genet 14:725-733.

Moreland RJ, Dresser ME, Rodgers JS, Roe BA, Conaway JW, Conaway RC, Hanas JS (2000) Identification of a transcription factor IIIA-interacting protein. Nucleic Acids Res 28:1986-1993.

Moritz OL, Tam BM, Hurd LL, Peranen J, Deretic D, Papermaster DS (2001) Mutant rab8 Impairs docking and fusion of rhodopsin-bearing post-Golgi membranes and causes cell death of transgenic Xenopus rods. Mol Biol Cell 12:2341-2351.

Nachury MV, Loktev AV, Zhang Q, Westlake CJ, Peränen J, Merdes A, Slusarski DC, Scheller RH, Bazan JF, Sheffield VC, Jackson PK (2007) A core complex of BBS proteins cooperates with the GTPase Rab8 to promote ciliary membrane biogenesis. Cell 129:1201-13.

Park BC, Shen X, Samaraweera M, Yue BY (2006) Studies of optineurin, a glaucoma gene: Golgi fragmentation and cell death from overexpression of wild-type and mutant optineurin in two ocular cell types. Am J Pathol 169:1976-89.

Quigley HA (1996) Number of people with glaucoma worldwide. Br J Ophthalmol 80:389-393.

Quigley HA, Broman AT (2006) The number of people with glaucoma worldwide in 2010 and 2020. Br J Ophthalmol 90:262-267.

Rangaswamy NV, Shirato S, Kaneko M, Digby BI, Robson JG, Frishman LJ (2007) Effects of Spectral Characteristics of Ganzfeld Stimuli on the Photopic Negative Response (PhNR) of the ERG. Invest Ophthalmol Vis Sci 48:4818-28.

Rezaie T, Child A, Hitchings R, Brice G, Miller L, Coca-Prados M, Heon E, Krupin T, Ritch R, Kreutzer D, Crick RP, Sarfarazi M (2002) Adult-onset primary open-angle glaucoma caused by mutations in optineurin. Science 295:1077-1079.

Sahlender DA, Roberts RC, Arden SD, Spudich G, Taylor MJ, Luzio JP, Kendrick-Jones J, Buss F (2005) Optineurin links myosin VI to the Golgi complex and is involved in Golgi organization and exocytosis. J Cell Biol 169:285-95.

Sarfarazi M, Rezaie T (2003) Optineurin in primary open angle glaucoma. Ophthalmol Clin North Am 16:529-541.

Sato T, Mushiake S, Kato Y, Sato K, Sato M, Takeda N, Ozono K, Miki K, Kubo Y, Tsuji A, Harada R, Harada A (2007) The Rab8 GTPase regulates apical protein localization in intestinal cells. Nature 448:366-9.

Senatorov V, Malyukova I, Fariss R, Wawrousek EF, Swaminathan S, Sharan SK, Tomarev S (2006) Expression of mutated mouse myocilin induces open-angle glaucoma in transgenic mice. J Neurosci 2006 26:11903-14.

Stoilov I, Akarsu AN, Sarfarazi M (1997) Identification of three different truncating mutations in cytochrome P4501B1 (CYP1B1) as the principal cause of primary congenital glaucoma (Buphthalmos) in families linked to the GLC3A locus on chromosome 2p21. Hum Mol Genet 6:641-7.

Stone EM, Fingert JH, Alward WL, Nguyen TD, Polansky JR, Sunden SL, Nishimura D, Clark AF, Nystuen A, Nichols BE, Mackey DA, Ritch R, Kalenak JW, Craven ER, Sheffield VC (1997) Identification of a gene that causes primary open angle glaucoma. Science 275:668-70.

Tan O, Li G, Lu AT, Varma R, Huang D; Advanced Imaging for Glaucoma Study Group (2008) Mapping of macular substructures with optical coherence tomography for glaucoma diagnosis. Ophthalmology 115:949-56.

Wang L, Cioffi GA, Cull G, Dong J, Fortune B (2002) Immunohistologic evidence for retinal glial cell changes in human glaucoma. Invest Ophthalmol Vis Sci 43:1088-94.

Wässle H, Grünert U, Röhrenbeck J, Boycott BB (1989) Cortical magnification factor and the ganglion cell density of the primate retina. Nature 341:643-6.

Watanabe T, Raff MC (1988) Retinal astrocytes are immigrants from the optic nerve. Nature 332:834-7.

Willoughby CE, Chan LL, Herd S, Billingsley G, Noordeh N, Levin AV, Buys Y, Trope G, Sarfarazi M, Heon E (2004) Defining the pathogenicity of optineurin in juvenile open-angle glaucoma. Invest Ophthalmol Vis Sci 45:3122-3130.

Zerial M, McBride H (2001) Rab proteins as membrane organizers. Nat Rev Mol Cell Biol 2:107-117.

FIGURE LEGENDS

Figure 1.

Development of transgenic mouse over expressing OPTN.

A, Schematic diagram of the OPTN constructs used in this study. The green region corresponds to the OPTN protein. Positions of mutations and deletions are shown in red. The HA tag is marked by yellow color. The CAGGS region corresponds to the

chicken beta-actin promoter. ***B,*** Fundus photographs of normal, Wt and E50K Tg mouse eyes at 16 month. Curvature of the retinal vessels indicates the excavation of the area including the optic disc in E50K Tg mouse eye. ***C,*** Total expression of endogenous and mutant OPTN (red) in the retina of normal and E50K Tg mice at 16 month. Anti-OPTN antibody and Anti-HA antibody were used to detect endogenous and mutant OPTN respectively. Scale bar, 50 μm.

Figure 2.

RGC loss and thinning of the retina thickness in the peripheral retina.

A, staining of retina sections of 16 month old normal and Tg mice. Scale bar, 200 μm (upper panel), 50 μm (lower panel). ***B,*** Quantification of the RGC number and retina thickness of 16 month old normal and Tg mice (n=6). Only 50K Tg mice at 16 months showed significant RGC loss and thinning of retina (**$p<0.01$).**C,** Quantification of the RGC number and retina thickness during development of E50K Tg mice(n=6). Tg mice showed statistically significant RGC loss and thinning of the retina starting from 12 months of age. **D,** Impaired ERG in E50K Tg mice. The amplitude of the PhNR by E50K Tg mice decreased and removed the negative wave to the transient b-wave (arrow), suggesting RGC loss and other abnormality.

Figure 3.

Histopathology of retina and optic nerve of 16 month old Wt and E50K Tg mouse eyes.

A, Immunolabeling of the retina sections with calretinin, a specific marker for RGCs and amacrine cells. Synapse disruption was observed in the E50K Tg mouse retina (arrow). Scale bar, 20 μm. ***B,*** Hematoxylin-eosin staining and immunostaining with antibodies against tubulin ß III isoform in the optic nerve region. Significant thinning of the nerve fiber layer and the excavation of optic disc (arrow) was observed in E50K Tg mice. Scale bar, 100 μm.

Figure 4.

RGC degeneration in E50K Tg mice.

A, Immunostaining of normal, Wt, and E50K Tg mouse whole retinas with antibodies against SMI32, a specific marker of large type RGCs. Scale bar, 500 μm. White box indicate the location of photographs in lane B. **B,** Thinning of NFL, RGC loss. Scale bar, 50 μm. **C,** RGC axon abnormality (arrows) was also observed. Scale bar, 50 μm.

Figure 5.

Glia cells death in E50K Tg mice.

A, B, Flat mount retina of *E50K* Tg mice was double immunostained with SMI32 (red) and active caspase-3 (green) antibodies. Apoptotic cells were observed only in the whole mount retina of E50K Tg mice. Scale bar, 100 μm. **C-E,** Flat mount retina of E50K Tg mice was also double immunostained with active caspase-3 (green) and GFAP (red) antibodies showing apoptosis of astrocytes. Scale bar, 50 μm. **F,** Apoptotic astrocytes (green) in peripheral retina. **G,** Apoptotic astrocytes (green) in central retina. Scale bar, 100 μm.

Figure 6

IOP measurements for Wt and E50K Tg mice.

A, impact-rebound tonometer and ***B,*** optical interferometry tonometer. Both methods gave normal IOP of 15 +/-1 mmHg for Tg mice at all ages examined (n=6).

Figure 7

Disruption of OPTN-Rab8 interaction by E50K mutation.

A, A diagram of cDNA constructs used in experiments to study protein-protein interaction. ***B,*** The protein-protein interaction of OPTN Wt and E50K with Rab8 Wt, T22N inactive form, and Q67L active form as measured in RGC-5 cells. Interaction of OPTN Wt and Q67L active form of Rab8 increased two and five times over Rab8 Wt

or T22N inactive form of Rab8 protein, respectively (**$p<0.01$). OPTN E50K did not show any interaction with any construct including the active form of Rab8 (n=6). ***C,*** Protein interaction of Wt or mutant OPTN E50K with Rab8 was measured by QCM technique. A sharp drop of QCM frequency was observed when control OPTN Wt was injected as guest sample, confirming the previous reports of OPTN-Rab8 interaction. Mutant OPTN E50K showed no interaction with Rab8. ***D,*** GST Pull-down assay to determine OPTN E50K-Rab8 interaction. The fusion protein GST-Rab8 was used for *in vitro* binding assay with purified OPTN Wt and OPTN E50K protein. For negative control OPTN Wt and OPTN E50K were reacted with GST alone (lane 1 & 2). *In vitro* translated OPTN Wt and OPTN E50K were analyzed by SDS-PAGE to show the protein size (lane 6 & 7). OPTN E50K showed significant loss of interaction with Rab8 compare with OPTN Wt (lane 3 & 4, graph). The illustration shows a diagram of the interaction experiment. ***E,*** Immunostaining the OPTN-Rab8 complex (green) with Golgi marker GM130 (red), indicate that these interactions take place adjacent to the Golgi network.

Figure 8.

NTG patient with OPTN E50K mutation.

A, A pedigree of a NTG family with OPTN E50K mutation. The patients were diagnosed as NTG with glaucomatous optic neuropathy and visual field loss. ***B,*** Optical coherence tomography (Cirrus HD-OCT, Carl Zeiss Meditec, Dublin , CA) and visual field test (Humphrey Field Analyzer, Carl Zeiss Medic, Dublin, CA) were shown on patient 2 and unrelated normal control. The retinal NFL thinning and glaucomatous visual field loss were observed in patients.

A

ATG
CAGGS promoter
HA
OPTN
1st LZ
2nd LZ
E50K
H486R

B

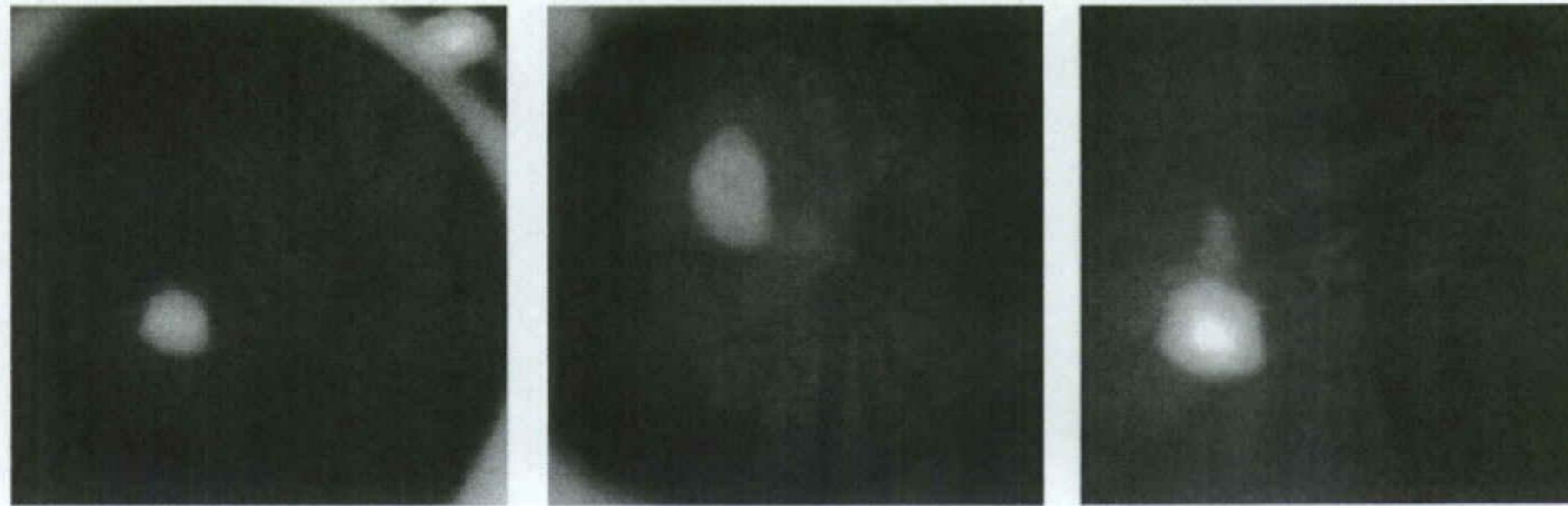

C

Endogenous OPTN
Mutant OPTN
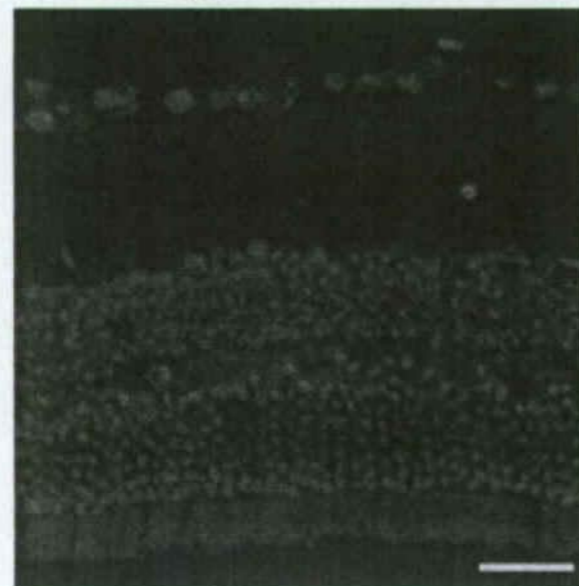

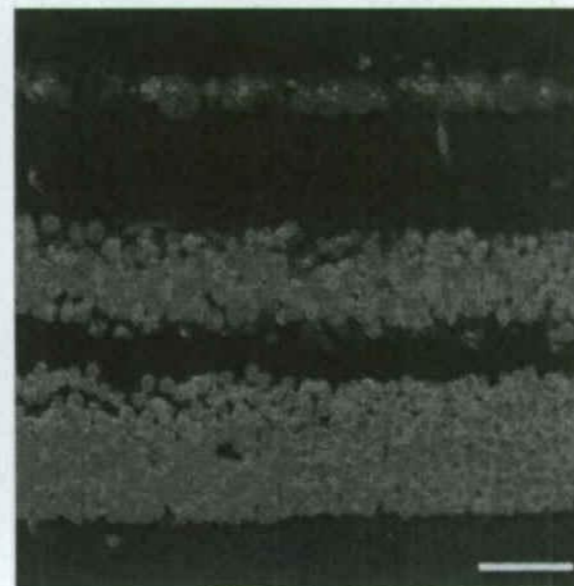

Ganglion cell layer
Inner plexiform layer
Inner nuclear layer
Outer plexiform layer
Outer nuclear layer
Segments of rods and cones

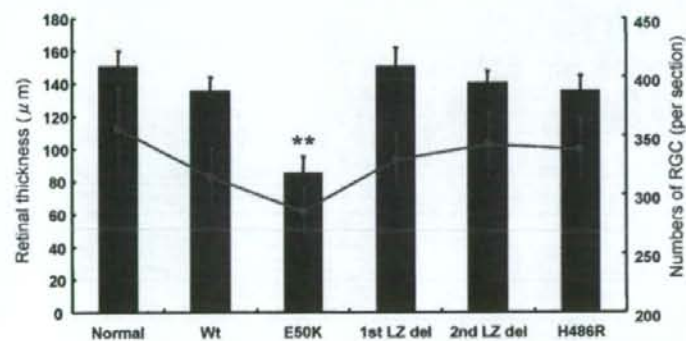

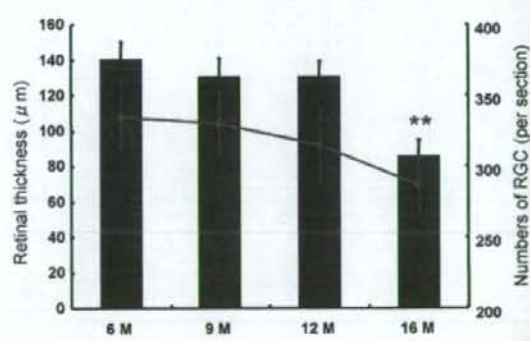

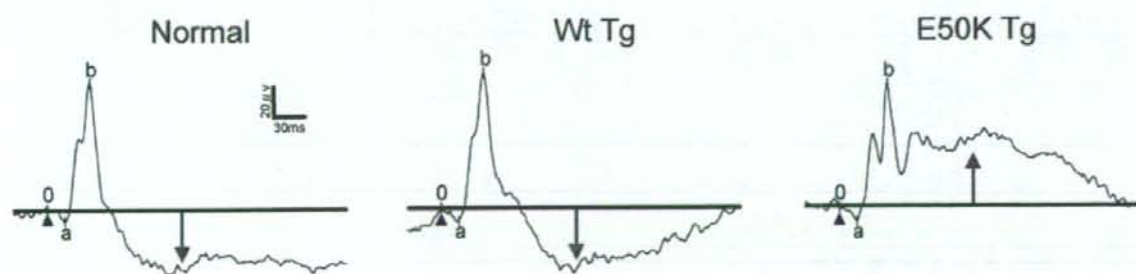

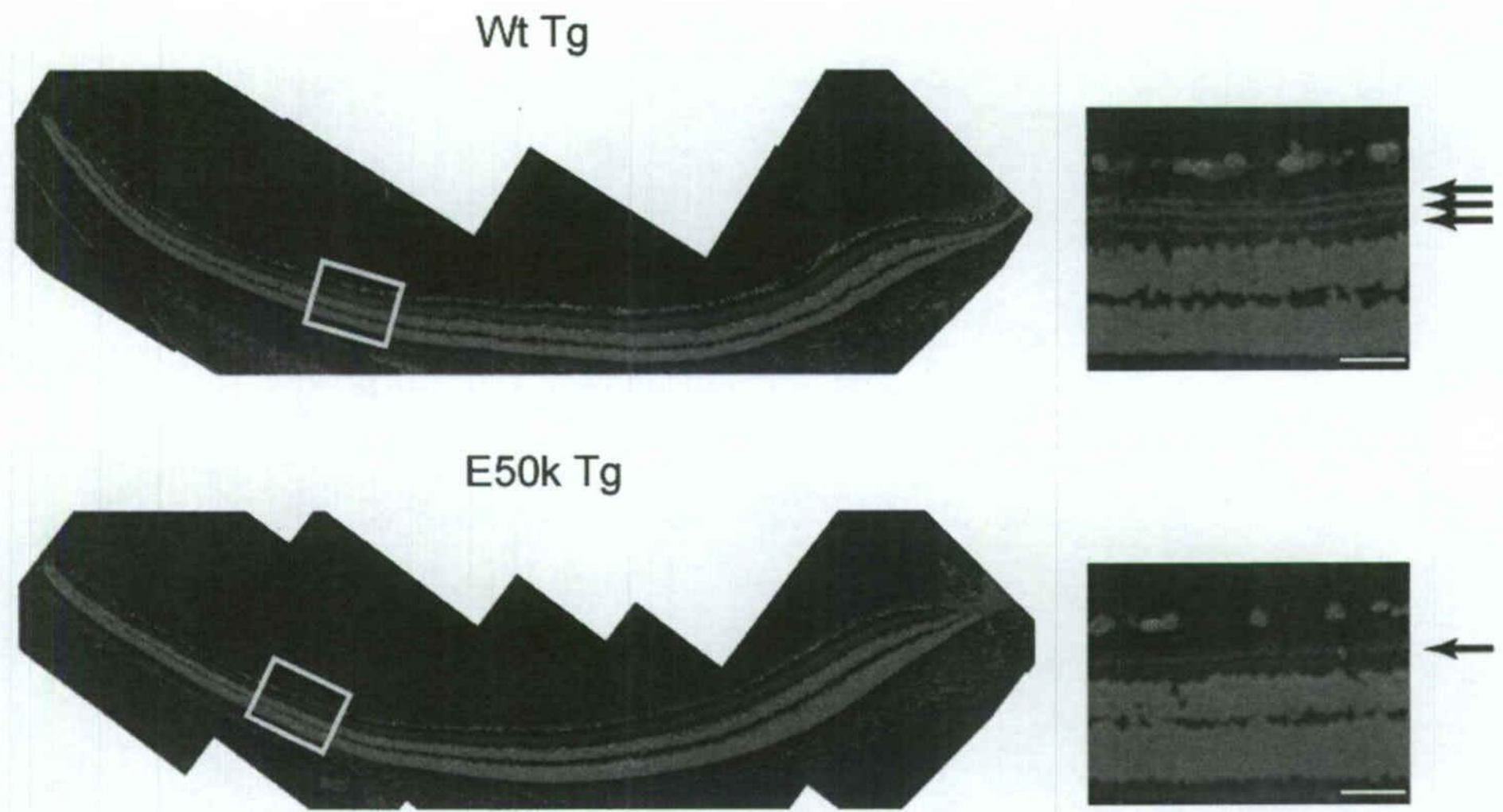

A
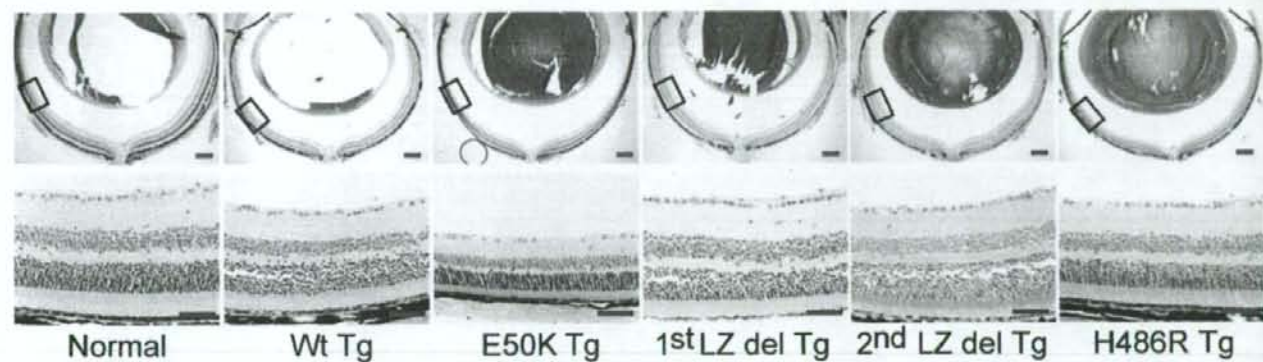

Normal
Wt Tg
E50K Tg
1st LZ del Tg
2nd LZ del Tg
H486R Tg

B
Retinal thickness (μm)
Numbers of RGC (per section)
**
Normal
Wt
E50K
1st LZ del
2nd LZ del
H486R

C
Retinal thickness (μm)
Numbers of RGC (per section)
**
6 M
9 M
12 M
16 M

D
Normal
Wt Tg
E50K Tg
20 μV
30ms
b
0
a

A

Wt Tg

E50k Tg

B