Monden M,et ai.   Subunit overexpression in gemcitabine resistance of human pancreatic cancer   Human equilibrative nucleoside transporter   J., as a predictor of 5-fluororacil resistance in human pancreatic cancer   Combination therapy of human pancreatic cancer   S-fluororacil resistance in human pancreatic cancer implanted in nude mice by oral fluoropyrimidine anticancer agent (S-1) with interferon-alpha.   Miyake K, Shimada M,et al.   Shima	発表者名	論文タイトル	発表雑誌名	巻.	頁	年
resistance of human pancreatic cancer  Human equilibrative nucleoside transporter 1, as a predictor of 5-fluorouracil resistance in human pancreatic cancer  Miyake K, Shimada M,et al.  Role of thymidine phosphorylase and orotate phosphoribosyltransferase mRNA expression and its ratio to dihydropyrimidine dehydrogenase in the prognosis and clinicopathological features of patients with pancreatic cancer.  Ohuchida J, Tanaka M,et al.  Pylorus-preserving pancreatoduodenectomy: Pyamaguchi H, Tanaka M,et al.  Ohuchida K, Tanaka M,et al.	Nakahira S,	Involvement of ribonucleotide reductase M1		120	1355-1363	
Tsujie M., Monden M., et al. 1, as a predictor of 5-fluorouracil resistance in human pancreatic cancer  Miyake K, Shimada M., et al. 2007  Miyake K, Shimada M., et al. 2008  Miyake K, Chemother Pharmacol. 2007  Miyasaka Y, Tanaka M., et al. 2008  M	Monden M, et ai.	, ,				
Monden M, et ai. 1, as a predictor of 5-fluorouracil resistance in human pancreatic cancer miplanted in nude mice by oral fluoropyrimidine anticancer agent (S-I) with interferon-alpha.  Miyake K, Shimada M, et al. Role of thymidine phosphorylase and cortate phosphoribosyltransferase mRNA expression and its ratio to dihydropyrimidine dehydrogenase in the prognosis and clinicopathological features of patients with pancreatic cancer.  Ohuchida J, Polorus-preserving pancreatoduodenectomy: preoperative pancreatic function and outcome  Yamaguchi H, Tascin overexpression in intraductal papillary mucinous neoplasms, and carcinomas) of the pancreas, correlated with increased histological grade.  Ohuchida K, S100A6 is increased in a stepwise manner during pancreatic carcinogenesis: clinical value of expression analysis in 98 pancreatic plice samples.  Yamada D, Tanaka M, et al. Increased expression of ADAM 9 and ADAM 15 mRNA in pancreatic cancer.  Miyasaka Y, Tanaka M, et al. ADAM 15 mRNA in pancrease: cancer.  Miyasaka Y, Tanaka M, et al. ADAM 15 mRNA in pancrease: cancer.  Miyasaka Y, Tanaka M, et al. ADAM 15 mRNA in pancrease: cancer.  Nakamura M, Lanaka M, et al. ADAM 15 mRNA in pancrease: cancer.  Nakamura M, Lanaka M, et al. Cal pancrease and the pancrease.  Nakamura M, Lanaka M, et al. Cal pancrease and pancrease.  Nakamura M, Lanaka M, et al. Cal pancrease and pancrease.  Nakamura M, Lanaka M, et al. Cal pancrease and pancrease.  Nakamura M, Lanaka M, et al. Cal pancrease and pancrease.  Nakamura M, Lanaka M, et al. Cal pancrease and pancrease.  Nakamura M, Lanaka M, et al. Cal pancrease and pancrease.  Nakamura M, Lanaka M, et al. Cal pancrease and pancrease.  Nakamura M, Lanaka M, et al. Cal pancrease and pancrease.  Nakamura M, Lanaka M, et al. Cal pancrease and pancrease.  Nakamura M, Lanaka M, et al. Cal pancrease and pancrease.  Nakamura M, Lanaka M, et al. Cal pancrease and pancrease and pancrease.  Nakamura M, Lanaka M, et al. Cal pancrease and pancrease.  Nakamura M, Lanaka M, et al. Cal pancrease and pa				<u> </u>		
S-Fluorouracil resistance in human pancreatic cancer			Anticancer Res.	27	2241-2249	2007
Dancreatic cancer	Monden M,et ai.			ł		
Miyake K, Shimada M,et al.  Ohuchida J, Tanaka M,et al.  Panaguchi H, Tanaka M,et al.  Ohuchida K, Tanaka M						
Shimada M, et al. cancer implanted in nude mice by oral fluoropyrimidine anticancer agent (S-1) with interferon-alpha.  Miyake K, Shimada M, et al. Role of thymidine phosphorylase and orotate phosphoribosyltransferase mRNA expression and its ratio to dihydropyrimidine dehydrogenase in the prognosis and clinicopathological features of patients with pancreatic cancer.  Pylorus-preserving pancreatoduodenectomy: properative pancreatic function and outcome  Paramaguchi H, Tanaka M, et al. Pascin overexpression in intraductal papillary mucinous neoplasms, and carcinomas) of the pancreas, correlated with increased histological grade.  Ohuchida K, Tanaka M, et al. Slook 6 is increased in a stepwise manner during pancreatic carcinogenesis: clinical value of expression analysis in 98 pancreatic pluce samples.  Yamada D, Increased expression of ADAM 9 and ADAM 15 mRNA in pancreatic cancer.  Miyasaka Y, The role of the DNA damage checkpoint pathway in intraductal papillary mucinous neoplasms of the pancreas.  Nakamura M, Tanaka M, et al. Anti-patched-I antibodies suppress hedgehog signaling pathway and pancreatic cancer proliferation.  Nakamura M, Baba H, et al. Induction of inlerleukin-8(CXCL-8) by tumor necrosis factor-a and lenkemia inhibitory factor in pancreas carcinoma cells; Impact of CXCL-8 as an autocrine growth factor  Minagawa M, Matsuyama Y, et al. Report of the 17th nationwide follow-up  Matsuyama Y, et al. Report of the 17th nationwide follow-up  Hepatology 37 676-691 2007		<del></del>				
al.   fluoropyrimidine anticancer agent (S-1)   with interferon-alpha.   Role of thymidine phosphorylase and orotate phosphoribosyltransferase mRNA expression and its ratio to dihydropyrimidine dehydrogenase in the prognosis and clinicopathological features of patients with pancreatic cancer.   Pancreas   S4   913-916   2007			I .	59	113-126	2007
Miyake K, Shimada M, et al.  Miyake K, Shimada M, et al.  Ohuchida J, Tanaka M, et al.  Ohuchida K, Tanaka M, et al.  Ohuchida						Ì
Miyake K, Shimada M,et al.  Role of thymidine phosphorylase and orotate phosphoribosyltransferase mRNA expression and its ratio to dihydropyrimidine dehydrogenase in the prognosis and clinicopathological features of patients with pancreatic cancer.  Ohuchida J, Tanaka M,et al.  Pylorus-preserving pancreatoduodenectomy: properative pancreatic function and outcome  Yamaguchi H, Tanaka M,et al.  Pascin overexpression in intraductal papillary mucinous neoplasms (adenomas, borderline neoplasms, and carcinomas) of the pancreas, correlated with increased histological grade.  Ohuchida K, Tanaka M,et al.  S100A6 is increased in a stepwise manner during pancreatic carcinogenesis: clinical value of expression analysis in 98 pancreatic piuce samples.  Yamada D, Increased expression of ADAM 9 and ADAM 15 mRNA in pancreatic cancer.  Miyasaka Y, Tanaka M,et al.  Miyasaka Y, Tanaka M,et al.  The role of the DNA damage checkpoint pathway in intraductal papillary mucinous neoplasms of the pancreas.  Nakamura M, Tanaka M,et al.  Anti-patched-1 antibodies suppress hedgehog signaling pathway and pancreatic cancer proliferation  Hirota M, Baba H,et al.  Local pancreatic resection with preoperative endoscopic transpapillary stenting.  Kamohara H, Baba H, et al.  Minagawa M, Matsyama Y, et al.  Minagawa M, Matsyama Y, et al.  Minagawa M, Matsyama Y, et al.  Rain I, Report of the 17th nationwide follow-up  Hepatology 37 676-691 2007	al.		Pharmacol.			
Shimada M, et al.  orotate phosphoribosyltransferase mRNA expression and its ratio to dihydropyrimidine dehydrogenase in the prognosis and clinicopathological features of patients with pancreatic cancer.  Pylorus-preserving pancreatoduodenectomy: preoperative pancreation and outcome  Yamaguchi H, Tanaka M, et al.  Fascin overexpression in intraductal papillary mucinous neoplasms (adenomas, borderline neoplasms, and carcinomas) of the pancreas, correlated with increased histological grade.  Ohuchida K, Tanaka M, et al.  Slo0A6 is increased in a stepwise manner during pancreatic carcinogenesis: clinical value of expression analysis in 98 pancreatic puice samples.  Increased expression of ADAM 9 and ADAM 15 mRNA in pancreatic cancer.  Miyasaka Y, Tanaka M, et al.  Anti-patched-1 antibodies suppress hedgehog signaling pathway and pancreatic cancer proliferation  Hirota M, Baba H, et al.  Local pancreatic resection with preoperative endoscopic transpapillary stenting.  Kamohara H, Baba H, et al.  Minagawa M, Matsuyama Y, tal.  Rimigawa M, Simplified staging system for predicting the prognosis of patients with resectable liver metastasis: development and validation.  Report of the 17th nationwide follow-up  Hepatology 37 676-691 2007	) (' 1 V		<u> </u>			
al. expression and its ratio to dihydropyrimidine dehydrogenase in the prognosis and clinicopathological features of patients with pancreatic cancer.  Pylorus-preserving pancreatoduodenectomy: Pencreas 54 913-916 2007 properative pancreatic function and outcome  Yamaguchi H, Tanaka M,et al papillary mucinous neoplasms (adenomas, borderline neoplasms, and carcinomas) of the pancreas, correlated with increased histological grade.  Ohuchida K, SloOA6 is increased in a stepwise manner during pancreatic carcinogenesis: clinical value of expression analysis in 98 pancreatic piuce samples.  Yamada D, Increased expression of ADAM 9 and ADAM 15 mRNA in pancreatic cancer.  Miyasaka Y, Tanaka M,et al.  Miyasaka Y, Tanaka M,et al.  Nakamura M, Tanaka M,et al.  Nakamura M, Eabab H, et al.  Induction of inlerleukin-8(CXCL-8) by tumor necrosis factor-a and lenkemia inhibitory factor in pancrease carcinoma cells; Impact of CXCL-8 as an autocrine growth factor  Minagawa M, Matsu, Matsu, Report of the 17th nationwide follow-up  Minagawa M, Matsu, Report of the 17th nationwide follow-up  Matsuyama Y, et al.  Report of the 17th nationwide follow-up  Mod Pathol  Dancrease  And Pathol  And Pathol  Cancer  Epidemiol  Biomarkers  Prev.  Anticancer Res  27 793-799 2007  Anticancer Res.  27 3743-3748 2007  Anticancer Res.  Anti	1 *		Int J Clin Oncol	12	111-119	2007
dihydropyrimidine dehydrogenase in the prognosis and clinicopathological features of patients with pancreatic cancer.  Ohuchida J, Tanaka M, et al.  Pylorus-preserving pancreatoduodenectomy: preoperative pancreatic function and outcome  Yamaguchi H, Tanaka M, et al.  Fascin overexpression in intraductal papillary mucinous neoplasms (adenomas, borderline neoplasms, and carcinomas) of the pancreas, correlated with increased histological grade.  Ohuchida K, Tanaka M, et al.  S100A6 is increased in a stepwise manner discouragenesis: clinical value of expression analysis in 98 pancreatic value of expression of ADAM 9 and ADAM 15 mRNA in pancreatic cancer.  Miyasaka Y, The role of the DNA damage checkpoint pathway in intraductal papillary mucinous neoplasms of the pancreas.  Nakamura M, Tanaka M, et al.  Nakamura M, Tanaka M, et al.  Nakamura M, Baba H, et al.  Local pancreatic resection with preoperative endoscopic transpapillary stenting.  Kamohara H, Baba H, et al.  Mingawa M, Matsuyama Y, tal.  Mingawa M, Matsuyama Y, at al.  Kai I, Report of the 17th nationwide follow-up  Mingaswa M, Report of the 17th nationwide follow-up  Matsuyama Y, at al.  Mod Pathol  20 552-561 2007  Cancer  Pancreas  Cancer  Cancer  Cancer  Epidemiol  Biomarkers  Prev.  Anticancer Res 27 793-799 2007  Cancer 13 4371-4377 2007  Res.  Clin Cancer Res.  27 3743-3748 2007  Anticancer Res. 27 3743-3748 2007  Anticancer proliferation  Am J Surg 194 308-310 2007  Mingawa M, Matsuyama Y, tal.  Mingawa M, Matsuyama Y, tal.  Report of the 17th nationwide follow-up  Hepatology 37 676-691 2007						
Prognosis and clinicopathological features of patients with pancreatic cancer. Ohuchida J., Tanaka M.et al. Pylorus-preserving pancreatoduodenectomy: properative pancreatic function and outcome	ai.			İ		
of patients with pancreatic cancer.  Pylorus-preserving pancreatoduodenectomy: propertive pancreatic function and outcome  Pancreas  Pancreas  Pancreas  S4  913-916  2007  Pancreas  Pancreas  S4  913-916  2007  Pancreas  Pancreas  S4  913-916  2007  Pancreas  Mod Pathol  20  S52-561  2007  Pancreas  Mod Pathol  20  S52-561  2007  Pancreas  Pancreas  Mod Pathol  20  S52-561  2007  Pancreas  Pancreas  Pancreas  Pancreas  Pancreas  Pancreas  Pancreas  Pancreas  S54  913-916  2007  S52-561  2007  Pancreas  Pancrea						
Ohuchida J, Tanaka M,et al.Pylorus-preserving pancreatoduodenectomy: preoperative pancreatic function and outcomePancreas54913-9162007Yamaguchi H, Tanaka M,et al.Fascin overexpression in intraductal papillary mucinous neoplasms (adenomas, borderline neoplasms, and carcinomas) of the pancreas, correlated with increased histological grade.Mod Pathol20552-5612007Ohuchida K, Tanaka M,et al.\$100A6 is increased in a stepwise manner during pancreatic carcinogenesis: clinical value of expression analysis in 98 pancreatic juice samples.Cancer Epidemiol Biomarkers Prev.16649-6542007Yamada D, Tanaka M,et al.Increased expression of ADAM 9 and ADAM 15 mRNA in pancreatic cancer.Anticancer Res27793-7992007Miyasaka Y, Tanaka M,et al.The role of the DNA damage checkpoint pathway in intraductal papillary mucinous neoplasms of the pancreas.Clin Cancer Res.134371-43772007Nakamura M, Tanaka M, Et al.Anti-patched-1 antibodies suppress hedgehog signaling pathway and pancreatic cancer proliferationAnticancer Res.273743-37482007Hirota M, Baba H, et al.Local pancreatic resection with preoperative endoscopic transpapillary stenting.Am J Surg194308-3102007Kamohara H, Baba H, et al.Induction of inlerleukin-8(CXCL-8) by tumor necrosis factor-α and lenkemia inhibitory factor in pancreas carcinoma cells; Impact of CXCL-8 as an autocrine growth factorInt J Oncol31627-6322007Minagawa M, Matsuyama Y, et a						
Tanaka M,et al.  Yamaguchi H, Tanaka M,et al papillary mucinous neoplasms (adenomas, borderline neoplasms, and carcinomas) of the pancreas, correlated with increased histological grade.  Ohuchida K, Tanaka M,et al.  Increased expression of ADAM 9 and ADAM 15 mRNA in pancreatic cancer.  Miyasaka Y, Tanaka M,et al.  Miyasaka M, Eaba H, et al.  Minota M, Baba H, et al.  Minota M, Baba H, et al.  Minota M, Baba H, et al.  Minagawa M, Misamaya M, Minagawa M, Minagawa M, Misamaya M, Misawaya M, Misaw	Ohuchida I		Pancreas	54	013-016	2007
Outcome  Yamaguchi H, Tanaka M, et al  Ohuchida K, Tanaka M, et al.  Increased in a stepwise manner during pancreatic carcinogenesis: clinical value of expression analysis in 98 pancreatic value of expression analysis in 98 pancreatic value of expression of ADAM 9 and ADAM 15 mRNA in pancreatic cancer.  Miyasaka Y, Tanaka M, et al.  The role of the DNA damage checkpoint pathway in intraductal papillary mucinous neoplasms of the pancreas.  Nakamura M, Tanaka M, et al.  Anti-patched-1 antibodies suppress hedgehog signaling pathway and pancreatic cancer proliferation  Hirota M, Baba H, et al.  Hirota M, Baba H, et al.  Coal pancreatic resection with preoperative endoscopic transpapillary stenting.  Kamohara H, Baba H, et al.  Induction of inlerleukin-8(CXCL-8) by tumor necrosis factor-α and lenkemia inhibitory factor in pancreas carcinoma cells; Impact of CXCL-8 as an autocrine growth factor  Minagawa M, Minagawa M, Minagawa M, Kail I, Report of the 17th nationwide follow-up  Mod Pathol  20 552-561  2007  Cancer Epidemiol Biomarkers Prev.  Anticancer Res  27 793-799  2007  Anticancer Res.  27 3743-3748  2007  Anticancer Res.  27 3743-3748  2007  Am J Surg  194 308-310  2007  Int J Oncol  31 627-632  2007  Arch Surg.  4 269-276  2007	l '		1 diferens	54	913-910	2007
Papillary mucinous neoplasms (adenomas, borderline neoplasms, and carcinomas) of the pancreas, correlated with increased histological grade.   S100A6 is increased in a stepwise manner during pancreatic carcinogenesis: clinical value of expression analysis in 98 pancreatic piuce samples.   Prev.   P	<del></del> ,		<u> </u>			
Papillary mucinous neoplasms (adenomas, borderline neoplasms, and carcinomas) of the pancreas, correlated with increased histological grade.   S100A6 is increased in a stepwise manner during pancreatic carcinogenesis: clinical value of expression analysis in 98 pancreatic piuce samples.   Prev.   P	Yamaguchi H,	Fascin overexpression in intraductal	Mod Pathol	20	552-561	2007
borderline neoplasms, and carcinomas) of the pancreas, correlated with increased histological grade.  Ohuchida K, Tanaka M,et al. S100A6 is increased in a stepwise manner during pancreatic carcinogenesis: clinical value of expression analysis in 98 pancreatic juice samples.  Yamada D, Tanaka M,et al. Increased expression of ADAM 9 and ADAM 15 mRNA in pancreatic cancer.  Miyasaka Y, Tanaka M,et al. The role of the DNA damage checkpoint pathway in intraductal papillary mucinous neoplasms of the pancreas.  Nakamura M, Tanaka M,et al. Panaka M,et al. Pana	Tanaka M,et al					-00.
histological grade.     S100A6 is increased in a stepwise manner during pancreatic carcinogenesis: clinical value of expression analysis in 98 pancreatic piuce samples.						
Ohuchida K, Tanaka M,et al. S100A6 is increased in a stepwise manner during pancreatic carcinogenesis: clinical value of expression analysis in 98 pancreatic piuce samples.  Yamada D, Tanaka M,et al. Increased expression of ADAM 9 and ADAM 15 mRNA in pancreatic cancer.  Miyasaka Y, Tanaka M,et al. The role of the DNA damage checkpoint pathway in intraductal papillary mucinous neoplasms of the pancreas.  Nakamura M, Tanaka M,et al. Anti-patched-1 antibodies suppress hedgehog signaling pathway and pancreatic cancer proliferation  Hirota M, Baba H, et al. Coal pancreatic resection with preoperative endoscopic transpapillary stenting.  Kamohara H, Baba H, et al. Induction of inlerleukin-8(CXCL-8) by tumor necrosis factor-a and lenkemia inhibitory factor in pancreas carcinoma cells; Impact of CXCL-8 as an autocrine growth factor  Minagawa M, Matsuyama Y, et al. metastasis: development and validation.  Report of the 17th nationwide follow-up  Measuyama Y, et al. Report of the 17th nationwide follow-up  Minagoma M, Report of the 17th nationwide follow-up  Minagoma M, Report of the 17th nationwide follow-up  Minagoma M, Report of the 17th nationwide follow-up  Matsuyama Y, et al. Report of the 17th nationwide follow-up  Minagoma M, Report of the 17th nationwide follow-up		the pancreas, correlated with increased				
Tanaka M,et al.during pancreatic carcinogenesis: clinical value of expression analysis in 98 pancreatic juice samples.Epidemiol Biomarkers Prev.Yamada D, Tanaka M,et al.Increased expression of ADAM 9 and ADAM 15 mRNA in pancreatic cancer.Anticancer Res27793-7992007Miyasaka Y, Tanaka M,et al.The role of the DNA damage checkpoint pathway in intraductal papillary mucinous neoplasms of the pancreas.Clin Cancer Res.134371-43772007Nakamura M, Tanaka M,et al.Anti-patched-1 antibodies suppress hedgehog signaling pathway and pancreatic cancer proliferationAnticancer Res.273743-37482007Hirota M, Baba H, et al.Local pancreatic resection with preoperative endoscopic transpapillary stenting.Am J Surg194308-3102007Kamohara H, Baba H, et al.Induction of inlerleukin-8(CXCL-8) by tumor necrosis factor-α and lenkemia inhibitory factor in pancreas carcinoma cells; Impact of CXCL-8 as an autocrine growth factorInt J Oncol31627-6322007Minagawa M, Matsuyama Y, et al.Simplified staging system for predicting the prognosis of patients with resectable liver metastasis: development and validation.Arch Surg.142269-2762007Rai I,Report of the 17th nationwide follow-upHepatology37676-6912007						
value of expression analysis in 98 pancreatic juice samples.  Yamada D, Increased expression of ADAM 9 and ADAM 15 mRNA in pancreatic cancer.  Miyasaka Y, The role of the DNA damage checkpoint pathway in intraductal papillary mucinous neoplasms of the pancreas.  Nakamura M, Tanaka M,et al.  Nakamura M, Tanaka M,et al.  Local pancreatic resection with preoperative endoscopic transpapillary stenting.  Kamohara H, Baba H, et al.  Baba H, et al.  Induction of inlerleukin-8(CXCL-8) by tumor necrosis factor-α and lenkemia inhibitory factor in pancreas carcinoma cells; Impact of CXCL-8 as an autocrine growth factor  Minagawa M, Matsuyama Y, et al.  Kai I, Report of the 17th nationwide follow-up  Minagawa M, Report of the 17th nationwide follow-up  Matsuyama Y, Report of the 17th nationwide follow-up	•			16	649-654	2007
juice samples.  Yamada D, Tanaka M,et al.  The role of the DNA damage checkpoint pathway in intraductal papillary mucinous neoplasms of the pancreas.  Nakamura M, Tanaka M,et al.  Anti-patched-1 antibodies suppress hedgehog signaling pathway and pancreatic cancer proliferation  Hirota M, Baba H, et al.  Kamohara H, Baba H, et al.  Induction of inlerleukin-8(CXCL-8) by tumor necrosis factor-α and lenkemia inhibitory factor in pancreas carcinoma cells; Impact of CXCL-8 as an autocrine growth factor  Minagawa M, Matsuyama Y, et al.  Jinicancer Res.  Clin Cancer Res.  Anticancer Res.  Inductor Cancer proliferation  Am J Surg  Int J Oncol  Int J Oncol  Arch Surg.  Arc	Tanaka M,et al.					
Yamada D, Tanaka M,et al.Increased expression of ADAM 9 and ADAM 15 mRNA in pancreatic cancer.Anticancer Res27793-7992007Miyasaka Y, Tanaka M,et al.The role of the DNA damage checkpoint pathway in intraductal papillary mucinous neoplasms of the pancreas.Clin Cancer Res.134371-43772007Nakamura M, Tanaka M,et al.Anti-patched-1 antibodies suppress hedgehog signaling pathway and pancreatic cancer proliferationAnticancer Res.273743-37482007Hirota M, Baba H, et al.Local pancreatic resection with preoperative endoscopic transpapillary stenting.Am J Surg194308-3102007Kamohara H, Baba H, et al.Induction of inlerleukin-8(CXCL-8) by tumor necrosis factor-α and lenkemia inhibitory factor in pancreas carcinoma cells; Impact of CXCL-8 as an autocrine growth factorInt J Oncol31627-6322007Minagawa M, Matsuyama Y, et al.Simplified staging system for predicting the prognosis of patients with resectable liver metastasis: development and validation.Arch Surg.142269-2762007Ikai I,Report of the 17th nationwide follow-upHepatology37676-6912007						
Tanaka M, et al.ADAM 15 mRNA in pancreatic cancer.Clin Cancer pathway in intraductal papillary mucinous neoplasms of the pancreas.134371-43772007Nakamura M, Tanaka M, et al.Anti-patched-1 antibodies suppress hedgehog signaling pathway and pancreatic cancer proliferationAnticancer Res.273743-37482007Hirota M, Baba H, et al.Local pancreatic resection with preoperative endoscopic transpapillary stenting.Am J Surg194308-3102007Kamohara H, Baba H, et al.Induction of inlerleukin-8(CXCL-8) by tumor necrosis factor-α and lenkemia inhibitory factor in pancreas carcinoma cells; Impact of CXCL-8 as an autocrine growth factorInt J Oncol31627-6322007Minagawa M, Matsuyama Y, et al.Simplified staging system for predicting the prognosis of patients with resectable liver metastasis: development and validation.Arch Surg.142269-2762007Report of the 17th nationwide follow-upHepatology37676-6912007	W 1 D	<del>  *                               </del>				
Miyasaka Y, Tanaka M,et al.  Nakamura M, Anti-patched-1 antibodies suppress hedgehog signaling pathway and pancreatic cancer proliferation  Hirota M, Baba H, et al.  Kamohara H, Baba H, et al.  Induction of inlerleukin-8(CXCL-8) by tumor necrosis factor-α and lenkemia inhibitory factor in pancreas carcinoma cells; Impact of CXCL-8 as an autocrine growth factor  Minagawa M, Matsuyama Y, et al.  Miyasaka Y, The role of the DNA damage checkpoint pathway in intraductal papillary mucinous Res.  Clin Cancer Res.  13 4371-4377 2007  Anticancer Res.  27 3743-3748 2007  Am J Surg 194 308-310 2007  Int J Oncol 31 627-632 2007  Arch Surg.  Arch Surg.  142 269-276 2007  Arch Surg.  142 269-276 2007  Minagawa M, Matsuyama Y, et al.  Report of the 17th nationwide follow-up Hepatology 37 676-691 2007	•		Anticancer Res	27	793-799	2007
Tanaka M, et al.pathway in intraductal papillary mucinous neoplasms of the pancreas.Res.Nakamura M, Tanaka M, et al.Anti-patched-1 antibodies suppress hedgehog signaling pathway and pancreatic cancer proliferationAnticancer Res.273743-37482007Hirota M, Baba H, et al.Local pancreatic resection with preoperative endoscopic transpapillary stenting.Am J Surg194308-3102007Kamohara H, Baba H, et al.Induction of inlerleukin-8(CXCL-8) by tumor necrosis factor-α and lenkemia inhibitory factor in pancreas carcinoma cells; Impact of CXCL-8 as an autocrine growth factorInt J Oncol31627-6322007Minagawa M, Matsuyama Y, et al.Simplified staging system for predicting the prognosis of patients with resectable liver metastasis: development and validation.Arch Surg.142269-2762007Kai I,Report of the 17th nationwide follow-upHepatology37676-6912007	Tallaka Ivi, et al.	ADAM 13 mRNA in pancreanc cancer.				
Tanaka M,et al. pathway in intraductal papillary mucinous neoplasms of the pancreas.  Nakamura M, Anti-patched-1 antibodies suppress hedgehog signaling pathway and pancreatic cancer proliferation  Hirota M, Local pancreatic resection with preoperative endoscopic transpapillary stenting.  Kamohara H, Baba H, et al. Induction of inlerleukin-8(CXCL-8) by tumor necrosis factor-α and lenkemia inhibitory factor in pancreas carcinoma cells; Impact of CXCL-8 as an autocrine growth factor  Minagawa M, Matsuyama Y, et al. Prognosis of patients with resectable liver metastasis: development and validation.  Report of the 17th nationwide follow-up Hepatology 37 676-691 2007	Miyasaka Y	The role of the DNA damage checkpoint	Clin Cancer	13	/371 <sub>-</sub> /377	2007
neoplasms of the pancreas.  Nakamura M, Anti-patched-1 antibodies suppress hedgehog signaling pathway and pancreatic cancer proliferation  Hirota M, Baba H, et al.  Kamohara H, Baba H, et al.  Induction of inlerleukin-8(CXCL-8) by tumor necrosis factor-α and lenkemia inhibitory factor in pancreas carcinoma cells; Impact of CXCL-8 as an autocrine growth factor  Minagawa M, Matsuyama Y, et al.  Minagawa M, Matsuyama Y, et al.  Nakamura M, Matsuyama Y, et al.  Naticancer Res.  Anticancer Res.  Anticancer Res.  Anticancer Res.  Anticancer Res.  Anticancer Res.  194  308-310  2007  Int J Oncol  31  627-632  2007  Arch Surg.  142  269-276  2007  Arch Surg.  Arch Surg.  142  269-276  2007  Prognosis of patients with resectable liver metastasis: development and validation.  Report of the 17th nationwide follow-up  Hepatology  37  676-691  2007			1	13	43/1-43//	2007
Nakamura M, Tanaka M, et al.Anti-patched-1 antibodies suppress hedgehog signaling pathway and pancreatic cancer proliferationAnticancer Res.273743-37482007Hirota M, Baba H, et al.Local pancreatic resection with preoperative endoscopic transpapillary stenting.Am J Surg194308-3102007Kamohara H, Baba H, et al.Induction of inlerleukin-8(CXCL-8) by tumor necrosis factor-α and lenkemia inhibitory factor in pancreas carcinoma cells; Impact of CXCL-8 as an autocrine growth factorInt J Oncol31627-6322007Minagawa M, Matsuyama Y, et al.Simplified staging system for predicting the prognosis of patients with resectable liver metastasis: development and validation.Arch Surg.142269-2762007Ikai I,Report of the 17th nationwide follow-upHepatology37676-6912007	,,,,,,,,,,,,,,,,,,,,,,,,,,,,,,,,,,,,,,,		1105.			  -
Tanaka M, et al.hedgehog signaling pathway and pancreatic cancer proliferationAm J Surg194308-3102007Hirota M, Baba H, et al.Local pancreatic resection with preoperative endoscopic transpapillary stenting.Am J Surg194308-3102007Kamohara H, Baba H, et al.Induction of inlerleukin-8(CXCL-8) by tumor necrosis factor-α and lenkemia inhibitory factor in pancreas carcinoma cells; Impact of CXCL-8 as an autocrine growth factorInt J Oncol31627-6322007Minagawa M, Matsuyama Y, et al.Simplified staging system for predicting the prognosis of patients with resectable liver metastasis: development and validation.Arch Surg.142269-2762007Kai I,Report of the 17th nationwide follow-upHepatology37676-6912007	Nakamura M	<u> </u>	Anticoncor Dec	27	2742 2749	2007
cancer proliferation  Hirota M, Baba H, et al.  Kamohara H, Baba H, et al.  Induction of inlerleukin-8(CXCL-8) by tumor necrosis factor-α and lenkemia inhibitory factor in pancreas carcinoma cells; Impact of CXCL-8 as an autocrine growth factor  Minagawa M, Matsuyama Y, et al.  Kamohara H, Baba H, et al.  Minagawa M, Matsuyama Y, et al.  Report of the 17th nationwide follow-up  Cancer proliferation  Am J Surg  194  308-310  2007  Int J Oncol  31  627-632  2007  Arch Surg.  Arch Surg.  142  269-276  2007  Hepatology  37  676-691  2007			Anticancer Res.	[ 21 ]	3/43-3/48	2007
Hirota M, Baba H, et al.  Kamohara H, Baba H, et al.  Induction of inlerleukin-8(CXCL-8) by tumor necrosis factor-α and lenkemia inhibitory factor in pancreas carcinoma cells; Impact of CXCL-8 as an autocrine growth factor  Minagawa M, Matsuyama Y, et al.  Kai I,  Report of the 17th nationwide follow-up  Matsu Am J Surg  194  308-310  2007  Int J Oncol  31  627-632  2007  Arch Surg.  142  269-276  2007	<u>ranaka wi</u> ,et ai.					
Baba H, et al.       endoscopic transpapillary stenting.       Induction of inlerleukin-8(CXCL-8) by tumor necrosis factor-α and lenkemia inhibitory factor in pancreas carcinoma cells; Impact of CXCL-8 as an autocrine growth factor       Int J Oncol       31       627-632       2007         Minagawa M, Matsuyama Y, et al.       Simplified staging system for predicting the prognosis of patients with resectable liver metastasis: development and validation.       Arch Surg.       142       269-276       2007         Kai I,       Report of the 17th nationwide follow-up       Hepatology       37       676-691       2007	Hirota M.		Am I Surg	194	308-310	2007
Kamohara H, Baba H, et al.  Induction of inlerleukin-8(CXCL-8) by tumor necrosis factor-α and lenkemia inhibitory factor in pancreas carcinoma cells; Impact of CXCL-8 as an autocrine growth factor  Minagawa M, Matsuyama Y, prognosis of patients with resectable liver metastasis: development and validation.  Kai I,  Report of the 17th nationwide follow-up  Int J Oncol  31 627-632 2007  Arch Surg.  142 269-276 2007  Arch Surg.  142 269-276 2007			71111 0 0 0 1 5	17	500 510	2007
Baba H, et al.       tumor necrosis factor-α and lenkemia inhibitory factor in pancreas carcinoma cells; Impact of CXCL-8 as an autocrine growth factor       142       269-276       2007         Minagawa M, Matsuyama Y, et al.       Simplified staging system for predicting the prognosis of patients with resectable liver metastasis: development and validation.       Arch Surg.       142       269-276       2007         Kai I,       Report of the 17th nationwide follow-up       Hepatology       37       676-691       2007			1.10			
inhibitory factor in pancreas carcinoma cells; Impact of CXCL-8 as an autocrine growth factor  Minagawa M, Matsuyama Y, et al.  Report of the 17th nationwide follow-up  Simplified staging system for predicting the prognosis of patients with resectable liver metastasis: development and validation.  Hepatology  Arch Surg.  142 269-276 2007  Arch Surg.  142 269-276 2007  Hepatology  37 676-691 2007			Int J Oncol	31	627-632	2007
cells; Impact of CXCL-8 as an autocrine growth factor  Minagawa M, Matsuyama Y, et al.  Report of the 17th nationwide follow-up  Cells; Impact of CXCL-8 as an autocrine growth factor  Arch Surg.  Arch Surg.  142 269-276 2007  2007  Hepatology 37 676-691 2007	Dava II, et al.					
growth factor  Minagawa M, Matsuyama Y, et al.  Report of the 17th nationwide follow-up  growth factor  Arch Surg.  Arch Surg.  142 269-276 2007  Arch Surg.  142 269-276 2007  Hepatology  37 676-691 2007						
Minagawa M, Simplified staging system for predicting the prognosis of patients with resectable liver metastasis: development and validation.  Report of the 17th nationwide follow-up  Matsuyama Y, prognosis of patients with resectable liver metastasis: development and validation.  Report of the 17th nationwide follow-up  Hepatology  37 676-691 2007						
Matsuyama Y, prognosis of patients with resectable liver metastasis: development and validation.  Kai I, Report of the 17th nationwide follow-up Hepatology 37 676-691 2007	Minagawa M		Arch Surg	142	269-276	2007
et al. metastasis: development and validation.  kai I, Report of the 17th nationwide follow-up Hepatology 37 676-691 2007	-		mon buig.	172	209-270	2007
kai I, Report of the 17th nationwide follow-up Hepatology 37 676-691 2007	et al.					
	Ikai I,		Hepatology	37	676-691	2007
viaisuyama 1, 1 survey of primary river cancer in Japan. 1 Kesearen 1 1 1 1 1	Matsuyama Y,	survey of primary liver cancer in Japan.	Research		0,0071	2007
	et al.	1 , , , , , , , , , , , , , , , , , , ,				

2007 2008 2007 2008
2007
2007
2007
2007
2008
2008
2008
2008
2008
2008
2008
<u> </u>
2007
2007
2007
2007
2007
2007
2007
2007
2007
2007
2008
2007
200,
2007

発表者名	論文タイトル	発表雑誌名	巻	頁	年
Ishihara S, <u>Miyazaki M</u> , et al.	Status of surgical treatment of biliary tract cancer.	Dig Surg	24	131-136	2007
Shimizu H, <u>Miyazaki M</u> , et al.	Aggressive surgical approach for stageIV gallbladder carcinoma based on japanese society of biliary sugery classification.	J Hepatobiliary Pancreat Surg	14	358-365	2007
Miyazaki M, et al.	Recent advance in the treatment of hilar cholangiocarcinoma:hepatectomy with vasculare resection.	J Hepatobiliary Pancreat Surg	14	463-468	2007
Shimizu Y, <u>Miyazaki M</u> , et al.	CCAT/enhancer binding protein-βpromotes the survival of intravascular rat pancreatic tumor cells via antiapoptotic effects.	Cancer Sci	98	1706-1713	2007
Ohuchida,J., Chijiiwa,K.,et al.	Pylorus-preserving pancreatoduodenectomy: preoperative pancreatic function and outcome.	Hepato-Gastroe nterology	54	913-916	2007
Chijiiwa,K.,et al.	Vertical retrocolic duodenojejunostomy decreases delayed gastric emptying after pylorus preservingpancreatoduodenectomy.	Hepato-Gastroe nterology	54	1874-1877	2007
Kai,M., Chijiiwa,K.,et al.	A curative resection improve the postoperative survival rate even in patients with advanced gallbladder carcinoma.	J Gastro Surg	11	1025-1032	2007
Chijiiwa,K.,et al.	Outcome of radical surgery for stageIV gallbladder carcinoma.	J Hepatobiliary Pancreat Surg	14	345-350	2007

発表者名	論文タイトル	発表雑誌名	巻	頁	年
島田和明, <u>小菅智男</u> , 他.	膵の腫瘍性疾患 膵体尾部癌	外科治療	96	290-294	2007
小菅智男,他.	胃切除を伴う膵頭十二指腸切除	手術	61	835-840	2007
尾島英知, <u>小菅智男</u> , 他.	肝門部胆管癌の進展様式と肝臓側切除 断端の臨床病理学的特徴	消化器外科	30	619-627	2007
阪本良弘, <u>小菅智男</u> , 他.	進行胆嚢癌手術における肝外胆管切除	胆と膵	28	579-582	2007
阪本良弘, <u>小菅智男</u> , 他.	中下部胆管癌に対するPDの予後因子, 至適手術	外科	69	890-896	2007
上野秀樹, 小菅智男	最新 癌の化学治療マニュアル 膵癌	外科	69	1049-1054	2007
森実千種, <u>小菅智男</u> , 他.	膵癌の化学療法	外科治療	97	285-291	2007
阪本良弘, <u>小菅智男</u> , 他.	肝外胆管切除は必要か	外科	69	1301-1306	2007
上野秀樹, <u>小菅智男</u> , 他.	膵癌切除後の補助療法	肝・胆・膵	55	1067-1075	2007
馬屋原博, <u>小菅智男</u> , 他.	膵癌に対する補助療法の意義 放射線 治療	臨床外科	62	1709-1718	2007
上野秀樹, <u>小菅智男</u> , 他.	切除可能膵癌に対する補助療法	Pharma Medica	26	55-59	2008
元井冬彦, <u>江川新一</u> , 他.	MDCTによる術前Stagingの評価	胆と膵	28	89-95	2007
北上英彦, <u>江川新一</u> , 他.	膵腺房細胞癌の治療	消化器画像	9	19-25	2007
福田 晃, 羽鳥 隆, 他.	膵体尾部切除術後遠隔時の膵機能に関 する検討	胆膵の生理機 能	23	29-32	2007
羽鳥 隆,他.	膵管内乳頭腫瘍	外科治療	96	628-631	2007
羽鳥 隆, 他.	膵空腸吻合no stent法の適応と結果	外科	69	924-928	2007
羽鳥 隆, 他.	こうするIPMNの外科手術後の経過観察	消化器内視鏡	19	1121-1126	2007
羽鳥 隆, 他.	分枝型IPMNの長期経過	胆と膵	28	631-636	2007
林 和彦,	膵癌術前化学療法の意義	臨外	62	1697-1701	2007
<u>羽鳥</u> 隆,他. 山本順司,他.	前区域切除術,後区域切除術,中央2区域切除術	手術	62	693-700	2007

発表者名	論文タイトル	発表雑誌名	巻	頁	年
中尾昭公.	外科学の進歩と今後の展望一膵臓外科	外科	69	428-433	2007
金住直人, 中尾昭公.	膵癌手術における血管合併切除の意義.	外科治療	4	829-830	2007
竹田 伸, 中尾昭公.	膵癌術後補助化学療法の現状	膵臓	22	26-29	2007
山田 豪, <u>中尾昭公</u> , 他.	標準治療としての膵頭十二指腸切除の適 応と治療成績	肝胆膵	54	795-800	2007
杉本博行, 中尾昭公.	膵癌の手術適応の変遷.	臨床外科	62	1677-1682	2007
金住直人, 中尾昭公.	膵頭十二指腸切除術.	手術	61	1765-1770	2007
竹田 伸, 中尾昭公.	局所進行切除不能膵癌に対する治療.	肝胆膵	55	1093-1098	2007
竹田 伸,中尾昭公	『膵癌診療ガイドライン』の検証一欧米と の比較一.	消化器外科	30	1863-1869	2007
野本周嗣,中尾昭公	膵頭十二指腸切除術.	外科	69	1728-1731	2007
中尾昭公,他.	アンスロン門脈カテーテルバイパス法を 用いた門脈切除再建術.	臨床外科	62	761-766	2007
杉本博行, 中尾昭公.	血管合併切除術.	消化器外科	30	1757-1766	2007
杉本博行, 中尾昭公.	肝胆膵手術:膵切除術.	外科治療	98	47-51	2007
土井隆一郎, 他.	標準的幽門輪温存膵頭十二指腸切除術	手術	61	841-850	2007
土井隆一郎, 他.	膵癌の診断と治療/膵癌の早期診断は可能か?FDG-PET	外科治療	97	240-246	2007
土井隆一郎, 他.	膵癌診断におけるFDG-PETの有用性.	消化器画像	9	553-562	2007
中森正二, <u>門田守人</u> , 他.	膵癌化学療法におけるgemcitabine有効性 向上のための基礎的・臨床的検討	膵臓	22	21-25	2007
工藤正俊, <u>松山 裕</u> , 他.	日本肝癌研究会追跡調査委員会. 第17回全 国原発性肝癌追跡調査報告(2002~2003)	肝臓	48	117-140	2007
國土典宏, <u>松山 裕</u> , 他.	肝臓手術と膵臓手術における特殊縫合糸 使用実態に関する多施設調査-経済的側 面からの考察	日本臨床外科学雑誌	68	1077-1081	2007

発表者名	論文タイトル	発表雑誌名	巻	頁	年
上野秀樹,他.	消化器系の癌:胆道癌に対する化学療 法.	最新医学	62	152-160	2007
上野秀樹, 他.	最新 癌の化学療法マニュアル 膵癌	外科	69	1049-1054	2007
上野秀樹, 他.	切除可能膵癌に対する補助療法.	Pharma Medica.	26	55-59	2008
上野秀樹, 他.	膵癌切除例の補助療法.	肝胆膵.	55	1067-1075	2007
<u>今泉俊秀</u> , 他.	膵癌に対する外科治療	Pharma Medica	26	51-53	2008
今泉俊秀,他.	膵再建術をめぐる提言	膵臓	22	609-619	2007
種田靖久, <u>今泉俊秀</u> ,他.	膵頭十二指腸切除術	外科	70	77-84	2008
種田靖久, <u>今泉俊秀</u> , 他.	膵嚢胞性病変に対する膵分節切除後の 膵膵吻合再建術	医薬の門	47	517-518	2007
飛田浩輔, <u>今泉俊秀</u> , 他.	局所進行膵癌に対する外科治療の現況	外科治療	96	304-309	2007
飛田浩輔, <u>今泉俊秀</u> , 他.	消化器がんの化学療法―外科の立場か ら 膵がん	MEDICO	39	15-17	2008
飛田浩輔, <u>今泉俊秀</u> , 他.	病態局在進展形式により4タイプ分けし た膵頭十二指腸切除術	胆と膵	28	417-422	2007
宮崎 勝,他.	動脈浸潤を伴う高度進行膵体部癌手術.	消化器外科	30	83-88	2007
<u>宮崎 勝</u> ,他.	門脈浸潤膵癌の手術適応と治療成績.	臨床外科	62	1683-1689	2007
高原善博, 宮崎勝,	術後経過から見た膵悪性腫瘍に対する	胆膵の	22	47-52	2007
他.	膵全摘術の適応と意義.	生理機能			
甲斐真弘, 千々岩一男.	進行胆嚢癌に対する外科的根治切除の 有用性:進行胆嚢癌にたいする外科的根 治切除の有用性.	消化器科	45	321-329	2007
甲斐真弘, 千々岩一男.	胆嚢癌に対するS4a+S5切除のエビデンス.	外科	69	1282-1290	2007

# 研究成果の刊行物・別刷

# Prognostic Value of Tumor Architecture, Tumor-Associated Vascular Characteristics, and Expression of Angiogenic Molecules in **Pancreatic Endocrine Tumors**

YuTakahashi, 1,3 Yuri Akishima-Fukasawa, 1 Noritoshi Kobayashi, 1 Tsuyoshi Sano, 2 Tomoo Kosuge, 2 Yuji Nimura, <sup>3</sup> Yae Kanai, <sup>1</sup> and Nobuyoshi Hiraoka <sup>1</sup>

Abstract Purpose: It is difficult to predict the biological behavior of pancreatic endocrine tumors (PETs). Our aim was to evaluate the prognostic significance of certain variables in PETs.

> Experimental Design: The following variables were examined in 37 patients with PETs and then compared with other clinicopathologic characteristics; histologic tumor structure; microvessel density (MVD) measured by three different methods, including a unique method involving: calculation of solid area MVD; endothelial proliferation; and the immunohistochemical expression of vascular endothelial growth factor-A and CXC chemokine CXCL-12. Intratumoral vascular structures were analyzed by double immunofluorescence using 30-µm-thick sections.

> Results: The presence of focal and intensive solid growth of tumor cells (large solid nests; P = 0.003), low solid area MVD (P = 0.002), a high endothelial cell proliferation index (EPI; P = 0.005), and high expression of CXCL-12 in PET cells (P = 0.018) were significant unfavorable prognostic indicators. The predominant structure of the overall tumor histology and the expression of vascular endothelial growth factor-A did not separate aggressive PETs. In areas of focalsolid growth, tumor-associated blood vessels had obviously low MVD and high EPI, and their structures were poorly formed with highly abnormal features, in comparison with other areas. High expression of CXCL-12 in tumor cells was significantly associated with variables representing tumor growth, hematogenous tumor spread, low MVD, high EPI, and the presence of large in the same. solid nests.

> Conclusions: This study has provided novel findings on the prognostic features of tumor architecture and tumor-associated angiogenesis in PETs. CXCL-12 is the first candidate molecule in association with neoangiogenesis in PETs.

Pancreatic endocrine tumors (PETs) are uncommon neoplasms, and their prognostication is difficult when based purely on the histologic architecture and cytologic features of the tumor. Only the presence of distant metastases and local invasion to surrounding organs is the definitive criterion of malignancy (1-3). During the last few decades, various prognostic variables representing the proliferative or invasive

Authors' Affiliations: 1Pathology Division, National Cancer Center Research Institute; <sup>2</sup>Division of Hepatobiliary and Pancreatic Surgery, National Cancer Center Hospital, Tokyo, Japan; and <sup>3</sup>Division of Surgical Oncology, Department of Surgery, Nagoya University Graduate School of Medicine, Nagoya, Japan Received 6/12/06: revised 10/5/06: accepted 10/18/06.

Grant support: Ministry of Health, Labor, and Welfare of Japan grant-in-aid for Third-Term Comprehensive 10-Year Strategy for Cancer Control and Ministry of Education, Culture, Sports, Science, and Technology of Japan grant-in-aid for Scientific Research.

The costs of publication of this article were defrayed in part by the payment of page charges. This article must therefore be hereby marked advertisement in accordance with 18 U.S.C. Section 1734 solely to indicate this fact.

Note: Supplementary data for this article are available at Clinical Cancer Research Online (http://clincancerres.aacrjournals.org/).

Requests for reprints: Nobuyoshi Hiraoka, Pathology Division, National Cancer Center Research Institute, 5-1-1 Tsukiji, Chuo-ku, Tokyo 104-0045, Japan, Phone: 81-3-3542-2511; Fax: 81-3-3248-2463; E-mail: nhiraoka@gan2.res.ncc.go.jp.

© 2007 American Association for Cancer Research. doi:10.1158/1078-0432.CCR-06-1408

ability of tumor cells have been reported, such as tumor size, mitotic rate, Ki-67 proliferative index, and presence of vascular and perineural invasion (1-5). Other molecules have also been reported to be prognostic variables, such as cytokeratin 19 and CD99 (6, 7). The last WHO classification of PETs used some of these variables, in addition to conventional histopathologic tumor typing (1). However, this is still not enough for predicting the biological behavior of PETs because retrospective studies have shown that patients with PETs classified as "welldifferentiated endocrine tumors," "benign tumors," or "tumors of uncertain behavior" sometimes suffer tumor recurrence or die of the disease (4, 6). To identify more reliable prognostic variables representing the biological characteristics of PETs, we analyzed their histologic structure, focusing especially on the solidness of the tumor growth pattern and attempted to classify them on this basis. At the same time, we examined the characteristics of intratumoral (i.t.) blood vessels, as these are closely associated with tumor architecture. In our experience, microvessel density (MVD) is lower in areas where tumor cells of PETs grow in a more solid pattern.

Normal endocrine tissues, including pancreatic islets of Langerhans and endocrine tumors, are characterized by high vascular density. In a murine pancreatic endocrine carcinoma model, RIP1-Tag2 transgenic mice expressing the SV40 T antigen in insulin-producing β cells, the tumor vasculature increases, and

vascular morphology become abnormal during multistep carcinogenesis (8, 9). Tumor-associated blood vessels in various human cancers are structurally and functionally abnormal, showing increased permeability, delayed maturation, and potential for rapid proliferation (10, 11). The vessel defects may also facilitate hematogenous spread of tumor cells (12). Angiogenesis is essential for tumor growth and also plays an important role in hematogenous spread (13, 14). Measurement of MVD using immunohistochemistry is a widely used method for measuring angiogenic activity. Numerous studies have shown that elevated MVD is a significant predictive indicator of poor survival (13, 15). In human PETs, however, some recent studies have shown that low MVD is an unfavorable prognostic factor (16, 17), whereas others have suggested that MVD is not a predictive indicator of survival (18, 19). Thus, the relationship between MVD and biological behavior in human PETs is still controversial, although high MVD does not seem to be an unfavorable prognostic factor. It has been shown that angiogenic factors in many kinds of human cancers are related to metastatic dissemination, tumor aggressiveness, and short patient survival (20-22). Only vascular endothelial growth factor-A (VEGF-A) has been studied in human PETs, although there is still no evidence that it contributes to malignancy or patient survival (16-18). No attempt has been made to assess the prognostic value of angiogenic factors other than VEGF-A in PETs.

The aim of the present study was to investigate histologic tumor architecture, tumor-associated angiogenesis, and expression of angiogenic molecules in a series of resected PETs and to evaluate the potential prognostic significance of these variables.

# Materials and Methods

Patients and samples. This study was approved by the Ethics Committee of the National Cancer Center, Tokyo, Japan. Clinical and pathologic data and the specimens used for immunohistochemical analysis were obtained through a detailed retrospective review of the medical records of all 37 Japanese patients with PETs who had undergone initial surgical resection between 1981 and 2004 at the National Cancer Center Central Hospital, Japan. The median age of the patients at surgery was 55 years (range, 18-81 years; mean, 52.9 years). None of the patients

had received prior therapy and underwent potentially curative resection: pancreatoduodenectomy in 19 cases, distal pancreatectomy in 12 cases, tumor enucleation in 4 cases, and total pancreatectomy in 2 cases. Tumors were classified according to the WHO classification (1) into the following groups: benign well-differentiated endocrine tumors (referred to as WHO-1 in this report), well-differentiated endocrine tumors of uncertain behavior (WHO-2), well-differentiated endocrine carcinoma (WHO-3), and poorly differentiated endocrine carcinoma (WHO-4). Follow-up was available in all cases and ranged from 2 to 275 months (median, 46.8 months; mean, 65.2 months). During the follow-up period, nine patients presented with evidence of disease progression as liver metastasis, and two of them presented with evidence of local recurrence. The latest survival data were collected on December 31, 2004. The total survival rate was 78% at 5 years and 65% at 10 years. The clinicopathologic features of the patients are summarized in Table 1. Eight variables (large tumor size, presence of invasion to surrounding organs, presence of lymph node metastasis, presence of hematogenous metastasis, presence of vascular invasion, presence of perineural invasion, absence of functional hormone syndrome, and high Ki-67 index) had been reported to be unfavorable prognostic factors (1, 2). In our series, all these variables except "absence of functional hormone syndrome" were closely correlated with short survival (Table S1).

For histopathologic examinations, all tissue specimen was cut to make sections. Four-micrometer formalin-fixed, paraffin-embedded sections were prepared and stained with H&E. Vascular invasion was assessed by histopathologic examination, using H&E-stained tissue sections and sections stained for elastic fibers with Maeda's resorcin/ fuchsin solution (Muto Pure Chemicals, Tokyo, Japan). With regard to the structural pattern of tumor histology, tumors were divided into four groups by the following criteria based on predominant architecture (Fig. 1A-D): grade 1, tumors consisting of small nests (with 1-5 tumor cells in the minor axis); grade 2, tumors consisting of moderate nests (with 6-10 tumor cells in the minor axis); grade 3, tumors consisting of large solid nests (with ≥11 tumor cells in the minor axis); and grade 4, tumors showing a diffuse growth pattern. The ratio of each solid grade was determined each tumor area in middle-power view and was calculated for the entire tumor area. Then the predominant grades were determined for each PET. PET with large solid nests was defined if there was at least a large solid nest in the tumor, regardless of the overall solid grading. Grading was carried out by two observers independently.

Immunohistochemistry. Immunohistochemistry was done on the formalin-fixed, paraffin-embedded tissue sections using the avidin-biotin complex method as described previously (23). We used 4-µmthick sections of representative blocks with antibodies against the

Tab	ole 1.	Summary	of	patients'	demographics
	*.				•

Variables	WHO-1 $(n = 6)$	WHO-2 $(n = 14)$	WHO-3 $(n = 15)$	WHO-4 $(n = 2)$	Total
Sex (male/female)	2/4	6/8	6/9	1/1	15/22
Median age (y)	58.5	55.5	52	30	55
Functional hormone syndrome*	0	2	2	0	4
Mean tumor size (cm)	1.2	3.6	6.4	10.0	4.7
Invasion to surrounding organs	0	0	10	2	12
Lymph node metastasis	. 0	0	13	2	15
Hematogenous metastasis'	Ō	1	8	1	10
Vascular invasion	Ō	4	13	2	19
Perineural invasion	Ō	3	10	2	15
Ki-67 labeling index >5	Ō	4	10	2	16
Follow-up					
Alive and well without disease	5	13	7	1	26
Alive with disease	Ō	. 0	3	0	3
Dead of disease	0	1	4	1	6
Dead of other cause	1	0	1	0	2

<sup>\*</sup>Four patients showed the clinical manifestation associated with hypersecretion of insulin in two cases: glucagon in one and gastrin in another.

†Tumor metastasized to liver or other organs by hematogenous spreading before and/or after the surgical resection of PETs.

following: chromogranin A (poly; 1:500), synaptophysin (poly; 1:50), neuron-specific enolase (BBS/NC/VI-H14; 1:100), CD31 (JC/70A; 1:50), CD34 (QBEnd 10; 1:100), Factor VIII (poly; 1:1000),  $\alpha\text{-smooth}$ muscle actin (α-SMA; 1A4; 1:50), and Ki-67 (MIB-1; 1:100) from DAKO (Glostrup, Denmark); CD56 (NCC-Lu-243; 1:50) from Nippon Kayaku (Tokyo, Japan); VEGF-A (poly; 1:100) from Santa Cruz Biotechnology (Santa Cruz, CA); and CXCL-12 (79018; 1:50) from R&D Systems, Inc. (Minneapolis, MN). As a brief description, the sections were deparaffinized and rehydrated. After blocking of endogenous peroxidase with methanol containing 0.3% H<sub>2</sub>O<sub>2</sub>, the sections were autoclaved at 121°C for 10 min in citrate buffer (10 mmol/L sodium citrate, pH 6) for antigen retrieval. After blocking with normal goat serum, the sections were reacted overnight with appropriately diluted primary antibodies. The sections were then reacted sequentially with biotinconjugated anti-mouse immunoglobulin G antibodies (Vector Laboratories, Burlingame, CA) and Vectastain Elite ABC reagent (Vector Laboratories). For staining VEGF-A, the sections were boiled at 95°C for 10 min for antigen retrieval. Diaminobenzidine was used as the chromogen, and the nuclei were counterstained with hematoxylin. For semiquantitative assessments of the immunohistochemical results for VEGF-A and CXCL-12, cytoplasmic staining intensity and the proportion of positive tumor cells were recorded. A staining index (with a value of 0-9) was calculated as the product of staining intensity (0-3) and area of positive staining (0, <1%; 1, 1-10%; 2, 10-50%; 3, >50%; ref. 23). The upper quartile was used as the cutoff point. The Ki-67 labeling index was determined as described previously (23). Immunohistochemical double staining for CD34 and Ki-67 was also done as described previously (24). Initially, Ki-67 was stained and visualized with diaminobenzidine as a brown-colored chromogen, followed by detachment of antibodies; then secondary immunohistochemistry was done to detect CD34; and the reaction product was visualized with VIP as a purple-colored chromogen (Vector Laboratories).

Evaluation of i.t. MVD. For evaluation of i.t. MVD, microvessels were detected by morphologic observation and immunohistochemical labeling with the endothelial markers CD31, CD34, and Factor VIII. In our preliminary study, three different markers detected endothelial cells similarly. CD34 showed the strongest intensity among them and could detect endothelial cells easily, but sometimes, it labeled fibroblasts that could be easily distinguished from vascular endothelial cells by their histology. Factor VIII showed the weakest staining intensity among them. Then we used CD34 for MVD assay and CD31 for immunofluorescence double staining. All independent CD34-positive vessel structures were counted, irrespective of the presence of an identifiable lumen. For assessment of MVD, we used three different methods as follows. Average MVD (Av-MVD) was analyzed by selecting 10 randomized fields per tumor at a magnification of ×200 (0.95 mm<sup>2</sup> per field), and the number of CD34-positive vessel structures in each field was counted. The mean number of vessels was then calculated after exclusion of the lowest and highest values measured (16). Hotspot MVD was assessed by a modification of the Weidner technique (21). The H&E-stained tissue sections were screened, and three areas with the most intense vascularization were selected at low magnification. We then counted CD34-positive vessels at a magnification of ×200, and the average counts for the three fields were calculated. For solid area MVD (S-MVD), the H&E-stained tissue sections were screened, and we selected three areas showing the most solid growth pattern of tumor cells, which often contained large solid nests or a diffuse growth pattern. Then CD34-positive vessels at a magnification of ×200 were counted in each corresponding area. The average counts of the three fields was calculated and defined as the S-MVD. Two observers, having no access to the patient data, evaluated independently MVD, morphometrical vessel characters, and proliferating endothelial cells described below. Their final value was the average of the value counted by the two observers. To assess intraobserver reproducibility, several tissue sections were counted thrice by each observer. To assess interobserver reproducibility, 10 data counted by each observer for the same tumor were compared (16).

Immunofluorescence double staining. Immunofluorescence double staining was done on 30-µm-thick, formalin-fixed, paraffin-embedded tissue sections as described previously (24), with some modifications. All antibodies were diluted in 0.2% Triton X-100 and 5% skim milk in TBS-T. α-SMA antigens were stained by the CSA system (DAKO) with our modification, and then CD31 was stained with CSAII (DAKO). Reaction time for the primary and secondary antibodies was extended to overnight and 1 h, respectively. After reaction with biotinconjugated tyramide solution, the sections were incubated with Texas Red-conjugated avidin (1:200) for 1 h at room temperature. After detaching the antibodies by acid treatment (100 mmol/L glycine/HCl, pH 2.2) for 2 h, the sections were stained with CD31 using CSAII according to the manufacturer's instructions with modifications. Just after reaction of the sections with FITC-conjugated tyramide, the sections were washed and mounted with Vectashield mounting medium (Vector Laboratories). Immunostained tissue sections were analyzed with a confocal microscope (LSM5 Pascal; Carl Zeiss Jena GmbH, Jena, Germany) equipped with a 15-mW Kr/Ar laser. The confocal files were saved, compiled, and fused to make threedimensional pictures.

To estimate the branching frequency of blood vessels, 12 randomized fields were selected for each tumor at a magnification of ×200. The distance of blood vessels between the closest two branches in each field was measured, and the mean length for each tumor was calculated, which we termed the unbranched vessel length. To estimate variability in the luminal diameter of blood vessels, 12 randomized fields were selected for each tumor at a magnification of ×400. The maximum and minimum luminal diameters of blood vessels between the closest two branches in each field were measured, and the average of the difference in diameter was calculated. To evaluate abnormality of blood vessels showing irregular vessel wall shapes and distortion, i.t. vessels were divided into five categories: category 1 corresponded to regular vessels in normal islets of Langerhans, category 5 corresponded to the most severely changed vessels as shown in Fig. 4G to I, and categories 2 to 4 corresponded to vessels with mild to severe abnormalities between categories 1 and 5.

Endothelial cell proliferation in i.t. blood vessels. To evaluate the proliferation of endothelial cells, tumor tissues that had been double stained for Ki-67 and CD34 were assessed by modified previous methods (25, 26). Fifty randomized fields at a high magnification (×400) were selected for each tumor, and we counted the number of CD34-expressing endothelial cells with Ki-67 – positive nuclei in each field, then the total amount was defined as the endothelial cell proliferation (ECP). The ECP proliferation index (EPI) was defined as the ECP divided by the Av-MVD that was assessed in the same fields because MVD was different in each tumor.

Statistical analysis. Statistical analyses were done with StatView-J 5.0 software (Abacus Concepts, Berkeley, CA) and SPSS statistical software version 12.0 (SPSS, Inc., Chicago, IL). Association between categorical variables was examined by Fisher's exact probability test. Mann-Whitney nonparametric tests were used to compare categorical with continuous tumor variables when there were two categories, whereas Kruskal-Wallis nonparametric tests were used instead when there were more than two categories. Differences at P < 0.05 were considered significant. Survival rates were computed by the Kaplan-Meier method and compared by the log-rank test.

### Results

The clinicopathologic characteristics of the 37 patients with PETs are described in Materials and Methods and Table 1.

Histologic structural pattern. The histologic pattern of tumor growth was studied to clarify whether it could predict tumor behavior. Initially, we classified PETs into four categories based on the solidness of the predominant tumor histology, ranging from grade 1, which was least solid, to grade 4, which showed



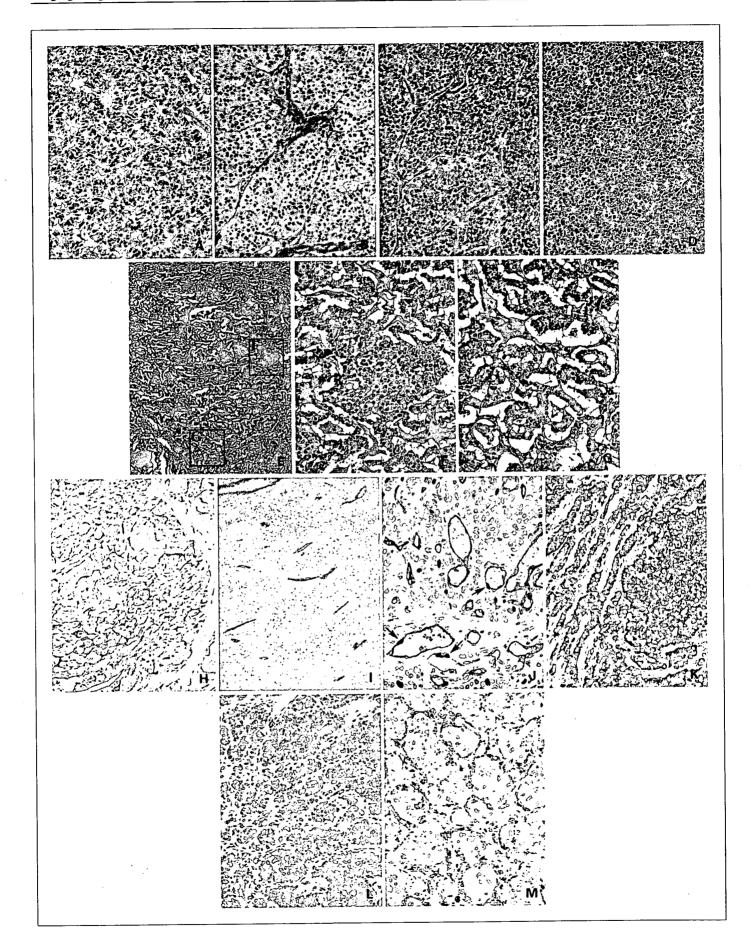

the most solid and diffuse growth (Fig. 1A-D). Most of the PETs were classified as grade 1 (19 of 37; Table 2), which included tumors with a predominant histologic structure showing a thin trabecular, gyriform, or pseudoglandular pattern. All of the grade 3 PETs belonged to WHO-3, and grade 4 PETs belonged to WHO-4. There was no significant correlation between any of the grades and disease-free survival, but disease-free survival became closely correlated when grade 1 and 2 PETs were combined (Fig. 2A).

We then selected PETs that had a "large solid nest" defined as the presence of  $\geq 11$  tumor cells in the minor axis, independent of the overall tumor histologic pattern (Fig. 1E-G). Twenty PETs had large solid nests, including five grade 1 PETs, seven grade 2 PETs, and eight grade 3 and grade 4 PETs (Table 2). Interestingly, all the patients that suffered tumor recurrence had PETs with large solid nests, and all the patients without large solid nests remained disease-free. The presence of large solid nests was a significant factor correlated with disease-free survival (log-rank test, P=0.003; Fig. 2B). The presence of large solid nests was significantly correlated with tumor size (P=0.008), invasion to surrounding organs (P=0.002), lymph node metastasis (P=0.018), hematogenous metastasis (P=0.0006), vascular invasion (P=0.0002), and Ki-67 index (P=0.007; Table S1).

MVD. The relationship between MVD and biological behavior in human PETs is controversial (16-18), probably as a result of how MVD is counted. To clarify whether MVD is related to tumor behavior and to select the best way to count MVD, we tried to measure MVD of PETs using three different counting methods (Materials and Methods; Fig. 1H and I): Av-MVD, hotspot MVD, and S-MVD. Av-MVD ranged from 59.4 to 423.5 vessels per field (mean, 189.1; median, 167.6); hotspot MVD ranged from 132.3 to 625.0 vessels per field (mean, 288.3; median, 268.0); and S-MVD ranged from 30.0 to 468.3 vessels per field (mean, 161.5; median, 132.3). Av-MVD and S-MVD decreased according to the progression of PETs by the WHO classification, and this was statistically significant (Kruskal-Wallis test: Av-MVD, P = 0.010; S-MVD, P = 0.003; Fig. 3A and Fig. S1). Hotspot MVD did not show apparent differences among the WHO classes (P = 0.500; Fig. S1). When all the PETs were divided into two groups based on median MVD, the high MVD group showed longer patient survival than the low MVD group (Fig. 3B and Fig. S1). The difference was clearer for S-MVD (log-rank test, P = 0.002), and the high S-MVD group included no patients with recurrent tumors. S-MVD was significantly correlated with tumor size (P = 0.002), invasion to surrounding organs (P = 0.001), lymph node metastasis (P = 0.0006), hematogenous metastasis (P =0.0004), vascular invasion (P < 0.0001), perineural invasion (P = 0.007), and Ki-67 index (P = 0.0002; Table S1).

Vascular ECP. The dynamics of neoangiogenesis in PETs was assessed by ECP (Materials and Methods; Fig. 1J). ECP ranged from 0 to 26 (mean, 7.59; median, 7). Surprisingly, the ECP was higher in low S-MVD tumors (P = 0.011; Fig. 3C). EPI (Materials and Methods; range, 0.00-0.27; mean, 0.057;

**Table 2.** Relationship between histologic structural grades or tumors with large solid nests and WHO classification of pancreatic endocrine tumors

	Grade 1	Grade 2	Grade 3	Grade 4	Total cases
WHO-1	4 (1)	2 (2)	0	0	6 (3)
WHO-2	11 (2)*	3 (1)	0	0	14 (3)
WHO-3	4 (2)**	5 (4)*	6 (6)****	0	15 (12)
WHO-4	0	0	Ó	2 (2)*	2 (2)
Total	19 (5)	10 (7)	6 (6)	2 (2)	37 (20)

NOTE: The numbers of patients with PET having large solid nests are in parentheses.

median, 0.038) was also higher in PETs with low S-MVD and was significantly correlated with WHO classification (Kruskal-Wallis test, P=0.001; Fig. 3D). When patients were divided into two groups by the median EPI, the high EPI group showed significantly shorter disease-free survival than the low EPI group (log-rank test, P=0.005; Fig. 3E). EPI was significantly correlated with tumor size (P<0.0001), invasion to surrounding organs (P=0.005), lymph node metastasis (P=0.020), hematogenous metastasis (P=0.003), vascular invasion (P<0.0001), and Ki-67 index (P=0.0008; Table S1).

Vascular characteristics. We then analyzed the structures of blood vessels to determine whether blood vessels change to poorly formed vessels with multiple abnormalities, in association with tumor progression. We analyzed 9 PETs with high S-MVD and 13 PETs with low S-MVD that were available for immunofluorescence analysis using 30-µm-thick tissue sections stained for CD31 and  $\alpha$ -SMA. There were fine mesh-like structures consisting of smooth, thin, and relatively regular vessels in tumors with high S-MVD (Figs. 1H and 4D-F). The rough structure of the vasculature in tumors with high S-MVD was similar to the vascular features of normal islets of Langerhans (Fig. 4A-C), although the vessels in the tumors were thick, and their detailed structures were irregular. In contrast, the vasculature in PETs with low S-MVD was less branched and relatively straight (Fig. 4J), consisting of thicker, more irregularly shaped and often distorted vessels (Figs. 11, 4G-I and 4L). In high-power view, instead of mature branches, there were many very small and irregular buds on the vessels, which showed highly abnormal features (Fig. 41). α-SMA – positive cells covered these irregular buds. The luminal diameter of vessels was more variable in PETs with low S-MVD than in PETs with high S-MVD (Fig. 4K). Almost all the i.t. blood vessels were covered by  $\alpha$ -SMA – positive mural cells, although  $\alpha$ -SMA – positive multiple layers were often observed in PETs with low S-MVD. These findings indicated that i.t. blood vessels in PETs with low S-MVD were poorly formed blood vessels with multiple abnormalities,

 $<sup>^*</sup>n$ , number of asterisks (\*) represent numbers of patients with PET recurrence.

Fig. 1. A to D, histologic structural grading of PETs based on the degree of solid growth of tumor cells in the predominant architecture. Grade 1 tumor consists of small nests (A). Grade 2 tumor consists of moderate nests (B). Grade 3 tumor consists of large solid nests (C). Grade 4 tumor grows in a diffuse solid pattern (D). E to G, large solid nests. Tumor cells proliferate predominantly in a trabecular pattern and sometimes form large solid nests focally in low-power view (E). Middle-power view of large solid nests (F) and trabecular pattern (G). H to M, immunohistochemistry. CD34-labeled endothelial cells are detected in PETwith high MVD (H) and in PET with low MVD (I) in low-power view. J. CD34 (puple) is expressed in vascular endothelial cells, and nuclei of proliferating cells are labeled by Ki-67 (brown) in high-power view. Arrows, proliferating endothelial cells. K, VEGF-A stained in cytoplasm of PET cells in middle-power view. CXCL-12 stained in PET cells (L) and blood vessels (M) in middle-power view.

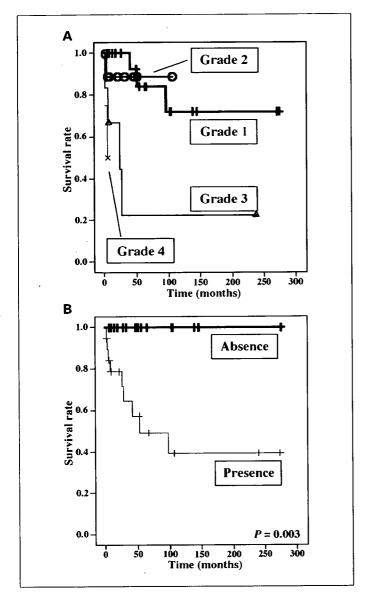

Fig. 2. Kaplan-Meier survival curves of the 37 patients with PETs. A, PETs are classified by predominant histological structures into four grades. There was no significant correlation between this classification and disease-free survival. B, PETs are divided by the presence or absence of large solid nests. Patients with PETs showing large solid nests had significantly shorter disease-free survival (log-rank test, P = 0.003).

whereas blood vessels in PETs with high S-MVD still had the characteristics of endocrine organs.

Expression of VEGF-A and CXCL-12 in PETs. To assess the angiogenic factors in PETs, we analyzed the expression of VEGF-A and CXCL-12 in tumor cells and i.t. blood vessels by immunohistochemistry (Fig. 1K-M). CXCL-12 is known to be a CXC chemokine involved in the recruitment of circulating endothelial progenitor cells from bone marrow to the target organs (27, 28). High expression of CXCL-12 in tumor cells was significantly correlated with high EPI (P = 0.020; Table 3) and low S-MVD (P = 0.0006; Table 3), although expression of CXCL-12 in i.t. blood vessels and VEGF-A expressed in tumor cells did not closely correlate with EPI and S-MVD (Table 3). High expression of VEGF-A in tumor cells was significantly correlated with high expression of CXCL-12 in i.t. blood vessels

(P < 0.0001) but not to other clinicopathologic variables, including expression of CXCL-12 in tumor cells (Table 3). A high value of CXCL-12 in the tumor was significantly correlated with marked vascular invasion (P = 0.0006), the presence of hematogenous metastasis (P = 0.006), large tumor size (P = 0.035), a high Ki-67 index (P = 0.006), and the presence of large solid nests (P = 0.018). Furthermore, PETs having high amounts of CXCL-12 in the tumor cells were closely correlated with a shorter disease-free patient survival rate (log-rank test, P = 0.018; Fig. 3F).

#### Discussion

In this study, we found a new histologic marker for predicting the biological behavior of PETs (i.e., "the presence of focal large solid nests"), which is independent of the predominant histologic structure. Then we measured S-MVD and showed a close correlation between low MVD and an unfavorable prognosis in PETs. Paradoxically, i.t. vessels of PETs with a high MVD showed low EPI and vice versa. Morphometric analysis showed that blood vessels in PETs with low MVD were more poorly formed and had more irregular and abnormal features, whereas blood vessels in PETs with high MVD showed relatively regular mesh-like features similar to vessels in normal islets of Langerhans. These findings imply that a high MVD seems to be a characteristic of blood vessels in islets of Langerhans, and that EPI can be a hallmark of angiogenic activity in tumor-associated blood vessels in PETs. Our data also suggest that EPI and S-MVD are predictors of the biological behavior of PETs. We analyzed angiogenic factors in PETs and found that high EPI and low MVD were significantly correlated with high expression of CXCL-12 in tumor cells but not with the expression of CXCL-12 in i.t. blood vessels and VEGF-A. Combined with the data for the relationship between CXCL-12 and other variables, it is suggested that CXCL-12 produced in tumor cells is involved in the angiogenesis of tumor-associated vessels and hematogenous spread as well as proliferation of tumor cells and thus may contribute to the aggressiveness of PETs. CXCL-12 is the first molecule to be highlighted as a possible angiogenic factor playing important roles in the neoangiogenesis of PETs. Thus, we have provided novel data on the prognostic features of tumor architecture and tumor-associated angiogenesis in PETs.

In contrast to the predominant histologic structures, the presence of focal large solid nests delineated PETs with aggressive behavior. Even in grade 1 and 2 PETs, patients with large solid nests had significantly shorter disease-free survival than patients without them (P = 0.024). Interestingly, metastatic PETs showed almost the same histologic architecture as the original pancreatic tumors and were not occupied by tumor cells with solid growth. These findings suggest that tumor cells in large solid nests are not more progressed or more malignant than their origin, and that the presence of large solid nests represents the potential for tumor malignancy.

By comparing three methods for evaluation of MVD, we found that the best variable for predicting the representative biological characteristics of PETs was S-MVD. This seems reasonable because in PETs, we showed that a focal tumor structure showing the most solid growth represents the behavior of the tumor as a whole. Morphometric analysis also showed that irregularity and abnormality of i.t. blood vessels were associated with tumor growth pattern where the vessels were present. These findings

imply that tumor architecture is closely correlated with local vessel formation, and that tumor cells and blood vessels seem to be a pair of components within a single structure.

Our results indicate that EPI and MVD can be prognostic variables in patients with PETs. Abnormal tumor-associated blood vessels tend to grow rapidly (10), consistent with the fact that PETs with more poorly formed blood vessels have a high

EPI. EPI is also significantly correlated with hematogenous spread (vascular invasion, P < 0.0001; hematogenous metastasis, P = 0.003) and survival (P = 0.005) in PETs. Recently, similar results were indicated in the other tumor by Stefansson et al. That is, increased vascular proliferation was associated with aggressive features of tumors and was an independent prognostic factor in endometrial carcinoma (26).





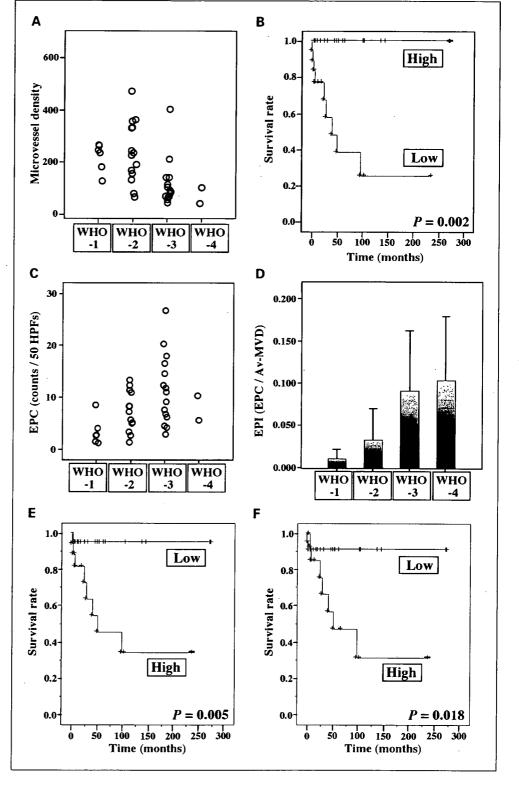

What kinds of molecules are involved in tumor-associated angiogenesis in PETs? It has been reported that in many kinds of cancers VEGF produced in tumor cells accelerates tumorassociated angiogenesis, leading to tumor growth and a high frequency of hematogenous tumor cell spread (14). VEGF-A expression in PETs is reported to be not closely correlated with MVD (16, 18) or to be closely correlated with high MVD (17). In our series, there was no close correlation of VEGF-A expression with growth of blood vessels, hematogenous spread, or tumor growth in PETs, but with high expression of CXCL-12 in i.t. blood vessels. CXCL-12 has chemotactic activity for leukocytes (28) and stem cells (29). Grunewald et al. reported that VEGF-A induces adult neovascularization mediated by CXCL-12 expression in the microenvironment. VEGF-A recruits endothelial progenitor cells from the bone marrow to the blood and induces expression of CXCL-12, which traps and correctly positions endothelial progenitor cells around growing vessels in tissues (27). Our study suggested that VEGF-A induced the expression of CXCL-12 in tumor vessels, although such events did not lead to tumor-associated neoangiogenesis in PETs. In contrast, high EPI was closely correlated with high CXCL-12 produced in tumor cells (P = 0.020). High expression of CXCL-12 in tumor cells was also positively correlated with variables of hematogenous tumor spread (versus vascular invasion, P = 0.0006; versus hematogenous metastasis, P = 0.006) and tumor growth (versus tumor size, P = 0.035; versus Ki-67 index, P =0.006) and also with shorter patient survival (P = 0.018). These findings suggest that CXCL-12 produced in tumor cells is involved in the aggressive features of tumor mediated by neoangiogenesis and tumor growth. Orimo et al. reported that carcinoma-associated fibroblasts in breast cancer secrete CXCL-12, which promotes the growth of the tumor cells both directly

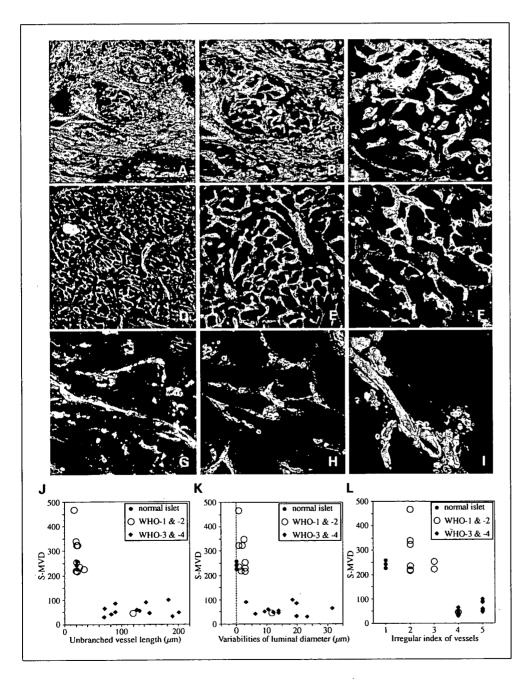

Fig. 4. Characterization of tumorassociated blood vessels in double immunofluorescence examination of CD31 (green) and α-SMA (red) using 30-µm-thick sections. Normal islet of Langerhans in low-power (A), middle-power (B), and high-power (C) view. PET with high S-MVD in low-power (D), middle-power (E), and high-power (F) view. PETwith low S-MVD in low-power (G), middle-power (H), and high-power (1) view. J to L, morphometric analyses of PETs. I.t. blood vessels were examined for unbranched vessel length (J), variability of luminal diameter (K), and vessel irregularity (L).

Table 3. Relationship between clinicopathologic variables and VEGF-A or CXCL-12

Variables	n		VEGF-A		CXCL-	12 in tumor	cells	CXCL-1	L2 in blood v	essels
		High (n = 19)	Low (n = 18)	P	High (n = 19)	Low (n = 18)	P	High (n = 19)	Low (n = 18)	P
Age (y)										
≤55	19	8	11	NS	8	11	NS	8	11	NS
>55	18	10	8		7	11		11	7	
Sex										
Female	22	13	9	NS	10	12	NS	13	9	NS
Male	15	5	10		5	10		6	9	
Functional ho		•								
Absence	33	16	17	NS	14	19	NS	17	16	NS
Presence	4	2	2		1	3		2	2	
Tumor size (c	•									
<2	13	3	10	0.038	2	11	0.035	4	9	NS
≥2	24	15	9		13	11		15	9	
Invasion to s										
Absence	25	12	13	NS	7	18	NS	15	10	NS
Presence	12	6	6		8	4		4	8	
Lymph node										
Absence	22	8	14	NS	6	16	NS	11	11	NS
Presence	15	10	5		9	6		8	7	
Hematogenou										
Absence	27	12	15	NS	7	20	0.006	13	14	NS
Presence	10	6	4		8	2		6	4	
Vascular inva										
Absence	18	6	12	NS	2	16	0.0006	9	9	NS
Presence	19	12	7		13	6		10	9	
Perineural inv										
Absence	22	10	12	NS	7	15	NS	12	10	NS
Presence	15	8	7		8	7		7	8	
Ki-67 labeling	•									
<b>≤</b> 5	21	8	13	NS	4	17	0.006	9	12	NS
>5	16	10	6		11	5		10	6	
Histologic str										
1 + 2	29	15	14	NS	10	19	NS	18	11	0.019
3 + 4	8	3	5		5	3		1	7	
Large solid ne										
Absence	17	7	10	NS	3	14	0.018	9	8	NS
Presence	20	11	9		12	8		10	10	
S-MVD		_			_	_				
High	18	7	11	NS	2	16	0.0006	10	8	NS
Low	19	11	8		13	6		9	10	
EPI			_			_			_	
High	18	11	7	NS	11	7	0.020	10	8	NS
Low	19	7	12		. 4	15		9	10	
VEGF-A	4.0					_			_	
High	18				10	8	NS	16	2	< 0.0001
Low	19 .	•			5	14		3	16	
CXCL-12 in tu								_	_	
High	15	10	. 5	NS				8	7	NS
Low	22	8	14					11	11	
CXCL-12 in ve			_		_					
High	19	16	3	<0.0001	8	11	NS			
Low	18	2	16		7	11				

Abbreviation: NS, not significant.

\*Tumor metastasized to liver or other organs by hematogenous spreading before and/or after the surgical resection of PETs.

and indirectly, and promotes neoangiogenesis by recruiting endothelial progenitor cells (30). Finally, high expression of CXCL-12 in tumor cells had a close correlation with the presence of large solid nests (P=0.018). It is possible that CXCL-12 produced by tumor cells may mediate the formation of focal solid structures by a pair of solid growing tumor cells and their surrounding tumor-associated blood vessels with highly abnormal features. Furthermore, it is suggested that interrupting the angiogenic

pathway mediated by CXCL-12 may provide a novel and efficient antiangiogenesis strategy for the treatment of PETs.

# **Acknowledgments**

We thank Drs. Kazuaki Shimada, Yoshihiro Sakamoto, Hidenori Ojima, and Hiroki Ochiai for useful discussions and Kaoru Onozato, Yuko Yamauchi, Fumi Kaiya-Toshioka, Ayaka Miura, and Rie Itoh for their technical advice.

#### References

- DeLellis RA, Lloyd RV, Heitz PU, Eng C. World Health Organization classification of tumours. Pathology and genetics of tumours of endocrine organs. Lyon: IARC Press; 2004. p. 175 – 208.
- Solcia E, Capella C, Klöppel G. Tumors of the pancreas. Atlas of tumor pathology. 3rd series, fascicle 20. Washington (DC): Armed Forces Institute of Pathology; 1997.
- Maderia I, Terris B, Voss M, et al. Prognostic factors in patients with endocrine tumours of the duodenopancreatic area. Gut 1998;43:422-7.
- Hochwald SN, Zee S, Conlon KC, et al. Prognostic factors in pancreatic endocrine neoplasms: an analysis of 136 cases with a proposal for low-grade and intermediate-grade groups. J Clin Oncol 2002;20: 2633–42.
- Jorda M, Ghorab Z, Fernandez G, Nassiri M, Hanly A, Nadji M. Low nuclear proliferative activity is associated with nonmetastatic islet cell tumors. Arch Pathol Lab Med 2003;127:196–9.
- Deshpande V, Castillo CF, Muzikansky A, et al. Cytokeratin 19 is a powerful predictor of survival in pancreatic endocrine tumors. Am J Surg Pathol 2004;28: 1145-53.
- Goto A, Niki T, Terada Y, Fukushima J, Fukayama M. Prevalence of CD99 protein expression in pancreatic endocrine tumors (PETs). Histopathology 2004;45: 384-92.
- Hanahan D, Folkman J. Patterns and emerging mechanisms of the angiogenic switch during tumorigenesis. Cell 1996;86:353–64.
- Lopez T, Hanahan D. Elevated levels of IGF-1 receptor convey invasive and metastatic capability in a mouse model of pancreatic islet tumorigenesis. Cancer Cell 2002;1:339-53.
- 10. Jain RK. Molecular regulation of vessel maturation. Nat Med 2003:9:685-93.

- Morikawa S, Baluk P, Kaidoh T, et al. Abnormalities in pericytes on blood vessels and endothelial sprouts in tumors. Am J Pathol 2002;160:985–1000.
- Hashizume H, Baluk P, Morikawa S, et al. Openings between defective endothelial cells explain tumor vessel leakiness. Am J Pathol 2000;156:1363–80.
- Ellis LM, Fidler IJ. Tumor angiogenesis. In: Mendelsohn J, Howley PM, Israel MA, et al. editors. The molecular basis of cancer. 2nd ed. Philadelphia: Saunders; 2001. p. 173–85.
- Carmeliet P, Jain RK. Angiogenesis in cancer and other diseases. Nature 2000;407:249 – 57.
- Poon RTP, Ng IOL, Lau C, et al. Tumor microvessel density as a predictor of recurrence after resection of hepatocellular carcinoma: a prospective study. J Clin Oncol 2002;20:1775–85.
- Marion-Audibert AM, Barel C, Gouysse G, et al. Low microvessel density is an unfavorable histoprognostic factor in pancreatic endocrine tumors. Gastroenterology 2003;125:1094 – 104.
- 17. Couvelard A, O'Toole D, Turley H, et al. Microvascular density and hypoxia-inducible factor pathway in pancreatic endocrine tumours: negative correlation of microvascular density and VEGF expression with tumour progression. Br J Cancer 2005;92:94 – 101.
- 18. La Rosa S, Uccella S, Finzi G, Alvarello L, Sessa F, Capella C. Localization of vascular endothelial growth factor and its receptors in digestive endocrine tumors: correlation with microvessel density and clinicopathologic features. Hum Pathol 2003;34:18-27.
- Tan G, Cioc AM, Perez-Montiel D, Ellison EC, Frankel WL. Microvascular density does not correlate with histopathology and outcome in neuroendocrine tumors of the pancreas. Appl Immunohistochem Mol Morphol 2004;12:31 – 5.
- Folkman J. Clinical applications of research on angiogenesis. N Engl J Med 1995;333:1757–63.

- 21. Weidner N. Tumoural vascularity as a prognostic factor in cancer patients: the evidence continues to grow. J Pathol 1998;184:119–22.
- Weidner N, Semple JP, Welch WR, Folkman J. Tumor angiogenesis and metastasis - correlation in invasive breast carcinoma. N Engl J Med 1991;324:1 – 8.
- 23. Takahashi Y, Hiraoka N, Onozato K, et al. Solid-pseudopapillary neoplasms of the pancreas in men and women: do they differ? Virchows Arch 2006;448: 561 9.
- Hiraoka N, Onozato K, Kosuge T, Hirohashi S. Prevalence of FOXP3<sup>+</sup> regulatory T cells increases during the progression of pancreatic ductal adenocarcinoma and its premalignant lesions. Clin Cancer Res 2006; 12:5423–34.
- Eberhard A, Kahlert S, Goede V, et al. Heterogeneity of angiogenesis and blood vessel maturation in human tumors: implications for antiangiogenic tumor therapies. Cancer Res 2000;60:1388–93.
- Stefansson IM, Salvesen HB, Akslen LA. Vascular proliferation is important for clinical progress of endometrial cancer. Cancer Res 2006;66:3303–9.
- Grunewald M, Avrahum I, DorY, et al. VEGF-induced adult neovascularization: recruitment, retention, and role of accessory cells. Cell 2006;124:175–89.
- 28. Bluel CC, Farzan M, Choe H, et al. The lymphocyte chemoattractant SDF-1 is a ligand for LESTR/fusin and blocks HIV-1 entry. Nature 1996;382: 829–33.
- Peled A, Petit I, Kollet O, et al. Dependence of human stem cell engraftment and repopulation of NOD/SCID mice on CXCR4. Science 1999;283:845 – 8.
- Orimo A, Gupta PB, Sgroi DC, et al. Stromal fibroblasts present in invasive human breast carcinomas promote tumor growth and angiogenesis through elevated SDF-1/CXCL12 secretion. Cell 2005;121: 335-48.

# Wrapping the Stump of the Gastroduodenal Artery Using the Falciform Ligament During Pancreaticoduodenectomy

Yoshihiro Sakamoto, MD, Kazuaki Shimada, MD, Minoru Esaki, MD, Takahiro Kajiwara, MD, Tsuyoshi Sano, MD, Tomoo Kosuge, MD

Pancreatic fistula is the most troublesome complication after pancreaticoduodenectomy. A variety of pancreaticenteric anastomoses and other surgical techniques have been developed to prevent pancreatic fistulas, and the latest incidence of pancreatic fistula after pancreaticoduodenectomy has been reported to be 9% to 17%. 1-4 But leakage of pancreatic juice from soft pancreatic tissue cannot be eradicated, so prevention of lifethreatening complications associated with pancreatic fistula, such as delayed hemorrhage from major arteries, remains important. 5.6 We recently developed a simple technique in which the stump of the gastroduodenal artery (GDA) is wrapped using the falciform ligament during pancreaticoduodenectomy. This method may protect the stump of the GDA from being exposed to pancreatic juice and prevent the development of pseudoaneurysms or massive hemorrhaging.

## Patients and technique

Between January 2004 and December 2005, 4 attending surgeons conducted pancreaticoduodenectomies in 138 patients at our institution. The stump of the GDA was wrapped using the falciform ligament in 136 patients (77 men, 59 women; median age 64 years [range 33 to 90 years]). Sixty-seven patients had invasive pancreatic cancer, 16 had bile duct cancer, 12 had ampullary cancer, 12 had intraductal papillary mucinous tumors, 13 had duodenal cancer, 9 had endocrine tumors, 4 had

#### Competing Interests Declared: None.

Supported in part by a grant-in-aid for scientific research from the Ministry of Education, Science and Culture, and the Ministry of Health and Welfare of Japan.

Received October 10, 2006; Revised November 16, 2006; Accepted November 16, 2006.

From the Hepatobiliary and Pancreatic Surgery Division, National Cancer Center Hospital (Sakamoto, Shimada, Esaki, Kajiwara, Kosuge), and the Department of Gastrointestinal Surgery, Aichi Cancer Center Hospital (Sano), Tokyo, Japan.

Correspondence address: Yoshihiro Sakamoto, MD, Hepatobiliary and Pancreatic Surgery Division, Department of Surgery, National Cancer Center Hospital, 5-1-1 Tsukiji, Chuo-ku, Tokyo 104-0045, Japan.

gallbladder cancer, and 3 had other diseases. Fifty patients underwent Whipple procedures, and 86 patients underwent pylorus-preserving pancreaticoduodenectomies. Two patients underwent concomitant right hemihepatectomies. Combined resection of the portal vein was performed in 33 patients (24%). Preoperative dilatation of the main pancreatic duct (≥ 2 mm in diameter) was observed in 81 patients (60%), in whom the mean diameter of the main pancreatic duct was 6.5 mm.

A laparotomy was performed to dissect the falciform ligament from a point near the navel to the umbilical portion. The preperitoneal fat around the ligament was preserved as much as possible. The fine vessels between the ligament and the liver parenchyma around the cul de sac were ligated and divided, allowing the ligament to be extended to a length of more than 10 cm (Fig. 1A). The standard procedure used for pancreaticoduodenectomies performed in this study has been described elsewhere.7 Skeletonization of the hepatic artery for lymphadenectomy was routinely performed. After removal of the head of the pancreas, the hepatic artery was wrapped from the hepatic hilum to the root of the common hepatic artery using the falciform ligament. Wrapping was performed counterclockwise to avoid concealing the orifice of the common hepatic duct used in the subsequent reconstruction (Fig. 1B). After wrapping, the falciform ligament was fixed to the surrounding connective tissues, completely covering the stump of the GDA (Figs. 1C, 2).

Reconstruction of the pancreatic-enteric anastomosis was performed using a duct-to-duct pancreaticojejunostomy in 121 patients, and using the dunking method in 15 patients. Two closed drains were inserted beside the pancreaticojejunostomy and intermittent suction (20 seconds of suction at 30 cmH<sub>2</sub>O, with a 10-second interval) was applied 24 hours a day for 4 to 6 days. The amylase concentration of the fluid in the drain was measured on postoperative days 1, 2, 3, 5, and 7.

Postoperative pancreatic fistulas were diagnosed according to the definition proposed by an international

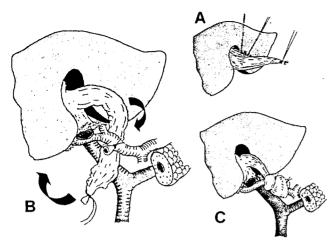

Figure 1. Schematic illustration of wrapping the stump of the gastroduodenal artery. (A) The fine vessels between the liver and the falciform ligament were ligated and divided and the ligament was extended as far as possible. (B) The common hepatic artery was wrapped using the falciform ligament to completely cover the stump of the gastroduodenal artery. Wrapping was performed counterclockwise to avoid concealing the orifice of the common bile duct. (C) The stump of the gastroduodenal artery was completely covered.

study group on pancreatic fistula, that is, when the amylase concentration of the drained fluid obtained on or after postoperative day 3 was greater than 3 times the serum amylase concentration. Pancreatic fistulas were classified into grades A, B, and C according to severity; briefly, grade A was a "transient fistula," not associated with a delay in hospital discharge; a grade B fistula led to a delay in discharge, with a persistent drainage for more than 3 weeks; and a grade C fistula was usually associated with major complications. \*

# **RESULTS**

We successfully wrapped the stump of the GDA in all 136 patients who underwent pancreaticoduodenectomy; it took about 10 minutes to perform the wrapping. Postoperative CT examinations revealed an unenhanced low-density area, corresponding to the wrapped falciform ligament, surrounding the common hepatic artery (Fig. 3).

Postoperatively, 72 patients (53%) developed pancreatic fistulas; 22 patients had grade A fistulas, 40 had grade B fistulas, and 10 had grade C fistulas. Median amylase values of in-drain fluid collected on days 1 and 3 were 1,020 IU/L (range 1 to 26,000 IU/L) and 160 IU/L (range 7 to 15,000 IU/L), respectively. One patient developed significant hemorrhage associated with a pancreatic fistula; an 80-year-old man, who had undergone



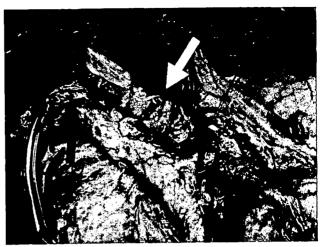

Figure 2. Wrapping the stump of the gastroduodenal artery. After the resection of the pancreatic head, the right hepatic artery (black arrow) was wrapped from the hepatic hilum to the root of the common hepatic artery (white arrow) using a customized falciform ligament. The stump of the distal pancreas was lifted upward using two stitches. The orifice of the common hepatic duct was clamped using forceps.

pylorus-preserving pancreaticoduodenectomy for treatment of ampullary cancer, developed intraabdominal bleeding from the stump of the GDA on day 18; the common hepatic artery was successfully embolized in this patient. Other complications included delayed gastric emptying in 37 patients (27%) and bile leakage in 4 patients (3%), and the overall morbidity rate was 67%. The median length of drain placement was 15 days and the median hospital stay was 27 days. No patients died from their operations.

# **DISCUSSION**

The falciform ligament has been used during liver surgery to repair hepatic injuries, to prevent bile leakage from the dissected plane, 9.10 and to fix the right hemiliver and maintain adequate hepatic outflow. 11 But to our knowledge, use of this ligament to cover the stump of the GDA during pancreatic surgery has never been described. This technique is simple and easy to perform, and we believe that the procedure is useful for protecting the stump of the GDA from pancreatic juice and for preventing hemorrhages. Although 50 of our patients developed grade B or C pancreatic fistulas, only 1 patient experienced a hemorrhage from the stump of the GDA. Other authors have described the efficacy of an omental flap for covering the hepatic artery and portal vein during pancreaticoduodenectomies. 12.13 But such a

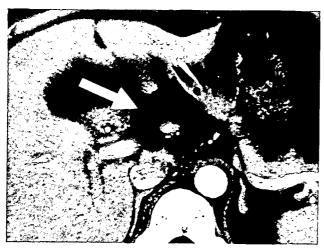

Figure 3. Postoperative CT scan showing the wrapped hepatic artery after a pancreaticoduodenectomy. The postoperative CT scan revealed a thick fat-density area, corresponding to the falciform ligament (white arrow), that completely wrapped a well-enhanced vessel, the hepatic artery. The drain was placed on the superior edge of the pancreaticojejunostomy.

flap necessitates division of the greater omentum and attention to ensure proper placement of the abundant adipose tissue.

The incidence of pancreatic fistulas at our institute is 53%, which is higher than that reported by other institutions. This relatively high incidence might be because of the definition of pancreatic fistula that is used; the international definition<sup>8</sup> includes minimal leakage of amylase-rich fluid on postoperative day 3 as a grade A pancreatic fistula; such leakage may have been neglected in other reports. <sup>1-6</sup>

Only one patient (2%) of the 50 patients with grade B or C fistulas developed a hemorrhage from the GDA on postoperative day 9. The reported incidence of massive hemorrhage in patients with pancreatic leakage is 16% to 40%. 5.6 So, hemorrhage may still occur even after the stump of the GDA has been wrapped, although the incidence of such hemorrhage in this study was lower than the reported incidence, and no mortalities occurred. This successful outcome might be from the advancement of surgical management, including the use of duct-to-duct pancreaticojejunostomies, adequate drainage of amylase-rich fluid, adequate usage of antibiotics, diagnostic accuracy as a result of CT scans, and interventional techniques. In addition, the simple wrapping

technique that was used may have contributed to the prevention of bleeding. This method could also be used to cover the stump of the splenic artery during distal pancreatectomies.

In conclusion, we have introduced our simple and easy technique for wrapping the stump of the GDA using the falciform ligament. We believe that this method may contribute to the prevention of postoperative hemorrhages associated with pancreatic fistulas.

#### **REFERENCES**

- Balcom JH IV, Rattner DW, Warshaw AL, et al. Ten-year experience with 733 pancreatic resections. Arch Surg 2001;136:391

  398.
- Adam U, Makowiec F, Riediger H, et al. Risk factors for complications after pancreatic head resection. Am J Surg 2004;187: 201–208.
- Kazanjian KK, Hines OJ, Eibl G, et al. Management of pancreatic fistulas after pancreaticoduodenectomy. Arch Surg 2005; 140:849–855.
- Muscari F, Suc B, Kirzin S, et al. Risk factors for mortality and intraabdominal complications after pancreatoduodenectomy: multivariate analysis in 300 patients. Surgery 2005;139:591– 598.
- Choi SH, Moon HJ, Heo JS, et al. Delayed hemorrhage after pancreaticoduodenectomy. J Am Coll Surg 2004;199:186–191.
- Tien YW, Lee PH, Yang CY, et al. Risk factors of massive bleeding related to pancreatic leak after pancreaticoduodenectomy. J Am Coll Surg 2005;201:554–559.
- Shimada K, Sakamoto Y, Sano T, Kosuge T. The role of paraaortic lymph node involvement on early recurrence and survival after macroscopic curative resection with extended lymphadenectomy for pancreatic carcinoma. J Am Coll Surg 2006;203: 345–352.
- 8. Bassi C, Dervenis C, Butturini G, et al. Postoperative pancreatic fistula: an international study group (ISGPF) definition. Surgery 2005;138:8–13.
- Fischer RP, Gervin AS. The use of falciform ligament in the repair of hepatic injuries. Surg Gynecol Obstet 1985;161:383– 384.
- Doerr RJ, Luchette FA, Gundlach ET, et al. Further clinical application of the falciform ligament. Surg Gynecol Obstet 1990;170:167–168.
- 11. Ogata S, Kianmanesh R, Belghiti J. Doppler assessment after right hepatectomy confirms the need to fix the remnant liver in the anatomical position. Br J Surg 2005;92:592–595.
- 12. Maeda A, Ebata T, Kanemoto H, et al. Omental flap in pancreaticoduodenectomy for protection of splanchnic vessels. World J Surg 2005;29:1122–1126.
- 13. Seyama Y, Kubota K, Kobayashi T, et al. Two-stage pancreatoduodenectomy with external drainage of pancreatic juice and omental graft technique. J Am Coll Surg 1998;187:103–105.