

Table 1
Antibodies Used

Classification/Antibody	Clone	Pretreatment	Dilution	Source
Cytokeratins				
CK1	34βB4	Microwave	1:20	Novocastra, Newcastle upon Tyne, England
CK4	6B10	Microwave	1:100	Novocastra
CK5/6	D5/16 B4	Microwave	1:50	DakoCytomation, Carpinteria, CA
CK7	OV-TL 12/30	Microwave	1:50	DakoCytomation
CK8	35βH11	Microwave	1:25	DakoCytomation
CK10	DE-K10	Microwave	1:50	DakoCytomation
CK13	KS-1A3	Microwave	1:100	Novocastra
CK14	LL002	Microwave	1:20	Novocastra
CK15	LHK15	Microwave	1:40	Novocastra
CK17	E3	Microwave	1:20	DakoCytomation
CK18	DC10	Microwave	1:25	DakoCytomation
CK19	RCK108	Microwave	1:50	DakoCytomation
CK20	Ks20.8	Microwave	1:25	DakoCytomation
Cytoskeletal filaments and markers				
Desmin	DE-R-11	Microwave	Prediluted	Ventana Medical Systems, Tucson, AZ
S-100	Polyclonal	None	Prediluted	Ventana Medical Systems
EMA	Mc5	None	Prediluted	Ventana Medical Systems
Vimentin	3B4	Microwave	Prediluted	Ventana Medical Systems
Drug resistant gene products and related markers				
Pgp	JSB-1	Microwave	1:20	Novocastra
MRP-1	MRPm6	Microwave	1:50	Sanbio, Uden, the Netherlands
MRP-2	M2III-6	Microwave	1:20	Sanbio
BCRP	BXP21	Microwave	1:20	Sanbio
Cox-1	Polyclonal	Microwave	1:50	IBL, Gunma, Japan
Cox-2	Polyclonal	Microwave	1:50	IBL
Apoptosis-associated proteins				
bcl-2	124	Microwave	1:40	DakoCytomation
bcl-x	Polyclonal	Microwave	1:500	Becton Dickinson Biosciences, San Jose, CA
bax	Polyclonal	Microwave	1:20	Oncogene Research Products, Cambridge, MA
bcl-1	P2D11F11	Microwave	Prediluted	Ventana Medical Systems
p 53	DO-7	Microwave	1:50	DakoCytomation
Growth factors and hormone receptors				
EGFR	EGFR.113	Microwave	1:10	Novocastra
c-erbB-2	CB11	Microwave	Prediluted	Ventana Medical Systems
IGFR	24-31	Microwave	1:100	Chemicon, Temecula, CA
c-kit	Polyclonal	Microwave	1:50	DakoCytomation
PgR	1A6	Microwave	Prediluted	Ventana Medical Systems
ER	6F11	Microwave	Prediluted	Ventana Medical Systems
Cellular adhesion molecules				
β-catenin	14	Microwave	1:200	Becton Dickinson Biosciences
E-cadherin	36	Microwave	1:100	Becton Dickinson Biosciences
NCAM	NCC-Lu-243	Microwave	1:25	Nippon Kayaku, Tokyo, Japan
CD29	7F10	Microwave	1:20	Novocastra
CD44	DF1485	Microwave	1:40	Novocastra
Cluster differential markers				
CD15	BY87	Microwave	Prediluted	Ventana Medical Systems
CD30	1G12	Microwave	Prediluted	Ventana Medical Systems
Mucin-related proteins				
Muc-1	Ma695	Microwave	1:100	Novocastra
Muc-2	Ccp58	Microwave	1:100	Novocastra
Muc-5AC	CLH2	Microwave	1:50	Novocastra
Muc-6	CLH5	Microwave	1:50	Novocastra
M-CCMC-1	HIK1083	Microwave	1:10	Kanto Chemical, Tokyo, Japan
Pneumocyte differential markers				
TTF-1	8G7G3/1	Microwave	1:50	DakoCytomation
SPPB	19H7	Microwave	1:25	Novocastra

BCRP, breast cancer resistance protein; EGFR, epidermal growth factor receptor; EMA, epithelial membrane antigen; ER, estrogen receptor; IGFR, insulin-like growth factor receptor; MRP, multidrug resistance protein; NCAM, neural cell adhesion molecule; PgP, P-glycoprotein; PgR, progesterone receptor; SPPB, surfactant precursor protein B; TTF, thyroid transcription factor.

score for that case. If one sample was lost, the staining score was calculated from the data for the remaining specimen alone. The staining scores for the specimens that contained SCLC combined with LCNEC were calculated using the intensity of staining and the percentage of each component stained on the entire slide.

Statistical Analysis

The staining score data are reported as means plus 95% confidence intervals. The Mann-Whitney *U* test was used to compare the staining scores of the LCNEC group and the SCLC group. All *P* values reported are 2-sided, and the significance

level was set at less than .05. Differences between proportions were evaluated by using the Fisher exact test. All analyses were performed using Statview software (version 5.0 for Windows, SAS Institute, Cary, NC).

Results

Of the 5,406 core samples, 70 (1.3%) were lost on the TMA during processing of the slides for H&E preparation and immunostaining.

Positive Rates of LCNEC and SCLC

The percentages of LCNEC cases and SCLC cases that reacted positively for each antibody are summarized in **Table 2**. A positive reaction for cytokeratin (CK)18 was observed in 38 (97%) of 39 cases of LCNEC and 10 (71%) of 14 cases of SCLC, and the difference was significant ($P = .0143$). A positive reaction for E-cadherin was observed in 30 (77%) of 39 cases of LCNEC and 6 (43%) of 14 cases of SCLC, and the difference was significant ($P = .0419$).

Staining Scores for LCNEC and SCLC

The LCNEC and SCLC staining scores for each antibody are summarized in **Table 2**. Of the 13 cytokeratins tested, CK7 and CK18 had significantly higher staining scores in LCNEC. CK7 immunoreactivity was found in 30 (77%) of 39 cases of LCNEC and 7 (50%) of 14 cases of SCLC. The average staining score was 113 in LCNEC and 49 in SCLC; the difference was significant ($P = .0301$). **Image 2A** shows CK7 immunostaining of an LCNEC case with a staining score of 270. **Image 2B** shows CK7 immunostaining of an SCLC case with a staining score of 10. The average CK18 staining score was 171 in LCNEC and 60 in SCLC, and the difference was significant ($P = .0008$). **Image 2C** and **Image 2D** show CK18 immunostaining of an LCNEC case with a staining score of 240 and an SCLC case with a staining score of 40. No significant differences between LCNEC and SCLC were found in the expression of the other cytokeratins tested.

LCNEC had significantly higher staining scores for E-cadherin and β -catenin. E-cadherin expression was localized mainly on the membranes of the tumor cells. In some cases, E-cadherin expression was localized in the cytoplasm and nucleus, but results were recorded as negative. The average staining score for E-cadherin was 77 in LCNEC and 9 in SCLC. **Image 2E** and **Image 2F** show that the E-cadherin staining score was 80 in LCNEC and 10 in SCLC. **Image 2F** shows an E-cadherin staining score of 10 in SCLC. The expression of β -catenin was localized on the membranes and, in some cases, on the nucleus of the tumor cells. We classified the pattern of expression of β -catenin according to whether there was membranous or nuclear staining. Membranous β -catenin staining

was found in 38 (97%) of 39 LCNEC cases and all 14 SCLC cases (100%). The average membranous β -catenin staining score was 191 in LCNEC and 120 in SCLC. **Image 2G** shows a membranous β -catenin staining score of 200 in LCNEC. **Image 2H** shows that the β -catenin staining score was 60 in SCLC. Nuclear β -catenin immunoreactivity was found in 5 (13%) of 39 LCNEC cases but in 0 (0%) of 14 SCLC cases. The average nuclear β -catenin staining score was 31 in LCNEC and 0 in SCLC, and the difference was not significant ($P = .4801$). There were no significant differences between LCNEC and SCLC in expression of the other cellular adhesion molecules.

We evaluated the expression of several other biologic markers, but no differences in expression were found between LCNEC and SCLC (**Table 2**).

Immunohistochemical Staining of CK7, CK18, E-Cadherin, and β -Catenin in Cross-Sections Containing LCNEC and SCLC Components

To determine whether the differences in expression of CK7, CK18, E-cadherin, and β -catenin in LCNEC and SCLC found as a result of the TMA analysis could be applied generally, their expression was evaluated in 3 cases of combined SCLC and LCNEC on slides that contained both components. The staining scores in these 3 cases are summarized in **Table 3**. In cases 1 and 2, expression of CK7, CK18, and β -catenin was clearly higher in the LCNEC components **Image 3**, and the results for these antibodies seemed similar to the results of TMA; however, E-cadherin expression was modestly higher in the LCNEC component in 1 case (case 1).

Discussion

The aim of the present study was to identify the distinct immunophenotypes of LCNEC and SCLC, and the technique used was based on large-scale analysis of protein expression detected by immunohistochemical analysis. Although it must be kept in mind that a potential limitation of TMA is that small core samples might not be representative of whole tumors, particularly in heterogeneous cancers,¹⁴ the use of TMA has the advantage of enabling protein profiling, which probably more closely reflects the biologic characteristics of the tumor cells than does RNA detection. In the present study, we used the products of the staining intensity and distribution scores to assess immunoreactivity because they reveal phenotypic differences in greater detail. The TMA method identified 4 proteins as being overexpressed in LCNEC compared with SCLC: CK7 and CK18, which are involved in cytoskeleton organization, and β -catenin and E-cadherin, which are involved in cell adhesion. The results obtained were not surprising because the most striking morphologic differences between LCNEC and SCLC are cell shape and adhesiveness.

Table 2
Positivity Rate, Staining Scores, and P Values for 39 Cases of LCNEC and 14 Cases of SCLS

Classification/Antibody	Positive Cases*			Staining Score		
	LCNEC	SCLC	P	LCNEC	SCLC	P
Cytokeratins						
CK1	1 (3)	0 (0)	.9999	0.1	0	.8877
CK4	9 (23)	2 (14)	.7062	2	0.5	.579
CK5/6	5 (13)	0 (0)	.3089	13	0	.4801
CK7	30 (77)	7 (50)	.9	113	49	.0301
CK8	26 (67)	8 (57)	.5238	51	39	.6211
CK10	0 (0)	0 (0)	.9999	0	0	.9999
CK13	4 (10)	2 (14)	.6489	0.5	1.8	.7699
CK14	1 (3)	1 (7)	.4623	0.2	0.4	.8087
CK15	0 (0)	0 (0)	.9999	0	0	.9999
CK17	6 (15)	0 (0)	.178	6.7	0	.3968
CK18	38 (97)	10 (71)	.0143	171	60	.0008
CK19	23 (59)	9 (64)	.7274	20	18	.9517
CK20	1 (3)	1 (7)	.4623	0.3	0.4	.9517
Cytoskeletal filaments and markers						
Desmin	0 (0)	0 (0)	.9999	0	0	.9999
S-100	8 (21)	6 (43)	.157	12	14	.3131
EMA	23 (59)	6 (43)	.2987	61	31	.2379
Vimentin	9 (23)	1 (7)	.2583	4	1	.3329
Drug-resistant gene products and related markers						
Pgp	0 (0)	1 (7)	.2642	0	1	.694
MRP-1	16 (41)	5 (36)	.7274	10	41	.9277
MRP-2	6 (15)	1 (7)	.6601	3	3.9	.6792
BCRP	24 (62)	9 (64)	.8557	39	23	.5056
Cox-1	0 (0)	0 (0)	.9999	0	0	.9999
Cox-2	0 (0)	0 (0)	.9999	0	0	.9999
Apoptosis-associated proteins						
bcl-2	30 (77)	13 (93)	.2583	118	107	.992
bcl-x	38 (97)	14 (100)	.9999	86	93	.364
bax	0 (0)	0 (0)	.9999	0	0	.9999
bcl-1	0 (0)	0 (0)	.9999	0	0	.9999
p53	30 (77)	8 (57)	.1819	170	120	.1609
Growth factors and hormone receptors						
EGFR	9 (23)	2 (14)	.7062	17	24	.4273
c-erbB-2	2 (5)	1 (7)	.9999	11	1	.9277
IGFR	25 (64)	6 (43)	.1664	32	12	.0845
c-kit	28 (72)	10 (71)	.9999	73	98	.6069
PgR	0 (0)	0 (0)	.9999	0	0	.9999
ER	0 (0)	0 (0)	.9999	0	0	.9999
Cellular adhesion molecules						
β-catenin						
Membranous	38 (97)	14 (100)	.9999	191	120	.0286
Nuclear	5 (13)	0 (0)	.3089	31	0	.4801
E-cadherin	30 (77)	6 (43)	.0419	77	9	.0073
NCAM	38 (97)	14 (100)	.9999	174	210	.1576
CD29	35 (90)	14 (100)	.5631	95	79	.9839
CD44	24 (62)	5 (36)	.0959	67	48	.2502
Cluster differential markers						
CD15	16 (41)	5 (36)	.7274	39	19	.709
CD30	0 (0)	0 (0)	.9999	2	0	.8877
Mucin-related proteins						
Muc-1	19 (49)	7 (50)	.9344	39	27	.8957
Muc-2	0 (0)	0 (0)	.9999	0	0	.9999
Muc-5AC	3 (8)	0 (0)	.5572	1.3	0	.6718
Muc-6	5 (13)	3 (21)	.4221	9	4	.7015
M-CCMC-1	0 (0)	0 (0)	.9999	0	0	.9999
Pneumocyte differential markers						
TTF-1	9 (23)	6 (43)	.1819	38	37	.4373
SPPB	5 (13)	2 (14)	.9999	21	1	.9839

BCRP, breast cancer resistance protein; EGFR, epidermal growth factor receptor; EMA, epithelial membrane antigen; ER, estrogen receptor; IGFR, insulin-like growth factor receptor; MRP, multidrug resistance protein; NCAM, neural cell adhesion molecule; Pgp, P-glycoprotein; PgR, progesterone receptor; SPPB, surfactant precursor protein B; TTF, thyroid transcription factor.

* Data are given as number (percentage).

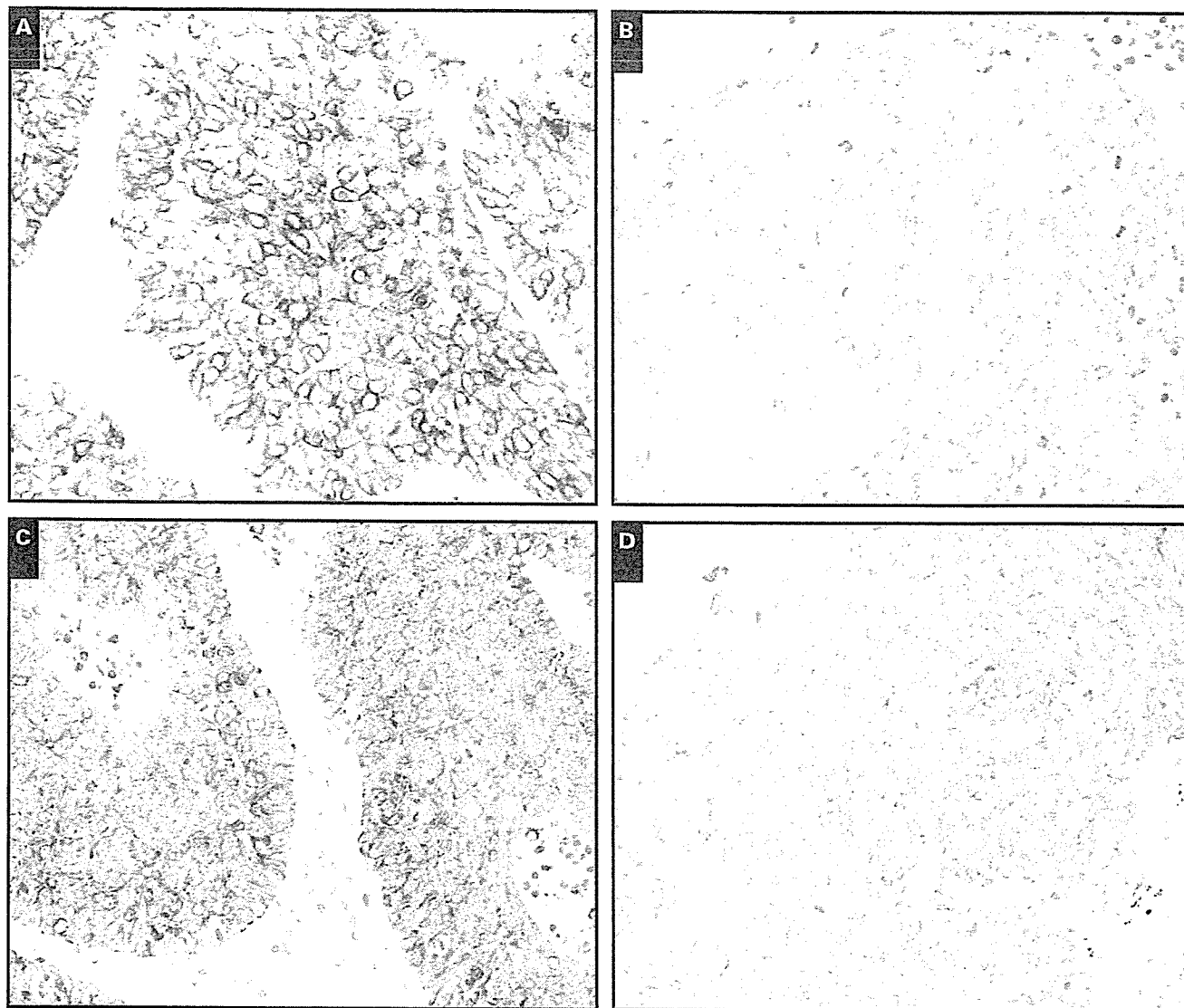

Image 2 Differences in immunostaining of cytokeratin (CK)7, CK18, E-cadherin, and β -catenin between large cell neuroendocrine carcinoma (LCNEC) and small cell lung carcinoma (SCLC). **A**, CK7 immunostaining in LCNEC showing a staining score of 270 (positive cells, 90%; staining intensity, 3+) ($\times 400$). **B**, CK7 immunostaining in SCLC showing a staining score of 10 (positive cells, 10%; staining intensity, 1+) ($\times 400$). **C**, CK18 immunostaining in LCNEC showing a staining score of 240 (positive cells, 80%; staining intensity, 3+) ($\times 400$). **D**, CK18 immunostaining in SCLC showing a staining score of 40 (positive cells, 40%; staining intensity, 1+) ($\times 400$).

To our knowledge, this is the first study to identify significant differences in cytokeratin expression between LCNEC and SCLC. In normal adult lung tissue, CK7 and CK18 have been identified primarily in type II alveolar pneumocytes and in bronchial and bronchiolar epithelium. The results of testing for CK7 immunoreactivity in SCLC and LCNEC in previous studies yielded a wide variety of results. Lyda and Weiss¹⁵ demonstrated immunoreactivity for CK7 in 2 (33%) of 6 cases of LCNEC and 2 (5%) of 38 cases of SCLC. By contrast, other studies of SCLC have reported CK7 expression in 4 (40%) of 10 cases,¹⁶ 4 (80%) of 5 cases,¹⁷ and 1 (9%) of 11 cases.¹⁸ Wetzels

et al¹⁹ reported CK18 immunoreactivity in SCLC in 5 (83%) of 6 cases, and another study reported positivity in 8 (80%) of 10 cases.¹⁶ However, CK18 expression had not been determined in LCNEC. The reasons for the discrepancies were unclear, but it should be kept in mind that the articles^{16,18,19} were published before LCNEC had been defined and that LCNEC had been lumped together within SCLC in these studies. Most of the cases of LCNEC in our study showed diffuse, strong expression of CK7 and CK18, as opposed to focal and weak expression in SCLC, and significantly increased expression of CK7 ($P = .0301$) and CK18 ($P = .0008$) was observed in LCNEC.

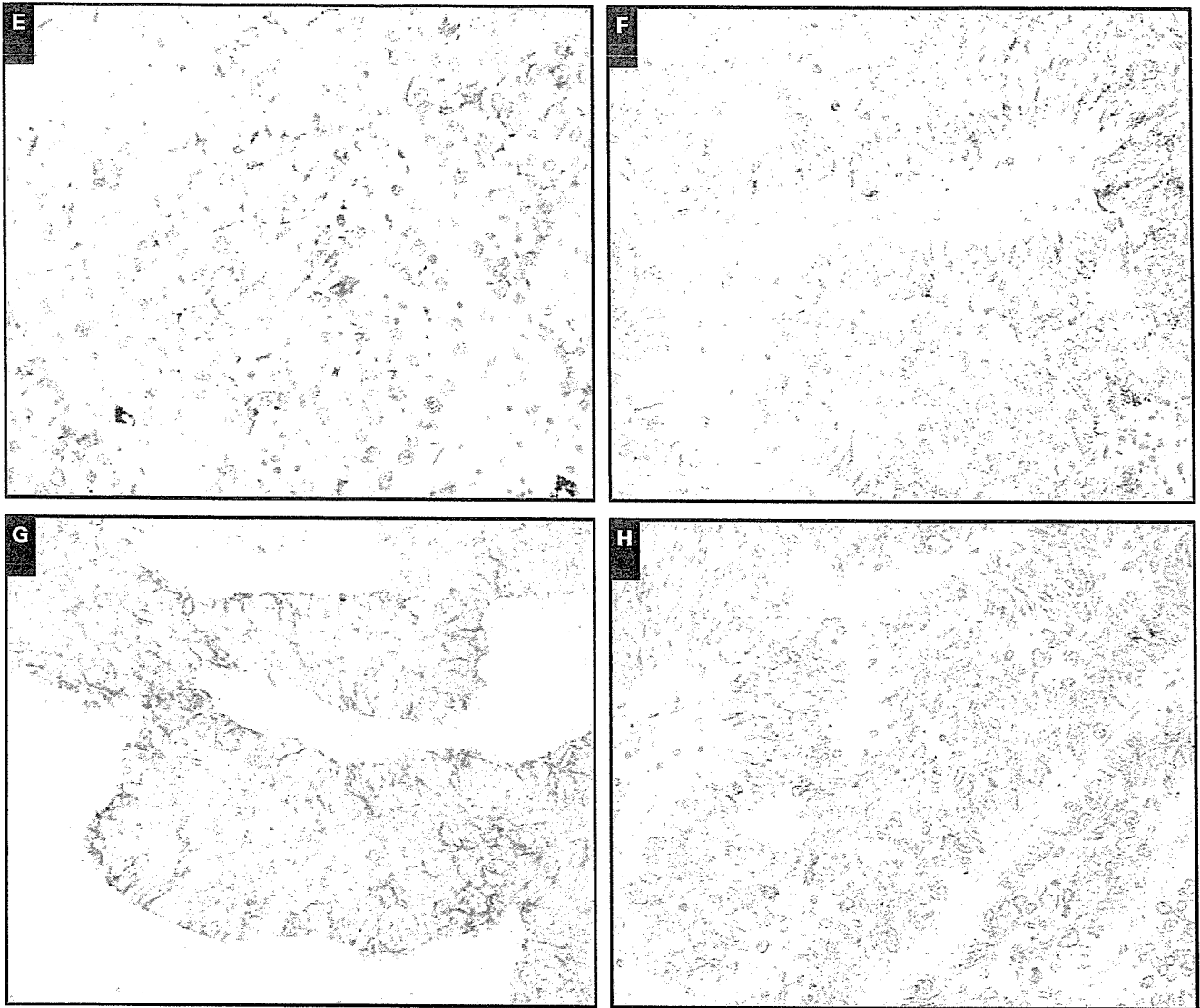

Image 2 (cont) **E**, E-cadherin immunostaining in LCNEC showing a staining score of 80 (positive cells, 80%; staining intensity, 1+) (×400). **F**, E-cadherin immunostaining in SCLC showing a staining score of 10 (positive cells, 10%; staining intensity, 1+) (×400). **G**, Membranous β -catenin immunostaining in LCNEC showing a staining score of 200 (positive cells, 100%; staining intensity, 2+) (×400). **H**, Membranous β -catenin immunostaining in SCLC showing a staining score of 60 (positive cells, 60%; staining intensity, 1+) (×400).

In normal adult lung tissue, E-cadherin and membranous β -catenin staining has been identified in bronchial and bronchiolar epithelium, but no nuclear β -catenin staining has been detected. In the study by Clavel et al,²⁰ E-cadherin-positive immunoreactivity was observed in 11 (73%) of 15 cases of LCNEC and membranous and nuclear β -catenin immunoreactivity was observed in 14 cases (93%) and 7 cases (47%), respectively, of LCNEC. Rodriguez-Salas et al²¹ examined β -catenin expression in 50 pretreatment biopsy specimens of SCLC and reported that 14 (28%) of 50 cases were positive. The results of our own study showed E-cadherin and β -catenin expression in 77% and 97%, respectively, of the LCNEC cases and in 43% and 100%, respectively, of the SCLC cases.

Table 3
Staining Score of SCLC Cases Combined With LCNEC Cases

Case No./ Component	Staining Score			
	Cytokeratin 7	Cytokeratin 18	E-Cadherin	β -Catenin
1				
LCNEC	200	220	50	130
SCLC	10	10	0	20
2				
LCNEC	190	240	40	230
SCLC	10	10	50	60
3				
LCNEC	10	300	100	250
SCLC	0	300	100	240

LCNEC, large cell neuroendocrine carcinoma; SCLC, small cell lung carcinoma.





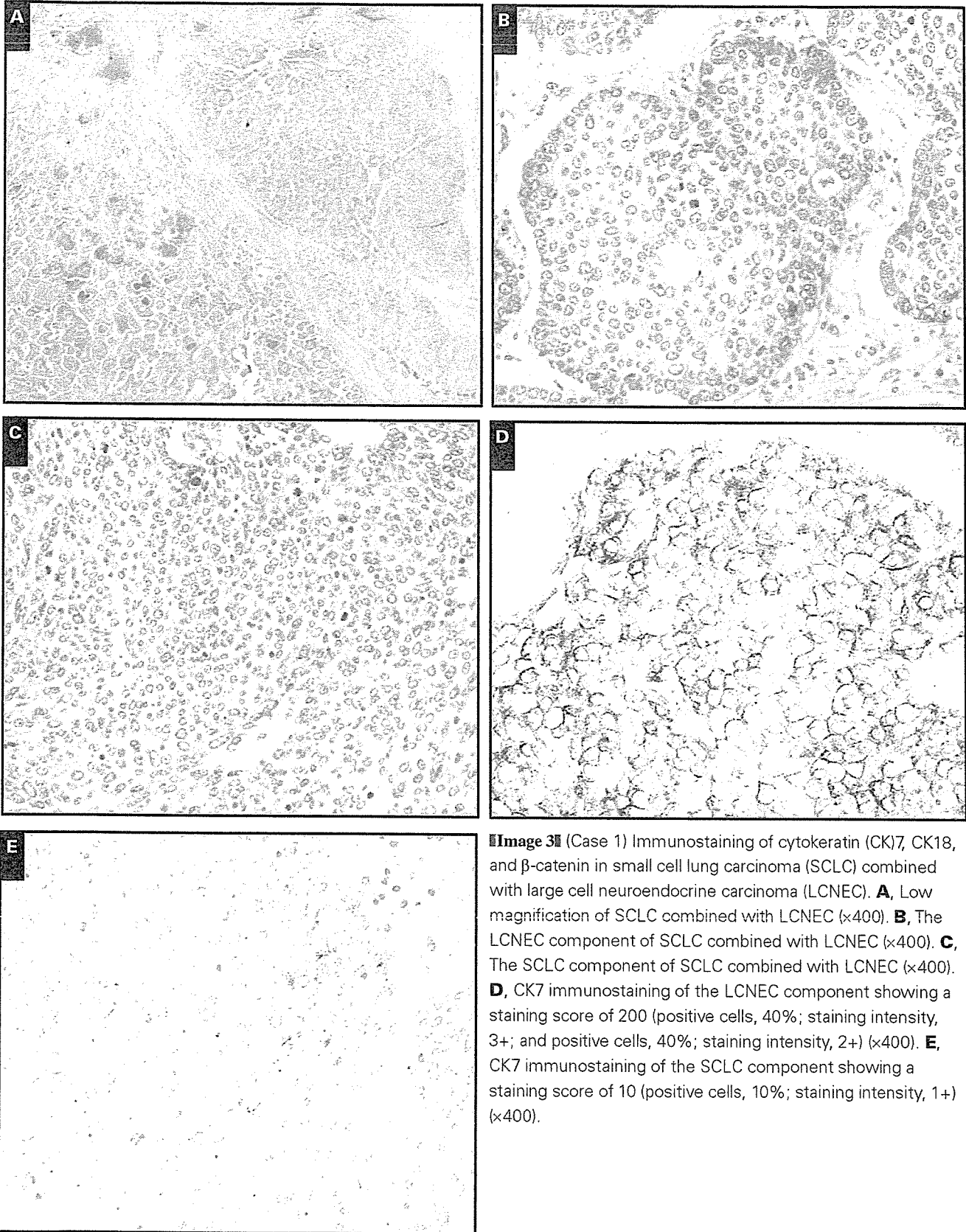

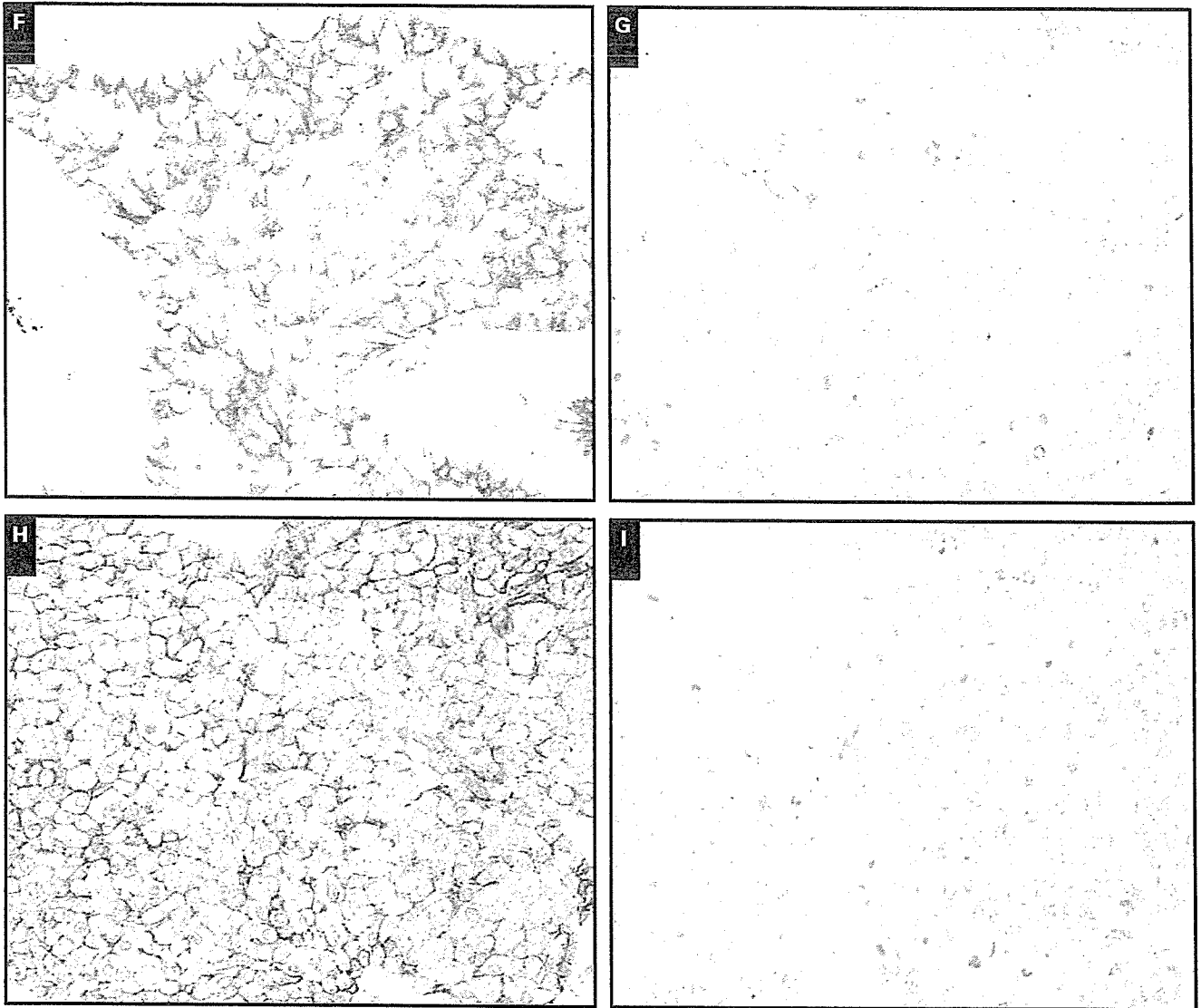

F, CK18 immunostaining of the LCNEC component showing a staining score of 220 (positive cells, 40%; staining intensity, 3+; and positive cells, 50%; staining intensity, 2+) ($\times 400$). **G**, CK18 immunostaining of the SCLC component showing a staining score of 10 (positive cells, 10%; staining intensity, 1+) ($\times 400$). **H** β -catenin immunostaining of the LCNEC component showing a staining score of 130 (positive cells, 10%; staining intensity, 3+; positive cells, 50%; staining intensity, 2+) ($\times 400$). **I**, β -catenin immunostaining of the SCLC component showing a staining score of 20 (positive cells, 20%; staining intensity, 1+) ($\times 400$).

However, the staining scores for E-cadherin and β -catenin in LCNEC and SCLC were very different, with both proteins being stained significantly in LCNEC. Moreover, nuclear β -catenin expression was 0% in SCLC, whereas 13% of the LCNEC cases were positive. Because E-cadherin and β -catenin have important roles in the pathogenesis of several human tumors, the E-cadherin cell adhesion system might have different roles in the pathogenesis of some cases of LCNEC.

Of the 3 cases of SCLC combined with LCNEC, 2 showed overexpression of CK7, CK18, and β -catenin in the LCNEC portion, indicating that the results obtained by TMA reliably predicted differences accentuated by morphologic

features in these combined tumors. However, no overexpression of these proteins was found in the third case. The reason is unclear; however, the biologic characteristics of LCNEC and SCLC might not have been different despite the morphologic differences in this case.

Sturm and associates⁹ reported positive immunostaining for TTF-1 in 85.5% of their SCLC cases and 49% of their LCNEC cases, and the percentage was significantly higher in SCLC. However, in our study, the positive rates and staining scores were lower in SCLC and LCNEC, and TTF-1 was not useful for distinguishing LCNEC from SCLC. Although the cause of the discrepancy is unclear, it has been suggested that

the method of selection of the cases, the methods of fixation, or the interpretation of the results might have had a role in these differences.

Improved diagnostic criteria and prospective clinicopathologic studies are needed to validate the impression that patients with LCNEC have a clinical course different from that of patients with SCLC.²² Our study clearly demonstrated that LCNEC and SCLC have a different biologic phenotype. We conclude that the 4 antibodies identified in our study might be useful for separating LCNEC from SCLC in biopsy specimens that have been crushed or are otherwise difficult to examine morphologically. Further studies are needed to define the expression of these molecules more precisely to enable pathologists to reliably distinguish between LCNEC and SCLC.

From the ¹Pathology Division, National Cancer Center Research Institute East, ²Thoracic Oncology Division, National Cancer Center Hospital East and, ³Department of Respiratory Oncology, National Cancer Center Hospital, Chiba, Japan; and ⁴First Department of Surgery, Tokyo Medical University, Tokyo, Japan.

Supported in part by Grant-in-Aid for Cancer Research (16-16) from the Ministry of Health, Labour, and Welfare of Japan; by a grant for scientific research expenses for Health Labour and Welfare Programs of Japan; by a grant for Third Term Comprehensive 10-Year Strategy for Cancer Control from the Foundation for the Promotion of Cancer Research; and by Special Coordination Funds for Promoting Science and Technology from the Ministry of Education, Culture, Sports, Science and Technology of the Japanese Government.

Address reprint requests to Dr Ochiai: Pathology Division, National Cancer Center Research Institute East, 6-5-1, Kashiwanoha, Kashiwa-shi, Chiba 277-8577, Japan.

Acknowledgment: We are grateful to Kaoru Hashizume for providing monoclonal antibodies from DakoCytomation.

References

- Travis WD, Colby TV, Corrin B, et al. *Histological Typing of Lung and Pleural Tumours*. 3rd ed. Heidelberg, Germany: Springer; 1999. *World Health Organization International Histological Classification of Tumours*.
- Travis WD, Linnoila RI, Tsokos MG, et al. Neuroendocrine tumors of the lung with proposed criteria for large-cell neuroendocrine carcinoma: an ultrastructural, immunohistochemical, and flow cytometric study of 35 cases. *Am J Surg Pathol*. 1991;15:529-553.
- Hage R, Seldenrijk K, de Bruin P, et al. Pulmonary large-cell neuroendocrine carcinoma (LCNEC). *Eur J Cardiothorac Surg*. 2003;23:457-460.
- Iyoda A, Hiroshima K, Toyozaki T, et al. Clinical characterization of pulmonary large cell neuroendocrine carcinoma and large cell carcinoma with neuroendocrine morphology. *Cancer*. 2001;91:1992-2000.
- Paci M, Cavazza A, Annessi V, et al. Large cell neuroendocrine carcinoma of the lung: a 10-year clinicopathologic retrospective study. *Ann Thorac Surg*. 2004;77:1163-1167.
- Takei H, Asamura H, Maeshima A, et al. Large cell neuroendocrine carcinoma of the lung: a clinicopathologic study of eighty-seven cases. *J Thorac Cardiovasc Surg*. 2002;124:285-292.
- Travis WD, Rush W, Flieder DB, et al. Survival analysis of 200 pulmonary neuroendocrine tumors with clarification of criteria for atypical carcinoid and its separation from typical carcinoid. *Am J Surg Pathol*. 1998;22:934-944.
- Demetri G, Elias A, Gershenson D, et al. NCCN Small-Cell Lung Cancer Practice Guidelines. The National Comprehensive Cancer Network. *Oncology (Huntingt)*. 1996;10:179-194.
- Sturm N, Rossi G, Lantuejoul S, et al. Expression of thyroid transcription factor-1 in the spectrum of neuroendocrine cell lung proliferations with special interest in carcinoids. *Hum Pathol*. 2002;33:175-182.
- Kononen J, Bubendorf L, Kallioniemi A, et al. Tissue microarrays for high-throughput molecular profiling of tumor specimens. *Nat Med*. 1998;4:844-847.
- Nocito A, Bubendorf L, Tinner EM, et al. Microarrays of bladder cancer tissue are highly representative of proliferation index and histological grade. *J Pathol*. 2001;194:349-357.
- Rubin MA, Dunn R, Strawderman M, et al. Tissue microarray sampling strategy for prostate cancer biomarker analysis. *Am J Surg Pathol*. 2002;26:312-319.
- Hsu SM, Raine L, Fanger H. Use of avidin-biotin-peroxidase complex (ABC) in immunoperoxidase techniques: a comparison between ABC and unlabeled antibody (PAP) procedures. *J Histochem Cytochem*. 1981;29:577-580.
- Shergill IS, Shergill NK, Araya M, et al. Tissue microarrays: a current medical research tool. *Curr Med Res Opin*. 2004;20:707-712.
- Lyda MH, Weiss LM. Immunoreactivity for epithelial and neuroendocrine antibodies are useful in the differential diagnosis of lung carcinomas. *Hum Pathol*. 2000;31:980-987.
- Broers JL, Ramaekers FC, Rot MK, et al. Cytokeratins in different types of human lung cancer as monitored by chain-specific monoclonal antibodies. *Cancer Res*. 1988;48:3221-3229.
- Chhieng DC, Cangiarella JF, Zakowski MF, et al. Use of thyroid transcription factor 1, PE-10, and cytokeratins 7 and 20 in discriminating between primary lung carcinomas and metastatic lesions in fine-needle aspiration biopsy specimens. *Cancer*. 2001;93:330-336.
- van de Molengraft FJ, van Niekerk CC, Jap PH, et al. OV-TL 12/30 (keratin 7 antibody) is a marker of glandular differentiation in lung cancer. *Histopathology*. 1993;22:35-38.
- Wetzels RH, Schaafsma HE, Leigh IM, et al. Laminin and type VII collagen distribution in different types of human lung carcinoma: correlation with expression of keratins 14, 16, 17 and 18. *Histopathology*. 1992;20:295-303.
- Clavel CE, Nollet F, Berx G, et al. Expression of the E-cadherin-catenin complex in lung neuroendocrine tumours. *J Pathol*. 2001;194:20-26.
- Rodriguez-Salas N, Palacios J, de Castro J, et al. Beta-catenin expression pattern in small cell lung cancer: correlation with clinical and evolutive features. *Histol Histopathol*. 2001;16:353-358.
- Marchevsky AM, Gal AA, Shah S, et al. Morphometry confirms the presence of considerable nuclear size overlap between "small cells" and "large cells" in high-grade pulmonary neuroendocrine neoplasms. *Am J Clin Pathol*. 2001;116:466-472.



Differences in clinicopathological and biological features between central-type and peripheral-type squamous cell carcinoma of the lung

Takamoto Saijo^{a,b,*}, Genichiro Ishii^a, Kanji Nagai^b, Kazuhito Funai^b, Junichi Nitadori^b, Koji Tsuta^a, Michiya Nara^{a,b}, Tomoyuki Hishida^{a,b}, Atsushi Ochiai^a

^a Pathology Division, National Cancer Center Research Institute East, Kashiwa, Chiba, Japan

^b Division of Thoracic Oncology, National Cancer Center Hospital East, Kashiwa, Chiba, Japan

Received 29 September 2005; received in revised form 13 December 2005; accepted 14 December 2005

KEYWORDS

Squamous cell carcinoma;
Peripheral;
Central;
Tissue microarray;
CK 7;
CK 19

Summary The central type and peripheral type squamous cell carcinoma (SCC) of the lung have different clinicopathological characteristics, but, little is known about their biological characteristics. We investigated differences between the properties and phenotypes of peripheral-type (P-type) and central-type (C-type) SCC by performing an immunohistochemical analysis of each type by tissue microarray analysis with a large panel of antibodies. To examine strictly, we selected 20 P-type SCCs that were pathological stage T1 and limited to more peripherally than the fifth bronchial bifurcation, and 21 C-type SCCs that were pathological stage T1 and limited to a lobar bronchus. The results of the clinicopathological study showed that the patients with P-type SCC were significantly older than the patients with C-type SCC and that squamous metaplasia was predominant in C-type SCC than in P-type SCC. The 36 antibodies revealed different expression patterns of cytokeratin 7 (CK 7) and cytokeratin 19 (CK 19) between C-type and P-type SCC. CK 7 expression was more predominant in P-type SCC than in C-type SCC, and CK 19 expression was more predominant in C-type SCC than in P-type SCC. These results suggest that C-type and P-type SCC have different clinicopathological and biological features.

© 2006 Elsevier Ireland Ltd. All rights reserved.

1. Introduction

Squamous cell carcinoma (SCC) accounts for almost 30% of all lung cancers [1,2] and can be classified into a central type (C-type) and a peripheral type (P-type) according to the location of the primary site. A previous report [1] revealed that C-type SCC accounts for two-thirds of all SCCs of the

* Corresponding author at: Division of Thoracic Oncology, National Cancer Center Hospital East, 6-5-1 Kashiwanoha, Kashiwa, Chiba 277-8577, Japan. Tel.: +81 471 33 1111; fax: +81 471 31 4724.

E-mail address: tsaijo@east.ncc.go.jp (T. Saijo).

lung, and that the P-type SCC accounts for one-third. C-type SCC has been thought to arise in dysplastic bronchial epithelium through a dysplasia-carcinoma sequence, and this concept of the carcinogenic process is well known as that of uterine cervical neoplasia [3]. However, the carcinogenic process of P-type SCC has never been thoroughly investigated. We recently described different clinicopathologic characteristics of C-type and P-type SCC of the lung. The patients with P-type SCC were significantly older, had lower pathological stage disease, had less lymphatic permeation, and had lymph node metastasis. Only a few previous papers [5,6] have reviewed the clinicopathological characteristics of C-type and/or P-type SCC of the lung. Sakurai et al. reported that small peripheral SCCs have a favorable prognosis. Tanaka et al. reported that P-type SCC of the lung has characteristics similar to adenocarcinoma and originates in glandular epithelium based on the presence of tumor cells that stain PAS-Alb-positive [7,8]. In view of these findings, the carcinogenic pathways of central SCC and peripheral SCC may differ, however, little is known about the biological characteristics of C-type and P-type SCC. In this study, we performed an immunohistochemical analysis of each type of SCC by the tissue microarray technique with a large panel of antibodies to investigate differences between the prop-

erties and phenotype of P-type and C-type SCC. Several studies have already proven the feasibility and advantages of the tissue microarray technique and its compatibility with immunohistochemistry on whole-mount sections [9–12]. To strictly identify the location of the sites of C-type and P-type tumors, we first selected SCC cases that were pathological stage T1 (tumor size ≤ 3 cm) and then classified them as the C-type or P-type according to the following definitions: C-type, limited to a lobar bronchus; P-type, limited to more peripherally than the fifth bronchial bifurcation. Below, we report the results of the first study in which tissue microarrays were used to investigate the phenotype of each type (P-type and C-type) of SCC of the lung.

2. Materials and methods

2.1. Case selection

We reviewed about 872 cases of SCC of the lung surgically resected at the National Cancer Center Hospital East between 1992 July and 2004 March. None of them received any preoperative treatment. The tumors were staged according to the International Union Against Cancer's

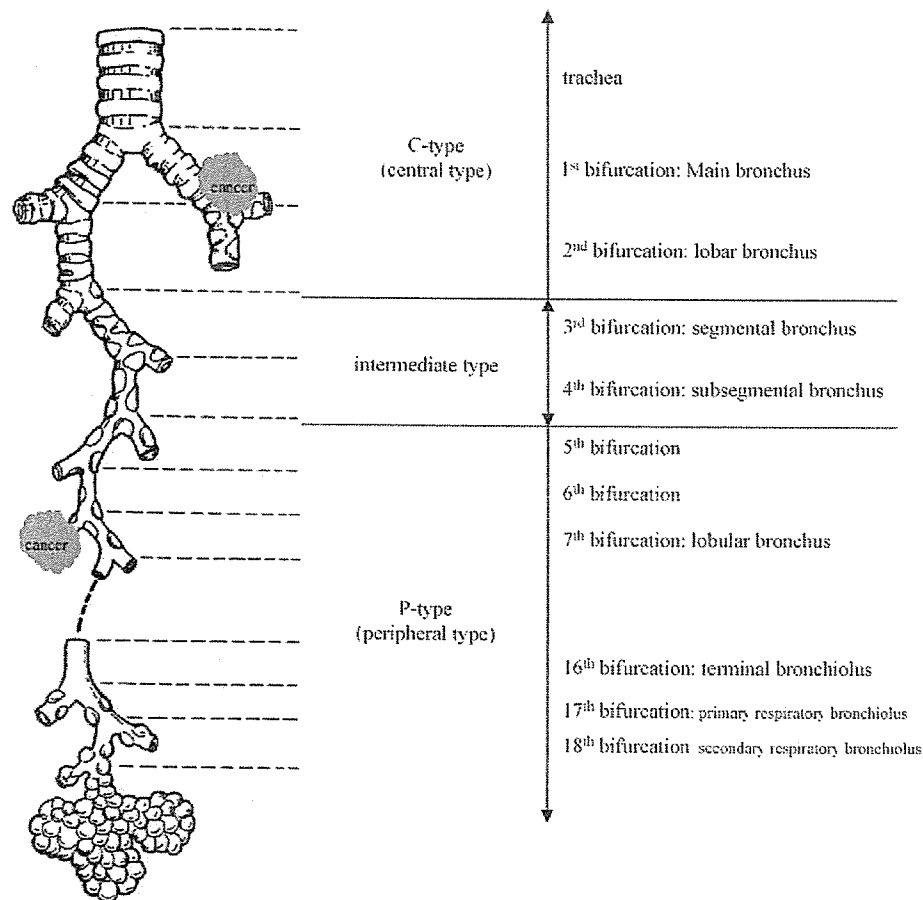

Fig. 1 Definition of squamous cell carcinoma according to location. C-type: limited to the trachea or bronchi; intermediate type: limited to segmental bronchi and subsegmental bronchi; P-type: limited to sites more peripheral than the fifth bronchial bifurcation.

tumor-node-metastasis (TNM) classification and histologically subtyped and graded according to the World Health Organization guidelines. We selected both C-type and P-type cases that were pathological stage T1 (size ≤ 3 cm). The evaluation of C-type and P-type was made strictly on the basis of the following criteria: C-type (21 cases), limited to a lobar bronchus; P-type limited to more peripherally than the fifth bronchial bifurcation (Fig. 1). Tumors located in segmental bronchi and subsegmental bronchi were tentatively classified as intermediate type (660 cases) as which were failed to analyze in the present study. We selected 20 cases of P-type SCC and 21 cases of C-type SCC.

2.2. Pathology studies

All samples were stained with van Gieson stain for elastic fibers and PAS-Alb stain for mucin. Vascular involvement and lymphatic permeation was evaluated as positive or negative. Positive for vascular involvement means that extratumoral blood vessel with tumor emboli, and negative for vascular involvement means that intratumoral blood vessel with tumor emboli or no tumor invasion to blood vessel, evaluation for lymphatic permeation is as well. For squamous metaplasia of the bronchus, slides that contained cancer nests were evaluated as positive or negative.

2.3. Microarray construction

The most representative and distinctive tumor areas for each type (P-type and C-type) to be sampled for the TMAs were carefully selected and marked on a hematoxylin-and-eosin-stained slide. The TMAs were assembled with a tissue-arraying instrument (Tissue microprocessor, Tokyo, Japan) consisting of thin-walled stainless steel biopsy needles and stylets used to empty and transfer the needle content. The cylindrical sample was retrieved from the selected region in the donor block and extruded directly into defined array coordinates. Taking tumor heterogeneity into account, we used a large-diameter stylet (2 mm), and the specimens were routinely sampled by taking two core samples of each tumor (different areas). A normal control tissue microarray was used as a positive control for each staining. The slides composed of esophagus, stomach, small intestine, large intestine, liver, pancreas, spleen, brain, heart, lung, skin, testis, kidney, prostate gland, breast, thyroid gland, and adrenal gland. One hundred and forty-four slides 4- μ m sections were cut and transferred to slides, deparaffinized with standard xylene, and hydrated through graded alcohols in water. One section from each tissue array block was stained with hematoxylin-and-eosin and covered with a coverslip (Fig. 2). The remaining sections were stored at room temperature for immunohistochemical staining.

2.4. Immunohistochemistry

The antibodies specified in Table 1 were applied to sectioned arrays. Before using them for the arrays, the antibodies were titrated against positive control slides, and the concentrations found to provide optimal sensitivity and specificity in the control tissue were used for the TMAs. Antigen

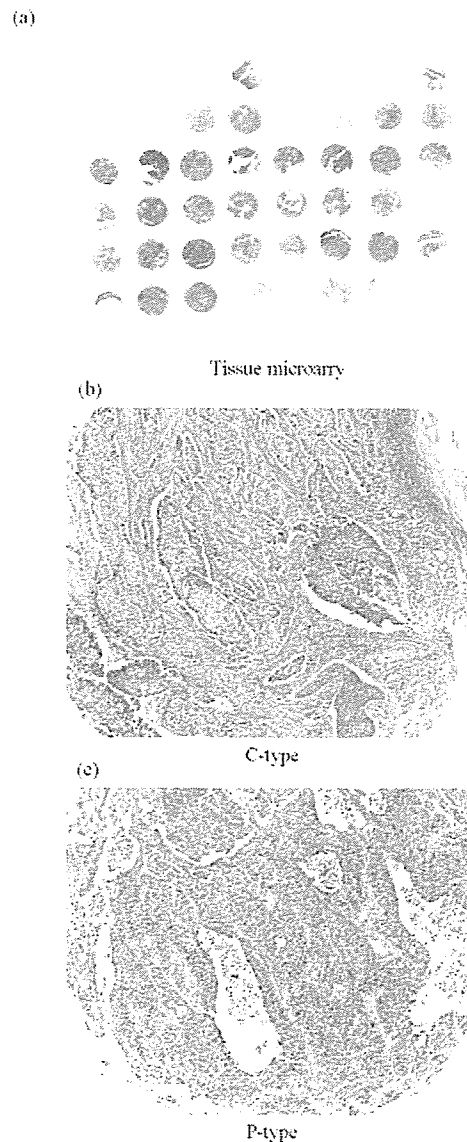

Fig. 2 Tissue microarray slide. (a) Image of a tissue microarray stained with hematoxylin and eosin. The occasional loss of core sections may have been due to failure of the section to adhere to the slide or misalignment of the core in the block. (b) Tissue microarray sections of central-type squamous cell carcinoma stained with hematoxylin and eosin. Bronchial cartilage is shown at the upper right. (c) Tissue microarray sections of peripheral-type squamous cell carcinoma stained with hematoxylin and eosin.

retrieval was performed in citric buffer solution (pH 6.0), except for the slides stained for TTF-1 and P63, which were immersed in the high pH buffer solution (Dako Cytomation). All slides, except the slides stained for CEA, were heated to 95°C by exposure to microwave irradiation for 20 min. Then, they were allowed to cool for 1 h at room temperature and washed in PBS. Endogenous peroxidase was blocked with 0.3% H₂O₂ in methanol for 15 min, and after incubation overnight with the primary antibodies listed in Table 1 at 4°C, except the slides stained for TTF-1, 2 days at 4°C, the

Table 1 List of antibodies

Classification	Antibodies	Clone	Pretreatment	Dilution	Source
Cytokeratins	CK1	34 β B4	Microwave	1:20	Novocastra
	CK4	6B14	Microwave	1:100	Novocastra
	CK5/6	D5/16B4	Microwave	1:50	DakoCytomation
	CK7	OV-TL12/30	Microwave	1:50	DakoCytomation
	CK8	35 β H11	Microwave	1:25	DakoCytomation
	CK10	DE-K10	Microwave	1:50	DakoCytomation
	CK13	KS-1A3	Microwave	1:100	Novocastra
	CK14	LL002	Microwave	1:20	Novocastra
	CK15	LHK15	Microwave	1:40	Novocastra
	CK17	E3	Microwave	1:20	DakoCytomation
	CK18	DC10	Microwave	1:25	DakoCytomation
	CK19	RCK108	Microwave	1:50	DakoCytomation
	CK20	Ks20.8	Microwave	1:25	DakoCytomation
Apoptosis-associated protein	Bcl-2	124	Microwave	1:40	DakoCytomation
	P53	DO-7	Microwave	1:50	DakoCytomation
Growth factors and hormone receptors	EGFR	EGFR. 113	Microwave	1:10	Novocastra
	C-erbB-2	CB11	Microwave	Prediluted	Ventana Medical Systems
	IGFR	24-31	Microwave	1:100	Chemicon
	C-kit	polyclonal	Microwave	1:50	DakoCytomation
Cell adhesion molecules	β -Catenin	14	Microwave	1:200	Becton Dickinson Biosciences
	E-cadherin	36	Microwave	1:100	Becton Dickinson Biosciences
	NCAM	NCC-Lu-243	Microwave	1:25	Nippon Kayaku
	CD44	DF1485	Microwave	1:40	Novocastra
	Mucin-related protein	Muc-1	Ma695	Microwave	1:100	Novocastra
	Muc-1 core	Ma552	Microwave	1:100	Novocastra
	Muc-2	Ccp58	Microwave	1:100	Novocastra
	Muc-5AC	CLH2	Microwave	1:50	Novocastra
	Muc-6	CLH5	Microwave	1:50	Novocastra
	M-CCMC-1	HIK1083	Microwave	1:10	Kanto Chemical Co. Inc.
Pneumocyte differential markers	TTF-1	8G7G3/1	Microwave	1:50	DakoCytomation
	SPA	PE-10	Microwave	1:1000	Teijin
	pro-SPC	4A4	Microwave	1:2000	Chemicon
	CEA	CEM010		1:200	Mochida
	CA125	OC125	Microwave	1:200	Japan Turner
	CA19-9	1116NS 19-9	Microwave	1:100	Japan Turner
	P63	7JUL	Microwave	1:50	Dako Cytomation
Proliferation-related protein	Ki-67	MIB-1	Microwave	1:50	Dako Cytomation

slides were incubated with a labeled polymer EnVision TM+, Peroxidase Mouse or Rabbit (Dako, Grostrup, Denmark) for 30 min. The chromogen used was 2% 3,3'-diaminobenzidine in 50 mM Tris-buffer (pH 7.6) containing 0.3% hydrogen. The slides were counterstained with hematoxylin.

2.5. Immunohistochemical scoring and criteria for positive staining

The tissue sections were semiquantitatively scored for membranous and cytoplasmic staining by light microscopy. Labeling scores were determined by multiplying the percentage of positive tumor cells per slide (0–100%) by

the predominant level of staining intensity (0=negative, 1=weak, 2=intermediate, 3=strong). These evaluation methods were used in the previous study using tissue microarray. The scores ranged from 0 to 300, the score for stained two samples were averaged and the result was recorded as score for that case. Specimens that did not stain at all or specimens in which less than 10% of the cells stained were classified as negative. Immunostaining was recorded as positive when more than 10% of the cancer cells exhibited intermediate or strong staining. All samples were evaluated and scored (by T.S. and G.I.) independently without any knowledge of the patients' history. Whenever they disagreed, the slides were reviewed and a consensus was reached.

Table 2 Clinical characteristics of C-type and P-type squamous cell carcinoma

Variables		C-type (21)	P-type (20)	P-value
Gender	Male	19	19	0.5782
	Female	2	1	
Age	Mean age	63	69	0.0073*
	Range	49–76	57–76	
Smoking	Non-smoker	0	0	—
	Smoker	21	20	
CEA	5>	13	10	0.4325
	5≤	7	9	
NSE	15>	19	17	—
	15≤	0	0	
SCC	1.5>	20	17	0.2694
	1.5≤	1	3	

* Considered to be significant ($P < 0.05$).

2.6. Statistical analysis

The Stat View statistical software package was used to perform the statistical analyses. The correlations between each type (P-type and C-type) and the clinicopathological variables and results of immunohistochemical staining were evaluated by the χ^2 -test or Fisher's exact test, as appropriate. P -values < 0.05 were considered significant.

3. Results

3.1. Clinical and pathological characteristics of C-type and P-type T1 SCC

Table 2 shows the clinical variables of the patients with each type. The patients with P-type SCC were significantly older

Table 3 Pathological characteristics of C-type and P-type squamous cell carcinoma

Variables		C-type (21)	P-type (20)	P-value ^a
Pathological N status	pN0	13	17	0.0953
	pN1	8	3	
Lymphatic permeation	Negative	10	11	0.6365
	Positive	11	9	
Vascular involvement	Negative	13	6	0.0406**
	Positive	8	14	
Pleural invasion	Negative	21	15	0.0145**
	Positive	0	5	
Dissemination	Negative	21	20	—
	Positive	0	0	
Pulmonary metastasis	Negative	21	19	0.2995
	Positive	0	1	
	Well	1	2	
Differentiation	Moderate	9	8	0.8098
	Poor	11	10	
Squamous metaplasia of bronchus	Negative	8	15	0.0173**
	Positive	13	5	
Pulmonary fibrosis	Negative	18	17	0.9484
	Positive	3	3	
Emphysema	Negative	18	16	0.6269
	Positive	3	4	

^a χ^2 -test or Fisher's exact test.

** Considered to be significant ($P < 0.05$).

than the patients with C-type SCC (mean age: 69 versus 63; $P=0.0073$). Other clinical variables, i.e., gender, smoking status, CEA value, NSE value, and SCC value, were not significantly different.

Table 3 shows the pathological variables of patients with each type. Vascular involvement and pleural invasion were significantly in P-type SCC than in C-type SCC ($P=0.0406$ and $P=0.0145$, respectively). Degree of differentiation did not differ significantly between the two types of SCC. Squamous metaplasia of the bronchus, on the other hand, was observed more frequently in C-type SCC than in P-type SCC ($P=0.0173$).

3.2. Positive rate of the C-type and P-type for each antibody

Of the 3034 cores collected, 359 (12%) were lost during immunohistochemical processing. Table 4 shows the positive

staining rates of the C-type SCCs and P-type SCCs for each of the 36 antibodies used in the study. CK 7 immunoreactivity was found in 4.7% of the C-type SCCs and 40.0% of the P-type SCCs, and the difference was significant ($P=0.0047$). A positive reaction for CK 19 was observed in 90.4% of the C-type SCCs, as opposed to 50.0% of the P-type tumors, and the difference was significant ($P=0.0128$). E-cadherin immunoreactivity was observed in 76.1% of the C-type tumors and 45.0% of the P-type tumors, and the difference was significant ($P=0.0407$). Expression of the other cytokeratins, the MUC family, and other types of antigens was insignificant. We also examined about CK 7 and CK 19 immunoreactive expression of metaplasia ($N=18$), which located near C-type (central side metaplasia; $N=10$, 3 was not evaluable) and P-type SCC (peripheral side metaplasia; $N=5$). CK 7 expression showed 7/10 and 4/5 for central and peripheral side meta-

Table 4 Positive rate

	C-type (%)	P-type (%)	P-value ^a
CK-1	4.7	15.0	0.2694
CK-4	9.5	20.0	0.3428
CK-5/6	90.4	85.0	0.9159
CK-7	4.7	40.0	0.0047**
CK-8	71.4	55.0	0.2750
CK-10	28.5	20.0	0.5834
CK-13	47.6	30.0	0.3659
CK-14	28.5	45.0	0.9387
CK-15	23.8	10.0	0.2401
CK-17	66.6	65.0	0.9058
CK-18	76.1	65.0	0.5826
CK-19	90.4	50.0	0.0128**
CK-20	0.0	0.0	—
Bcl-2	4.7	10.0	0.4582
P53	57.1	45.0	0.6555
EGFR	52.3	40.0	0.6211
C-erbB-2	4.7	5.0	0.9108
IGFR	85.7	60	0.0999
C-kit	0.0	5.0	0.2738
β -Catenin	90.4	70.0	0.2732
E-cadherin	76.1	45.0	0.0407**
NCAM	0.0	0.0	—
CD44	71.4	50.0	0.3029
MUC-1	47.6	70.0	0.0929
MUC-1 core	42.8	40.0	0.8527
MUC-2	4.7	0.0	0.3231
MUC-5AC	0.0	0.0	—
MUC-6	0.0	0.0	—
MUC-GGMC-1	0.0	0.0	—
TTF-1	0.0	5.0	0.2995
SPA	0.0	0.0	—
pro-SPC	0.0	0.0	—
CEA	23.8	45.0	0.0892
CA125	0.0	5.0	0.2870
CA19-9	0.0	0.0	—
P63	71.4	65.0	0.9562

^a χ^2 -test.

** Considered to be significant.

Table 5 Scores

	C-type	P-type	P-value ^a
CK-1	2.4 \pm 1.2	6.3 \pm 3.3	0.2748
CK-4	9.5 \pm 5.1	17.8 \pm 7.2	0.3543
CK-5/6	206.0 \pm 23.7	207.0 \pm 23.0	0.9895
CK-7	10.9 \pm 7.7	43.2 \pm 13.0	0.0354**
CK-8	100.0 \pm 12.8	92.0 \pm 15.5	0.6918
CK-10	17.0 \pm 7.3	6.1 \pm 2.9	0.1883
CK-13	56.7 \pm 13.1	56.4 \pm 21.6	0.9910
CK-14	60.5 \pm 19.1	70.0 \pm 21.3	0.7407
CK-15	30.0 \pm 11.6	11.8 \pm 4.7	0.1603
CK-17	63.3 \pm 16.6	99.5 \pm 18.5	0.1529
CK-18	105.7 \pm 16.7	109.2 \pm 17.9	0.8869
CK-19	154.3 \pm 18.0	87.6 \pm 16.9	0.0106**
CK-20	0.2 \pm 0.2	0.0 \pm 0.0	0.3354
Bcl-2	13.8 \pm 6.6	13.6 \pm 6.2	0.9828
P53	109.1 \pm 21.2	107.5 \pm 28.0	0.9645
EGFR	131.0 \pm 15.4	134.2 \pm 17.7	0.8913
C-erbB-2	6.9 \pm 4.0	11.9 \pm 10.8	0.6462
IGFR	166.4 \pm 15.0	115.0 \pm	0.0513
C-kit	1.2 \pm 0.7	5.6 \pm 5.0	0.3566
β -Catenin	142.0 \pm 13.2	108.0 \pm 10.4	0.0501
E-cadherin	205.5 \pm 15.2	185.3 \pm 17.2	0.383
NCAM	0.000 \pm 0.0	2.8 \pm 2.5	0.2661
CD44	104.5 \pm 11.6	109.4 \pm 10.5	0.7585
MUC-1	83.3 \pm 16.8	93.2 \pm 19.7	0.7048
MUC-1 core	44.8 \pm 10.7	69.3 \pm 16.3	0.2118
MUC-2	10.7 \pm 10.7	1.0 \pm 0.8	0.3831
MUC-5AC	0.0 \pm 0.0	1.0 \pm 1.0	0.3115
MUC-6	0.0 \pm 0.0	0.0 \pm 0.0	—
MUC-GGMC-1	0.0 \pm 0.0	0.0 \pm 0.0	—
TTF-1	0.0 \pm 0.0	9.0 \pm 9.0	0.3115
SPA	0.0 \pm 0.0	0.0 \pm 0.0	—
Pro-SPC	1.0 \pm 0.7	5.3 \pm 2.2	0.0653
CEA	22.4 \pm 8.6	46.8 \pm 16.7	0.1894
CA125	1.4 \pm 0.9	7.1 \pm 3.9	0.1434
CA19-9	2.9 \pm 0.9	1.3 \pm 0.6	0.1678
P63	132.6 \pm 14.2	143.3 \pm 19.2	0.6511
Ki-67	296 \pm 27/1000	296 \pm 25/1000	0.9974

^a χ^2 -test.

** Considered significant.

Fig. 3 Immunohistochemical staining of central-type and peripheral-type squamous cell carcinoma. (a) Low magnification (40 \times) of tissue microarray sections of central-type squamous cell carcinoma stained for CK 7. (b) Low magnification (40 \times) of tissue microarray sections of peripheral-type squamous cell carcinoma stained for CK 7. (c) High magnification (100 \times) of tissue microarray sections of central-type squamous cell carcinoma stained for CK 7 (labeling score, 0). (d) High magnification (100 \times) of tissue microarray sections of peripheral-type squamous cell carcinoma stained for CK 7 (labeling score, $1 \times 40 = 40$). (e) Low magnification (40 \times) of tissue microarray sections of central-type squamous cell carcinoma stained for CK 19. (f) Low magnification (40 \times) of tissue microarray sections of peripheral-type squamous cell carcinoma stained for CK 19. (g) Low magnification (100 \times) of tissue microarray sections of central-type squamous cell carcinoma stained for CK 19 (labeling score, $2 \times 80 = 160$). (h) Low magnification (100 \times) of tissue microarray sections of peripheral-type squamous cell carcinoma stained for CK 19 (labeling score, $1 \times 80 = 80$).

plasia, respectively. CK 19 expression showed 10/10 and 5/5 for central and peripheral side metaplasia, respectively.

3.3. Staining scores of the C-type tumors and P-type tumors with each antibody

Table 5 shows the staining scores of the C-type tumors and P-type tumors with each antibody. CK 7 expression of C-type was little staining in almost all cases (Fig. 3a and c), whereas that of P-type was partial and moderate to weak positive in cancer nests (Fig. 3b and d). The average score of CK 7 was 10.9 ± 7.7 in the C-type and 43.2 ± 13.0 in the P-type, and difference was significant ($P=0.0354$). Type II pneumocyte and bronchial glands were used as internal controls for CK 7 expression.

CK 19 immunoreactivity in the cancer nests in most C-type tumors was diffuse and strong (Fig. 3e and g), whereas staining in the P-type was partial and moderate-to-weakly positive (Fig. 3f and h). The average CK-19 score was 154.3 ± 18.0 in the C-type and 87.6 ± 16.9 in the P-type, and the difference was significant ($P=0.0106$). A marginal difference in IGF-R and β -catenin immunoreactivity was detected. The difference in the E-cadherin scores was not significant but there was a significant difference in the rate. Staining for other cytokeratins, MUC family members, and for other antibodies showed insignificant immunoreactivity.

4. Discussion

In the current study, first of all, we investigated for clinical and pathological characteristics. It is difficult to explain why the patients with P-type SCC were older than the patients with C-type SCC. However, it may be related to mechanisms of carcinogenesis in each type of tumor. Furthermore, P-type SCC had higher vascular involvement and higher pleural invasion and with less lymph node metastasis compared with C-type SCC. This difference between C-type SCC and P-type SCC may be caused that C-type SCC often generates from bronchial membrane to inside of bronchi, on the other hand, P-type SCC exists in peripheral side of lung parenchyma. Although, P-type SCC showed higher vascular involvement, no difference in prognosis for overall survival in each type of tumor was shown (data not shown). This may be due to strictly case selection. Furthermore, in previous study at our institution, Funai et al. [4] examined the clinicopathological characteristics of peripheral squamous cell carcinoma of the lung, and they reports that C-type SCC showed a tendency to have N1 lymph node by direct invasion of tumor cells without lymphatic permeation, so P-type SCC had less lymph node metastasis compared with C-type SCC.

We have also reported the results of a clinicopathological study that efficiently used high-throughput TMA to evaluate differences in biological behavior between C-type SCC and P-type SCC of the lung. The most prominent examples of this cluster are cytokeratin 7 (CK 7) and cytokeratin 19 (CK 19). The expression patterns of these proteins were found to be different in C-type SCC and P-type SCC.

Cytokeratin, which is one of the five different types of intermediate filament is characteristically expressed in epithelial cells [18]. Cytokeratins are one of the main fami-

lies of intermediate filaments, which make up the cytoskeleton. Cytokeratins are heterotypic tetramers of protofilaments composed of two polypeptides: one acidic type I subunit and one basic type II subunit [23]. Since each type of epithelium and its malignant counterpart express a specific cytokeratin pattern, the cytokeratin patterns of carcinomas are thought to be primarily determined by the cell type of origin and to be conserved throughout the multistage process of carcinogenesis.

CK 7 expression has been demonstrated in type II pneumocytes, peripheral bronchial epithelium, central bronchial epithelium, and bronchial glands in normal lung tissue [24]. Squamous metaplasia is also immunoreactive for CK 7 expression (data not shown). CK 7 expression was more predominant in P-type SCC than in C-type SCC. Broers et al. found that some SCCs are only focally immunoreactive for CK 7, because of tumor heterogeneity [25]. In a light microscopy study, McDowell et al. [16] observed that some SCCs differentiate into glandular epithelium. In our own study, P-type SCC was focally immunoreactive for CK 7, and a few PAS-Alb-positive cancer cells were scattered in P-type SCC, the same as in a previous review [17] suggesting that P-type SCC may have more characteristics of epithelial glandular cells than C-type SCC. Since CK 7 is well known to be strongly expresses in adenocarcinoma of the lung, P-type SCC may have some characteristics in common with adenocarcinoma [7,8].

CK 19 is a specific cytoskeletal structure of simple epithelium, including bronchial epithelium [18,19], and is strongly expressed by lung cancer tissue [25]. In our study, CK 19 stained positive in the type II pneumocytes, peripheral bronchial epithelium, central bronchial epithelium, and bronchial glands of normal lung tissue and in metaplastic epithelium. A previous study [13] reported abundant CK 19 expression in SCC of the lung. A novel tumor marker for measuring the CK 19 fragment, referred to as CYFRA 21-1, has recently been identified and proven accurate for diagnosing non-small cell lung cancer, particularly, SCC [20–22]. In SCC tissue, CK 19 expression was more predominant in C-type than in P-type SCC. Based on these findings and the fact that predominant squamous metaplasia was observed more frequently in C-type SCC, C-type SCC may arise from bronchial metaplastic epithelium, in agreement with previous reports [14,15,26,27]. The analysis of CK expression of squamous metaplasia has been sampled specifically, so there is a limitation in this analysis. CK19 expression was present in all of the layers of metaplastic epithelium on both the central side and the peripheral side, and CK 7 expression was almost always present in all layers of the metaplastic epithelium on both the central and the peripheral side. It is not explainable that C-type SCC is generated from bronchial metaplastic epithelium. We cannot explain why P-type SCC expressed CK 19 more weakly expression than C-type SCC, however the pathogenesis of P-type SCC have to be different from that of C-type SCC. The weaker CK 19 expression in P-type SCC may be due to different normal counterparts compared with that in C-type SCC. Alternatively, CK 19 expression might be downregulated by genetic and/or epigenetic alterations during tumor development in P-type SCC. The biological significance of this difference in expression pattern between these two types of SCC is not clear and merits further investigation.

In conclusion, we first demonstrated differences in cytokeratin expression pattern between C-type SCC and P-type SCC. CK 7 expression was more predominant in P-type SCC than in C-type SCC, whereas CK 19 expression was more predominant in C-type SCC than in P-type SCC. These results suggest that C-type and P-type SCC have different biological features.

Acknowledgement

The authors thank Yukinori Murata for providing technical assistance.

References

- [1] Colby TV, Koss MN, Travis WD. Tumors of the lower respiratory tract, fascicle 13. Washington, DC: Armed Forces Institute of Pathology; 1995.
- [2] Parkin DM, Pisani P, Ferlay J. Global cancer statistics. *CA Cancer J Clin* 1999;49:33–64.
- [3] Carter D. Squamous cell carcinoma of the lung: an update. *Semin Diagn Pathol* 1985;2:226–34.
- [4] Funai K, Yokose T, Ishii G, Ochiai A. Clinicopathologic characteristics of peripheral squamous cell carcinoma of the lung. *Am J Surg Pathol* 2003;27:978–84.
- [5] Sakurai H, Asamura H, Suzuki K, Tsuchiya R. Clinicopathologic features of peripheral squamous cell carcinoma of the lung. *Ann Thor Surg* 2004;78:222–7.
- [6] Mizushima Y, Yamashita R, Kusajima Y, Sugiyama S. Prognostic comparison between peripheral and central types of squamous cell carcinoma of the lung in patients undergoing surgical resection. *Oncol Report* 2000;7:319–22.
- [7] Tanaka I. Histological growth of lung squamous cell carcinoma, 34. Otyanomizu Medical Publication; 1986. pp. 177–187 (in Japanese).
- [8] Takemoto T. Immunohistochemical analysis on the phenotype of the lung squamous cell carcinoma tissue, 37. Publication of Hiroshima University School of Medicine; 1989. pp. 635–664.
- [9] Nielsen TO, Hsu FD, O'Connell JX, Gilks CB, Sorensen PHB, Linn S, et al. Tissue microarray validation of epidermal growth factor receptor and SALL2 in synovial sarcoma with comparison to tumors of similar histology. *Am J Pathol* 2003;163:1449–56.
- [10] Jourdan F, Sebbagh N, Comperat E, Mourra N, Flahault A, Olschwang S, et al. Tissue microarray technology: validation in colorectal carcinoma and analysis of p53, hMLH1, and hMSH2 immunohistochemical expression. *Virchows Arch* 2003;443:115–21.
- [11] Kristiansen G, Yu Y, Petersen S, Kaufmann O, Schlüns K, Dietel M, et al. Overexpression of c-erbB2 protein correlates with disease-stage and chromosomal gain at the c-erbB2 locus in non-small cell lung cancer. *Eur J Cancer* 2001;37:1089–95.
- [12] Hoos A, Urist MJ, Stojadinovic A, Mastorides S, Dudas ME, Leung DY, et al. Validation of tissue microarrays for immunohistochemical profiling of cancer specimens using the example of human fibroblastic tumors. *Am J Pathol* 2001;158:1245–51.
- [13] van Dorst EBL, van Muijen GNP, Litvinov SV, Fleuren GJ. The limited difference between keratin patterns of squamous cell carcinomas and adenocarcinomas is explicable by both cell lineage and state of differentiation of tumor cells. *J Clin Pathol* 1998;51:679–84.
- [14] Schaafsma HE, Ramaekers FCS, van Muijen GNP, Ooms ECM, Ruiters DJ. Distribution of cytokeratin polypeptides in epithelia of the adult human urinary tract. *Histochemistry* 1989;91:151–9.
- [15] Leube RE, Rustard TJ. Squamous metaplasia in human lung: molecular characteristics of epithelial stratification. *Virchow Arch* 1991;61:227–53.
- [16] McDowell EM, Barrett LA, Glavin F. The respiratory epithelium. I. Human bronchus. *J Natl Cancer Inst* 1978;61:539–49.
- [17] Mori S, Kodama T, Shimamoto Y. Cell differentiation in lung squamous cell carcinoma. *Haigan* 1986;26:117–23.
- [18] Moll R, Franke WW, Schiller DL, Geiger B. The catalog of human cytokeratins: patterns of expression in normal epithelia, tumors and cultured cells. *Cell* 1982;31:11–24.
- [19] Steinert PM, Bale SJ. Genetic skin diseases caused by mutations in keratin intermediate fragments. *Trends Genet* 1993;9:280–4.
- [20] Pujol JL, Grenier J, Daures JP, Daver A, Pujol H, Michel FB, et al. Serum fragment of cytokeratin subunit 19 measured by CYFRA 21-1 immunoradiometric assay as a marker of lung cancer. *Cancer Res* 1993;53:61–6.
- [21] Pujol JL, Grenier J, Parrat E, Lehmann M, Lafontaine T, Quantin X, et al. Cytokeratins as serum markers in lung cancer: a comparison of CYFRA 21-1 and TPS. *Am J Respir Crit Care Med* 1996;154:725–33.
- [22] Satoh H, Ishikawa H, Fujiwara M, Yamashita YT, Ohtsuka M, Ogata T, et al. Production of cytokeratin 19 fragment by human squamous lung cancer cell lines. *Am J Respir Cell Mol Biol* 1997;16:597–604.
- [23] Nagel R. Intermediate filaments: a review of the basic biology. *Am J Surg Pathol* 1988;12:4–16.
- [24] Moll R, Schiller DL, Franke WW. Identification of protein IT of the intestinal cytoskeleton as a novel type I cytokeratin with unusual properties and expression patterns. *J Cell Biol* 1990;111:567–80.
- [25] Broers JL, Ramaekers FC, Rot MK, Oostendorp T, Huysmans A, Muijen GN, et al. Cytokeratins in different types of human lung cancers as monitored by chain-specific monoclonal antibodies. *Cancer Res* 1988;48:3221–9.
- [26] Smedts F, Ramaekers FCS, Leube RE, Keijzer K, Kink M, Vooijs GP. Expression of keratins 1, 6, 15, 16 and 20 in normal endocervical epithelium, squamous metaplasia, cervical intraepithelial neoplasia and in cervical cancer. *Am J Pathol* 1993;142:403–12.
- [27] Smedts F, Ramaekers F, Robben H, Pruszczynski M, Muijen GN, Lane B, et al. Changing patterns of keratin expression during progression of cervical intraepithelial neoplasia. *Am J Pathol* 1990;136:657–68.

Present Status of Clinical Proteomic Analysis for the Early Detection and Determination of Therapeutic Strategy in Lung Cancer

Takashi Hirano, MD, PhD and Harubumi Kato, MD, PhD

Although human DNA sequences have already been successfully decoded, there is still much we do not understand about the pathogenesis of human diseases. Proteomic analysis is comprehensive analysis of proteins, and there is a high probability that recent advances in this field will enable its application to individualized therapy based on thorough understanding of the pathogenesis of human diseases. Two-dimensional polyacrylamide gel electrophoresis (2-DE) and mass spectrometry (MS) are indispensable tools for proteomic analysis, and these technologies enable discovery of tiny changes of protein expression associated with pathogenesis. In this review we introduce the present status of proteomic analysis for cancer-related proteins, and especially lung cancer-related proteins in the attempt to discover new biomarkers for early detection and determine novel target-molecules for treatment. We believe that proteomic analysis will provide crucial information for diagnosis and treatment. (Ann Thorac Cardiovasc Surg 2006; 12: 4–9)

Key words: proteome, two-dimensional polyacrylamide gel electrophoresis, mass spectrometry, lung cancer

Introduction

“Proteome” and “proteomics” are relatively new words, coined by Wilkins et al. in 1996.¹⁾ Proteomic analysis means comprehensive analysis of proteins, and proteomics is the science by which proteins are comprehensively investigated with regard to their roles as functional elements. The clarification of the human genome sequence is one of the most brilliant events in life science, and its results are accelerating comprehensive analysis of human gene products, “proteins”. If the relationship between gene and protein were a one-to-one correspondence, many researchers might not recognize the importance of proteomic analysis. As we know, a gene alone is only potential information that must be put into a functional form, even

From Department of Surgery, Tokyo Medical University, Tokyo, Japan

Received September 21, 2005; accepted for publication October 17, 2005.

Address reprint requests to Takashi Hirano, MD, PhD: Department of Surgery, Tokyo Medical University, 6-7-1 Nishishinjuku, Shinjuku-ku, Tokyo 160-0023, Japan.

though the pathogenesis of a malignant neoplasm is inherently associated with genetic disorders. The DNA is transcribed into RNA, then translated into protein. During this sequence, a number of alterations or modifications occurring at transcriptional, translational and post translational levels profoundly affect function. Put another way, several proteins with different functions may be derived from one gene through either alternative splicing at the RNA level or post-translational modifications at the protein level, for instance phosphorylation. It is well-known that phosphorylation is one of the most critical phenomena in cellular functions, and that it may be intimately associated with crucial events in the pathogenesis of some human diseases, for instance malignant neoplasm. Many researchers believe that proteomics will play a dominant role in life science in the post-genome age. Though recently “post genome” as a technical term is frequently used, it would be more precise to say that at present we are in the age of the post-genome sequence, and that we now stand at the entrance to the age of functional analysis at the molecular level. The main molecules carrying out physiological as well as pathological func-

tions are, of course, proteins. Therefore, it is necessary to investigate human proteins to understand the pathogenesis of human diseases.

Human genome analysis has shown that there are approximately 35,000 human genes, and it is assumed that more than 100,000 proteins must be expressed in the human body. In addition, it is important to understand the three-dimensional structures of protein molecule to understand their functions. Even though it is very complicated to analyze protein molecules, we cannot avoid investigating proteins for the complete elucidation of the pathogenesis of any human diseases. Therefore, new technology that combines simplicity, high through-put and automatic analysis is required. In this context, recent advanced proteomic technologies have brought the hope of discovering novel biomarkers that can be used to detect the early stage of disease, to predict the effectiveness of therapy and to monitor disease progression. The precise prediction of both therapeutic effects and adverse reactions must lead us to individualized therapy. In this review we discuss the present status of clinical proteomics for cancer-related proteins, and especially its application in the field of lung cancer is reviewed. We believe that understanding the present concepts of proteomic analysis in the field of oncology is extremely valuable for thoracic surgeons who will develop new therapeutic strategies for malignant neoplasms. The final purpose of clinical proteomics is to improve diagnostic procedures including the early detection and exact evaluation of the biological characteristics of diseases, and to understand the molecular pathogenesis of diseases to permit novel therapeutic strategies.

Commencement of Clinical Proteomics— Two-dimensional Polyacrylamide Gel Electrophoresis (2-DE) Based Strategies

Though the word “proteome” as a technical term is new, the concepts of comprehensive protein analysis have been established from 1975. At that time, O’Farrell established high resolutional two-dimensional polyacrylamide gel electrophoresis (2-DE) for comprehensive protein analysis.²⁾ In this method proteins are separated using isoelectric focusing (IEF) and sequential sodium dodecyl sulfate polyacrylamide gel electrophoresis (SDS PAGE). Approximately 1,000 proteins can be evaluated on 2-DE gel showing isoelectric point and molecular weight.

We started proteomic analysis using the 2-DE method on surgically resected materials of solid cancers in 1989.

We initially used frozen surgically resected materials, but high resolutional analysis for cancer-related proteins was not possible due to contamination with serum proteins and necrotic substances as well as normal cells such as mesenchymal cells and inflammatory cells. Until we developed a new sample preparation method using fresh surgically resected materials, it was impossible to investigate cancer-related proteins with high resolution.³⁾ After the establishment of this non-enzymatic sample preparation technique we investigated the histopathological magnification of each histological type of primary lung cancer using clinical materials of primary lung cancer. More than 80% of proteins detected on 2-DE gels were not specific for any histological types. However, 2-DE patterns shown by the expression of several proteins reflected the histopathological differentiation of the primary lung cancer. During this investigation we identified 13 proteins associated with histopathological features. Most well-differentiated cases show high expression rates of proteins associated with the same histopathological differentiation and very low expression rates of proteins associated with other histopathological differentiation. On the other hand, in poorly differentiated cases we recognized a relatively wide variation of expression rates in the proteins associated with histopathological differentiation. In addition, when we evaluated primary lung adenocarcinoma, cases with the typical 2-DE pattern for lung adenocarcinoma showed a favorable outcome, and on the other hand the other cases showing the atypical 2-DE patterns showed a relatively poor outcome. The classification based upon the expression of cancer-related proteins may reflect biological characteristics of the tumor as well as histological differentiation.⁴⁾

During the investigation of histopathological differentiation-related proteins, we detected one protein with high intensity only in primary lung adenocarcinoma, TA02. This protein molecule was not expressed in either metastatic lung adenocarcinoma from the other organs or the other types of primary lung cancer except a few cases of large cell lung cancer, and in normal human tissues this molecule was distributed only in type II pneumocyte and a part of the renal tubules.^{5,6)} At present, we understand that TA02 is homologous with napsin A, a new type of aspartic proteinase, which is involved in the maturation of the biologically active form of surfactant apoprotein B (SpB). It is suggested that Napsin A cleaves the N-terminal peptide of SpB, resulting in a 25 kDa intermediate.^{7,8)} We believe that our 2-DE investigation is the first report concerning proteomic analysis using clinical samples of

primary lung cancer.

Hanash and their colleagues at the University of Michigan Medical Center constructed a database that contained protein expression data on lung cancer based upon 2-DE findings. Also, they identified histopathology-related proteins. They described the possibility of developing novel classification schemes for lung cancer and the identification of novel markers for early detection using this kind of 2-DE protein database.⁹⁾ They also investigated 93 tissue samples of lung adenocarcinoma and 10 samples of normal lung tissues, and identified 9 protein molecules with significant overexpression in lung adenocarcinoma.¹⁰⁾ Furthermore, they detected 46 survival-associated proteins by 2-DE. Sequentially, 33 out of these 46 proteins were identified using MS, and among these candidate proteins, phosphoglycerate kinase 1 was validated as a survival-associated protein based upon another investigation of both tissues and serum derived from the patients with non-small cell lung.¹¹⁾

Proteome Platforms Not Involving 2-DE

Though 2-DE is really one of the most powerful tools for proteomic analysis, it does have several shortcomings. It is too intricate to permit automatic analysis, and its reproducibility is sometimes poor. Also, highly abundant proteins interfere with identification of less common proteins on 2-DE gel when either total-cell lysates or tissue lysates are applied to 2-DE analysis. When either cell lysates or tissues lysates are analyzed, approximately 10^6 orders in the dynamic range seem to be required. Furthermore, it is difficult to investigate extremely acidic or basic proteins and hydrophobic proteins, e.g. membrane proteins, which are strongly associated with cellular functions as a growth factor receptor. Therefore, new technology with high through-put and wide dynamic range as well as with high sensitivity have been eagerly awaited.

After bioinformatics made remarkable progress due to the completion of the human genome project, high through-put proteomic technology rapidly developed in the last 10 years. Finally, Fenn and Tanaka received the Nobel Prize for Chemistry in 2002, and proteomic analysis using mass spectrometry (MS) became the center of attention. They developed ionization technology, which is essential for MS. Tanaka developed matrix-assisted laser desorption/ionization (MALDI), and Fenn also developed electro-spray ionization (ESI), which are essential elements in MS instrumentation.

The US Food and Drug Administration (FDA) and

National Cancer Institute in the US set up a Clinical Proteomics Program in 2001. The next year they reported that a specific serum-proteomic pattern of ovarian cancer was identified compared with patients and healthy donors. They used a surface-enhanced laser desorption/ionization (SELDI) MS system, which is an affinity-based MS method using a protein chip modified with a specific chromatographic surface. The SELDI MS system is a modified MALDI MS system, and it is based upon the principle that the proteins from crude mixtures are selectively attached to specific biochemical surfaces. Some proteins as potential biomarkers candidates may show a higher binding affinity to certain surfaces than common serum proteins. Serum samples from healthy donors and disease-affected individuals are processed using this protein chip. After washing steps, matrix is added to the protein spots and each proteomic pattern is acquired. Samples can be classified into a normal group, a disease-affected patients' group and additional groups, through the application of bioinformatic algorithms. SELDI MS analysis does not absolutely rely on the actual identification of the proteins to diagnose a disease. Therefore, this system has been used to detect some biomarkers (proteomic patterns) in complex protein mixtures such as cell lysates, body fluids and serum (Fig. 1).

According to initial reports concerning ovarian cancer by Petricoin et al., the discriminatory proteomic pattern correctly identified all 50 ovarian cancer cases, including 18 stage I cases. Of the 66 cases of non-malignant diseases, 63 were recognized as not being cancer. The sensitivity was 100%, specificity 95%, and positive predictive value 94%.¹²⁾ Furthermore, they investigated early detection of prostate cancer, and suggested that pathologic states within the prostate might be reflected by changes in serum proteomic patterns in relation to serum prostate specific antigen (PSA). The proteomic pattern correctly predicted 36 out of 38 patients with prostate cancer, while 177 out of 228 patients were correctly classified as having benign conditions. For men with marginally elevated PSA levels, the specificity was 71%. They concluded that serum pattern diagnostics might be of value in deciding whether to perform a biopsy on a man with an elevated PSA level.¹³⁾ This new approach is based upon the protein patterns analysis using SELDI and may provide a more effective means to diagnose some kinds of malignant neoplasm, such as ovarian, prostate, breast, and lung cancer. Over the past three years, many investigators have reported that pattern recognition algorithms based upon SELDI MS data may be successfully used to distinguish