



FIGURE 79-5. A 44-year-old man with a severe arteriovenous malformation of the left upper cheek including the eye. *A*, Preoperative view. *B*, Soft tissue defects after extensive resection including the eye. *C*, Immediate coverage with a free latissimus dorsi flap, 4 months postoperatively. *D*, Final result, 2 years postoperatively, after eye socket and eyebrow reconstruction.

significant functional and aesthetic defects and severe morbidity (Fig. 79-6).¹³

A reconstruction algorithm should be regulated by the type of patient, the size of the defect, the anatomic location of the defect, and the structures involved. Wells and Luce¹³ proposed a classification of midfacial defects after resection of maxillary malignancies into five unique types according to the size of the skin defect, the extent of the loss of maxillary buttress, the size of the palatal defect, and the loss of orbital support. In the following sections, these types of midfacial defects are listed and categorized in accordance with the size and depth of the defect, location, and structures involved.

Type I Defect

A type I defect includes the cutaneous and superficial subcutaneous tissues. The underlying bony framework and deep structures are mostly intact. No penetrating defects to the aerodigestive cavities are noted. Surgery for burn scar, traumatic scar, and various nevi for which laser treatment is ineffective frequently results in a type I defect. When a skin defect cannot be closed directly, various standard reconstructive modalities for skin



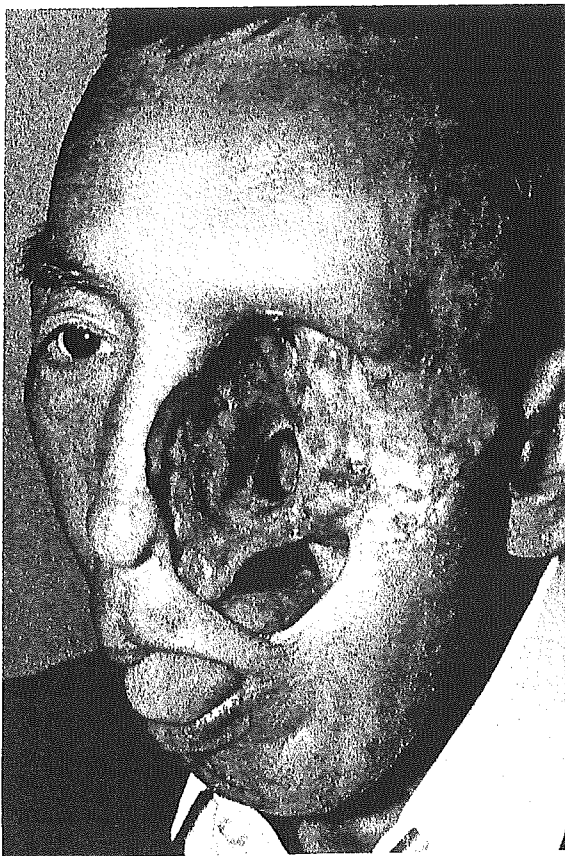

FIGURE 79-6. A full-thickness defect of the cheek after extensive resection of an advanced maxillary cancer and radiation treatment.

replacement are required. A simple skin graft or local flap reconstruction is the preferred choice.¹⁴ Tissue expansion can provide a sufficient local skin flap with good color and texture from the surrounding region to close a relatively large defect, although some authors have reported a high complication rate.¹⁵

Type II Defect

Deeper soft tissue defects, sometimes including the mimetic and masticatory muscles, require greater bulk to restore facial contour. These are classified as type II defects and are frequently caused by progressive hemifacial atrophy (Romberg disease), lipodystrophy, localized morphea, severe hemifacial microsomia, and ablative surgery for extended malignant tumors of the parotid gland. Facial skin and intraoral mucosa are intact or minimally involved.

A de-epithelialized free skin flap or omental free flap is the ideal reconstructive option for augmentation of missing soft tissues for type II defects (Fig. 79-7).^{16,17} A galea-temporoparietal fascia or temporal muscle flap can also augment a depressed orbital region and upper cheek with a simple technique when the defect is limited (Fig. 79-8).^{18,19} A conventional pedicle flap from a distant area would be a choice only when local tissues cannot be employed or no vessels are available for free vascularized tissue transfers. A free autogenous fat or dermal fat graft is indicated when a defect is relatively small and has a well-vascularized bed.

When loss of the mimetic muscles results in facial paralysis (which greatly distresses patients because of facial asymmetry as well as dysfunction), a neurovascularized free muscle or musculocutaneous flap can often provide a good result (Fig. 79-9).^{20,21}

Type III Defect

A full-thickness defect of the cheek predominantly results from resection of advanced malignant neoplasms. Simultaneous reconstruction of a through-and-through defect of both internal lining and external coverage requires a difficult and complex reconstructive procedure.²²⁻²⁴ Pedicled or free musculocutaneous flaps, such as the pectoralis major, trapezius, latissimus dorsi, or rectus abdominis flap, can form two or more separated skin paddles on the muscle pedicle. This can then be safely folded to provide flaps for simultaneous coverage of both the internal lining and external skin defect of the cheek (Fig. 79-10).²⁵⁻²⁹ In most situations, free musculocutaneous flaps are the most versatile choice because of their reliable vascularity. However, free fasciocutaneous flaps, such as the radial forearm flap, may also serve as a folded flap.^{30,31}

Reconstruction of a total or subtotal nasal defect is also a challenging procedure because the nose is located

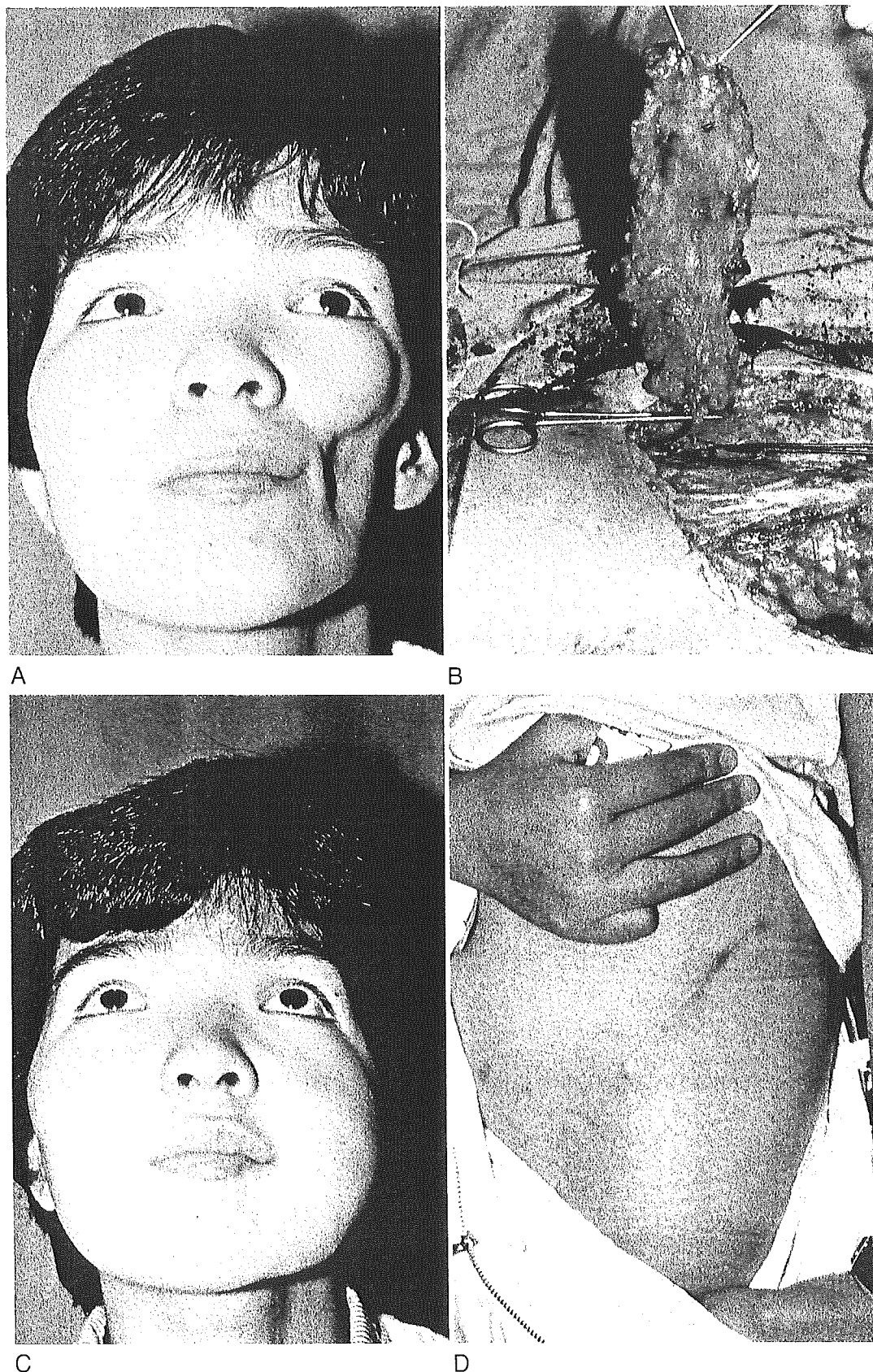

FIGURE 79-7. A 20-year-old woman with severe progressive hemifacial atrophy (Romberg disease). *A*, Preoperative view. *B*, Elevation of a de-epithelialized groin flap, which was transferred to augment the depressed cheek. *C*, Two years postoperatively. *D*, A scar directly closing the donor defect is well accepted by the young woman. (From Hirabayashi S, Harii K, et al: A review of free de-epithelialized skin flap transfer for patients with progressive hemifacial atrophy. *J Jpn Soc Plast Reconstr Surg* 1987;7:260.)

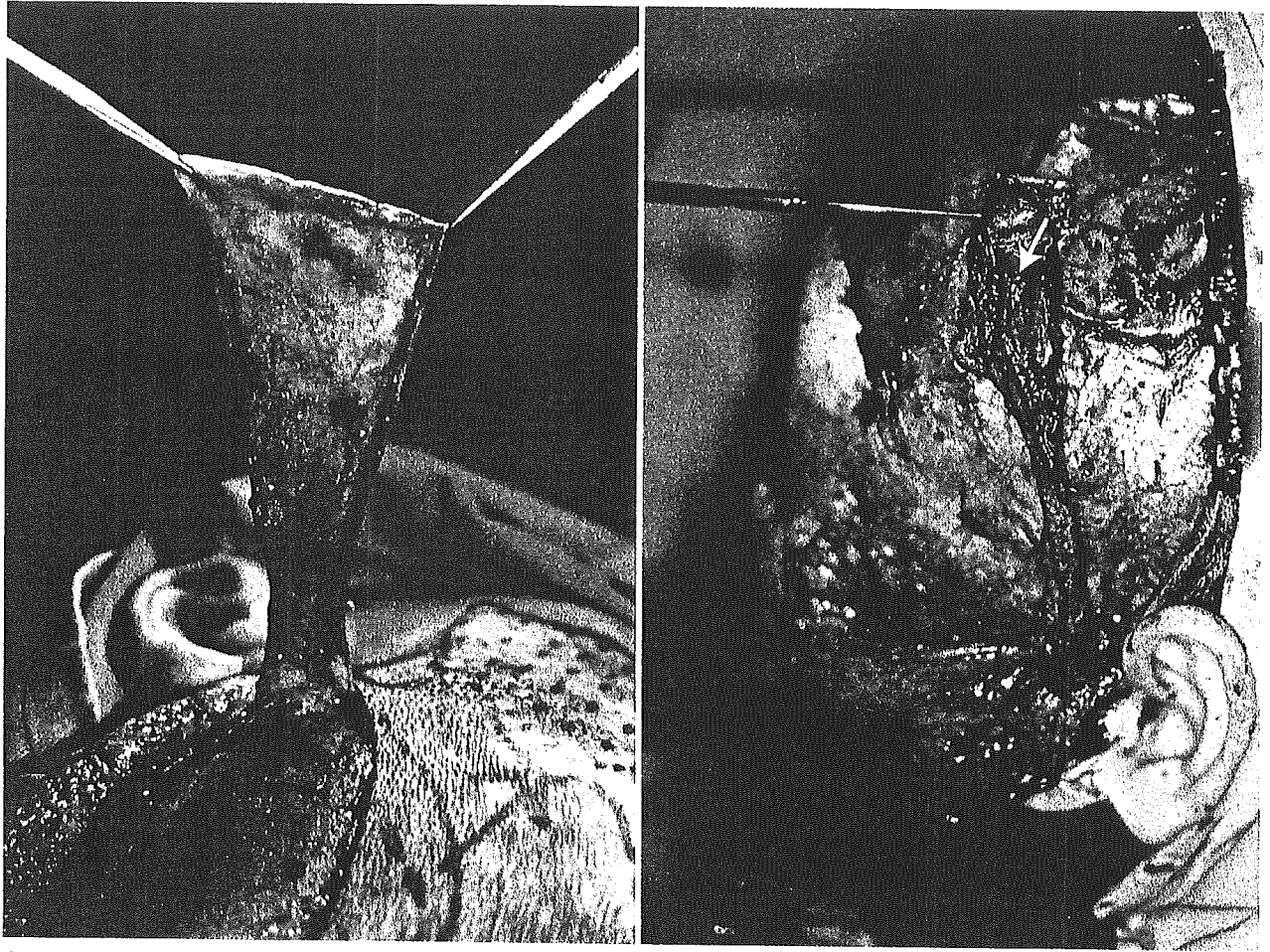

FIGURE 79-8. *A*, Elevated galea-temporoparietal flap. *B*, A vascularized calvarial bone segment (*arrow*) elevated with a temporoparietal flap.



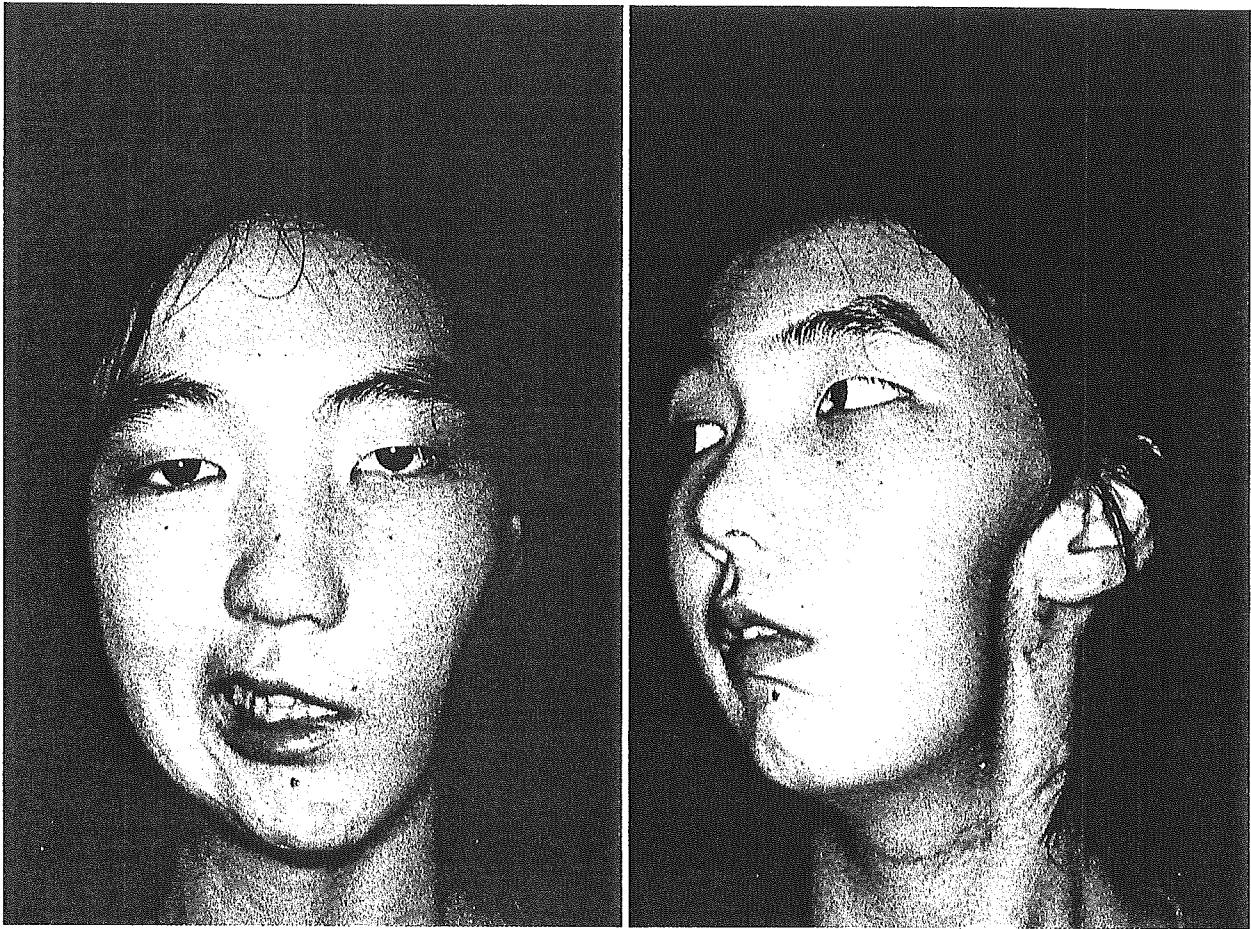

A

B

FIGURE 79-9. *A and B*, The patient with facial paralysis and cheek depression after extensive parotidectomy including the facial nerve is a good candidate for a neurovascular free muscle or musculocutaneous flap.

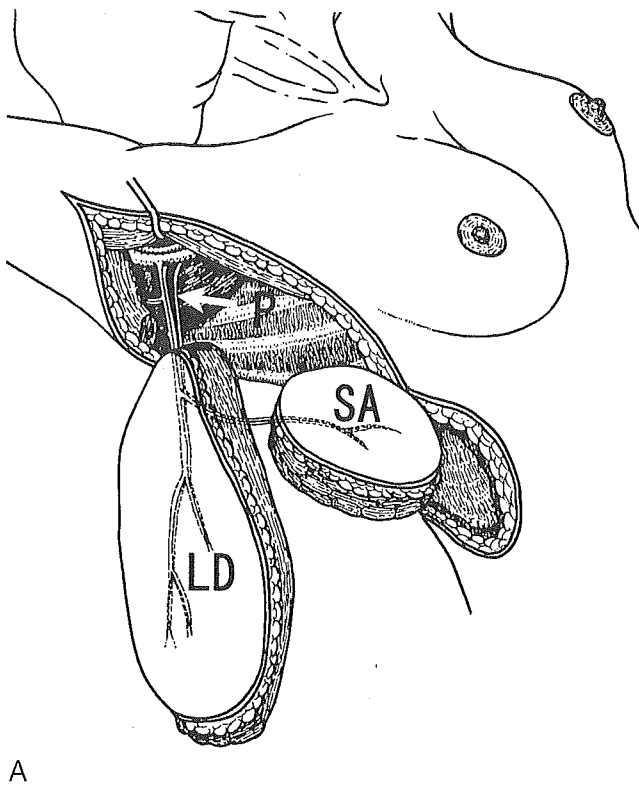

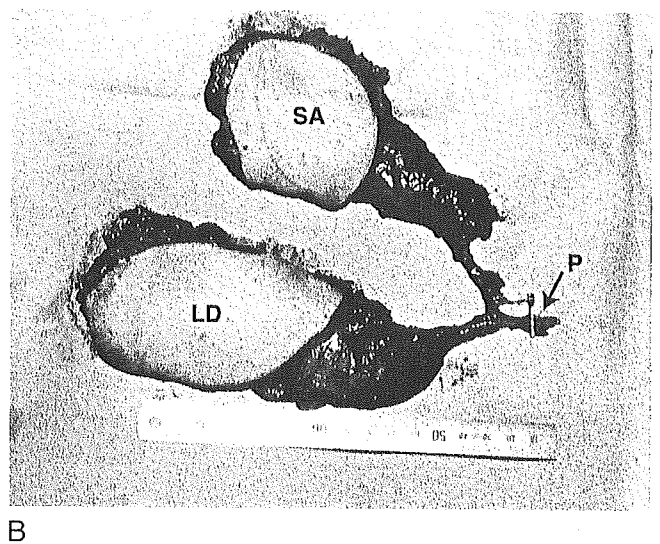

FIGURE 79-10. A double musculocutaneous flap with the latissimus dorsi and serratus anterior muscles, nourished by a common pedicle of the thoracodorsal-subscapular vessels, is available for closure of full-thickness cheek defects. *A*, Schema of flaps. *B*, Isolated flaps. LD, latissimus dorsi flap; SA, serratus anterior flap; P, thoracodorsal-subscapular vessel pedicle.

in the center of the face and therefore requires a good aesthetic result.³² A forehead flap is the best reconstructive option for the nose because of its good color and texture match and proper skin thickness. An expanded forehead flap can provide a sufficient amount of tissue for reconstruction of the total nose.^{33,34} A free flap may be an alternative if forehead skin is not available or the patient refuses the use of forehead skin because of its conspicuous donor scar (Fig. 79-11). The free flaps currently used, however, are either a poor color and texture match or of an unfit thickness. Development of a new flap or prefabricated flap would be required to achieve a better result.³⁵

Type IV Defect

Type IV defects include deformities to bony structures or bony frameworks (buttresses) of the maxilla and zygoma leading to significant aesthetic deformities of the cheek as well as serious functional morbidity of the eye and dentition. Trauma, severe congenital facial cleft, and tumor ablation may cause this type of defect. Although a large defect of the anterior maxillary wall may cause a depression deformity of the cheek from collapse of the subcutaneous soft tissues into the paranasal sinus, loss of the multiplanar buttresses causes severe deformities of the orbit, cheek, and alveolus.^{36,37} Type IV defects are further divided into two subtypes, IVA and IVB.

TYPE IVA DEFECT

Partial loss of the maxilla with loss of the palate and alveolar ridge is a type IVA defect. The nasomaxillary and zygomaticomaxillary buttresses and floor of the orbit including Lockwood ligament are intact. In maxillary cancer cases, this type of bone defect is usually associated with loss of the internal mucosal lining, which permits use of a free skin graft and allows the use of a denture prosthesis. The prosthesis also serves as a palatal obturator and assists in maintaining mid-facial projection.

TYPE IVB DEFECT

A type IVB defect indicates a more extensive loss of the maxillary bone including the nasomaxillary and zygomaticomaxillary buttresses, palate, and floor of the orbit. Total maxillectomy for maxillary cancer frequently leads to this type of defect. Devastating trauma, such as a gunshot wound, also causes an extensive defect of the maxilla; however, this type of defect occurs in far fewer patients than do those defects resulting from resection of maxillary cancer. Reconstruction of the bony constitution, especially the upper horizontal buttress and orbital floor, is required for maintenance of facial contour and prevention of dislocation of the globe (Fig. 79-12). When soft tissue lining is complete, an autogenous free bone graft or costal cartilage graft may safely replace the

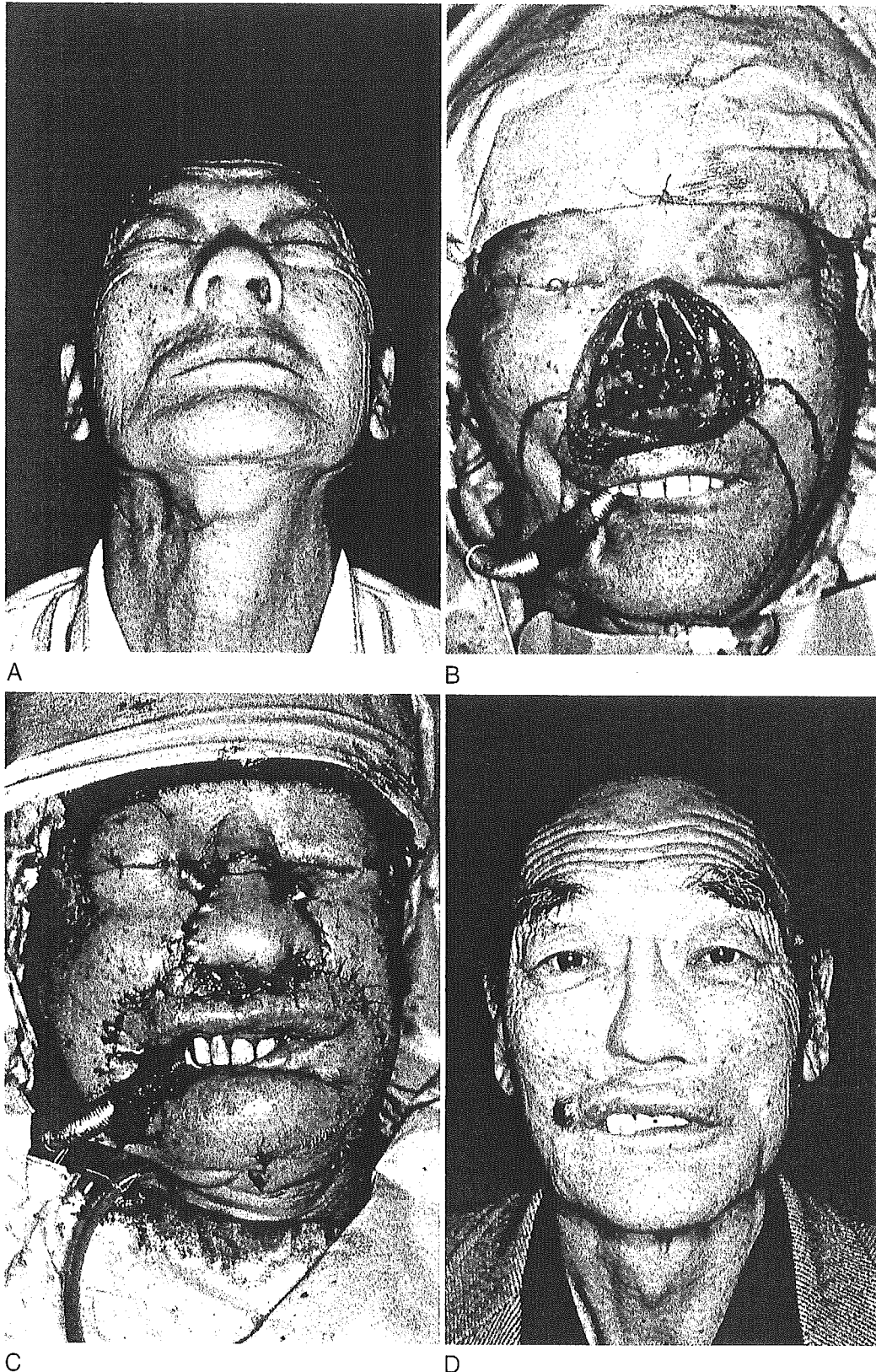

FIGURE 79-11. A 69-year-old man with a squamous cell carcinoma originating from the nostril floor. Despite an innocuous external appearance, the tumor was invasive to a wide area of the nose. *A*, Preoperative view. *B*, Extensive nasal defect after wide resection of the tumor required immediate reconstruction for nasal function and appearance. *C*, Because the defect was too extensive in this particular case, a free radial forearm flap was employed instead of a standard forehead flap. The lining was made by bilateral nasolabial flaps. An iliac bone strut was also used to support the nasal height. *D*, Good appearance obtained 6 months postoperatively. (From Takushima A, Asato H, Harii K: Reconstructive rhinoplasty for large nose defects. *Jpn J Plast Reconstr Surg* 2003;46:881.)

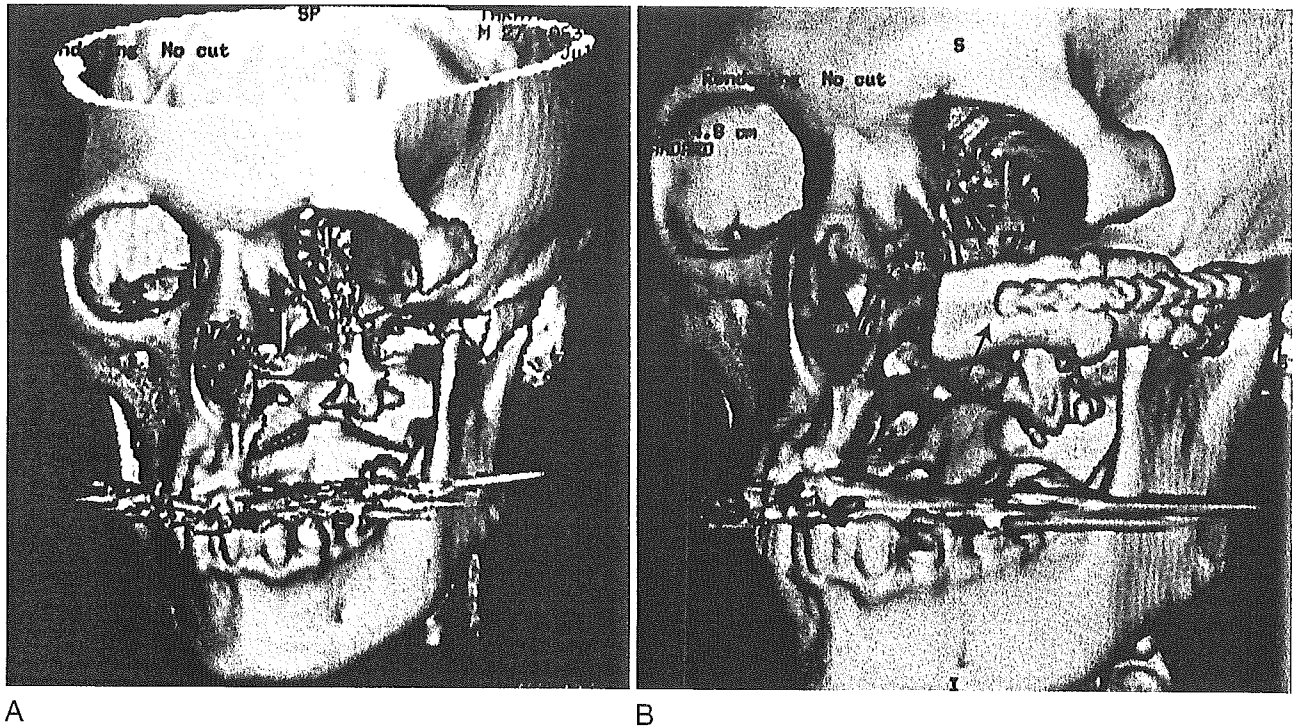

FIGURE 79-12. A, Three-dimensional computed tomographic image of an extensive loss of the upper part of the maxillary bone after resection of a sarcoma in a 27-year-old man. B, Three-dimensional computed tomographic image, 6 months postoperatively, after reconstruction of the upper horizontal buttress by a free scapular osteocutaneous flap to correct the downward dislocation of the eye. Arrow indicates a well-surviving scapular bone segment placed into the bone defect of the upper maxillary buttress.

buttresses.³⁸ A vascularized calvarial bone graft pedicled by the temporoparietal fascia is especially useful for reconstruction of infraorbital and zygomatic regions of the midface.³⁹⁻⁴¹ However, its size is limited, and difficulty in fabrication may be a problem. In contrast, a free vascularized bone graft or osteocutaneous flap offers a more reliable bone replacement option for extensive bone defects, although the surgical technique is more complex.^{42,43}

Reconstruction of the alveolar ridge is also important to affix dentures. Osseointegration has now been popularized in restorative dentistry to stabilize prostheses,^{44,45} but it frequently requires an adequate bony support or platform using vascularized bone grafts.^{46,47}

Type V Defect

A total maxillectomy with palatotomy for maxillary cancer or devastating injury to the midface may frequently result in massive defects, or a type V defect, combining the maxillary bony framework, mucosal lining, and cutaneous coverage. Reconstruction is challenging for these defects because the complex maxillary framework or buttresses should be replaced by a suitable support; extensive soft tissue replacement may also be required. In most instances, free flaps are the

best reconstructive option because they provide various types of composite tissues in addition to adequate vascularity in a single-stage operation (Fig. 79-13). Of the free flaps currently used, the free scapular osteocutaneous flap and fibular osteocutaneous flap are preferred. These flaps provide a well-vascularized bony support as well as skin flaps for covering skin or mucosal defects. Dual transfer of the osteocutaneous flap and radial forearm flap is also useful for reconstruction of complex defects including maxillary bone, mucosal lining, and skin.

FIGURE 79-13. A 57-year-old man with a large low-grade adenocarcinoma originating from the bilateral maxillary sinuses. A, Preoperative view. B, Extensive defects of the lower part of the bilateral maxillary bones including oral mucosa and cheek skin. C, For immediate closure of these extensive defects, double free flaps including the latissimus dorsi flap (LD) and serratus anterior flap with a rib segment of 10 cm (SA) were harvested and transferred with anastomoses between the facial vessels and thoracodorsal vessels (P). The rib segment was fixed to the bilateral zygomatic arches with miniplates and K-wire. D and E, Postoperative view and computed tomographic image (arrow indicates the grafted rib segment) 6 months later.



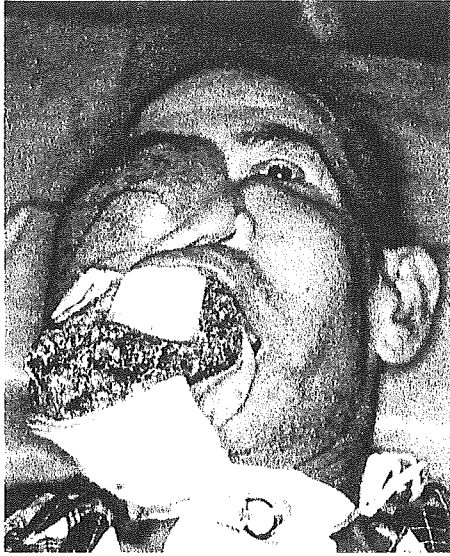

A



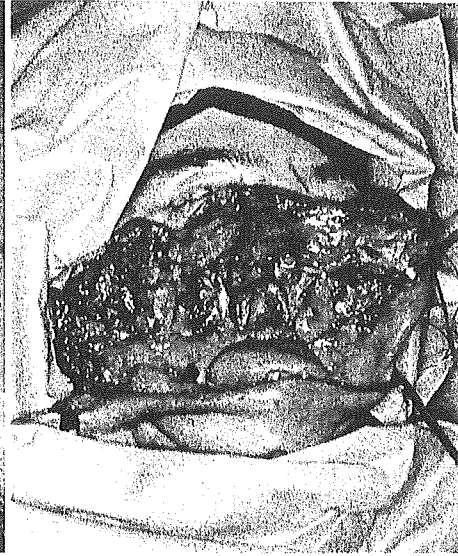

B



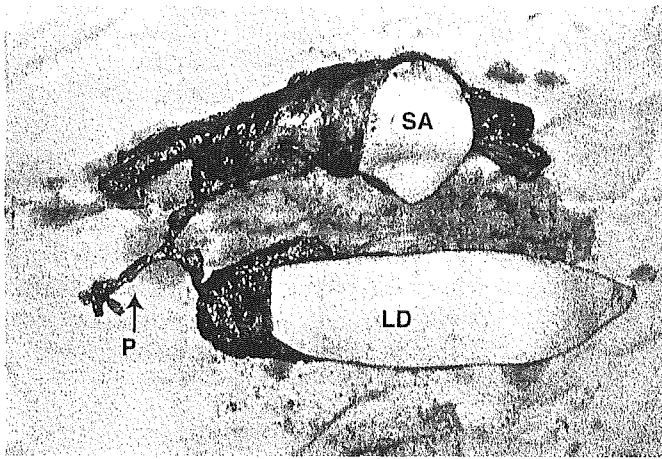

C



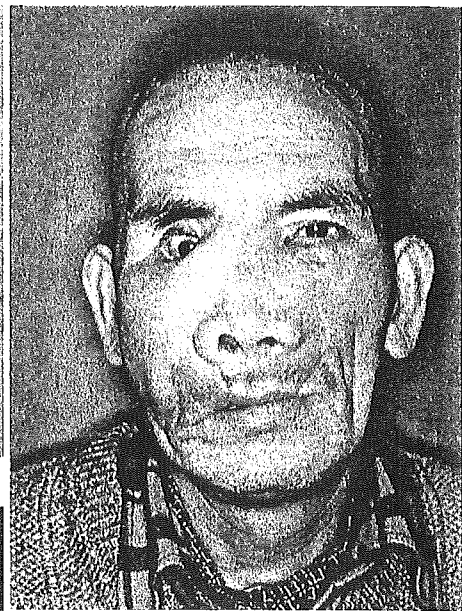

D



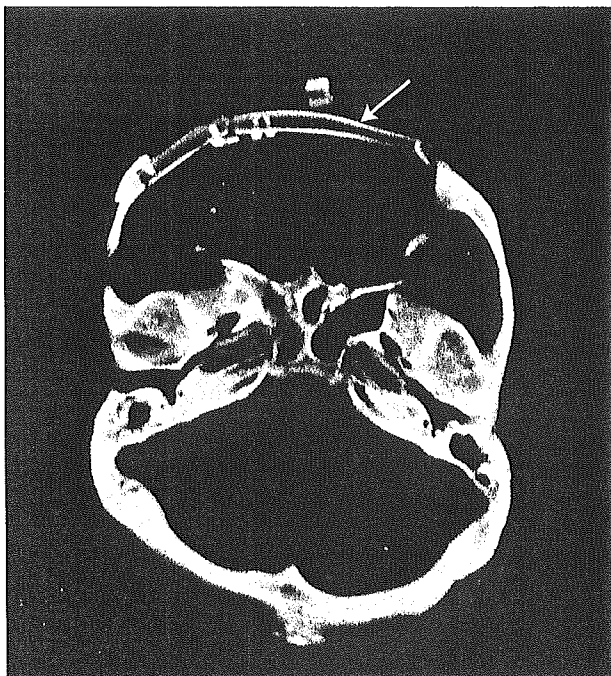

E

OPERATIVE MANAGEMENT

Skin and Soft Tissue Defects

SKIN GRAFT

A free skin graft is the most simple and traditional surgical treatment option when a defect is limited to the skin or superficial cutaneous layer (type I defect, such as postexcisional defect of scar tissue after a burn injury or trauma). The regional aesthetic units should be considered to obtain inconspicuous scar margins of skin grafts.⁶ Full-thickness skin grafts usually produce better cosmetic results than do split-thickness skin grafts. The skin graft, however, cannot usually provide skin of an analogous color or texture, and the aesthetic result is frequently poor (with the possible exception of resurfacing eyelids with a postauricular skin graft). Recruitment of free skin grafts in midface reconstruction is therefore limited from an aesthetic standpoint.

LOCAL FLAP AND SOFT TISSUE EXPANSION

A good functional and aesthetic result requires reconstruction to replace missing tissue with similar tissue. Local flaps, such as rhomboid flaps or subcutaneous flaps, can migrate skin with similar color and texture to the missing skin.⁴⁸ They produce a good aesthetic result for closure of relatively small but deeper defects. However, secondary scarring after the use of local flaps should always be considered. A flap developed in the forehead can safely provide skin of good-quality color and texture for reconstruction of the nose and midface, but resulting scars in the forehead may present a problem.²² An expanded forehead flap can provide a sufficient soft tissue flap with minimal donor site scars for reconstruction of a total defect of the nose (Fig. 79-14). A malar flap or cervicofacial fasciocutaneous flap^{49,50} is another option for closure of relatively large and full-thickness defects of the cheek. Soft tissue expansion can greatly extend the application of local flaps for large defects in the head and neck.^{15,51} An expanded cervicofacial flap can be especially useful for extending the flap to the high cephalad level of the cheek and the lower eyelid (Fig. 79-15).⁵² For larger defects, distant or free flaps may be required.

DISTANT FLAP

Before introduction of the musculocutaneous flap, the deltopectoral flap developed by Bakamjian⁵³ was the preferred procedure for head and neck reconstruction. Staged procedures and limited reach of the pedicle, however, make this reconstruction difficult and lengthy, and it has now been primarily replaced with musculocutaneous flaps such as the pectoralis major, latissimus dorsi, and trapezius.⁵⁴ Of these, the pectoralis major musculocutaneous flap developed by Ariyan⁵⁵

is one of the preferred musculocutaneous flaps for head and neck reconstruction. The pectoralis major musculocutaneous flap can be extended up to the cheek and infraorbital regions, although vascularity of a skin paddle developed from the distal portion of the pectoralis major muscle may sometimes be unstable. The donor site scar and resulting disfigurement, however, may be a problem for some patients.

The latissimus dorsi muscle has a long vascular pedicle, and its pedicled musculocutaneous flap can reach the zygomaticotemporal region.⁵⁶ Vascularity of a large skin island developed on the muscle is highly reliable when the flap includes one or more musculocutaneous perforators. Several skin paddles can be designed on the latissimus dorsi muscle and employed as a folded flap to close a full-thickness defect of the oral and pharyngeal regions. The main drawback of the latissimus dorsi musculocutaneous flap for head and neck reconstruction is the difficulty in positioning the patient for simultaneous resection and flap dissection. This frequently requires a change in the patient's position during surgery and lengthens the operation time.

Other pedicled musculocutaneous flaps, such as the trapezius and sternomastoid flaps, may also be employed for repair of cheek and midface defects. However, because of freedom of flap design and the ability to transfer various types of tissues, the microvascular free flap is generally more versatile than the pedicled flap in head and neck reconstruction.

MICROVASCULAR FREE FLAPS

Microvascular free flap transfer has enabled the development of many new fields of reconstructive surgery in the head and neck. Free skin flaps, such as the groin and deltopectoral flaps, were first employed for resurfacing cutaneous defects of the face and neck⁵⁷ or for augmentation of depressed areas of the face as a de-epithelialized flap.⁵⁸ A sufficient amount of soft tissue required in the recipient site can be transferred in a one-stage operation. Selection of adequate donor tissue matching the recipient defect provides the best reconstructive option.

Midface reconstruction, however, has been greatly advanced by clinical introduction of various reliable microvascular free flaps, such as free musculocutaneous and fasciocutaneous flaps, in the 1980s. Free musculocutaneous flaps, such as the latissimus dorsi and rectus abdominis flaps, provide a thick soft tissue flap suitable for repair of large or deep midfacial and cheek skin defects. These musculocutaneous flaps can be folded and used to reconstruct a full-thickness cheek defect (Figs. 79-16 and 79-17).^{25,28,29} When a skin defect is relatively small and thin, free fasciocutaneous flaps, such as the radial forearm flap, dorsalis pedis flap, or

Text continued on p. 877



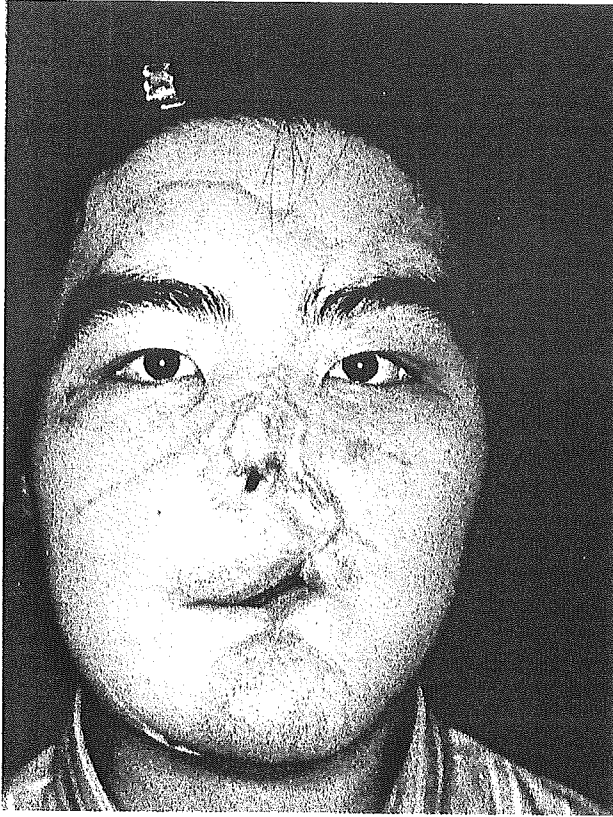

A



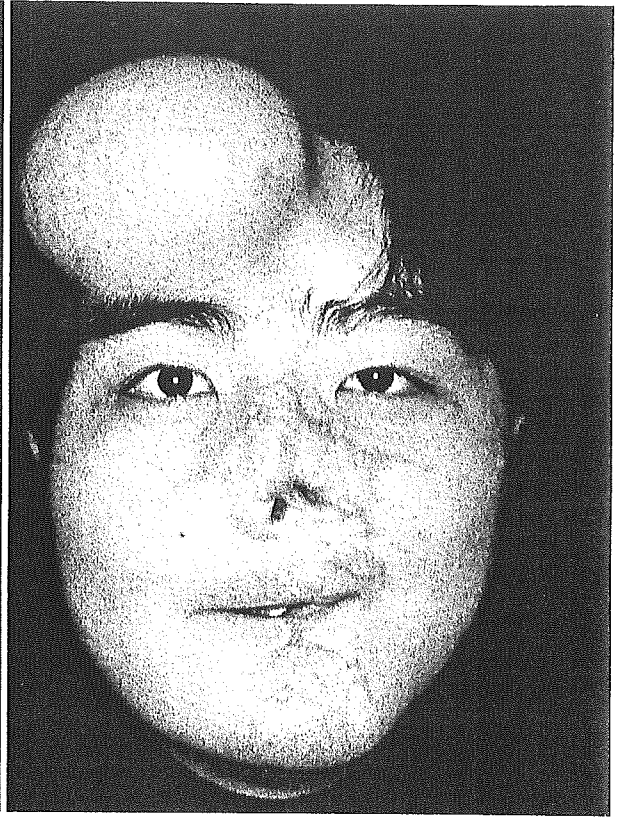

B



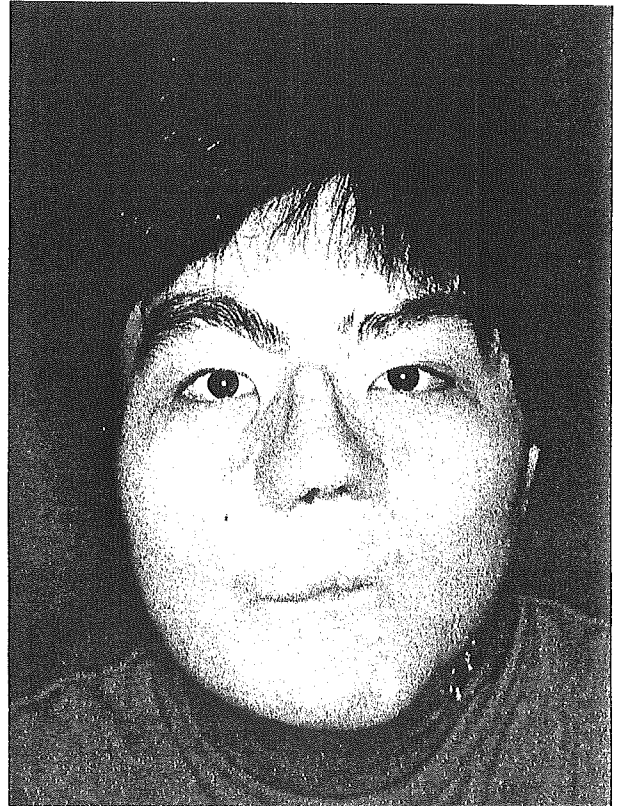

C

FIGURE 79-14. A 27-year-old man with total loss of his nose due to a severe industrial accident. *A*, Preoperative view. *B*, Expanded forehead flap used for nasal reconstruction. *C*, The reconstructed nose shows good appearance with good color and texture matching to the face 1½ years later. The donor site scar is also acceptable.

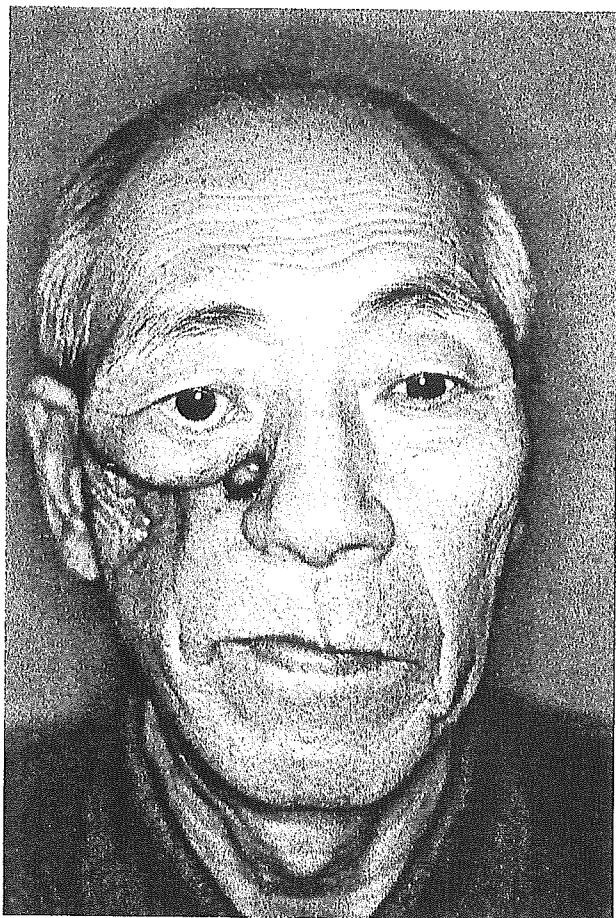

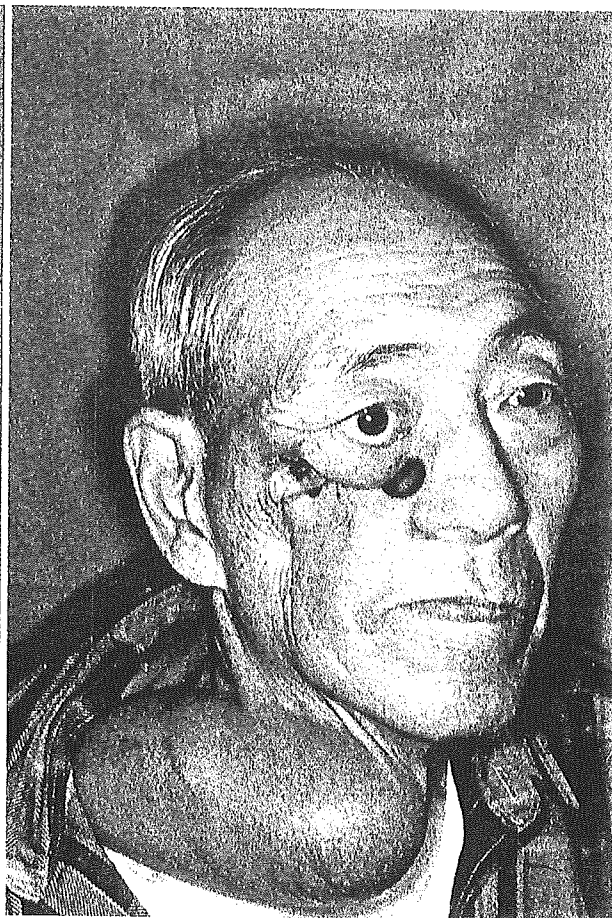

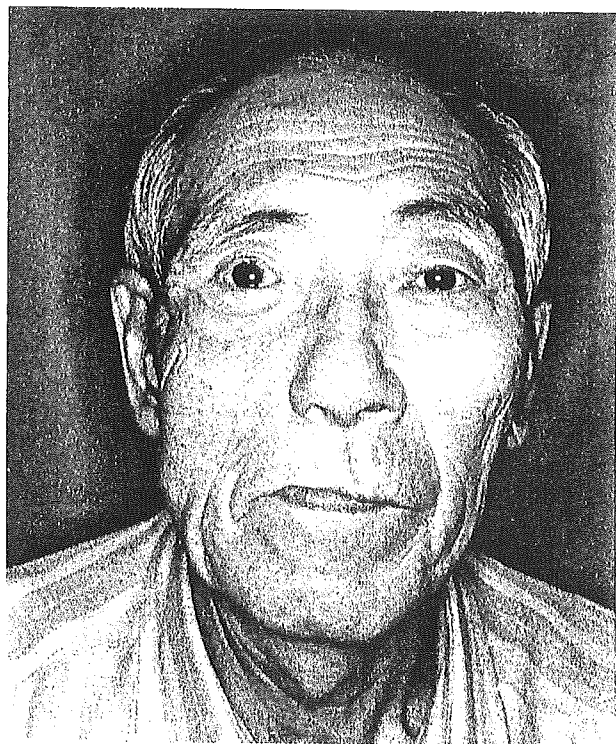

FIGURE 79-15. A 72-year-old man had a wide fistula and downward dislocation of the left eye 3 years after treatment of a maxillary cancer. *A*, Preoperative view. *B*, Neck skin fully expanded with a 410-mL expander inserted into the lower neck region in the first-stage operation. *C*, Four months after the first-stage operation, a subscapular osteo-cutaneous flap was transferred to reconstruct the upper horizontal buttress of the maxillary bone and defect of the mucosal lining. Simultaneously, a cervicofacial flap with the expanded neck skin was used to resurface the cheek skin defect. Good aesthetic appearance was obtained 1 year postoperatively. (From Mochizuki Y, Ueda K, et al: Micro-surgical treatment assisted by a tissue expansion procedure for repairing a postoperative deformity due to maxillary cancer. *J Jpn Soc Reconstr Microsurg* 2001;14:24-31. Courtesy of Professor Kazuki Ueda.)

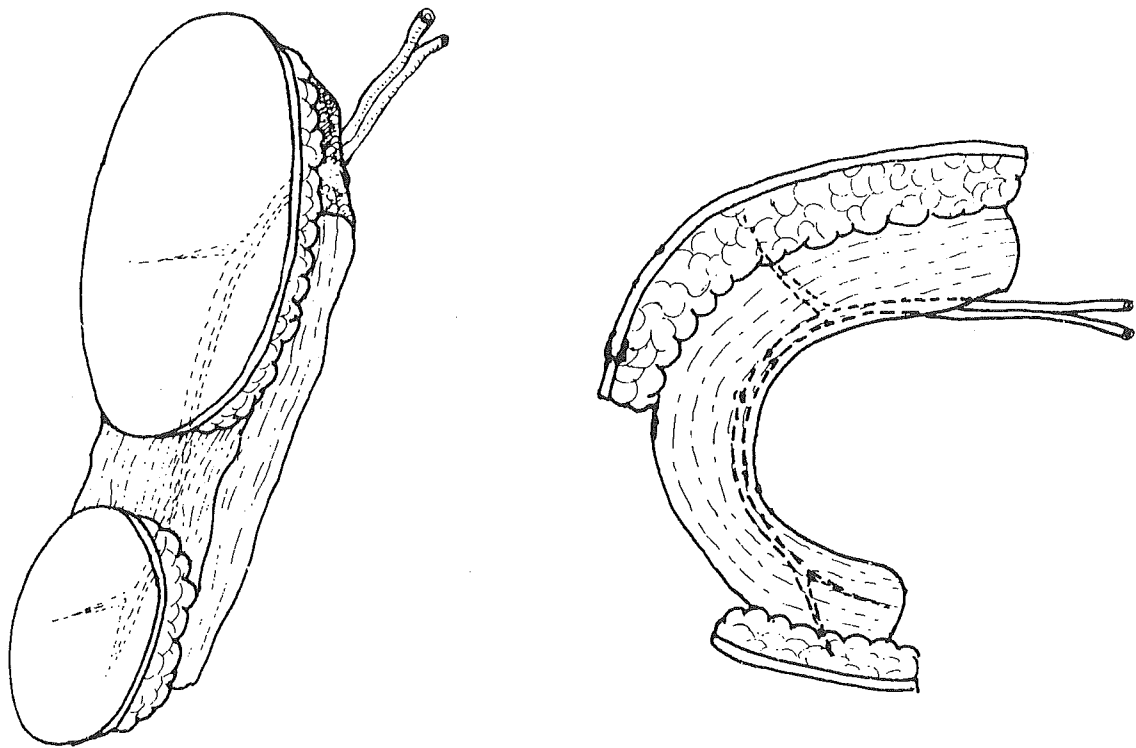

FIGURE 79-16. Schema of a folded free musculocutaneous flap available for simultaneous closure of a full-thickness cheek defect.

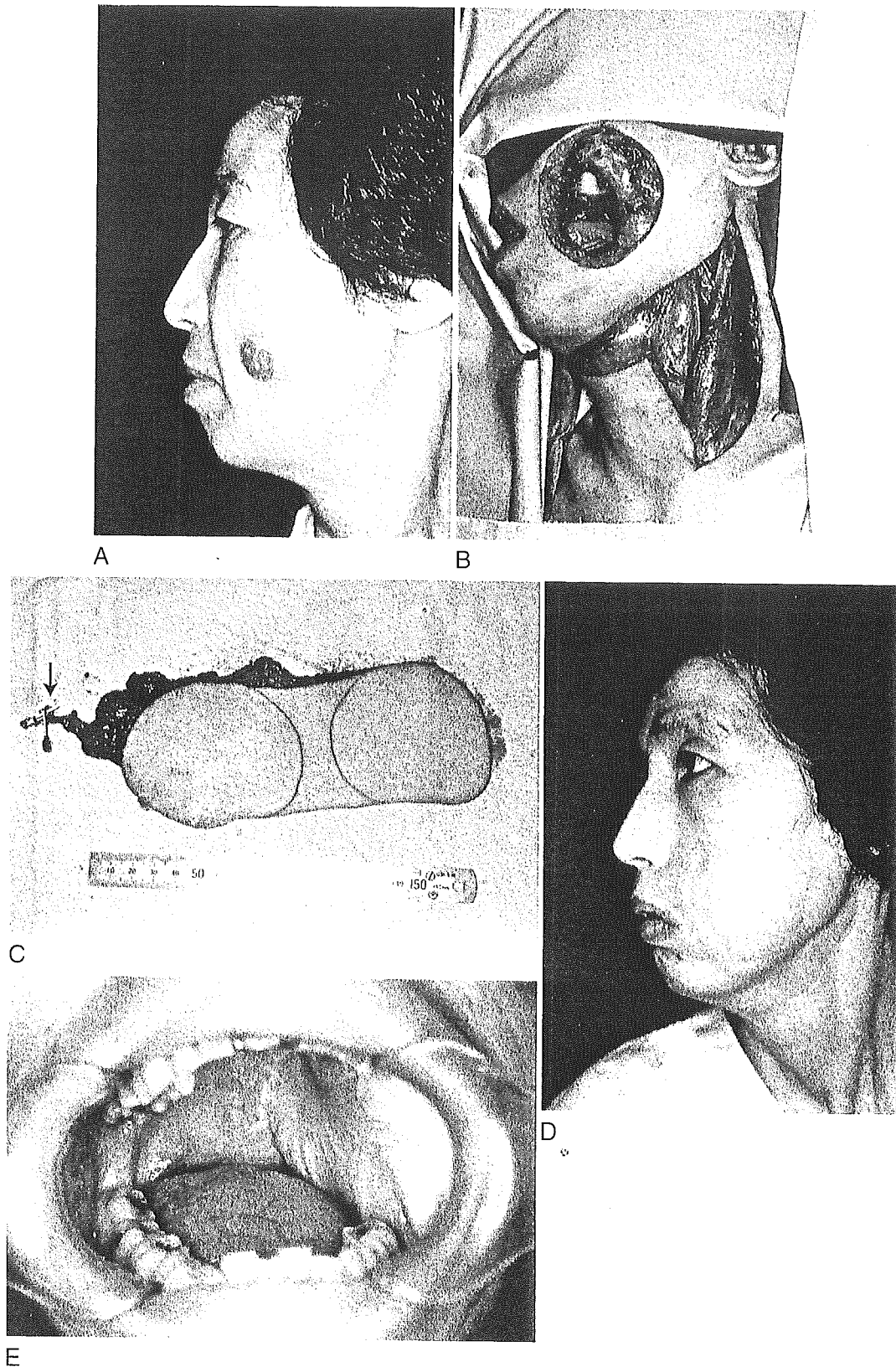

FIGURE 79-17. A 55-year-old woman with squamous cell carcinoma originating from the left buccal mucosa and invading the cheek skin. *A*, Preoperative view. *B*, A full-thickness cheek defect after extensive resection of the tumor and modified neck dissection. *C*, An isolated rectus abdominis flap is going to be folded (arrow shows the pedicle inferior epigastric vessels). *D* and *E*, Five years postoperatively, good closure of both external surface and internal lining is achieved in a single operation. (From Nakatsuka T, Harii K, Yamada A, et al: Versatility of a free inferior rectus abdominis flap for head and neck reconstruction: analysis of 200 cases. *Plast Reconstr Surg* 1994;93:762-769.)

anterolateral thigh flap, offer excellent reconstructive options.

Skeletal Defects

When a maxillary defect is small and has good soft tissue coverage, an autogenous free bone or costal cartilage graft can survive. Bioinactive or biocompatible alloplastic materials, such as titanium mesh and hydroxyapatite, may be advocated when poor local tissue factors such as irradiation and scar do not exist. In contrast, a vascularized bone graft or osteocutaneous flap can reliably provide various types of vascularized bone segments with or without cutaneous flaps for osseous reconstruction of maxillary defects. These flaps can recruit the missing buttresses of the maxilla so that facial contour can be maintained aesthetically. The free scapular osteocutaneous flap is among the most preferred donor flaps because it can simultaneously provide a well-vascularized segment of the lateral border and inferior angle of the scapula as well as skin.⁴² Great freedom in spatial orientation of skin and bone segments enables the surgeon to achieve a three-dimensional reconstruction of a complex defect of the maxilla and midface (Fig. 79-18). A relatively thin scapular bone segment may also be an option for reconstruction of a maxillary bone defect. A long stalk of the circumflex-subscapular vessel pedicle can be anastomosed to the external carotid branches, but an interpositional vessel graft or flow-through flap should be used when the recipient vessels are beyond the length of the flap's vascular stalk.⁵⁹ The authors recommend employing a radial forearm flap as a flow-through flap in patients with severe midfacial deformities after treatment of maxillary cancer for which several types of tissue flaps including vascularized bone segments are required. In most instances, a scapular osteocutaneous flap is attached to the distal stump of the radial vessels

when a maxillary buttress needs to be reconstructed (Fig. 79-19).

The angular branch of the thoracodorsal vessels can also nourish the inferolateral segment of the scapula⁶⁰ and be transferred with a latissimus dorsi flap for reconstruction of type V defects. A combination scapular flap, latissimus dorsi flap, and serratus anterior flap, sometimes including ribs, is available for reconstruction of multiple defects in the midface.^{61,62}

Muscle Defects

Irreversible or long-standing facial paralysis due to permanent damage to the facial nerve, resection of the mimetic muscles, or congenital deficiency is one of the most challenging problems in midfacial and cheek reconstruction. Microvascular free transplantation of various skeletal muscles has now been popularized and is a well-established procedure, often yielding natural or nearly natural cheek movement on smiling.⁶³⁻⁶⁶ For a successful result to be obtained with this procedure, selection of an adequate motor nerve in the cheek is extremely important. In some patients who have undergone tumor resection including the facial nerves and mimetic muscles, a residual branch of the facial nerve may be available for reinnervation of a transplanted muscle. Because suitable facial nerve branches are frequently unavailable in the paralyzed cheek, a two-stage method combining a cross-facial nerve graft and muscle graft has long been championed and promises a good result with a natural or nearly natural smile.^{64,65} However, this procedure requires a staged operation and a lengthy waiting period before contraction of a transplanted muscle is obtained. Sequelae such as hypoesthesia and paresthesia in the lateral foot after harvesting of a sural nerve segment for a cross-

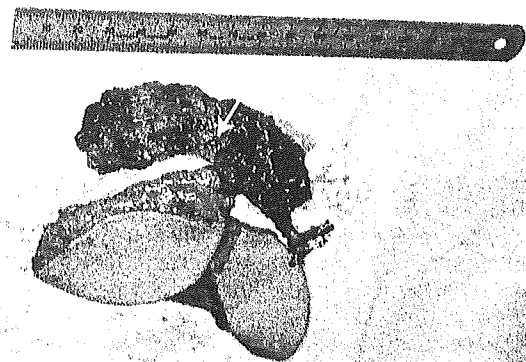

FIGURE 79-18. A scapular osteocutaneous flap with two separated skin paddles (arrow shows a vascularized scapular bone segment).



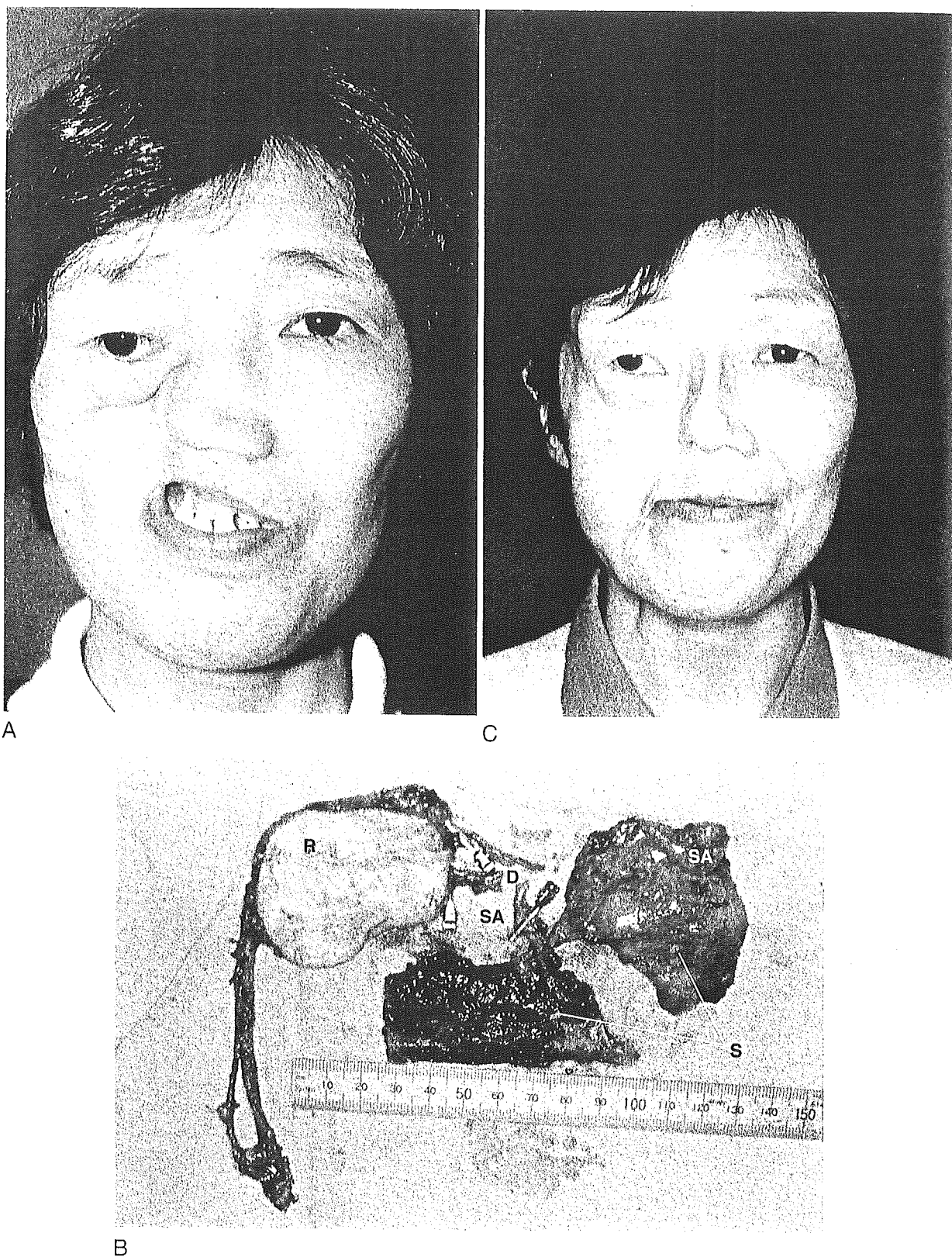

FIGURE 79-19. A severe cheek deformity in a 45-year-old woman after treatment of a right maxillary carcinoma. *A*, Preoperative view. *B*, A sequentially linked radial forearm flap (R) with a scapular osteocutaneous flap (S) is shown. The radial forearm flap was used to reconstruct the oral mucosal defect, and the scapular osteocutaneous flap was used to reconstruct the upper horizontal buttress of the maxilla and augment the depressed cheek. The radial vessels of the forearm flap were anastomosed to the facial vessels; the circumflex scapular vessels (SA) nourishing the scapular flap were anastomosed to the distal end of the radial vessels (D). *C*, Good facial appearance is obtained 8 years postoperatively.

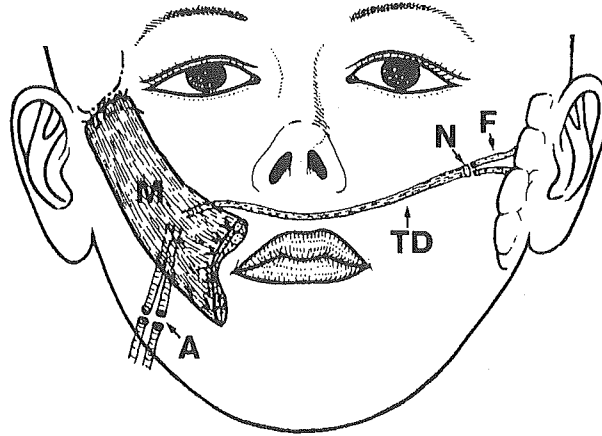

FIGURE 79-20. Schema of the one-stage reconstruction of a paralyzed face with a latissimus dorsi muscle segment in which the thoracodorsal motor nerve is crossed through the upper lip and sutured to the contralateral facial nerve branches. M, latissimus dorsi muscle; A, site of vascular anastomosis; N, site of nerve suture; TD, thoracodorsal nerve; F, intact facial nerve in the nonparalyzed cheek. (From Harii K, Asato H, Yoshimura K, et al: One-stage transfer of the latissimus dorsi muscle for reanimation of a paralyzed face: a new alternative. *Plast Reconstr Surg* 1998;102:942.)

face nerve graft may also occur and cannot be disregarded.

To overcome the drawbacks of the two-stage method, a one-stage method has been developed with use of the latissimus dorsi muscle segment.²¹ The thoracodorsal nerve is directly crossed through the upper lip and sutured to the contralateral nonparalyzed facial nerve branches (Fig. 79-20).²¹ Through a preauricular face lift incision on the paralyzed cheek, the cheek skin is widely undermined to develop a subcutaneous pocket to accept a subsequent muscle graft. Through an additional small incision in the submandibular region, the facial artery and vein (respectively) are exposed as the recipient vessels. During preparation of the recipient cheek, a segment of the latissimus dorsi muscle (an average of about 3 cm wide and 8 cm long), with its neurovascular pedicle, is harvested by another operative team. The thoracodorsal nerve should be dissected proximally to its origin from the posterior cord of the brachial plexus to obtain sufficient length (≥ 13 cm). This provides enough length to reach the contralateral facial nerve branches exposed through a small incision, less than 2 cm long, at the anterior margin of the parotid gland. The isolated muscle

segment is then transferred to the recipient cheek and fixed between the zygoma and the nasolabial region under proper tension. The neurovascular anastomoses are then carried out under an operating microscope. Reinnervation of the transferred latissimus dorsi muscle is established at a mean of 7 to 8 months postoperatively (Fig. 79-21).

SUMMARY

Reconstruction of the midface is a challenging and difficult task for reconstructive plastic surgeons. Many defects are composite, involving many layers of skin, subcutaneous soft tissues, maxillary scaffolds, and mucosa. Aesthetic as well as functional results are important because morbidity seriously influences a patient's quality of life. Development of microvascular tissue transfer now offers various reconstructive options and has greatly improved the results of midface reconstruction. Multidimensional approaches, including conventional surgical and prosthetic procedures, however, should be considered in accordance with the individual patient and specific defect.

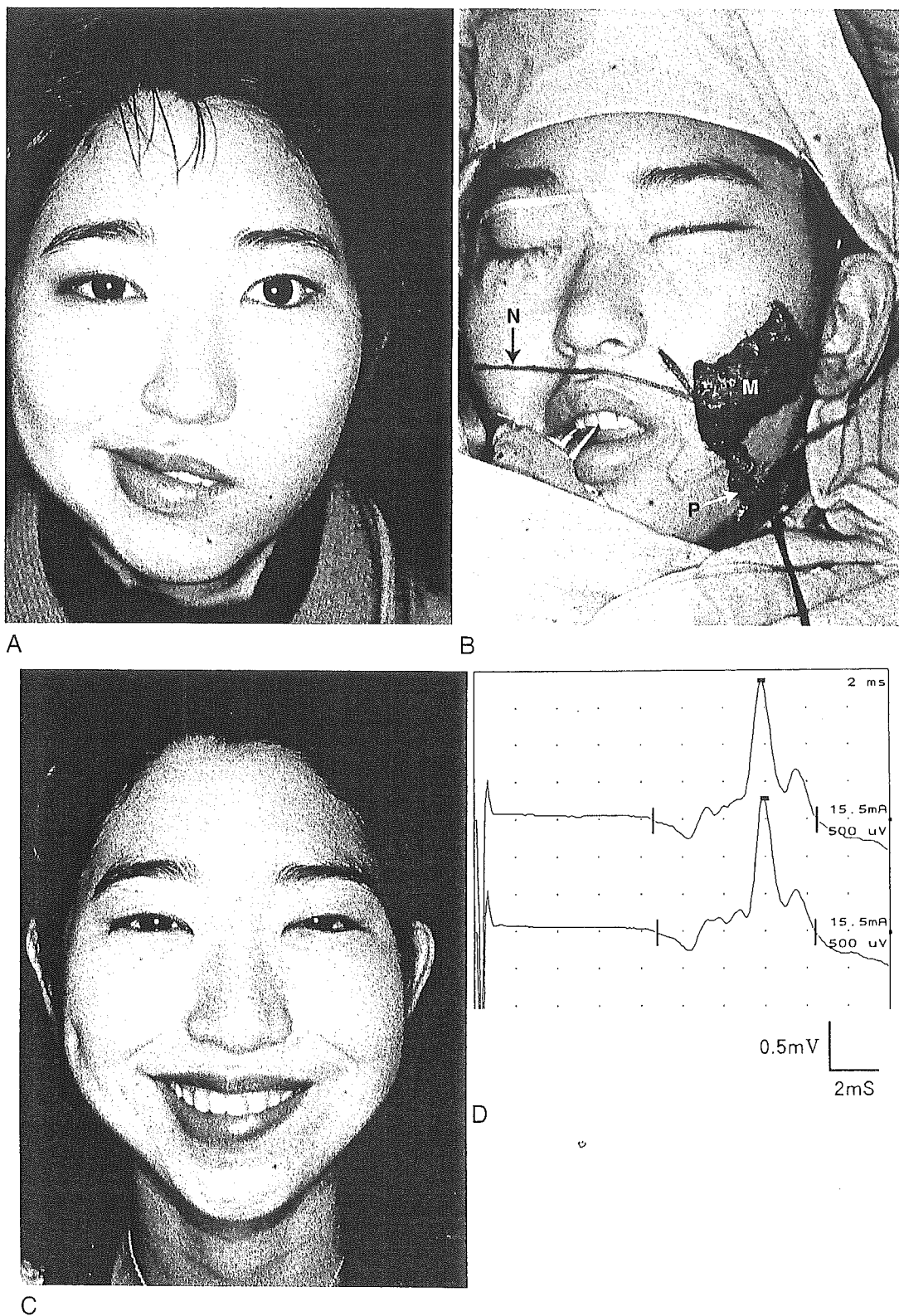

FIGURE 79-21. A 22-year-old woman with severe incomplete left facial paralysis after parotidectomy more than 10 years earlier. *A*, Preoperative view on smiling. *B*, Smile reconstruction as accomplished with a one-stage transfer of the latissimus dorsi muscle segment. The transferred latissimus dorsi muscle is shown. M, muscle; N, thoracodorsal nerve crossing the upper lip to the contralateral cheek; P, thoracodorsal vessels anastomosing to the recipient facial vessels. *C* and *D*, At 3½ years postoperatively, a natural smile is obtained with high evoked potentials from the transferred muscle on stimulation of the contralateral facial nerve. (From Harii K, Asato H, Yoshimura K, et al: One-stage transfer of the latissimus dorsi muscle for reanimation of a paralyzed face: a new alternative. *Plast Reconstr Surg* 1998;102:945.)

REFERENCES

- Foster RD, Anthony JP, Singer MI, et al: Microsurgical reconstruction of the midface. *Arch Surg* 1996;131:960-966.
- McCarthy JG, Kawamoto H, Grayson BH, et al: Surgery of the jaws. In McCarthy JG, ed: *Plastic Surgery*, vol 2. Philadelphia, WB Saunders, 1990:1456.
- Harii K: *Microvascular Tissue Transfer*. New York, Igaku-Shoin, 1983.
- Soutar DS, ed: *Microvascular Surgery and Free Tissue Transfer*. London, Edward Arnold, 1993.
- Tatum SA: Concepts in midface reconstruction. *Otolaryngol Clin North Am* 1997;30:563-592.
- Gonzalez-Ulloa M, Castillo A, Stevens E, et al: Preliminary study of the total restoration of the facial skin. *Plast Reconstr Surg* 1954;13:151-161.
- Borges AF: Relaxed skin tension lines (RSTL) versus other skin lines. *Plast Reconstr Surg* 1984;73:144-150.
- Mitz V, Peyronie M: The superficial musculo-aponeurotic system (SMAS) in the parotid and cheek area. *Plast Reconstr Surg* 1976;58:80-88.
- Bunnel S: Surgical repair of the facial nerve. *Arch Otolaryngol* 1937;25:235-259.
- Manson PN, Hoopes JE, Su CT: Structural pillars of the facial skeleton: an approach to the management of Le Fort fractures. *Plast Reconstr Surg* 1980;66:54-61.
- Gruss JS, Mackinnon SE: Complex maxillary fractures: role of buttress reconstruction and immediate bone grafts. *Plast Reconstr Surg* 1986;78:9-22.
- Coleman JJ III: Microvascular approach to function and appearance of large orbital maxillary defects. *Am J Surg* 1989;158:337-341.
- Wells MD, Luce EA: Reconstruction of midfacial defects after surgical resection of malignancies. *Clin Plast Surg* 1995;22:79-89.
- Stark RB, Kaplan JM: Rotation flaps, neck to cheek. *Plast Reconstr Surg* 1972;50:230-233.
- Antonyshyn O, Gruss JS, Zuker R, Mackinnon SE: Tissue expansion in head and neck reconstruction. *Plast Reconstr Surg* 1988;82:58-68.
- Jurkiewicz MJ, Nahai F: The use of free revascularized grafts in the amelioration of hemifacial atrophy. *Plast Reconstr Surg* 1985;76:44-54.
- Harii K: Clinical application of free omental flap transfer. *Clin Plast Surg* 1978;5:273-281.
- Holmes AD, Marshall KA: Uses of temporalis muscle flap in blanking out orbits. *Plast Reconstr Surg* 1979;63:337-343.
- Avelar JM, Psillakis JM: The use of galea flaps in craniofacial deformities. *Ann Plast Surg* 1981;6:464-469.
- Harii K: Microvascular free muscle transplantation. In Rubin LR, ed: *The Paralyzed Face*. St. Louis, Mosby-Year Book, 1991:178-200.
- Harii K, Asato H, Yoshimura K, et al: One-stage transfer of the latissimus dorsi muscle for reanimation of a paralyzed face: a new alternative. *Plast Reconstr Surg* 1998;102:941-951.
- McGregor IA, Reid WH: The use of the temporal flap in the primary repair of full-thickness defects of the cheek. *Plast Reconstr Surg* 1966;38:1-9.
- Bunkis J, Mulliken JB, Upton J, Murray JE: The evolution of techniques for reconstruction of full-thickness cheek defects. *Plast Reconstr Surg* 1982;70:319-327.
- Harii K, Ono I, Ebihara S: Closure of total cheek defects with two combined myocutaneous free flaps. *Arch Otolaryngol* 1982;108:303-307.
- Fujino T, Maruyama Y, Inuyama M: Double-folded free myocutaneous flap to cover a total cheek defect. *J Maxillofac Surg* 1981;9:96-100.
- Bhathena HM, Kavarana NM: The folded, bipaddled pectoralis major composite flap in oral cancer reconstruction. *Br J Plast Surg* 1989;42:441-446.
- Guillamondegui OM, Campbell BH: The folded trapezius flap for through-and-through cheek defects. *Otolaryngol Head Neck Surg* 1987;97:24-27.
- Pribaz JJ, Morris DJ, Mulliken JB: Three-dimensional folded free-flap reconstruction of complex facial defects using intraoperative modeling. *Plast Reconstr Surg* 1994;93:285-293.
- Nakatsuka T, Harii K, Yamada A, et al: Versatility of a free inferior rectus abdominis flap for head and neck reconstruction: analysis of 200 cases. *Plast Reconstr Surg* 1994;93:762-769.
- Savant DN, Patel SG, Deshmukh SP, et al: Folded free radial forearm flap for reconstruction of full-thickness defects of the cheek. *Head Neck* 1995;17:293-296.
- Duffy FJ, Gan BS, Israeli D, et al: Use of bilateral folded radial forearm free flaps for reconstruction of a midface gunshot wound. *J Reconstr Microsurg* 1998;14:89-96.
- Burget GC: Aesthetic restoration of the nose. *Clin Plast Surg* 1995;12:463-480.
- Adamson JE: Nasal reconstruction with the expanded forehead flap. *Plast Reconstr Surg* 1988;81:13-20.
- Bolton LL, Chandrasekhar B, Gottlieb ME: Forehead expansion and total nasal reconstruction. *Ann Plast Surg* 1988;21:210-216.
- Shaw WW: Microvascular reconstruction of the nose. *Clin Plast Surg* 1981;8:471-480.
- Coleman JJ III: Osseous reconstruction of the midface and orbits. *Clin Plast Surg* 1994;21:113-124.
- Yamamoto Y, Minakawa H, Kawashima K, et al: Role of buttress reconstruction in zygomaticomaxillary skeletal defects. *Plast Reconstr Surg* 1998;101:943-950.
- Wolfe SA: Autogenous bone grafts versus alloplastic material in maxillofacial surgery. *Clin Plast Surg* 1982;9:539-540.
- McCarthy JG, Zide BM: The spectrum of calvarial bone grafting: introduction of the vascularized calvarial bone flap. *Plast Reconstr Surg* 1984;74:10-18.
- Rose EH, Norris MS: The versatile temporoparietal fascial flap: adaptability to a variety of composite defects. *Plast Reconstr Surg* 1990;85:224-232.
- Iankovan V, Jackson IT: Experience in the use of calvarial bone grafts in orbital reconstruction. *Br J Oral Maxillofac Surg* 1992;30:92-96.
- Swartz WM, Banis JC, Newton ED, et al: The osteocutaneous scapular flap for mandibular and maxillary reconstruction. *Plast Reconstr Surg* 1986;77:530-545.
- Nakayama B, Matsuura H, Hasegawa Y, et al: New reconstruction for total maxillectomy defect with a fibula osteocutaneous free flap. *Br J Plast Surg* 1994;47:247-249.
- Albrektsson T: A multicenter report on osseointegrated oral implants. *J Prosthet Dent* 1986;60:75-84.
- Parel SM, Tjellstrom A: The United States and Swedish experience with osseointegration and facial prostheses. *Int J Oral Maxillofac Implants* 1991;6:75-79.
- Anthony JP, Foster RD, Sharma AB, et al: Reconstruction of a complex midfacial defect with the folded fibular free flap and osseointegrated implants. *Ann Plast Surg* 1996;37:204-210.
- Reece GP, Lemon JC, Jacob RF, et al: Total midface reconstruction after radical tumor resection: a case report and overview of the problem. *Ann Plast Surg* 1996;36:551-557.
- Brobyn TJ, Cramer LM, Hulnick SJ, Kodosi MS: Facial resurfacing with the Limberg flap. *Clin Plast Surg* 1976;3:481-494.
- Juri J, Juri C: Advancement and rotation of a large cervicofacial flap for cheek repairs. *Plast Reconstr Surg* 1979;64:692-696.
- Cook TA, Israel JM, Wang TD, et al: Cervical rotation flaps for midface resurfacing. *Arch Otolaryngol Head Neck Surg* 1991;117:77-82.
- Azzolini A, Riberti C, Cavalca D: Skin expansion in head and neck reconstructive surgery. *Plast Reconstr Surg* 1992;90:799-807.

52. Kawashima T, Yamada A, Ueda K, et al: Tissue expansion in facial reconstruction. *Plast Reconstr Surg* 1994;94:944-950.
53. Bakamjian VY, Poole M: Maxillo-facial and palatal reconstructions with the deltopectoral flap. *Br J Plast Surg* 1977;30:17-37.
54. Mathes SJ, Nahai F: *Clinical Applications for Muscle and Musculocutaneous Flaps*. St. Louis, CV Mosby, 1982.
55. Ariyan S: Pectoralis major, sternomastoid, and other musculocutaneous flaps for head and neck reconstruction. *Clin Plast Surg* 1980;7:89-109.
56. Barton FE, Spicer TE, Byrd HS: Head and neck reconstruction with the latissimus dorsi myocutaneous flap: anatomic observations and report of 60 cases. *Plast Reconstr Surg* 1983;71:199-204.
57. Harii K, Ohmori K, Torii S, Sekiguchi J: Microvascular free skin flap transfer. *Clin Plast Surg* 1978;5:239-263.
58. Shintomi Y, Ohura T, Honda K, Iida K: The reconstruction of progressive facial hemiatrophy by free vascularized dermis fat flaps. *Br J Plast Surg* 1981;34:398-409.
59. Wells MD, Luce EA, Edwards AL, et al: Sequentially linked free flaps in head and neck reconstruction. *Clin Plast Surg* 1994;21:59-67.
60. Seneviratne S, Duong C, Taylor GI: The angular branch of the thoracodorsal artery and its blood supply to the inferior angle of the scapula: an anatomical study. *Plast Reconstr Surg* 1999;104:85-88.
61. Harii K: Myocutaneous flaps—clinical applications and refinements. *Ann Plast Surg* 1980;4:440-456.
62. Maruyama Y, Urita Y, Onishi K: Rib—latissimus dorsi osteomyocutaneous flap in reconstruction of a mandibular defect. *Br J Plast Surg* 1985;38:234-237.
63. Harii K, Ohmori K, Torii S: Free gracilis muscle transplantation, with microneurovascular anastomoses for the treatment of facial paralysis. A preliminary report. *Plast Reconstr Surg* 1976;57:133-143.
64. Harii K: Refined microneurovascular free muscle transplantation for reanimation of paralyzed face. *Microsurgery* 1988;9:169-176.
65. O'Brien BM, Pederson WC, Khazanchi RK, et al: Results of management of facial palsy with microvascular free-muscle transfer. *Plast Reconstr Surg* 1990;86:12-22.
66. Terzis JK, Noah ME: Analysis of 100 cases of free-muscle transplantation for facial paralysis. *Plast Reconstr Surg* 1997;99:1905-1921.